



โรงพยาบาลเพชรบูรณ์

203 ถ.สามัคคีชัย หมู่ - ตำบล/แขวง ในเมือง อำเภอ/เขต เมืองเพชรบูรณ์
จังหวัด เพชรบูรณ์ 67000

HN : 0138456

Name : นางบุญนง แสนแทน

Gender : หญิง

Age : 58 ปี

Operation Date : 15-06-2568 (11:00:22)

โครงการคัดกรองมะเร็งลำไส้ (Colonoscopy Screening)

Screening Report (Colonoscopy)

ENDOSCOPIST

ASSISTANTS

ATTENDENT

พญ.กนต์สุดา ปัญจชัยพสว N/A

PATIENT IN: 11:00:22

OPERATION TIME : 11:00:22 - 11:28:20 (27 Minutes)

WITHDRAWAL TIME : 11:06:14 - 11:28:20 (22 Minutes)

INSERTION TIME : 11:00:22 - 11:06:14 (5 Minutes)

PLACE :

ENDOSCOPE USED : medica SN 00000 [medica]

BRIEF HISTORY : A 58-year-old man without U/D presented with stool occult blood positive. Colonoscopy was scheduled for evaluation.

INDICATION : Fit Positive

ANESTHESIA : IV sedation

MEDICATION : N/A

PRE-DIAGNOSTIC : Stool occult blood positive

Boston Bowel Prep Score : C (FAILURE)

BOWEL PREPARATION : Fair swift

TECHNIQUE : None

FINDINGS:

Anal canal:

Internal hemorrhoid gr I without active bleeding

Rectum:

Nearly circumferential ulceroproliferative mass without luminal narrowing along 5-15 cm from AV S/P biopsy with bite on bite technique

Sigmoid Colon:

One sessile polyp NICE II size 1 cm S/P cold snare polypectomy

Descending Colon:

Unremarkable

Splenic flexure:

Unremarkable

Transverse Colon:

One sessile polyp NICE II size 0.4 cm S/P cold snare polypectomy

Hepatic flexure:

Unremarkable

Ascending Colon:

Unremarkable

Appendiceal Orifice:

Unremarkable

Cecum:

Unremarkable

Terminal ileum:

Unremarkable

POST-DIAGNOSTIC

C20 CA Rectum

K635 Colonic polyp

I842 Internal hemorrhoids without complication

PROCEDURE

4523 Colonoscopy

Polypectomy with Cold snare 4525 Biopsy

SPECIMEN : polyp transverse colon, sigmoid colon. Rectal lesion 3 Bottle

COMPLICATION : No Immediate Complication

ESTIMATED BLOOD LOSS : N/A

BLOOD TRANSFUSION : N/A

PLAN : Await for tissue pathology

Futhur investigation with CT whole abdomen with contrast



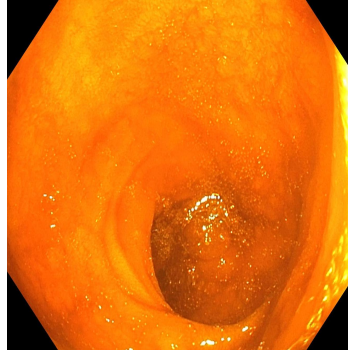

[1]Terminal ileum



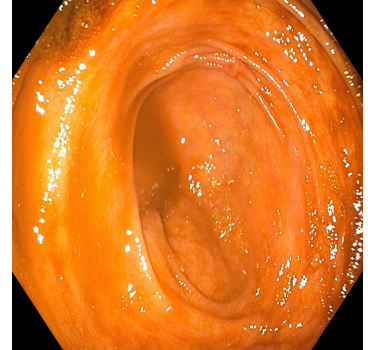

[2]Cecum



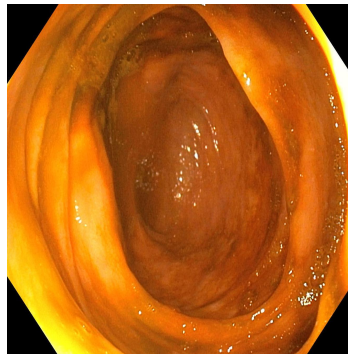

[3]Cecum



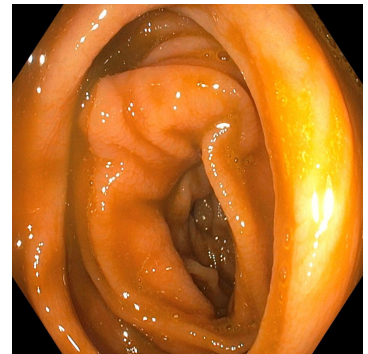

[4]Ascending Colon



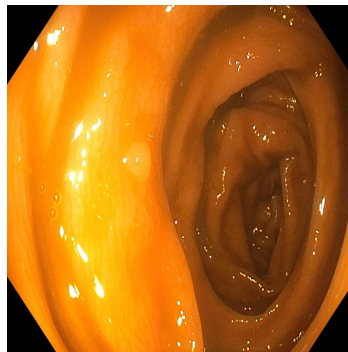

[5]Transverse Colon



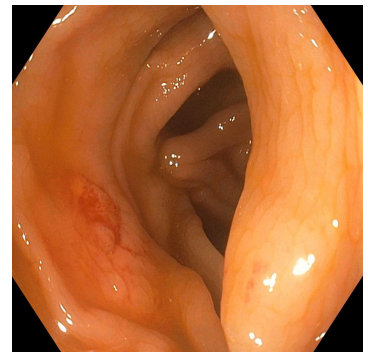

[6]Transverse Colon S/P polypectomy



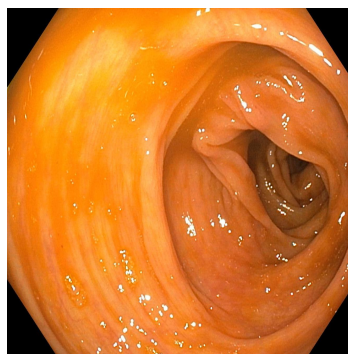

[7]Transverse Colon



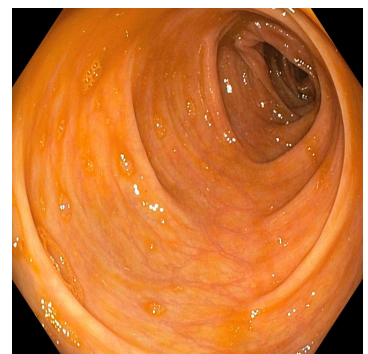

[8]Transverse Colon

Signature _____ พญ.กนต์สุดา ปัญจชัยพสว

Reported by EndoCAPTURE



โรงพยาบาลเพชรบูรณ์

203 ถ.สามัคคีชัย หมู่ - ตำบล/แขวง ในเมือง อำเภอ/เขต เมืองเพชรบูรณ์
จังหวัด เพชรบูรณ์ 67000

HN : 0138456

Name : นางบุญนง แสนแทน

Gender : หญิง

Age : 58 ปี

Operation Date : 15-06-2568 (11:00:22)

โครงการคัดกรองมะเร็งลำไส้ (Colonoscopy Screening) Screening Report (Colonoscopy)



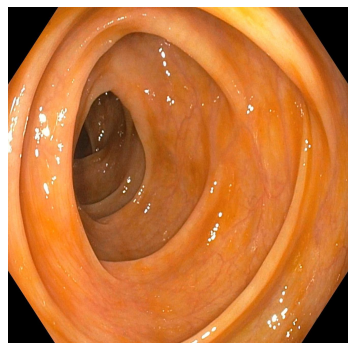

[9] Transverse Colon



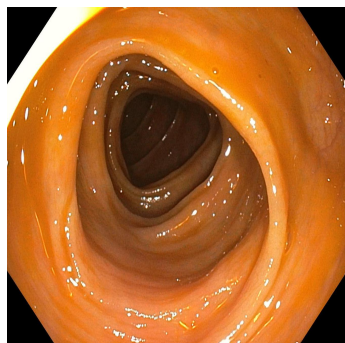

[10] Transverse Colon



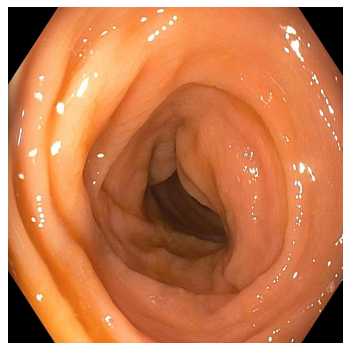

[11] Transverse Colon



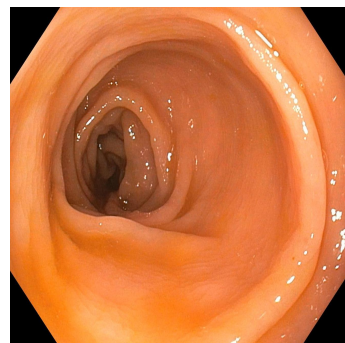

[12] Descending Colon



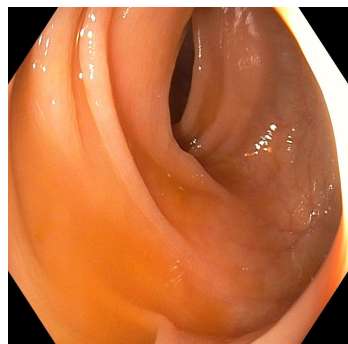

[13] Sigmoid Colon



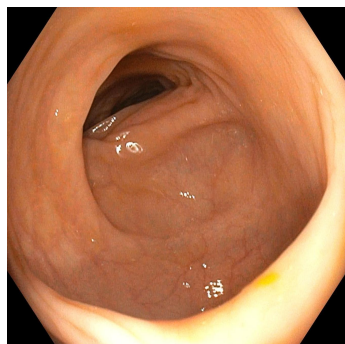

[14] Sigmoid Colon



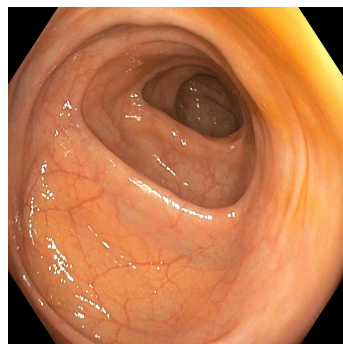

[15] Sigmoid Colon



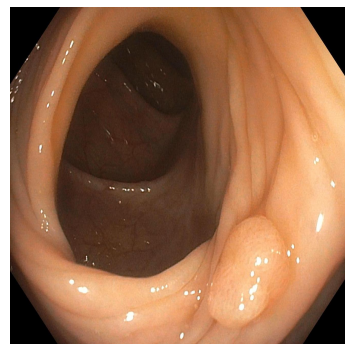

[16] Sigmoid Colon



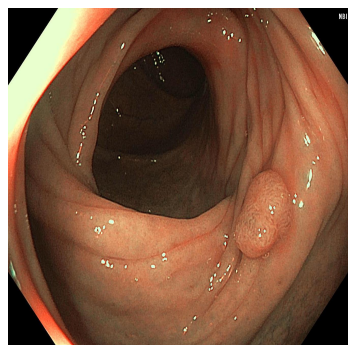

[17] Sigmoid Colon



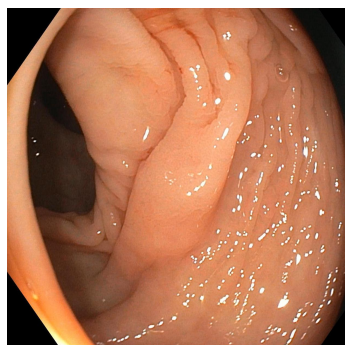

[18] Sigmoid Colon
S/Pp polypectomy



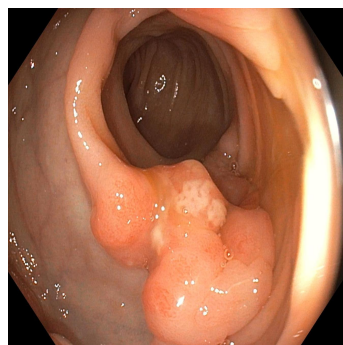

[19] Rectum
5-15 cm from AV



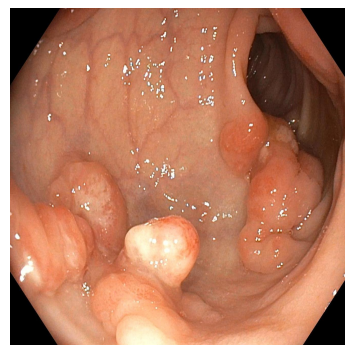

[20] Rectum
5-15 cm from AV



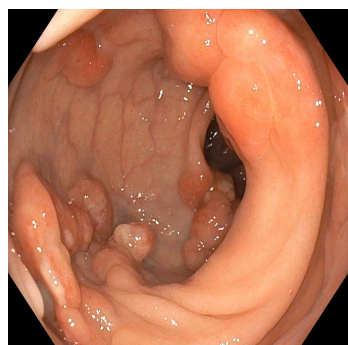

[21] Rectum
5-15 cm from AV



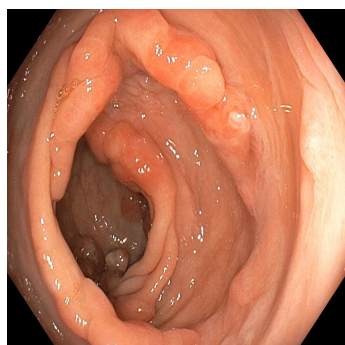

[22] Rectum
5-15 cm from AV



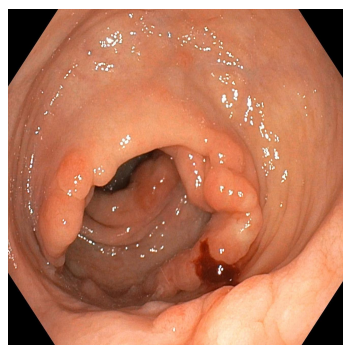

[23] Rectum
5-15 cm from AV



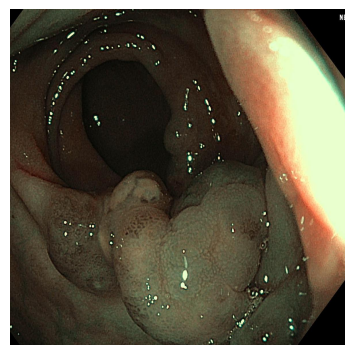

[24] Rectum
5-15 cm from AV

Signature _____ พญ.กัณต์สุตา ปัญจชัยพสว

Reported by EndoCAPTURE



โรงพยาบาลเพชรบูรณ์

203 ถ.สามัคคีชัย หมู่ - ตำบล/แขวง ในเมือง อำเภอ/เขต เมืองเพชรบูรณ์
จังหวัด เพชรบูรณ์ 67000

HN : 0138456

Name : นางบุญนong แสนแทน

Gender : หญิง

Age : 58 ปี

Operation Date : 15-06-2568 (11:00:22)

โครงการคัดกรองมะเร็งลำไส้ (Colonoscopy Screening)

Screening Report (Colonoscopy)



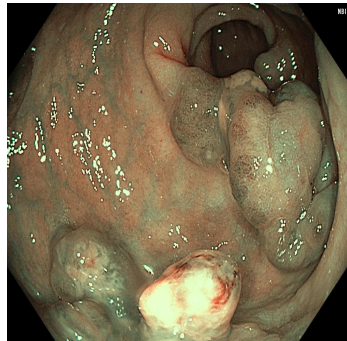

[25] Rectum
5-15 cm from AV



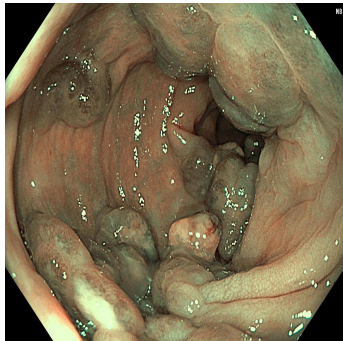

[26] Rectum
5-15 cm from AV



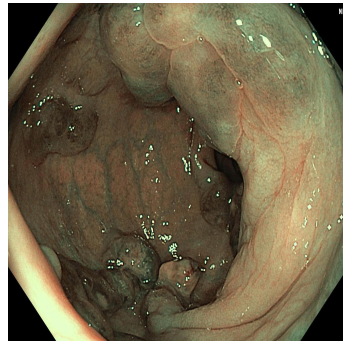

[27] Rectum
5-15 cm from AV



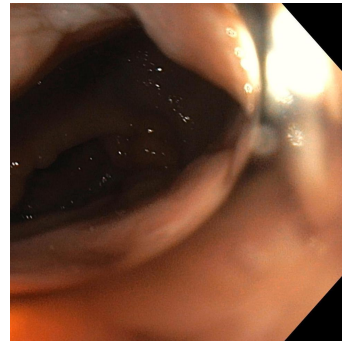

[28] Anal canal



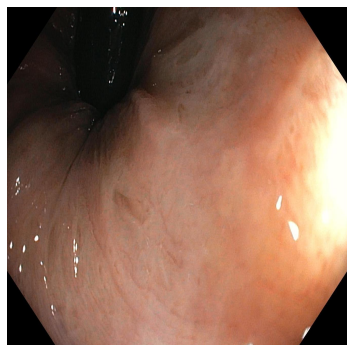

[29] Anal canal

Signature _____ พญ.กัณต์สุตา ปัญจชัยพสว

Reported by EndoCAPTURE