



โรงพยาบาลเพชรบูรณ์

203 ถ.สามัคคีชัย หมู่ - ตำบล/แขวง ในเมือง อำเภอ/เขต เมืองเพชรบูรณ์
จังหวัด เพชรบูรณ์ 67000

HN : 0146934

Name : นางสาวจิตกร แก้ววงษ์

Gender : หญิง

Age : 50 ปี

Operation Date : 14-06-2568 (12:23:19)

โครงการคัดกรองมะเร็งลำไส้ (Colonoscopy Screening)

Screening Report (Colonoscopy)

ENDOSCOPIST

พญ.กนิต์สุดา ปัญญชัยพสว N/A

ASSISTANTS

ATTENDENT

PATIENT IN: 12:23:19

OPERATION TIME : 12:23:19 - 12:47:49 (24 Minutes)

WITHDRAWAL TIME : 12:30:08 - 12:47:49 (17 Minutes)

INSERTION TIME : 12:23:19 - 12:30:08 (6 Minutes)

PLACE :

ENDOSCOPE USED : medica SN 00000 [medica]

BRIEF HISTORY : A 50 year-old woman without U/D presented with stool occult blood positive. Colonoscopy was scheduled for evaluation.

INDICATION : Fit Positive

ANESTHESIA : N/A

MEDICATION : N/A

PRE-DIAGNOSTIC : stool occult blood positive

Boston Bowel Prep Score : C (FAILURE)

BOWEL PREPARATION : Fair Swiff

TECHNIQUE : None

FINDINGS:

Anal canal:

Internal hemorrhoid gr II without active bleeding

Rectum:

Unremarkable

Sigmoid Colon:

One pedunculated polyp NICE II size 1 cm S/P cold snare polypectomy. Two hemoclips was applied to prophylaxis bleeding

Descending Colon:

Unremarkable

Splenic flexure:

Unremarkable

Transverse Colon:

Unremarkable

Hepatic flexure:

Unremarkable

Ascending Colon:

Small outpouching mucosa compatible with diverticulum without active bleeding

Appendiceal Orifice: Unremarkable

Cecum: Unremarkable

Terminal ileum: Unremarkable

POST-DIAGNOSTIC

K635 Colonic polyp

K573 Diverticulitis/Diverticulosis/Diverticulum

I842 Internal hemorrhoids without

complication

PROCEDURE

4523 Colonoscopy

4542 Polypectomy

Hemoclip 2 pcs.

SPECIMEN : sigmoid polyp 1 Bottle

COMPLICATION : No Immediate Complication

ESTIMATED BLOOD LOSS : N/A

BLOOD TRANSFUSION : N/A

PLAN : Await for tissue pathology



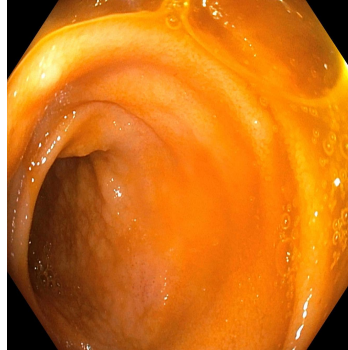

[1]Terminal ileum



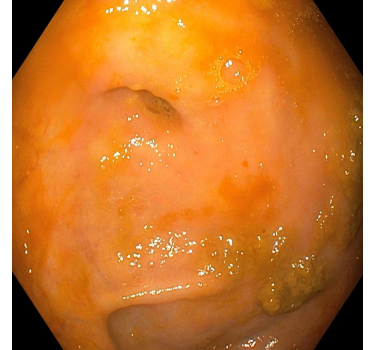

[2]Cecum



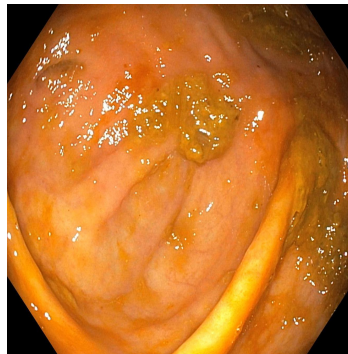

[3]Cecum



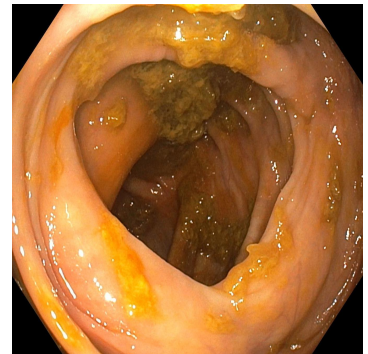

[4]Ascending Colon



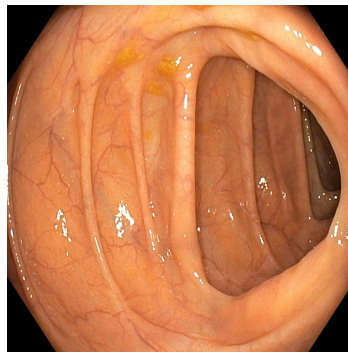

[5]Ascending Colon



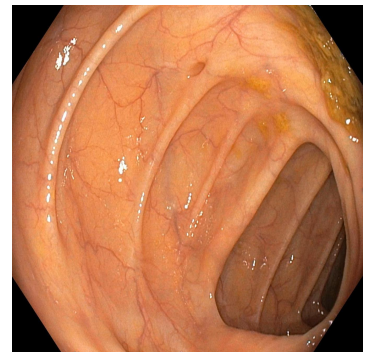

[6]Ascending Colon



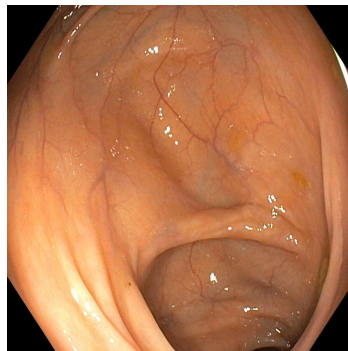

[7]Hepatic flexure



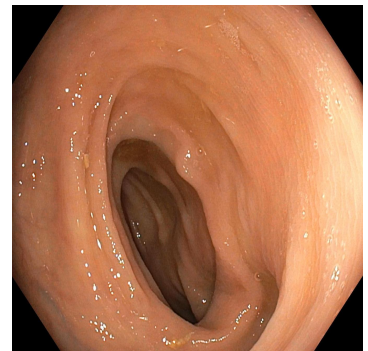

[8]Transverse Colon

Signature

พญ.กนิต์สุดา ปัญญชัยพสว

Reported by EndoCAPTURE



โรงพยาบาลเพชรบูรณ์

203 ถ.สามัคคีชัย หมู่ - ตำบล/แขวง ในเมือง อำเภอ/เขต เมืองเพชรบูรณ์
จังหวัด เพชรบูรณ์ 67000

HN : 0146934

Name : นางสาวจิตกร แก้ววงษ์

Gender : หญิง

Age : 50 ปี

Operation Date : 14-06-2568 (12:23:19)

โครงการคัดกรองมะเร็งลำไส้ (Colonoscopy Screening)
Screening Report (Colonoscopy)



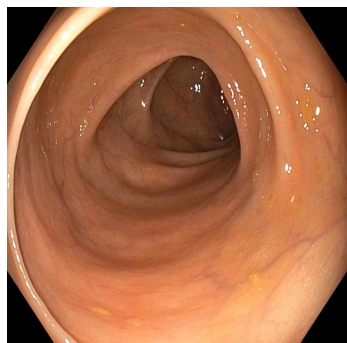

[9] Transverse Colon



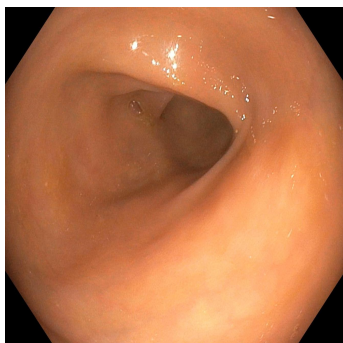

[10] Descending Colon



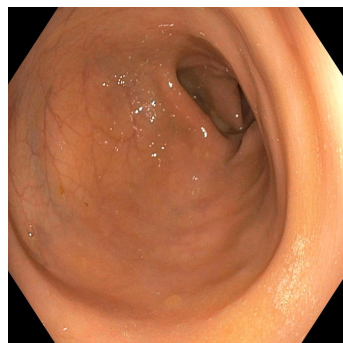

[11] Descending Colon



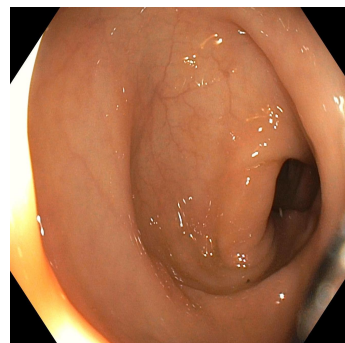

[12] Sigmoid Colon



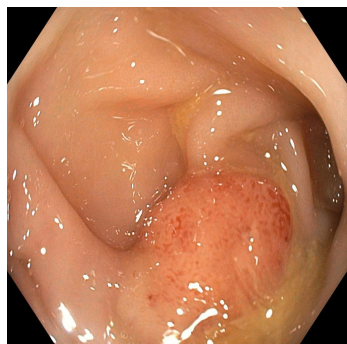

[13] Sigmoid Colon



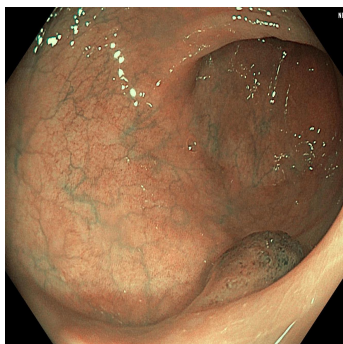

[14] Sigmoid Colon



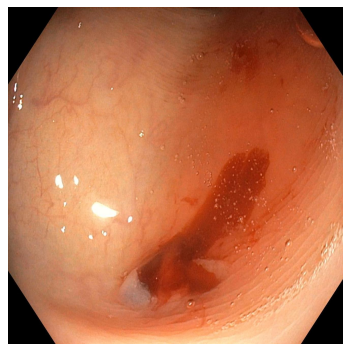

[15] Sigmoid Colon
S/P polypectomy



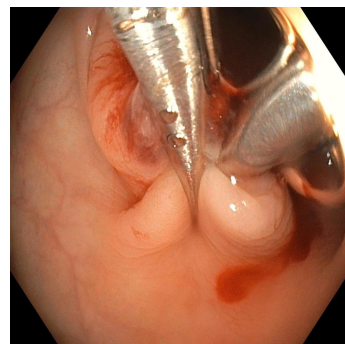

[16] Sigmoid Colon
S/P hemoclips



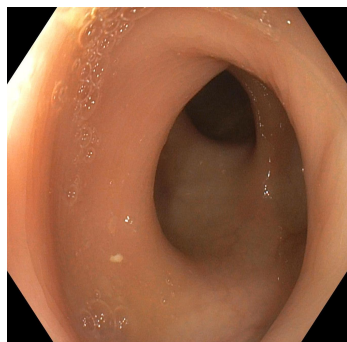

[17] Sigmoid Colon



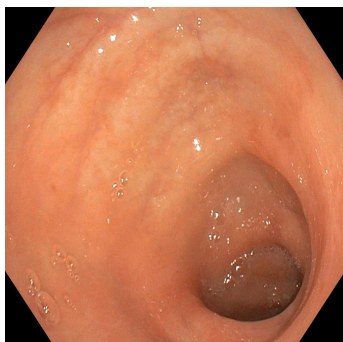

[18] Rectum



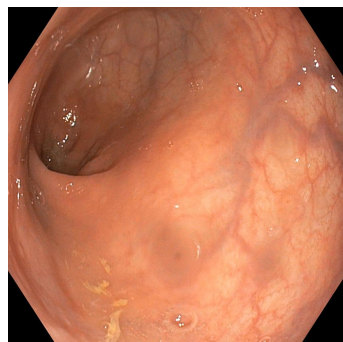

[19] Rectum



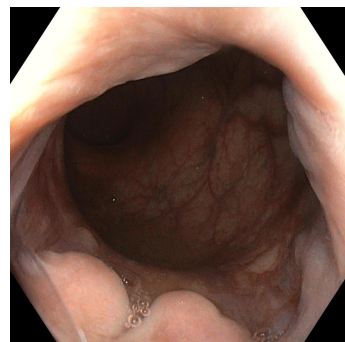

[20] Anal canal



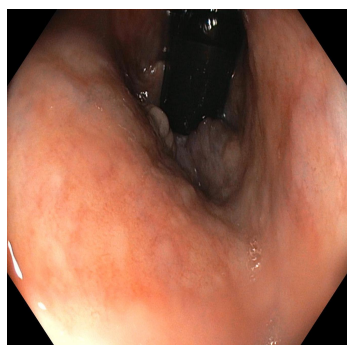

[21] Anal canal

Signature

พญ.กัณต์สุดา ปัญจชัยพสว

Reported by EndoCAPTURE