โรงพยาบาลเพชรบูรณ์

203 ถ.สามัคคีชัย หมู่ - ตำบล/แขวง ในเมือง อำเภอ/เขต เมืองเพชรบูรณ์
จังหวัด เพชรบูรณ์ 67000

HN : 0147791

Name : นางจินดา ดอกชูรุ่ง
Gender : หญิง
Age : 69 ปี
Operation Date : 15-06-2568 (11:54:41)

โครงการคัดกรองมะเร็งลำไส้ (Colonoscopy Screening)
Screening Report (Colonoscopy)

ENDOSCOPIST นพ.ทวีชัย สายวงศ์

ASSISTANTS N/A

ATTENDENT

PATIENT IN: 11:54:41
OPERATION TIME : 11:54:41 - 12:17:52 (23 Minutes)
WITHDRAWAL TIME : 12:02:48 - 12:17:52 (15 Minutes)
INSERTION TIME : 11:54:41 - 12:02:48 (8 Minutes)
PLACE :
ENDOSCOPE USED : medica SN 00000 [medica]
BRIEF HISTORY : FIT + Screening CRC
INDICATION : Fit Positive
ANESTHESIA : IV sedation
MEDICATION : N/A
PRE-DIAGNOSTIC :
Boston Bowel Prep Score : B (SUCCESS)
BOWEL PREPARATION : Fair NIFLEC
TECHNIQUE : None
FINDINGS:

Anal canal:	Normal
Rectum:	Normal
Sigmoid Colon:	Normal
Descending Colon:	Normal
Splenic flexure:	Normal
Transverse Colon:	Normal
Hepatic flexure:	Normal
Ascending Colon:	Normal
Appendiceal Orifice:	Normal
Cecum:	Small sessile polyp s/p CNP
Terminal ileum:	Not intubation

POST-DIAGNOSTIC
K635 Colonic polyp
PROCEDURE
4523 Colonoscopy
Polypectomy with Cold snare

COMPLICATION : No Immediate Complication
ESTIMATED BLOOD LOSS : N/A
BLOOD TRANSFUSION : N/A
PLAN : N/A

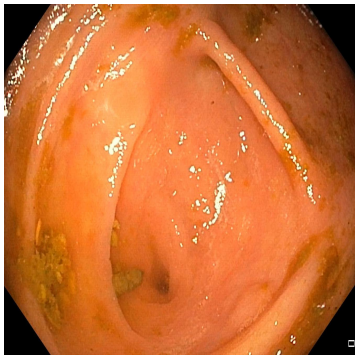
[1]Cecum

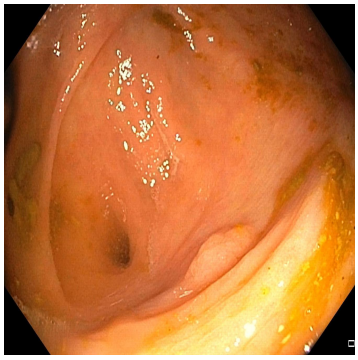
[2]Cecum
Sessile polyp at cecum

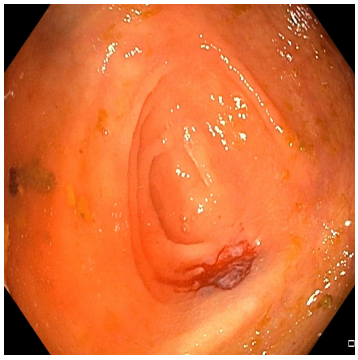
[3]S/P CNP

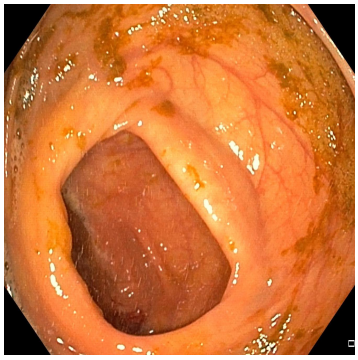
[4]Ascending Colon

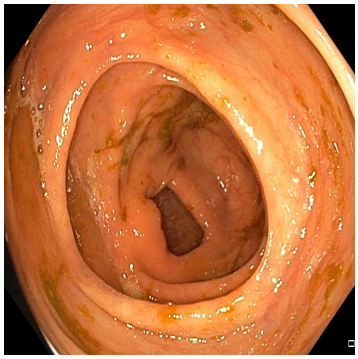
[5]Ascending Colon

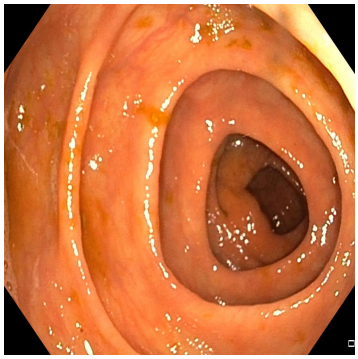
[6]Ascending Colon

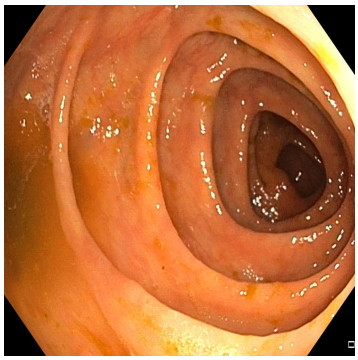
[7]Ascending Colon

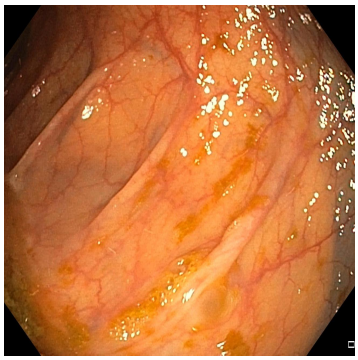
[8]Hepatic flexure

Signature นพ.ทวีชัย สายวงศ์ **Reported by EndoCAPTURE**

โครงการคัดกรองมะเร็งลำไส้ (Colonoscopy Screening)
Screening Report (Colonoscopy)

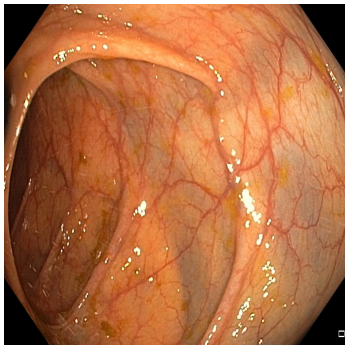
[9] Transverse Colon

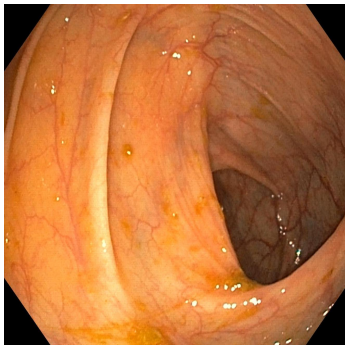
[10] Transverse Colon

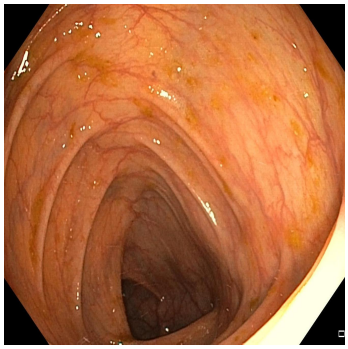
[11] Transverse Colon

[12] Splenic flexure

[13] Splenic flexure

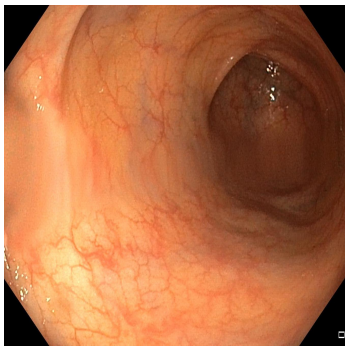
[14] Descending Colon

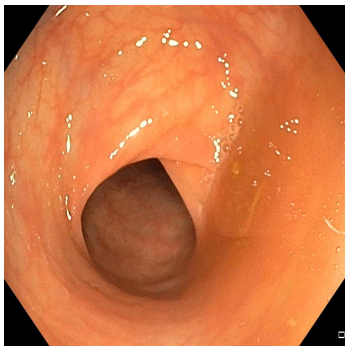
[15] Descending Colon

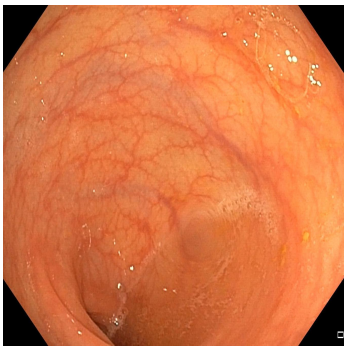
[16] Descending Colon

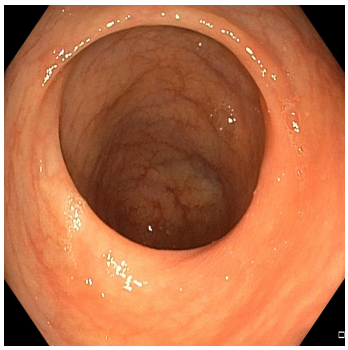
[17] Descending Colon

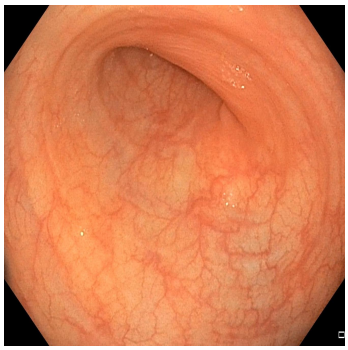
[18] Descending Colon

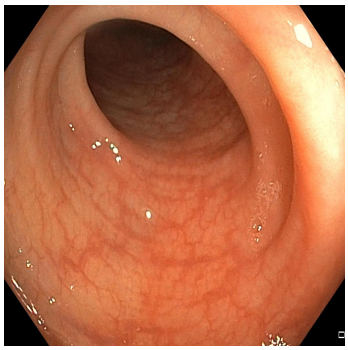
[19] Sigmoid Colon

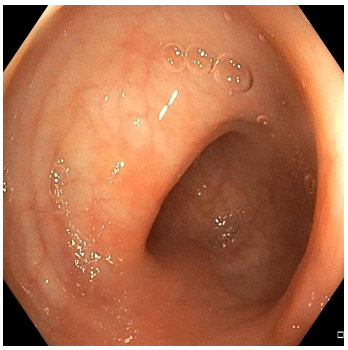
[20] Sigmoid Colon

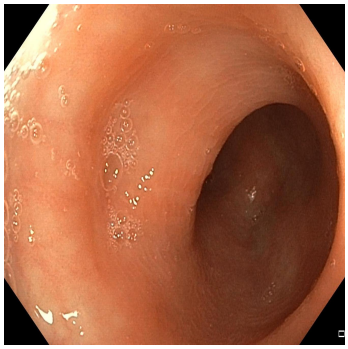
[21] Sigmoid Colon

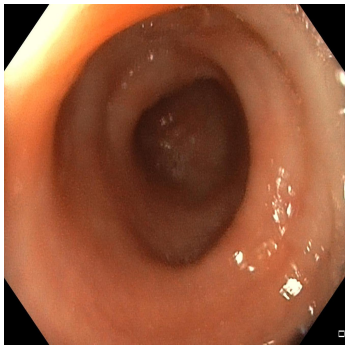
[22] Sigmoid Colon

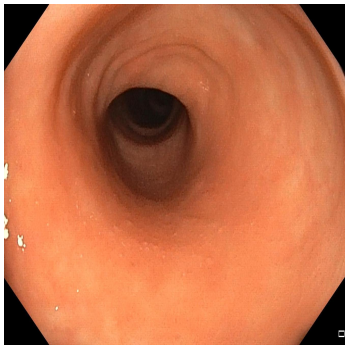
[23] Sigmoid Colon

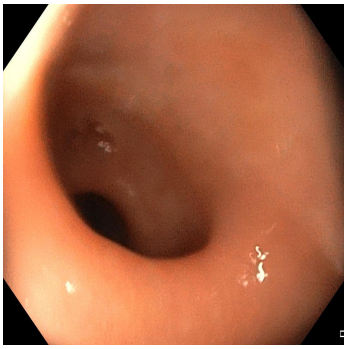
[24] Rectum

Signature นพ.ทวีชัย สายวงศ์ Reported by EndoCAPTURE

โรงพยาบาลเพชรบูรณ์

203 ถ.สามัคคีชัย หมู่ - ตำบล/แขวง ในเมือง อำเภอ/เขต เมืองเพชรบูรณ์
จังหวัด เพชรบูรณ์ 67000

HN : 0147791

Name : นางจินดา ดอกชูรุ่ง
Gender : หญิง
Age : 69 ปี
Operation Date : 15-06-2568 (11:54:41)

โครงการคัดกรองมะเร็งลำไส้ (Colonoscopy Screening)
Screening Report (Colonoscopy)

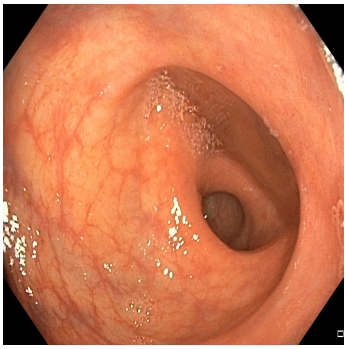

[25] Rectum

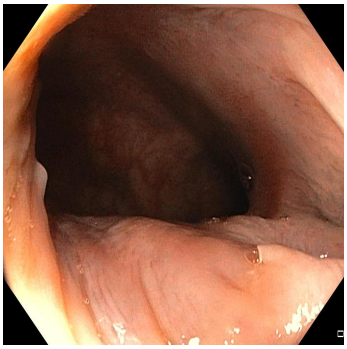

[26] Anal canal

Signature

นพ.ทวีชัย สายวงศ์

Reported by EndoCAPTURE