



โรงพยาบาลเพชรบูรณ์

203 ถ.สามัคคีชัย หมู่ - ตำบล/แขวง ในเมือง อำเภอ/เขต เมืองเพชรบูรณ์
จังหวัด เพชรบูรณ์ 67000

HN : 0197109

Name : นายอุบล ไม่นายไทย

Gender : ชาย

Age : 65 ปี

Operation Date : 14-06-2568 (18:43:55)

โครงการคัดกรองมะเร็งลำไส้ (Colonoscopy Screening)

Screening Report (Colonoscopy)

ENDOSCOPIST

พญ.อัญญา เกียรติวีระศักดิ์

ASSISTANTS

N/A

ATTENDENT

PATIENT IN: 18:43:55

OPERATION TIME : 18:43:55 - 19:10:33 (26 Minutes)

WITHDRAWAL TIME : 18:47:08 - 19:10:33 (23 Minutes)

INSERTION TIME : 18:43:55 - 18:47:08 (3 Minutes)

PLACE :

ENDOSCOPE USED : medica SN 00000 [medica]

BRIEF HISTORY :

INDICATION :

ANESTHESIA : N/A

MEDICATION : N/A

Boston Bowel Prep Score : B (SUCCESS)

BOWEL PREPARATION : Good

TECHNIQUE : None

FINDINGS:

Anal canal:

Grade I internal hemorrhoid without bleeding

Rectum:

Unremarkable

Sigmoid Colon:

One sessile polyp NICE II size 5 mm s/p cold snare polypectomy and two hemoclip was applied and One pedunculated polyp NICE II head size 15 mm stalk size 10 mm s/p hot snare polypectomy and two hemoclip was applied

Descending Colon:

Multiple sessile polyp NICE II size 5 mm s/p cold snare polypectomy and four hemoclip was applied

Splenic flexure:

Unremarkable

Transverse Colon:

Unremarkable

Hepatic flexure:

Unremarkable

Ascending Colon:

Two sessile polyp NICE II size 5 mm s/p cold snare polypectomy and one hemoclip was applied and multiple small diverticular

Appendiceal Orifice:

Unremarkable

Cecum:

Unremarkable

Terminal ileum:

Unremarkable

POST-DIAGNOSTIC

K635 Colonic polyp

Diverticulosis/Diverticulum

I842 Internal hemorrhoids without complication

PROCEDURE

4523 Colonoscopy

4542 Polypectomy

Hemoclip 9 pcs. Polypectomy with Cold snare

SPECIMEN : Ascending colon polyp, Descending colon polyp, Sigmoid colon polyp (1)(2) Bottle

COMPLICATION : None Complication

ESTIMATED BLOOD LOSS : N/A

BLOOD TRANSFUSION : N/A

PLAN : N/A



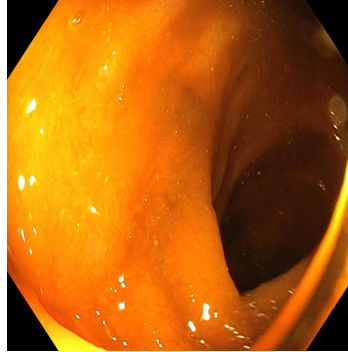

[1]Terminal ileum



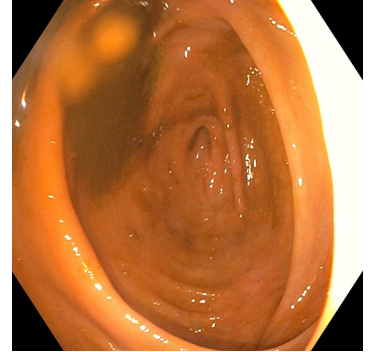

[2]Cecum



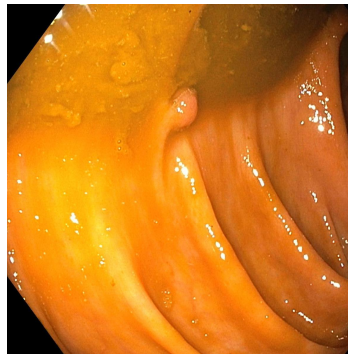

[3]Ascending Colon



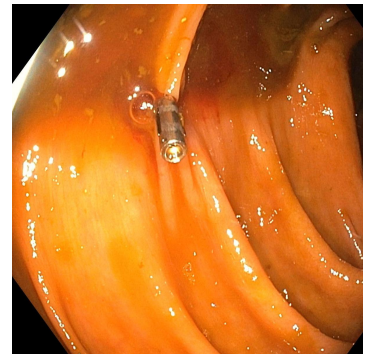

[4]Ascending Colon



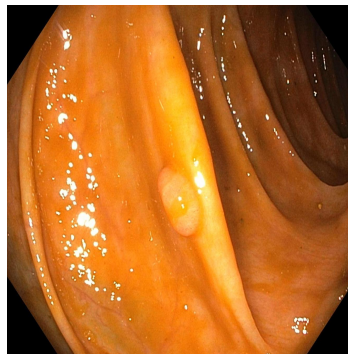

[5]Ascending Colon



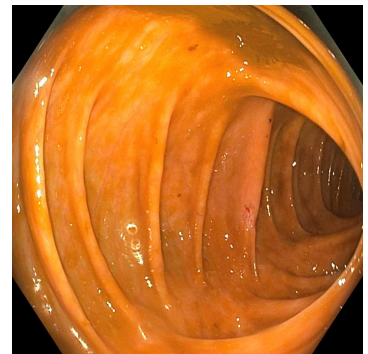

[6]Hepatic flexure



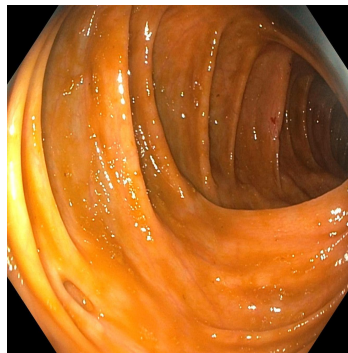

[7]Transverse Colon



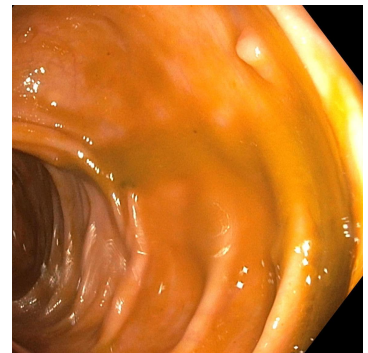

[8]Descending Colon

Signature

พญ.อัญญา เกียรติวีระศักดิ์

Reported by EndoCAPTURE



โรงพยาบาลเพชรบูรณ์

203 ถ.สามัคคีชัย หมู่ - ตำบล/แขวง ในเมือง อำเภอ/เขต เมืองเพชรบูรณ์
จังหวัด เพชรบูรณ์ 67000

HN : 0197109

Name : นายอุบล ไม่นายไทย

Gender : ชาย

Age : 65 ปี

Operation Date : 14-06-2568 (18:43:55)

โครงการคัดกรองมะเร็งลำไส้ (Colonoscopy Screening)
Screening Report (Colonoscopy)



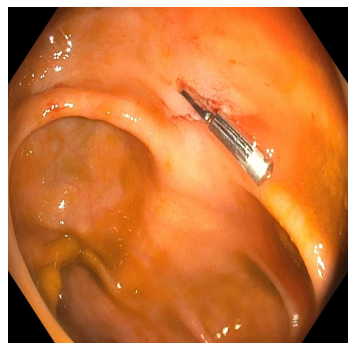

[9] Descending Colon



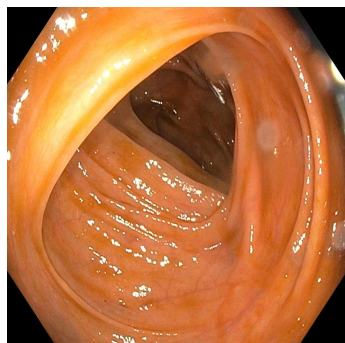

[10] Descending Colon



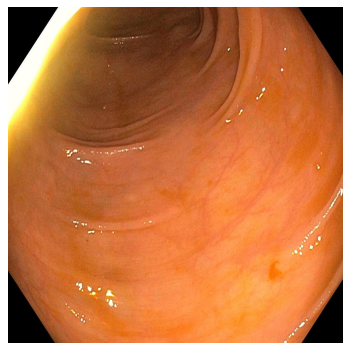

[11] Descending Colon



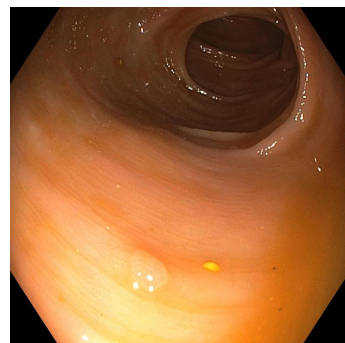

[12] Descending Colon



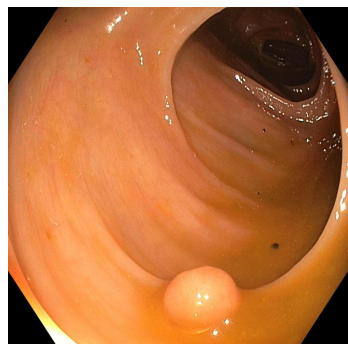

[13] Descending Colon



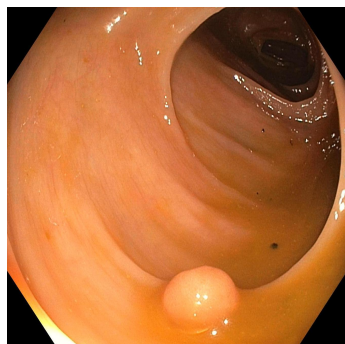

[14] Descending Colon



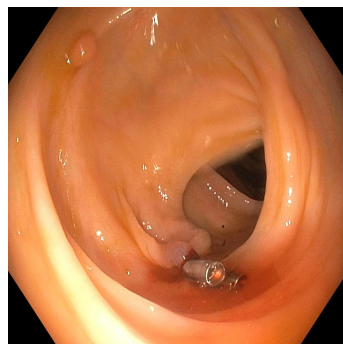

[15] Descending Colon



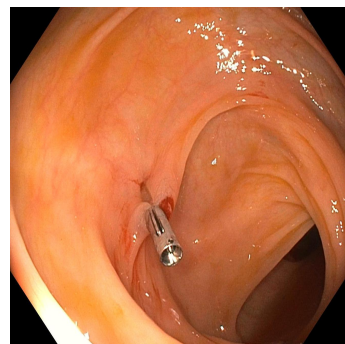

[16] Descending Colon



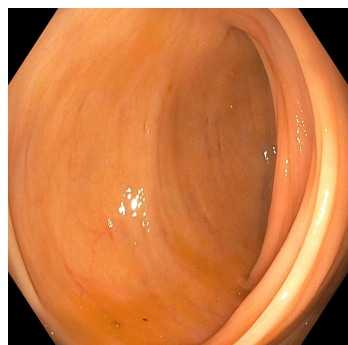

[17] Descending Colon



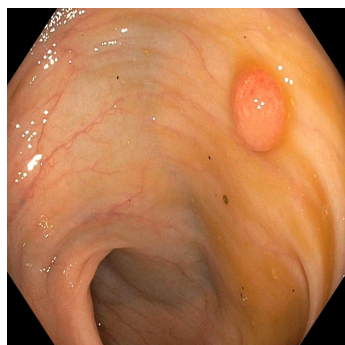

[18] Sigmoid Colon



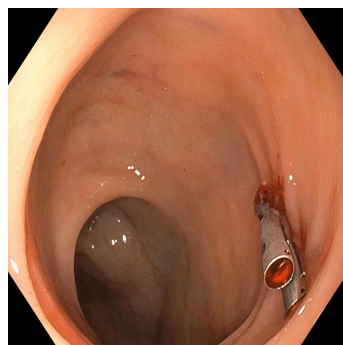

[19] Sigmoid Colon



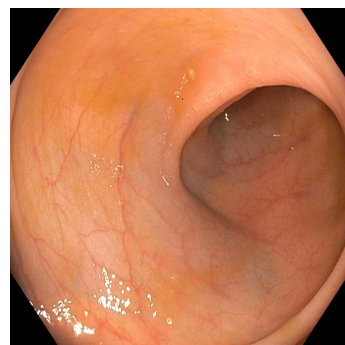

[20] Sigmoid Colon



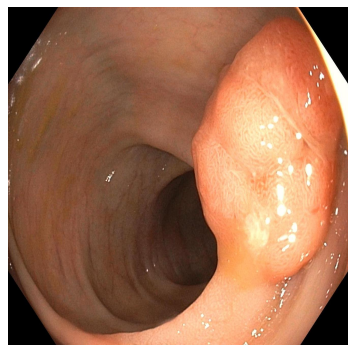

[21] Sigmoid Colon



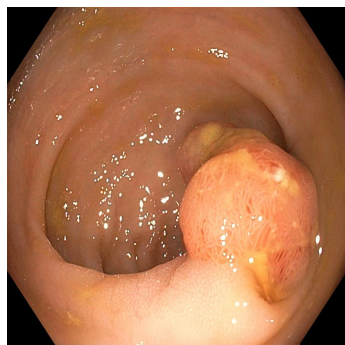

[22] Sigmoid Colon



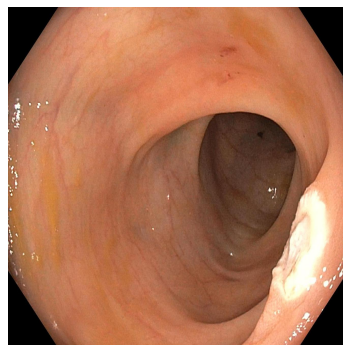

[23] Sigmoid Colon



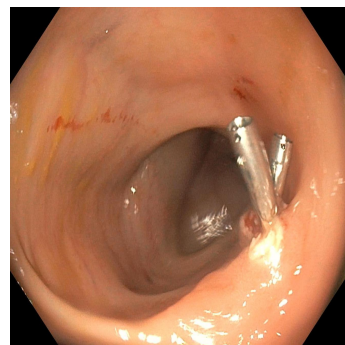

[24] Sigmoid Colon

Signature

พญ.อัญญา เกียรติวิระศักดิ์

Reported by EndoCAPTURE



โรงพยาบาลเพชรบูรณ์

203 ถ.สามัคคีชัย หมู่ - ตำบล/แขวง ในเมือง อำเภอ/เขต เมืองเพชรบูรณ์
จังหวัด เพชรบูรณ์ 67000

HN : 0197109

Name : นายอุบล ไม่นายไทย

Gender : ชาย

Age : 65 ปี

Operation Date : 14-06-2568 (18:43:55)

โครงการคัดกรองมะเร็งลำไส้ (Colonoscopy Screening)

Screening Report (Colonoscopy)



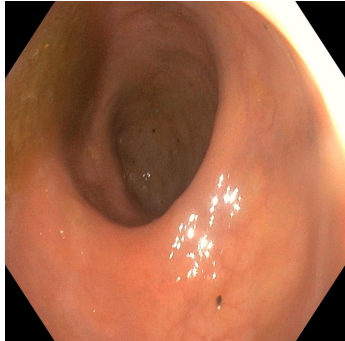

[25] Rectum



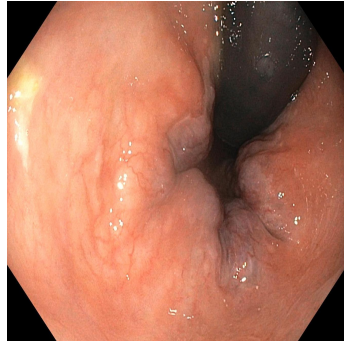

[26] Anal canal

Signature

พญ.อัญญา เกียรติวิระศักดิ์

Reported by EndoCAPTURE