



โรงพยาบาลเพชรบูรณ์

203 ถ.สามัคคีชัย หมู่ - ตำบล/แขวง ในเมือง อำเภอ/เขต เมืองเพชรบูรณ์
จังหวัด เพชรบูรณ์ 67000

HN : 0249041

Name : นายเสนาะ พรหมลัทธิ

Gender : ชาย

Age : 69 ปี

Operation Date : 15-06-2568 (09:08:04)

โครงการคัดกรองมะเร็งลำไส้ (Colonoscopy Screening)

Screening Report (Colonoscopy)

ENDOSCOPIST

นพ.สิริชาญ บุศยารัตน์

ASSISTANTS

N/A

ATTENDENT

PATIENT IN: 09:08:04

OPERATION TIME : 09:08:04 - 09:40:51 (32
Minutes)

WITHDRAWAL TIME : 09:15:42 - 09:40:51 (25
Minutes)

INSERTION TIME : 09:08:04 - 09:15:42 (7 Minutes
)

PLACE :

ENDOSCOPE USED : medica SN 00000 [medica]

BRIEF HISTORY :

INDICATION : CRC screening
Fit Positive

ANESTHESIA : IV sedation

MEDICATION : N/A

Boston Bowel Prep Score : B (SUCCESS)

BOWEL PREPARATION : Fair Niflec

TECHNIQUE : air insufflation

FINDINGS:

Anal canal:

Unremarkable

Rectum:

10 cm from AV sessile
polyp NICE 2 size 1 cm s/p
EMR (lifted with
gelofusine/methylene
blue then hot snare
polypectomy) 1 hemoclip
was applied 3 cm from AV
sessile polyp NICE 2 size 1
cm s/p cold snare
polypectomy

Sigmoid Colon:

Unremarkable

Descending Colon:

Unremarkable

Splenic flexure:

Unremarkable

Transverse Colon:

Unremarkable

Hepatic flexure:

Unremarkable

Ascending Colon:

Unremarkable

Appendiceal Orifice:

Unremarkable

Cecum:

Unremarkable

Terminal ileum:

Unremarkable

POST-DIAGNOSTIC

K621 Rectal polyp

PROCEDURE

4523 Colonoscopy

4542 Polypectomy

4836 EMR

Polypectomy with Cold snare Polypectomy with

Hot snare Hemoclip 1 pcs.

SPECIMEN : rectal polyp Bottle

COMPLICATION : No Immediate Complication

ESTIMATED BLOOD LOSS : 1 ml.

BLOOD TRANSFUSION : N/A

PLAN : wait for histopathological result



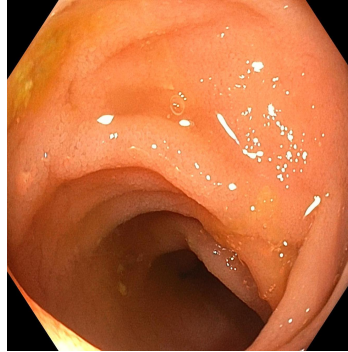

[1]Terminal ileum



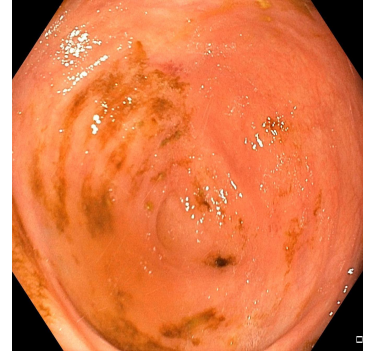

[2]Cecum



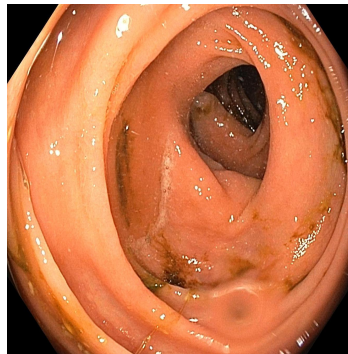

[3]Ascending Colon



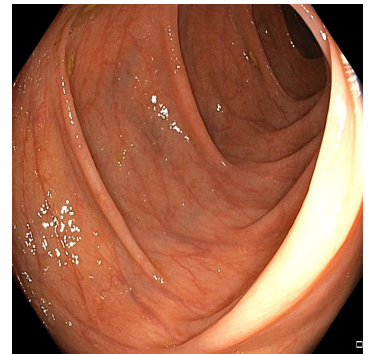

[4]Hepatic flexure



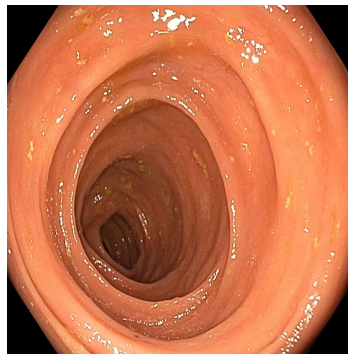

[5]Transverse Colon



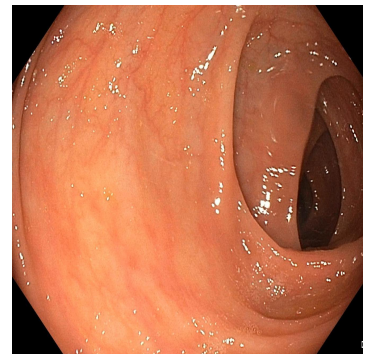

[6]Descending Colon



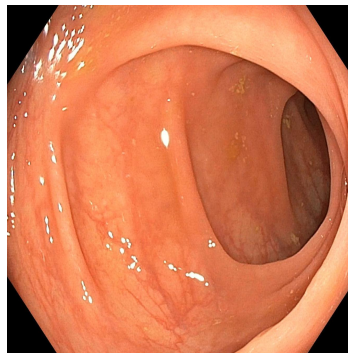

[7]Sigmoid Colon



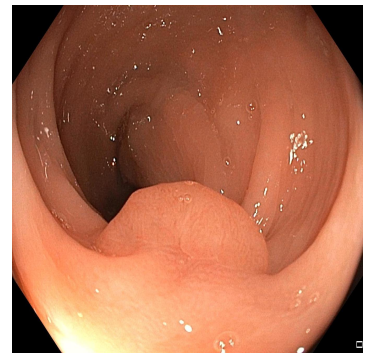

[8]Rectum

Signature _____ นพ.สิริชาญ บุศยารัตน์

Reported by EndoCAPTURE



โรงพยาบาลเพชรบูรณ์

203 ถ.สามัคคีชัย หมู่ - ตำบล/แขวง ในเมือง อำเภอ/เขต เมืองเพชรบูรณ์
จังหวัด เพชรบูรณ์ 67000

HN : 0249041

Name : นายเสนาะ พรหมลัทธิ

Gender : ชาย

Age : 69 ปี

Operation Date : 15-06-2568 (09:08:04)

โครงการคัดกรองมะเร็งลำไส้ (Colonoscopy Screening)

Screening Report (Colonoscopy)



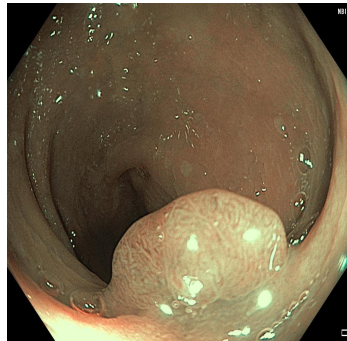

[9] Rectum
10 cm from AV



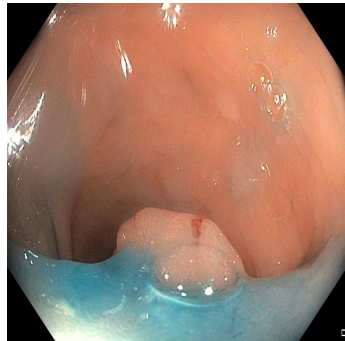

[10] Rectum
10 cm from AV



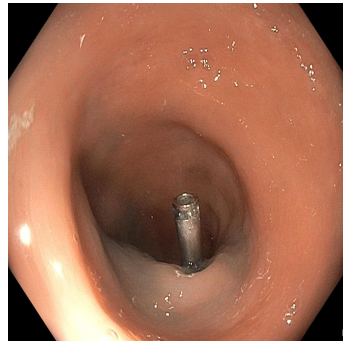

[11] Rectum
10 cm from AV



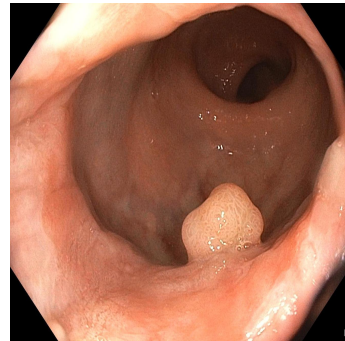

[12] Rectum
3 cm from AV



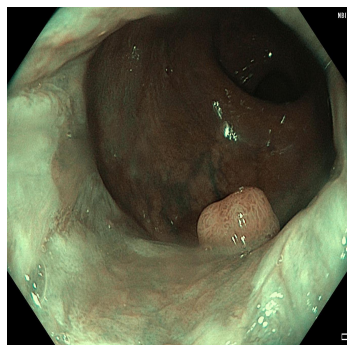

[13] Rectum
3 cm from AV



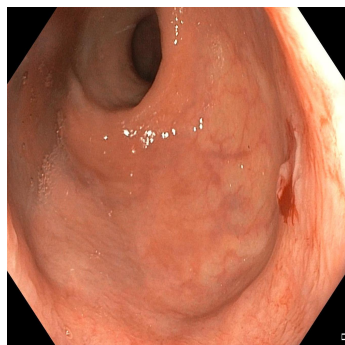

[14] Rectum
3 cm from AV

Signature _____ นพ.สิริชาญ บุศยารัตน์

Reported by EndoCAPTURE