



โรงพยาบาลเพชรบูรณ์

203 ถ.สามัคคีชัย หมู่ - ตำบล/แขวง ในเมือง อำเภอ/เขต เมืองเพชรบูรณ์
จังหวัด เพชรบูรณ์ 67000

HN : 0251639

Name : นางคำปุก เสนาก

Gender : หญิง

Age : 65 ปี

Operation Date : 14-06-2568 (16:36:10)

โครงการคัดกรองมะเร็งลำไส้ (Colonoscopy Screening)

Screening Report (Colonoscopy)

ENDOSCOPIST

นพ.สิริชาญ บุศยารัตน์

ASSISTANTS

N/A

ATTENDENT

PATIENT IN: 16:36:10

OPERATION TIME : 16:36:10 - 17:22:24 (46 Minutes)

WITHDRAWAL TIME : 16:45:48 - 17:22:24 (36 Minutes)

INSERTION TIME : 16:36:10 - 16:45:48 (9 Minutes)

PLACE :

ENDOSCOPE USED : medica SN 00000 [medica]

BRIEF HISTORY :

INDICATION : CRC screening
Fit Positive

ANESTHESIA : IV sedation

MEDICATION : N/A

Boston Bowel Prep Score : B (SUCCESS)

BOWEL PREPARATION : Good Niflec

TECHNIQUE : air insufflation

FINDINGS:

Anal canal:

hemorrhoid

Rectum:

mild edematous and erythematous mucosa

Sigmoid Colon:

Unremarkable

Descending Colon:

Unremarkable

Splenic flexure:

Unremarkable

Transverse Colon:

2 sessile polyp NICE 2 size 0.5 cm s/p cold snare polypectomy (sent pathology as right sided colonic polyp)

Hepatic flexure:

pedunculated polyp NICE 2 size 1 cm s/p hot snare polypectomy with one hemoclip applied

Ascending Colon:

Unremarkable

Appendiceal Orifice:

Unremarkable

Cecum:

3 diminutive sessile polyp NICE 1 size 0.2-0.4 cm s/p cold snare polypectomy (sent pathology as right sided colonic polyp)

Terminal ileum:

Unremarkable

POST-DIAGNOSTIC

K635 Colonic polyp

proctitis

PROCEDURE

4523 Colonoscopy

4542 Polypectomy

Polypectomy with Hot snare Polypectomy with Cold snare Hemoclip 1 pcs.

COMPLICATION : None Complication

ESTIMATED BLOOD LOSS : 2 ml.

BLOOD TRANSFUSION : N/A

PLAN : wait for histopathological result



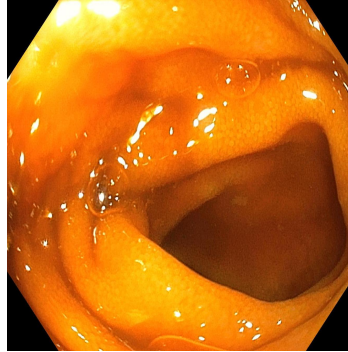

[1]Terminal ileum



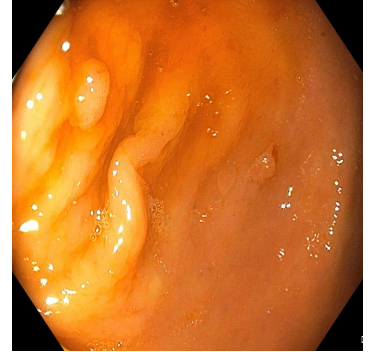

[2]Cecum



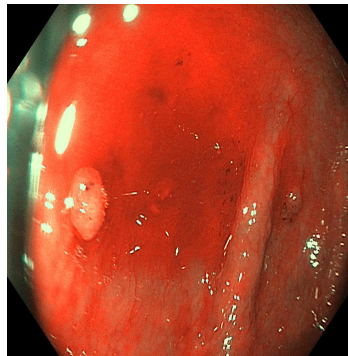

[3]Cecum



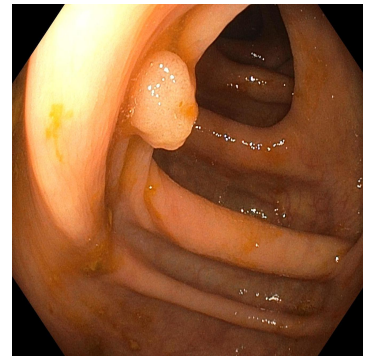

[4]Ascending Colon



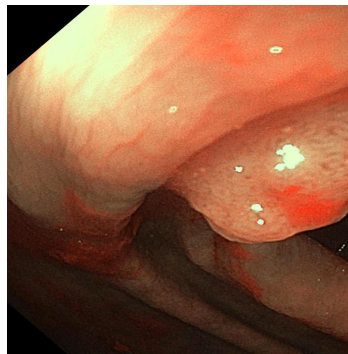

[5]Ascending Colon



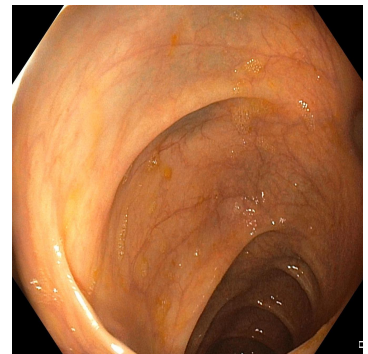

[6]Hepatic flexure



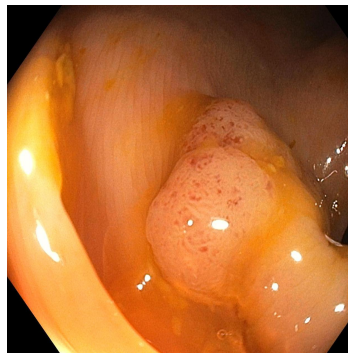

[7]Hepatic flexure



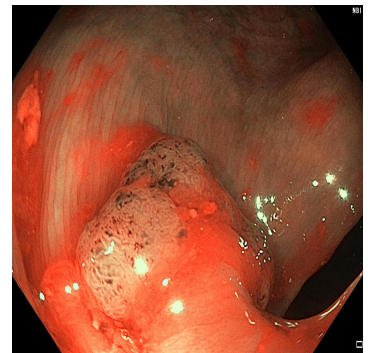

[8]Hepatic flexure

Signature

นพ.สิริชาญ บุศยารัตน์

Reported by EndoCAPTURE



โรงพยาบาลเพชรบูรณ์

203 ถ.สามัคคีชัย หมู่ - ตำบล/แขวง ในเมือง อำเภอ/เขต เมืองเพชรบูรณ์
จังหวัด เพชรบูรณ์ 67000

HN : 0251639

Name : นางคำปุก เสนาก

Gender : หญิง

Age : 65 ปี

Operation Date : 14-06-2568 (16:36:10)

โครงการคัดกรองมะเร็งลำไส้ (Colonoscopy Screening)
Screening Report (Colonoscopy)



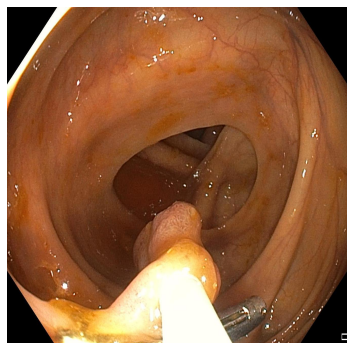

[9] Hepatic flexure



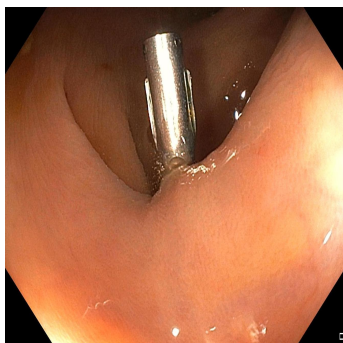

[10] Hepatic flexure



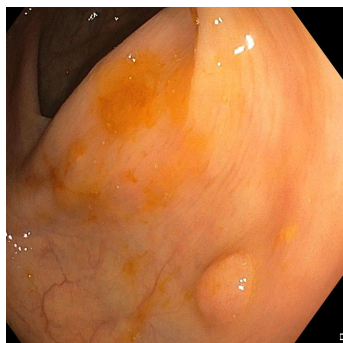

[11] Transverse Colon



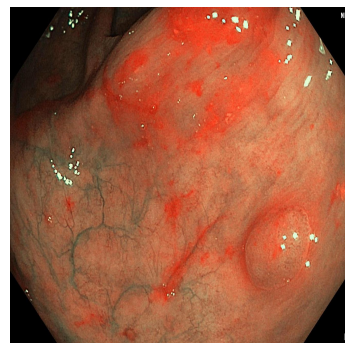

[12] Transverse Colon



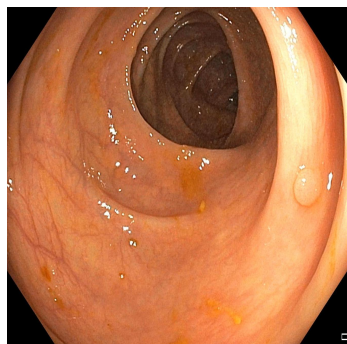

[13] Transverse Colon



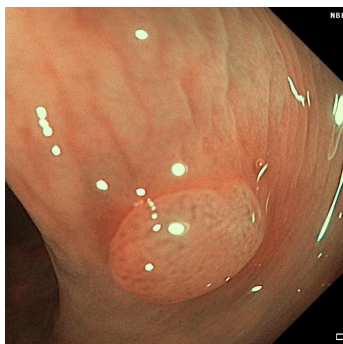

[14] Transverse Colon



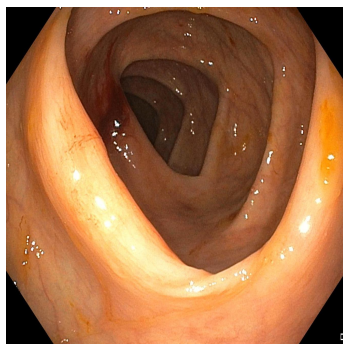

[15] Transverse Colon



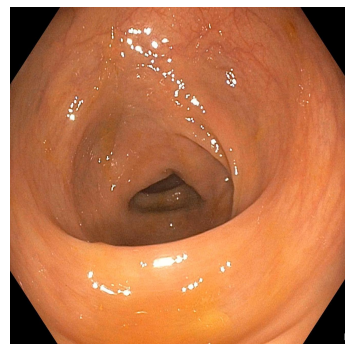

[16] Descending Colon



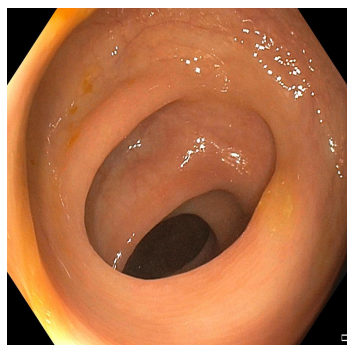

[17] Sigmoid Colon



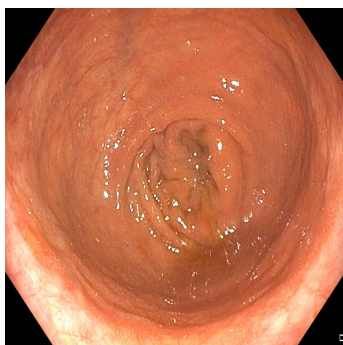

[18] Rectum



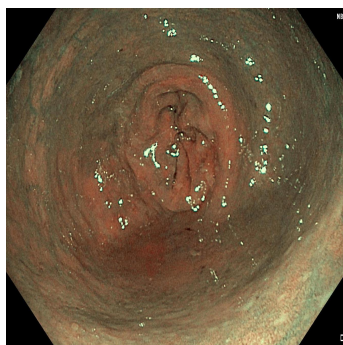

[19] Rectum



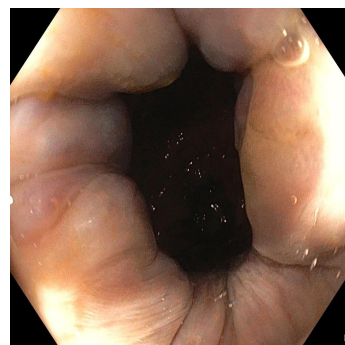

[20] Anal canal

Signature

นพ.ศิริชัย บุตยารัตน์

Reported by EndoCAPTURE