



โรงพยาบาลเพชรบูรณ์

203 ถ.สามัคคีชัย หมู่ - ตำบล/แขวง ในเมือง อำเภอ/เขต เมืองเพชรบูรณ์
จังหวัด เพชรบูรณ์ 67000

HN : 0282967

Name : นางอนงค์ มีคำ

Gender : หญิง

Age : 54 ปี

Operation Date : 14-06-2568 (11:22:59)

โครงการคัดกรองมะเร็งลำไส้ (Colonoscopy Screening)

Screening Report (Colonoscopy)

ENDOSCOPIST

นพ.สิริชาญ บุศยารัตน์

ASSISTANTS

N/A

ATTENDENT

PATIENT IN: 11:22:59

OPERATION TIME : 11:22:59 - 12:28:52 (65 Minutes)

WITHDRAWAL TIME : 11:40:48 - 12:28:52 (48 Minutes)

INSERTION TIME : 11:22:59 - 11:40:48 (17 Minutes)

PLACE :

ENDOSCOPE USED : medica SN 00000 [medica]

BRIEF HISTORY :

INDICATION : Fit Positive

ANESTHESIA : IV sedation

MEDICATION : N/A

Boston Bowel Prep Score : B (SUCCESS)

BOWEL PREPARATION : Good Niflec

TECHNIQUE : air insufflation

FINDINGS:

Anal canal:

Unremarkable

Rectum:

Unremarkable

Sigmoid Colon:

pedunculated polyp NICE 2 size 1 cm s/p clip then hot snare polypectomy, then apply another clip for achieve hemostasis two sessile polyp NICE 2 size 0.5-1 cm s/p cold snare polypectomy

Descending Colon:

sessile polyp NICE size 0.5 cm s/p cold snare polypectomy

Splenic flexure:

Unremarkable

Transverse Colon:

Unremarkable

Hepatic flexure:

Unremarkable

Ascending Colon:

sessile polyp NICE 2 size 0.2-0.5 cm s/p cold snare polypectomy (sent pathology as right sided colonic polyp)

Appendiceal Orifice:

Unremarkable

Cecum:

sessile polyp NICE 2 size 0.4 cm s/p cold snare polypectomy (sent pathology as right sided colonic polyp)

Terminal ileum:

Unremarkable

POST-DIAGNOSTIC

K635 Colonic polyp

PROCEDURE

4523 Colonoscopy

4542 Polypectomy

Hemoclip 2 pcs. Polypectomy with Cold snare

Polypectomy with Hot snare

COMPLICATION : No Immediate Complication

ESTIMATED BLOOD LOSS : 3 ml.

BLOOD TRANSFUSION : N/A

PLAN : wait for histopathological result



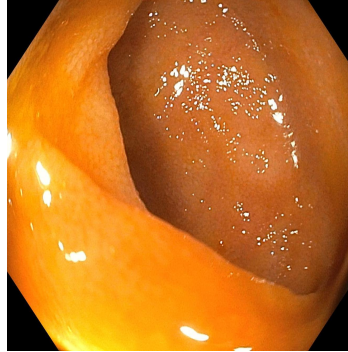

[1]Terminal ileum



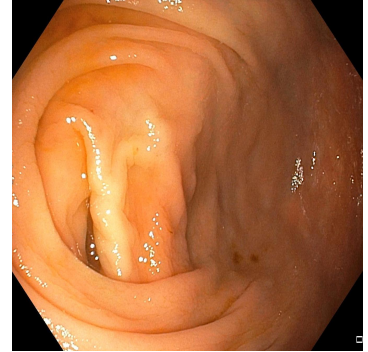

[2]Cecum



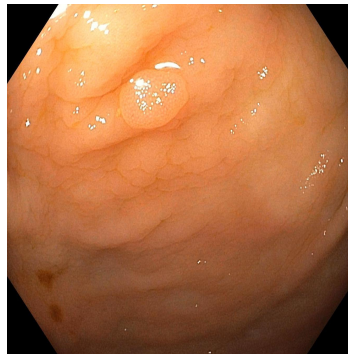

[3]Cecum



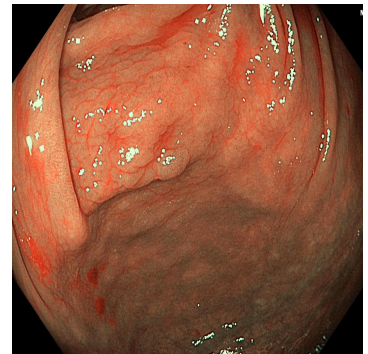

[4]Cecum



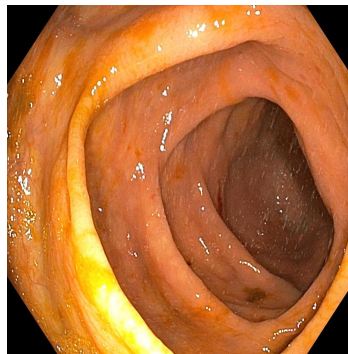

[5]Ascending Colon



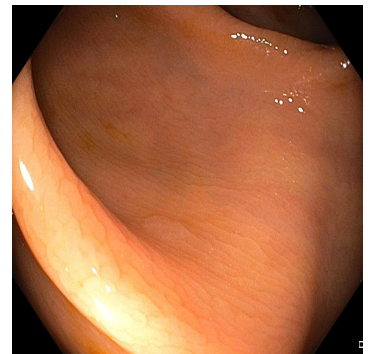

[6]Ascending Colon



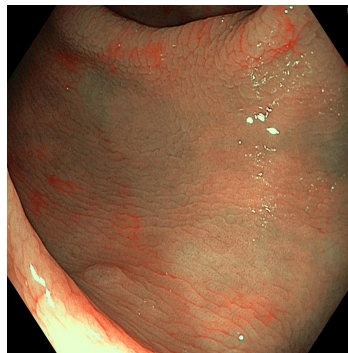

[7]Ascending Colon



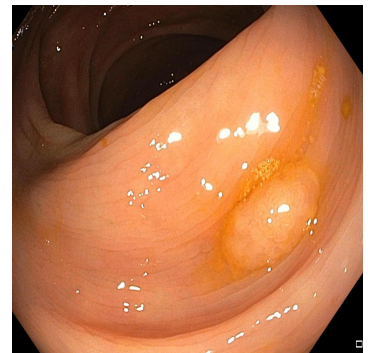

[8]Ascending Colon

Signature

นพ.สิริชาญ บุศยารัตน์

Reported by EndoCAPTURE



โรงพยาบาลเพชรบูรณ์

203 ถ.สามัคคีชัย หมู่ - ตำบล/แขวง ในเมือง อำเภอ/เขต เมืองเพชรบูรณ์
จังหวัด เพชรบูรณ์ 67000

HN : 0282967

Name : นางอนงค์ มีคำ

Gender : หญิง

Age : 54 ปี

Operation Date : 14-06-2568 (11:22:59)

โครงการคัดกรองมะเร็งลำไส้ (Colonoscopy Screening)
Screening Report (Colonoscopy)



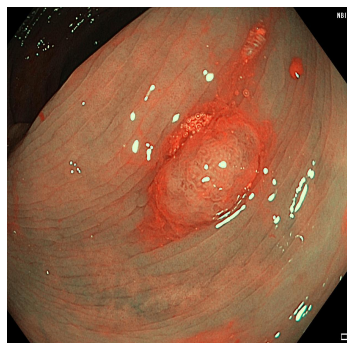

[9] Ascending Colon



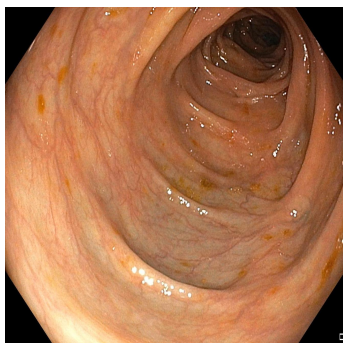

[10] Hepatic flexure



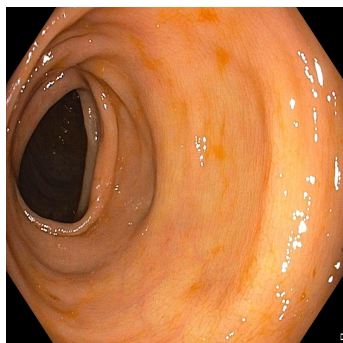

[11] Transverse Colon



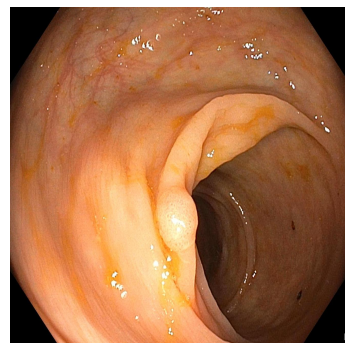

[12] Descending Colon



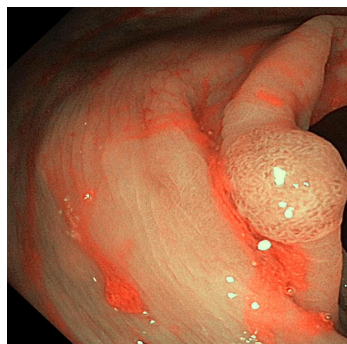

[13] Descending Colon



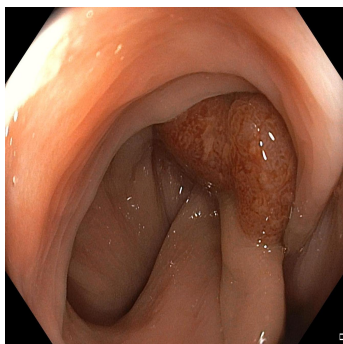

[14] Sigmoid Colon



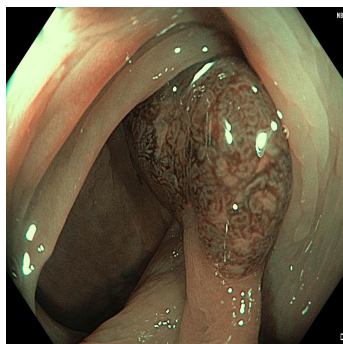

[15] Sigmoid Colon



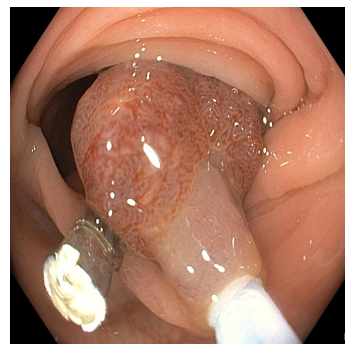

[16] Sigmoid Colon



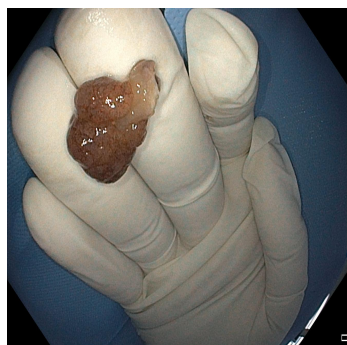

[17] Sigmoid Colon



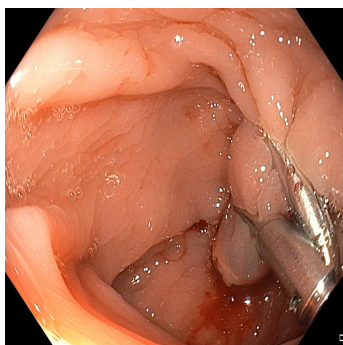

[18] Sigmoid Colon



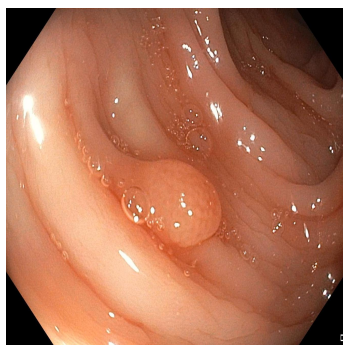

[19] Sigmoid Colon



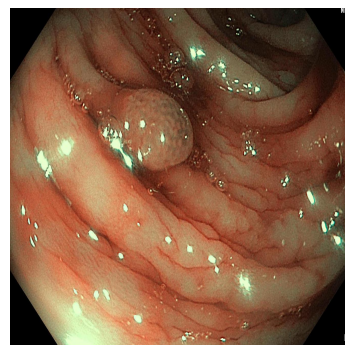

[20] Sigmoid Colon



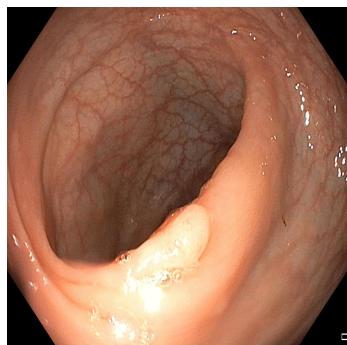

[21] Sigmoid Colon



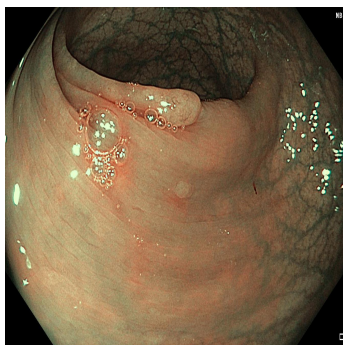

[22] Sigmoid Colon



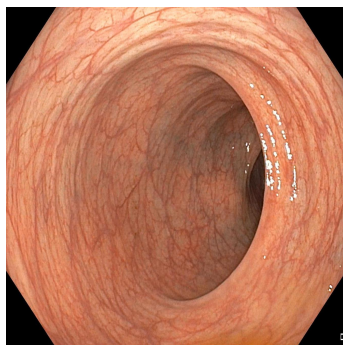

[23] Rectum



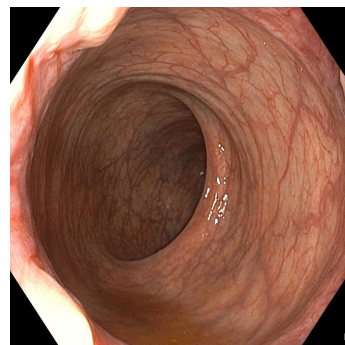

[24] Rectum

Signature

นพ.สิริชาญ บุตยารัตน์

Reported by EndoCAPTURE