



โรงพยาบาลเพชรบูรณ์

203 ถ.สามัคคีชัย หมู่ - ตำบล/แขวง ในเมือง อำเภอ/เขต เมืองเพชรบูรณ์
จังหวัด เพชรบูรณ์ 67000

HN : 0297644

Name : นางสาวกัทธกัม

Gender : หญิง

Age : 62 ปี

Operation Date : 14-06-2568 (14:41:03)

โครงการคัดกรองมะเร็งลำไส้ (Colonoscopy Screening)

Screening Report (Colonoscopy)

ENDOSCOPIST

ASSISTANTS

ATTENDENT

พญ.กัณต์สุดา ปัญจชัยพรสา N/A

PATIENT IN: 14:41:03

OPERATION TIME : 14:41:03 - 15:00:10 (19 Minutes)

WITHDRAWAL TIME : 14:48:05 - 15:00:10 (12 Minutes)

INSERTION TIME : 14:41:03 - 14:48:05 (7 Minutes)

PLACE :

ENDOSCOPE USED : medica SN 00000 [medica]

BRIEF HISTORY : A 62-year-old woman without U/D presented with stool occult blood positive. Colonoscopy was scheduled for evaluation.

INDICATION : Fit Positive

ANESTHESIA : N/A

MEDICATION : N/A

PRE-DIAGNOSTIC : stool occult blood positive

Boston Bowel Prep Score : C (FAILURE)

BOWEL PREPARATION : Fair

TECHNIQUE : None

FINDINGS:

Anal canal:

Internal hemorrhoid gr II without active bleeding

Rectum:

Unremarkable

Sigmoid Colon:

Multiple small outpouching mucosa compatible with diverticulum without active bleeding

Descending Colon:

Unremarkable

Splenic flexure:

Unremarkable

Transverse Colon:

Unremarkable

Hepatic flexure:

Unremarkable

Ascending Colon:

Multiple small outpouching mucosa compatible with diverticulum without active bleeding

Appendiceal Orifice:

Unremarkable

Cecum:

Unremarkable

Terminal ileum:

Unremarkable

POST-DIAGNOSTIC

K573 Diverticulitis/Diverticulosis/Diverticulum

I842 Internal hemorrhoids without

complication

PROCEDURE

4523 Colonoscopy

COMPLICATION : No Immediate Complication

ESTIMATED BLOOD LOSS : N/A

BLOOD TRANSFUSION : N/A

PLAN : Routine CRC screening in 10 years



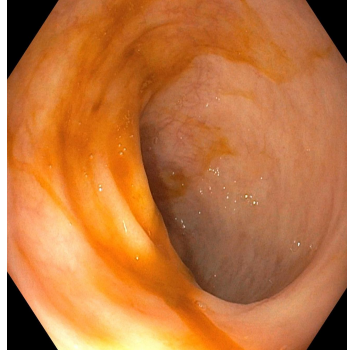

[1]Terminal ileum



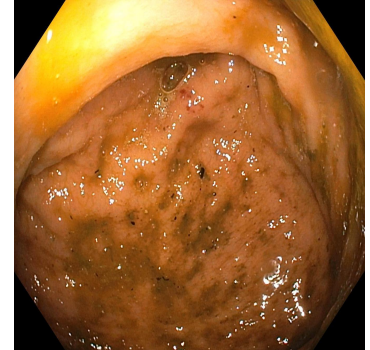

[2]Cecum



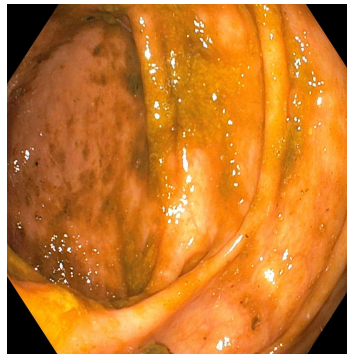

[3]Cecum



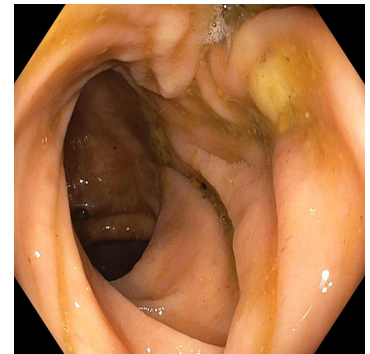

[4]Ascending Colon



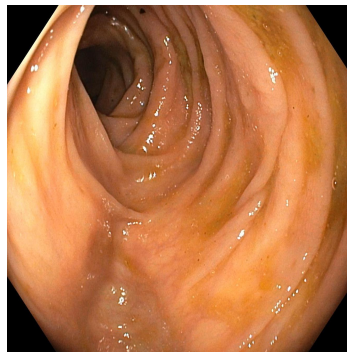

[5]Ascending Colon



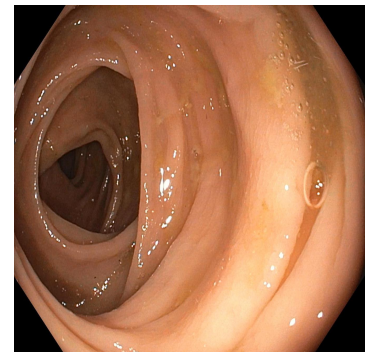

[6]Transverse Colon



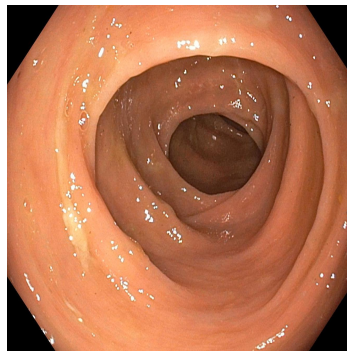

[7]Transverse Colon



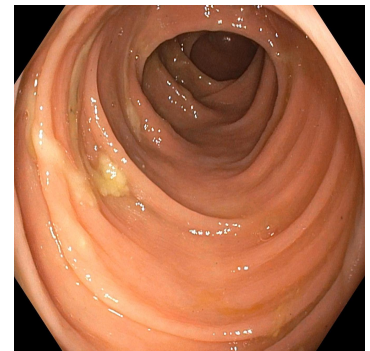

[8]Transverse Colon

Signature

พญ.กัณต์สุดา ปัญจชัยพรสา

Reported by EndoCAPTURE



โรงพยาบาลเพชรบูรณ์

203 ถ.สามัคคีชัย หมู่ - ตำบล/แขวง ในเมือง อำเภอ/เขต เมืองเพชรบูรณ์
จังหวัด เพชรบูรณ์ 67000

HN : 0297644

Name : นางสาวด ทับแถม

Gender : หญิง

Age : 62 ปี

Operation Date : 14-06-2568 (14:41:03)

โครงการคัดกรองมะเร็งลำไส้ (Colonoscopy Screening)
Screening Report (Colonoscopy)



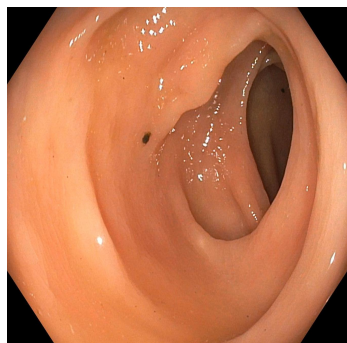

[9] Descending Colon



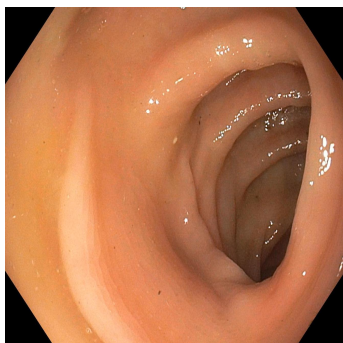

[10] Descending Colon



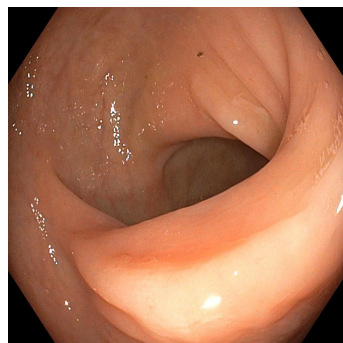

[11] Sigmoid Colon



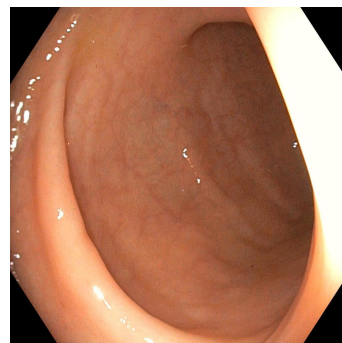

[12] Sigmoid Colon



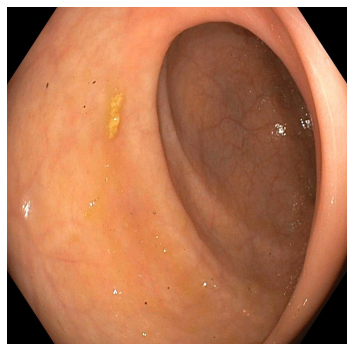

[13] Sigmoid Colon



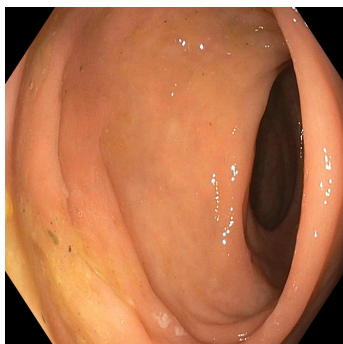

[14] Sigmoid Colon



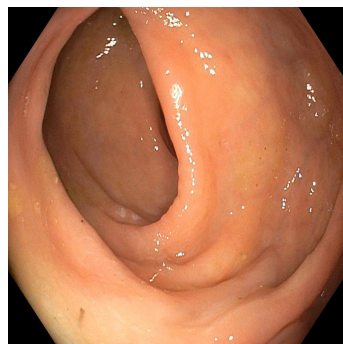

[15] Rectum



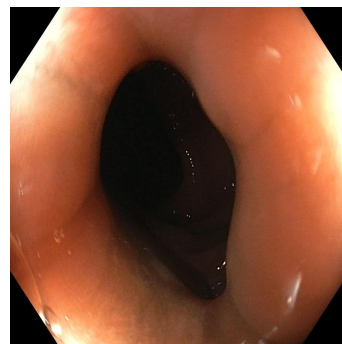

[16] Anal canal



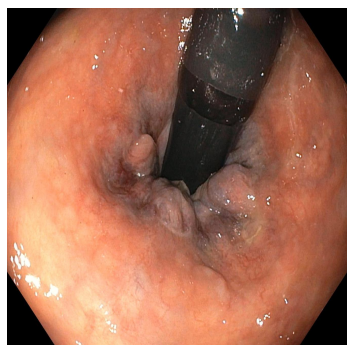

[17] Anal canal

Signature

พญ.กัณต์สุดา ปัญจชัยพสว

Reported by EndoCAPTURE