



โรงพยาบาลเพชรบูรณ์

203 ถ.สามัคคีชัย หมู่ - ตำบล/แขวง ในเมือง อำเภอ/เขต เมืองเพชรบูรณ์
จังหวัด เพชรบูรณ์ 67000

HN : 0321363

Name : นางสาวรณ คำจัน

Gender : หญิง

Age : 64 ปี

Operation Date : 14-06-2568 (11:14:33)

โครงการคัดกรองมะเร็งลำไส้ (Colonoscopy Screening)

Screening Report (Colonoscopy)

ENDOSCOPIST

พญกัณต์สุดา ปัญจชัยพสว

ASSISTANTS

N/A

ATTENDENT

PATIENT IN: 11:14:33

OPERATION TIME : 11:14:33 - 11:54:11 (39 Minutes)

WITHDRAWAL TIME : 11:20:02 - 11:54:11 (34 Minutes)

INSERTION TIME : 11:14:33 - 11:20:02 (5 Minutes)

PLACE :

ENDOSCOPE USED : medica SN 00000 [medica]

BRIEF HISTORY : A 64-year-old woman without U/D presented with stool occult blood positive. Colonoscopy was scheduled for evaluation.

INDICATION : Fit Positive

ANESTHESIA : IV sedation

MEDICATION : N/A

PRE-DIAGNOSTIC : stool occult blood positive

Boston Bowel Prep Score : B (SUCCESS)

BOWEL PREPARATION : Fair Swiff 2000 ml

TECHNIQUE : None

FINDINGS:

Anal canal:

Unremarkable

Rectum:

Unremarkable

Sigmoid Colon:

One pedunculated polyp NICE II size 1 cm S/P cold snear polypectomy. Three hemoclips was applied to control bleeding

Descending Colon:

Unremarkable

Splenic flexure:

Unremarkable

Transverse Colon:

One sessile polyp NICE I size 0.4 cm S/P cold snear polypectomy

Hepatic flexure:

Unremarkable

Ascending Colon:

Small outpouching mucosa compatible with diverticulum without active bleeding

Appendiceal Orifice:

Unremarkable

Cecum:

Unremarkable

Terminal ileum:

Unremarkable

POST-DIAGNOSTIC

K635 Colonic polyp

K573 Diverticulitis/Diverticulosis/Diverticulum

PROCEDURE

4523 Colonoscopy

4542 Polypectomy

Hemoclip 3 pcs.

SPECIMEN : polyp at transverse colon and sigmoid colon 2 Bottle

COMPLICATION : No Immediate Complication

ESTIMATED BLOOD LOSS : N/A

BLOOD TRANSFUSION : N/A

PLAN : Await for tissue pathology



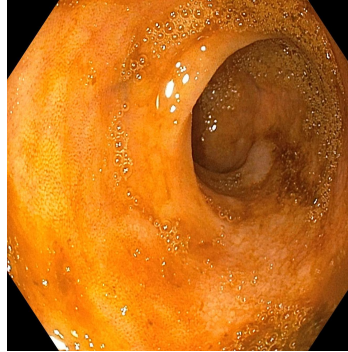

[1]Terminal ileum



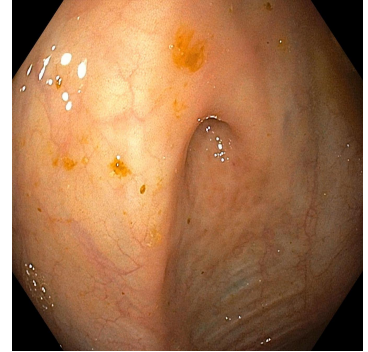

[2]Cecum



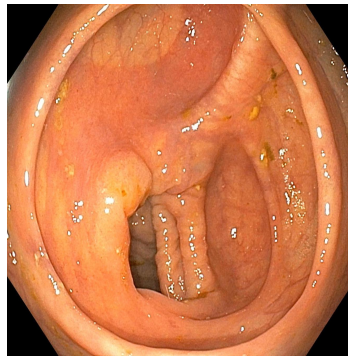

[3]Ascending Colon



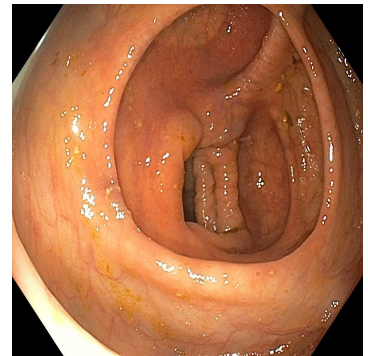

[4]Ascending Colon



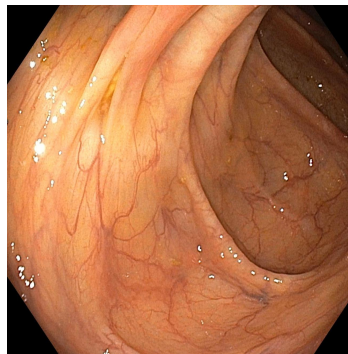

[5]Ascending Colon



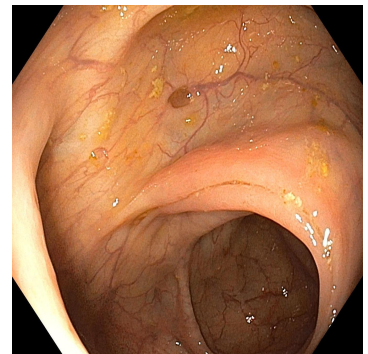

[6]Ascending Colon



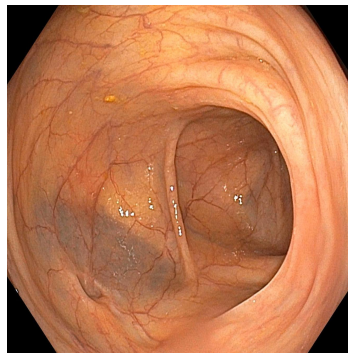

[7]Hepatic flexure



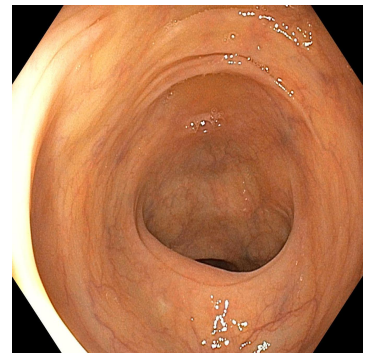

[8]Transverse Colon

Signature

[Signature]

พญกัณต์สุดา ปัญจชัยพสว

Reported by EndoCAPTURE



โรงพยาบาลเพชรบูรณ์

203 ถ.สามัคคีชัย หมู่ - ตำบล/แขวง ในเมือง อำเภอ/เขต เมืองเพชรบูรณ์
จังหวัด เพชรบูรณ์ 67000

HN : 0321363

Name : นางสาวรณ คำจัน

Gender : หญิง

Age : 64 ปี

Operation Date : 14-06-2568 (11:14:33)

โครงการคัดกรองมะเร็งลำไส้ (Colonoscopy Screening)
Screening Report (Colonoscopy)



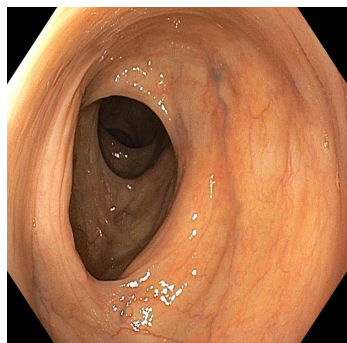

[9] Transverse Colon



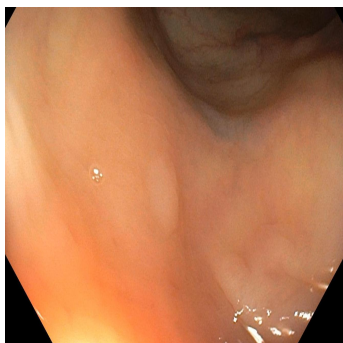

[10] Transverse Colon



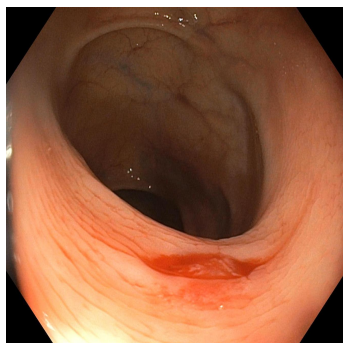

[11] Transverse Colon
S/P polypectomy



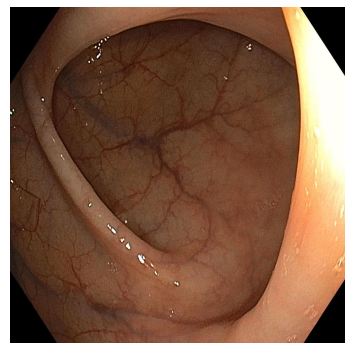

[12] Descending Colon



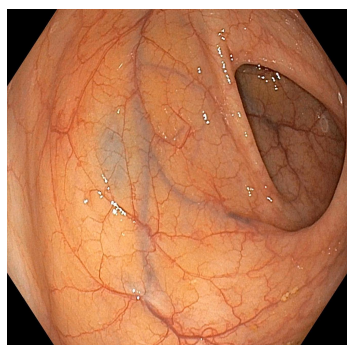

[13] Descending Colon



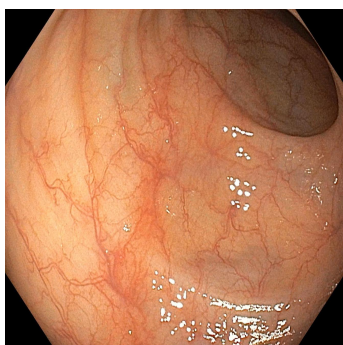

[14] Descending Colon



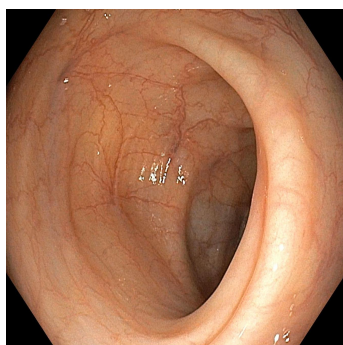

[15] Descending Colon



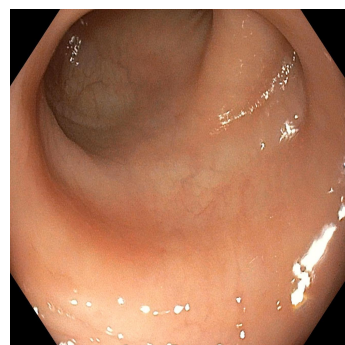

[16] Sigmoid Colon



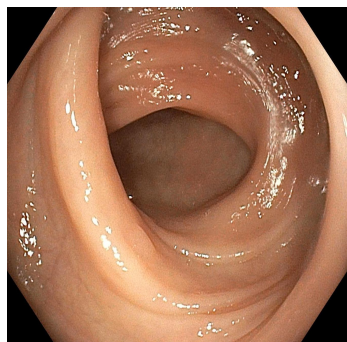

[17] Sigmoid Colon



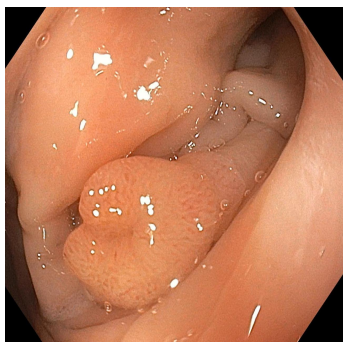

[18] Sigmoid Colon



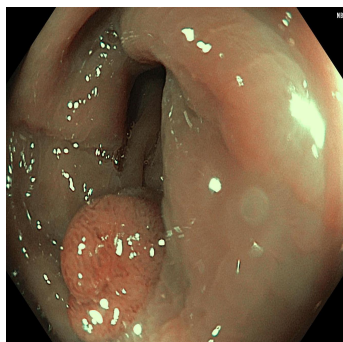

[19] Sigmoid Colon



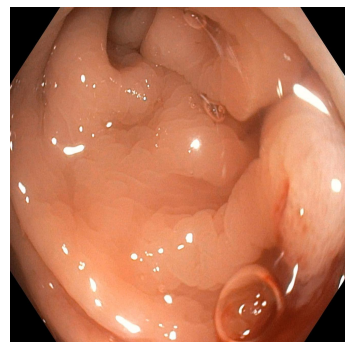

[20] Sigmoid Colon
S/P polypectomy



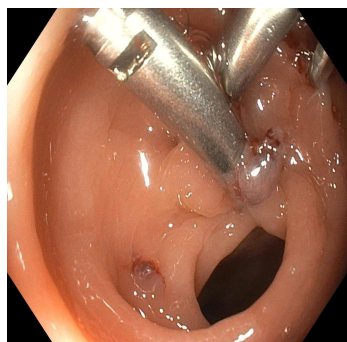

[21] Sigmoid Colon
S/P hemoclips



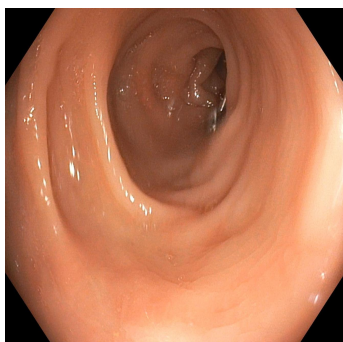

[22] Sigmoid Colon



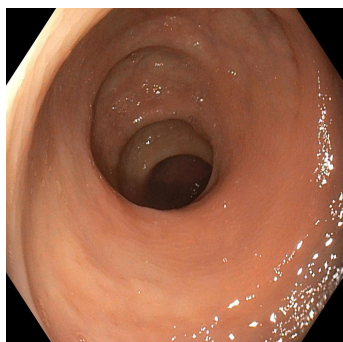

[23] Rectum



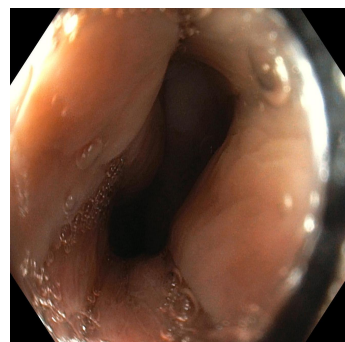

[24] Anal canal

Signature

พญกัณต์สุดา ปัญจชัยพสว

Reported by EndoCAPTURE



โรงพยาบาลเพชรบูรณ์

203 ถ.สามัคคีชัย หมู่ - ตำบล/แขวง ในเมือง อำเภอ/เขต เมืองเพชรบูรณ์
จังหวัด เพชรบูรณ์ 67000

HN : 0321363

Name : นางสาวรณ คำจัน

Gender : หญิง

Age : 64 ปี

Operation Date : 14-06-2568 (11:14:33)

โครงการคัดกรองมะเร็งลำไส้ (Colonoscopy Screening)

Screening Report (Colonoscopy)



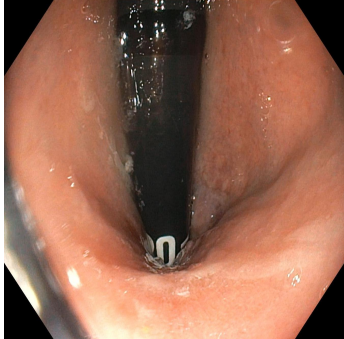

[25] Anal canal

Signature

พญกนิต์สุดา ปิยะชัยพสว

Reported by EndoCAPTURE