



โรงพยาบาลเพชรบูรณ์

203 ถ.สามัคคีชัย หมู่ - ตำบล/แขวง ในเมือง อำเภอ/เขต เมืองเพชรบูรณ์
จังหวัด เพชรบูรณ์ 67000

HN : 0325303

Name : นายเฉลิมพล เลียบสีอระกูล

Gender : ชาย

Age : 68 ปี

Operation Date : 14-06-2568 (17:13:32)

โครงการคัดกรองมะเร็งลำไส้ (Colonoscopy Screening)

Screening Report (Colonoscopy)

ENDOSCOPIST

ASSISTANTS

ATTENDENT

นพ.วรวัฒน์ แสงวิภาสณภาพ N/A

PATIENT IN: 17:13:32

OPERATION TIME : 17:13:32 - 18:40:57 (87
Minutes)

WITHDRAWAL TIME : 17:20:50 - 18:40:57 (80
Minutes)

INSERTION TIME : 17:13:32 - 17:20:50 (7 Minutes
)

PLACE :

ENDOSCOPE USED : medica SN 00000 [medica]

BRIEF HISTORY :

INDICATION : Fit Positive

ANESTHESIA : N/A

MEDICATION : N/A

Boston Bowel Prep Score : D (**FAILURE**)

BOWEL PREPARATION : Poor NIFLEC

TECHNIQUE : None

FINDINGS:

Anal canal:

Normal

Rectum:

Normal

Sigmoid Colon:

Seven, 0.5-2.5 cm-sized
sessile polyps (NICE I, II)
were seen, CSP was done.

Descending Colon:

Three, 0.5, 0.5 and 1 cm-
sized sessile polyps
(NICEII) were seen. CSP
was done.

Splenic flexure:

Normal

Transverse Colon:

Two, 0.5 and 1 cm-sized
sessile polyps (NICEII)
were seen. CSP was done.

Hepatic flexure:

Two, 0.5 and 1 cm-sized
sessile polyps (NICEII)
were seen. CSP was done.

Ascending Colon:

Six, 0.5-1 cm-sized sessile
polyps (NICEI, II) were
seen. CSP was done.

Appendiceal Orifice:

Normal

Cecum:

Normal

Terminal ileum:

Normal

POST-DIAGNOSTIC

K635 Colonic polyp

K573 Diverticulitis/Diverticulosis/Diverticulum

PROCEDURE

Polypectomy with Cold snare Hemoclip 5 pcs.

SPECIMEN : As above Bottle

COMPLICATION : No Immediate Complication

ESTIMATED BLOOD LOSS : N/A

BLOOD TRANSFUSION : N/A

PLAN : N/A



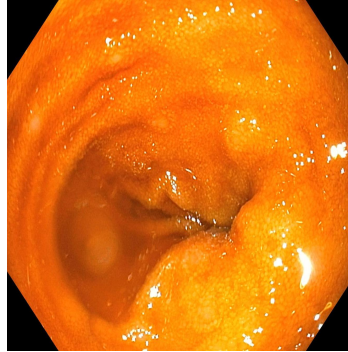

[1]Terminal ileum



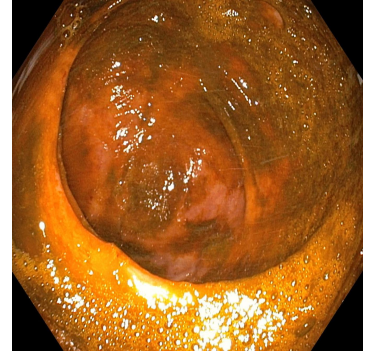

[2]Cecum



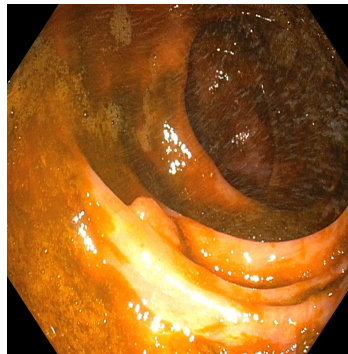

[3]Ascending Colon



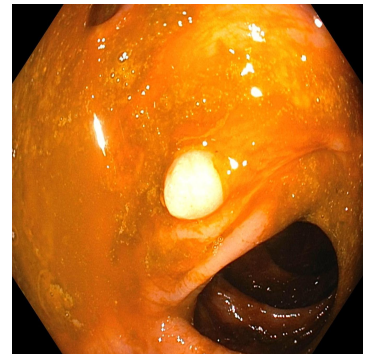

[4]Ascending Colon



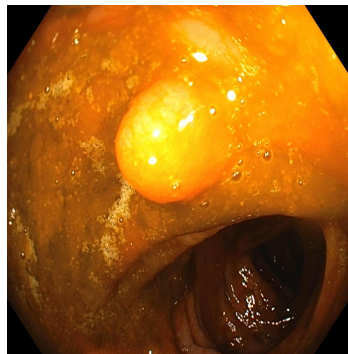

[5]Ascending Colon



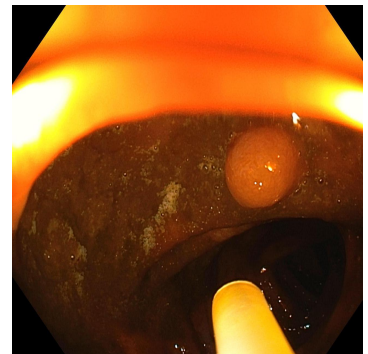

[6]Ascending Colon



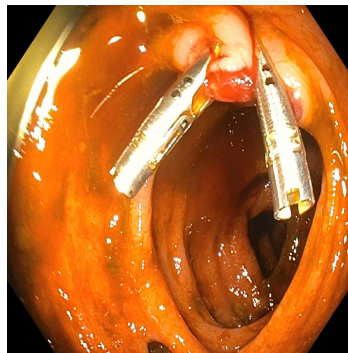

[7]Hepatic flexure



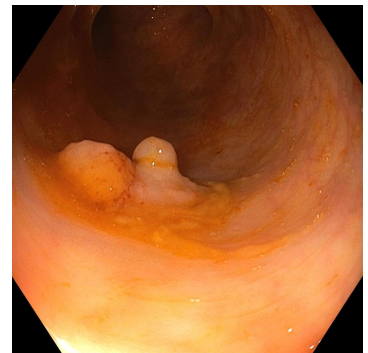

[8]Splenic flexure

Signature _____ นพ.วรวัฒน์ แสงวิภาสณภาพ

Reported by EndoCAPTURE



โรงพยาบาลเพชรบูรณ์

203 ถ.สามัคคีชัย หมู่ - ตำบล/แขวง ในเมือง อำเภอ/เขต เมืองเพชรบูรณ์
จังหวัด เพชรบูรณ์ 67000

HN : 0325303

Name : นายเฉลิมพล เลียบสีอตระกุล

Gender : ชาย

Age : 68 ปี

Operation Date : 14-06-2568 (17:13:32)

โครงการคัดกรองมะเร็งลำไส้ (Colonoscopy Screening)
Screening Report (Colonoscopy)



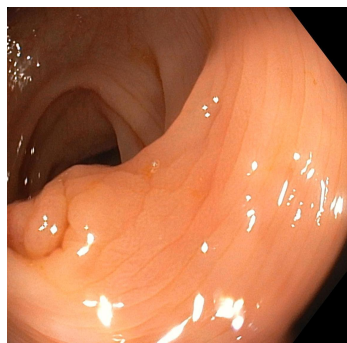

[9] Descending Colon



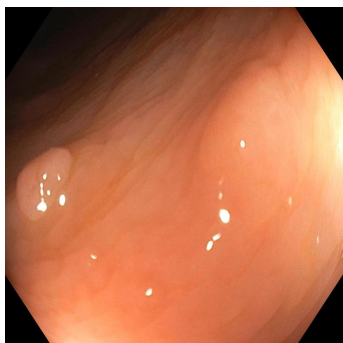

[10] Descending Colon



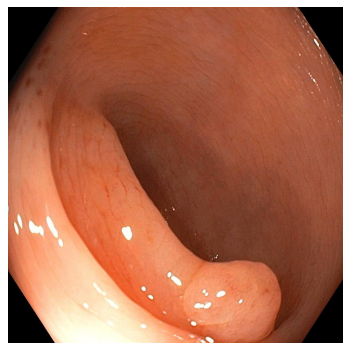

[11] Splenic flexure



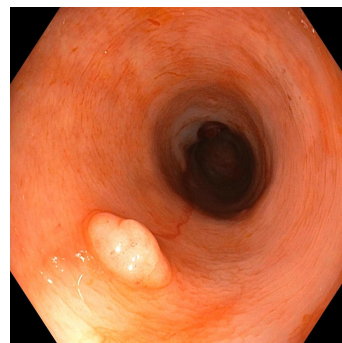

[12] Descending Colon



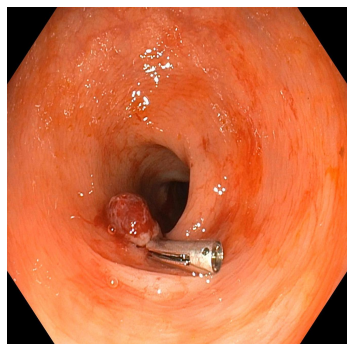

[13] Sigmoid Colon



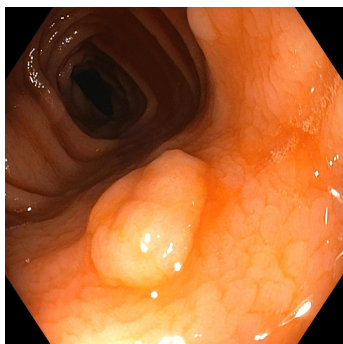

[14] Sigmoid Colon



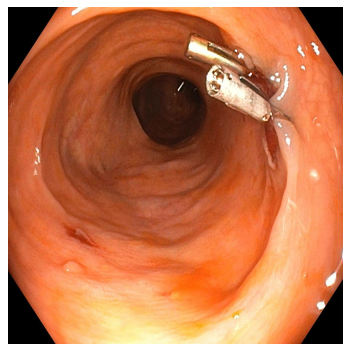

[15] Sigmoid Colon



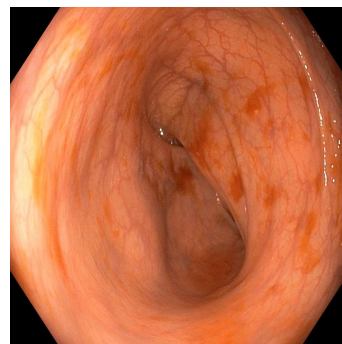

[16] Rectum



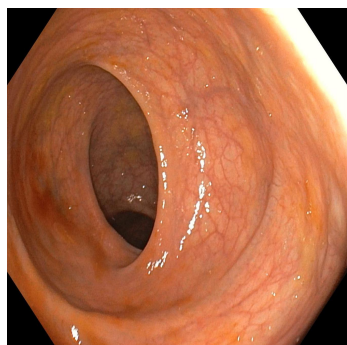

[17] Rectum



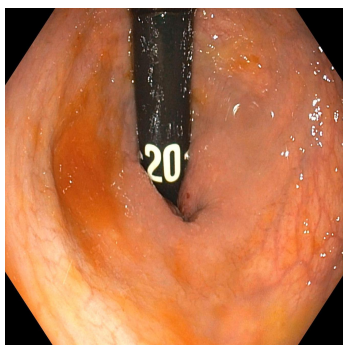

[18] Rectum

Signature _____ นพ.วรวัฒน์ แสงวิภาสทภาพ

Reported by EndoCAPTURE