



โรงพยาบาลเพชรบูรณ์

203 ถ.สามัคคีชัย หมู่ - ตำบล/แขวง ในเมือง อำเภอ/เขต เมืองเพชรบูรณ์
จังหวัด เพชรบูรณ์ 67000

HN : 0339350

Name : นายสัมฤทธิ์ พลจันทร์

Gender : ชาย

Age : 54 ปี

Operation Date : 14-06-2568 (16:08:48)

โครงการคัดกรองมะเร็งลำไส้ (Colonoscopy Screening)

Screening Report (Colonoscopy)

ENDOSCOPIST

พญ.กัณต์สุดา ปัญจชัยพสว N/A

ASSISTANTS

ATTENDENT

PATIENT IN: 16:08:48

OPERATION TIME : 16:08:48 - 17:09:21 (60 Minutes)

WITHDRAWAL TIME : 16:14:12 - 17:09:21 (55 Minutes)

INSERTION TIME : 16:08:48 - 16:14:12 (5 Minutes)

PLACE :

ENDOSCOPE USED : medica SN 00000 [medica]

BRIEF HISTORY : A 54-year-old man without U/D presented with stool occult blood positive. Colonoscopy was scheduled for evaluation.

INDICATION : Fit Positive

ANESTHESIA : N/A

MEDICATION : N/A

PRE-DIAGNOSTIC : stool occult blood positive

Boston Bowel Prep Score : C (FAILURE)

BOWEL PREPARATION : Fair Swiff

TECHNIQUE : None

FINDINGS:

Anal canal:

Unremarkable

Rectum:

Two sessile polyp NICE II size 0.5-1 cm S/p cold snear polypectomy. Two hemoclips was applied to control bleeding

Sigmoid Colon:

One large pedunculated polyp NICE III size 4 cm S/P hot snear polypectomy. Five hemoclips was applied to prophylaxis bleeding. Another two sessile polyp NICE I size 0.5 cm S/p cold snear polypectomy. Multiple outpouching mucosa compatible with diverticulum without active bleeding

Descending Colon:

Two sessile polyp NICE I size 0.5 cm S/p cold snear polypectomy

Splenic flexure:

Unremarkable

Transverse Colon:

Unremarkable

Hepatic flexure:

Unremarkable

Ascending Colon:

Multiple outpouching mucosa compatible with diverticulum without active bleeding

Appendiceal Orifice:

Unremarkable

Cecum:

Unremarkable

Terminal ileum:

Unremarkable

POST-DIAGNOSTIC

K635 Colonic polyp

K573 Diverticulitis/Diverticulosis/Diverticulum

PROCEDURE

4523 Colonoscopy

4542 Polypectomy

Hemoclip 7 pcs.

SPECIMEN : descending, sigmoid, rectum polyp 4 Bottle

COMPLICATION : No Immediate Complication

ESTIMATED BLOOD LOSS : N/A

BLOOD TRANSFUSION : N/A

PLAN : Await for tissue pathology



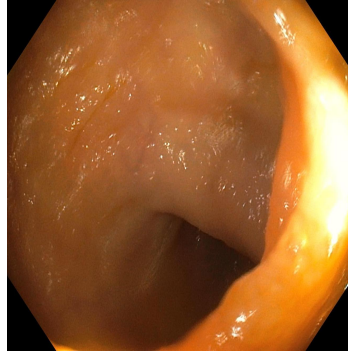

[1]Terminal ileum



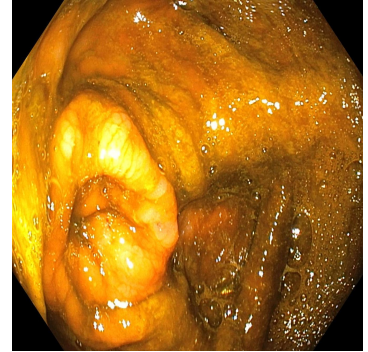

[2]Cecum



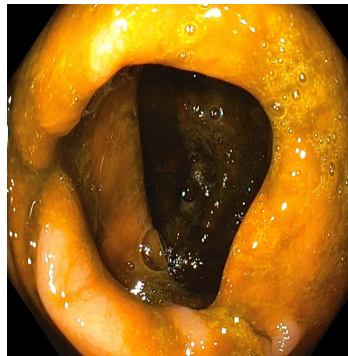

[3]Ascending Colon



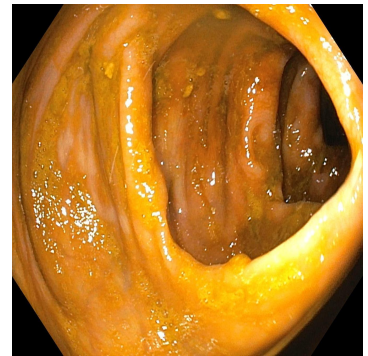

[4]Ascending Colon



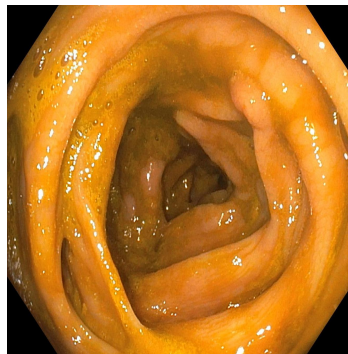

[5]Ascending Colon



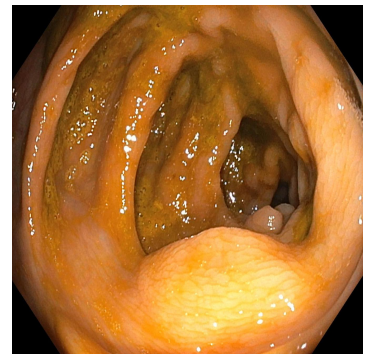

[6]Ascending Colon



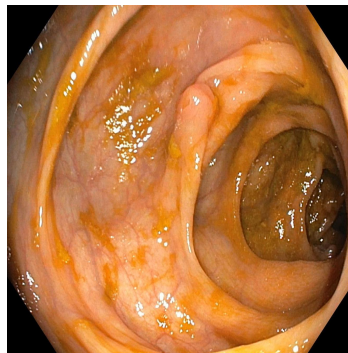

[7]Hepatic flexure



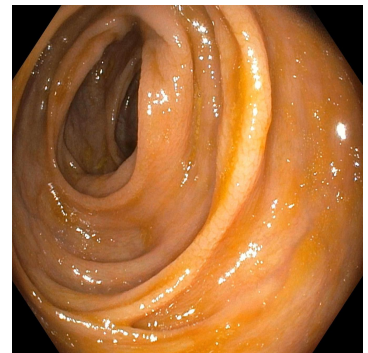

[8]Transverse Colon

Signature _____ พญ.กัณต์สุดา ปัญจชัยพสว

Reported by EndoCAPTURE



โรงพยาบาลเพชรบูรณ์

203 ถ.สามัคคีชัย หมู่ - ตำบล/แขวง ในเมือง อำเภอ/เขต เมืองเพชรบูรณ์
จังหวัด เพชรบูรณ์ 67000

HN : 0339350

Name : นายสัมฤทธิ์ พลจันทร์

Gender : ชาย

Age : 54 ปี

Operation Date : 14-06-2568 (16:08:48)

โครงการคัดกรองมะเร็งลำไส้ (Colonoscopy Screening)
Screening Report (Colonoscopy)



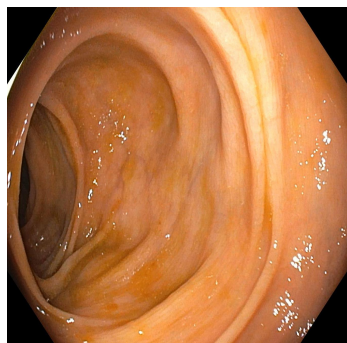

[9] Transverse Colon



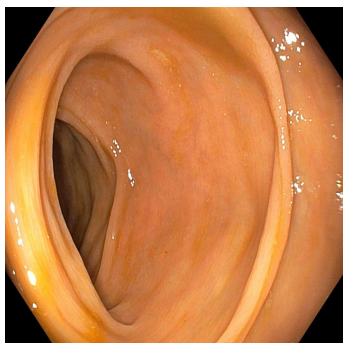

[10] Transverse Colon



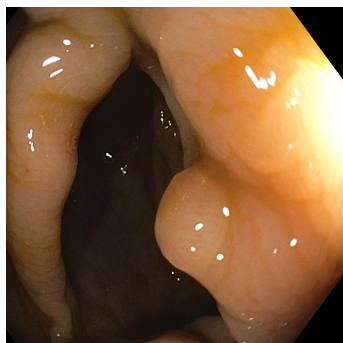

[11] Descending Colon



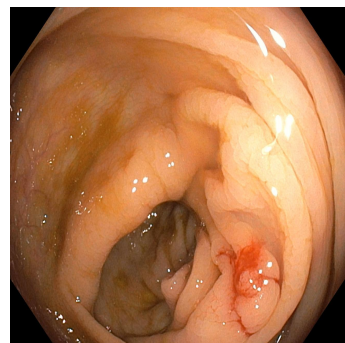

[12] Descending Colon
S/P polypectomy



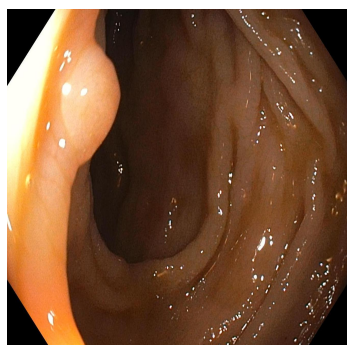

[13] Descending Colon



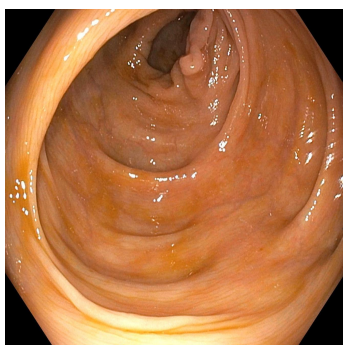

[14] Descending Colon



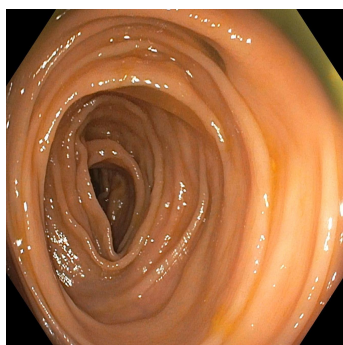

[15] Descending Colon



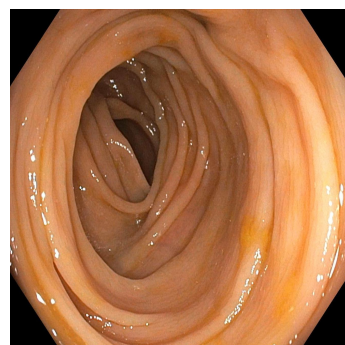

[16] Descending Colon



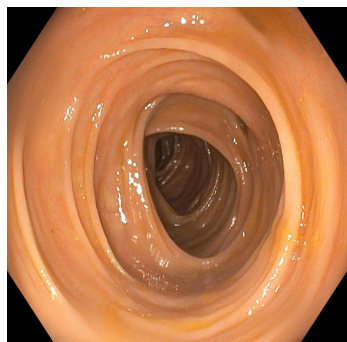

[17] Descending Colon



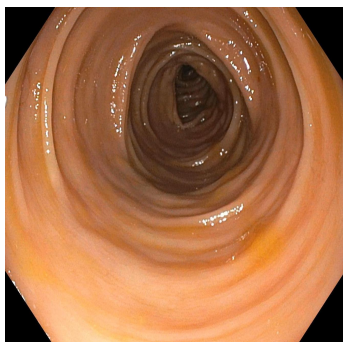

[18] Descending Colon



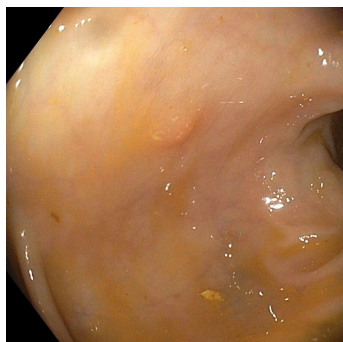

[19] Sigmoid Colon



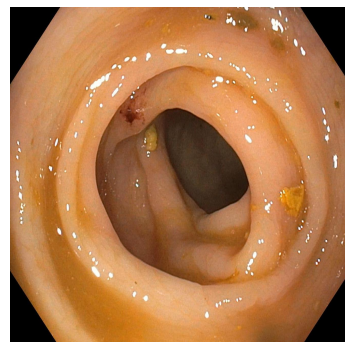

[20] Sigmoid Colon
S/P polypectomy



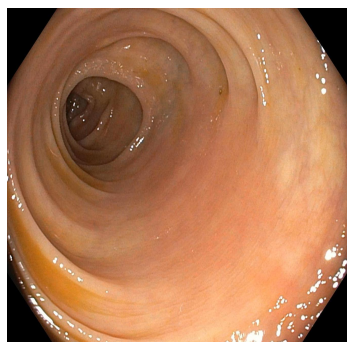

[21] Sigmoid Colon



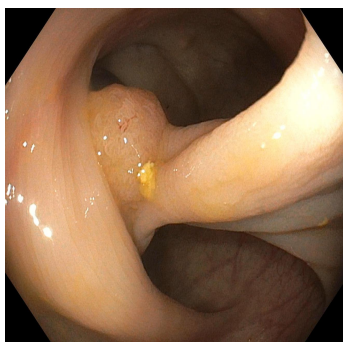

[22] Sigmoid Colon
25 cm from AV



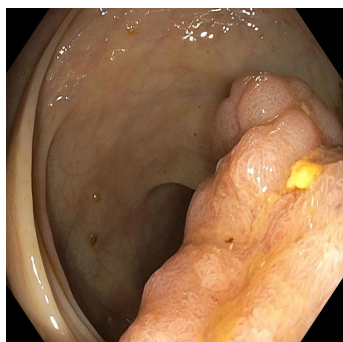

[23] Sigmoid Colon
25 cm from AV

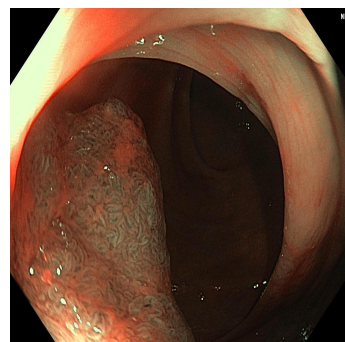

[24] Sigmoid Colon
25 cm from AV

Signature _____ พญ.กัณต์สุตา ปัญจชัยพสว

Reported by EndoCAPTURE

โครงการคัดกรองมะเร็งลำไส้ (Colonoscopy Screening)
Screening Report (Colonoscopy)



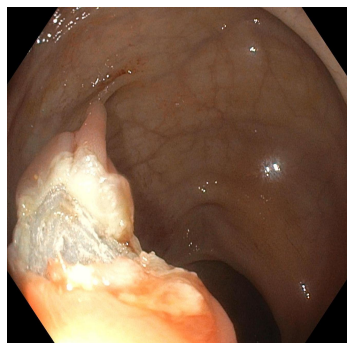

[25] Sigmoid Colon
S/P polypectomy



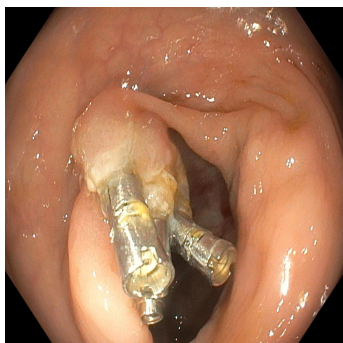

[26] Sigmoid Colon
S/P hemoclip



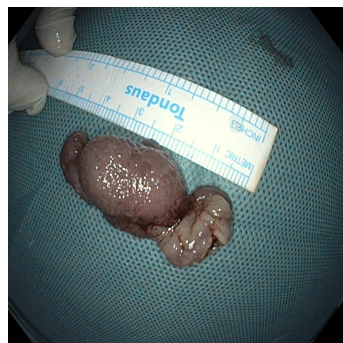

[27] Sigmoid polyp



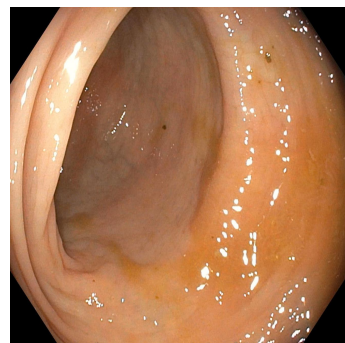

[28] Sigmoid Colon



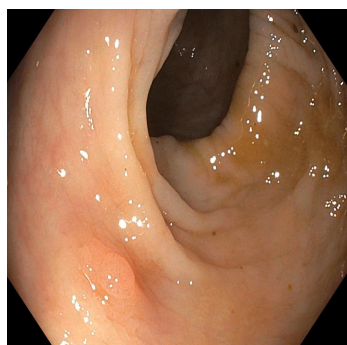

[29] Sigmoid Colon



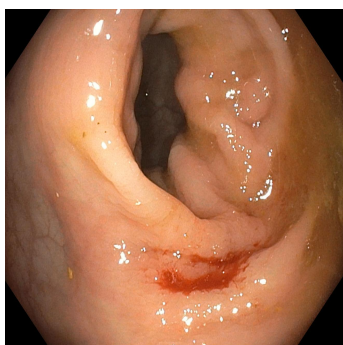

[30] Sigmoid Colon
S/P polypectomy



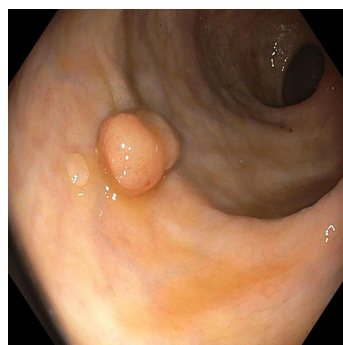

[31] Rectum



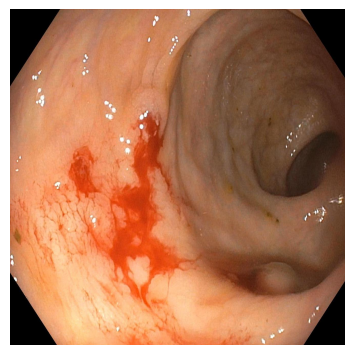

[32] Rectum
S/P polypectomy



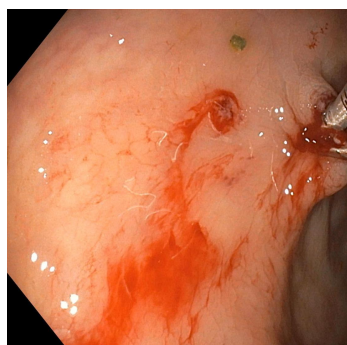

[33] Rectum
S/P hemoclips



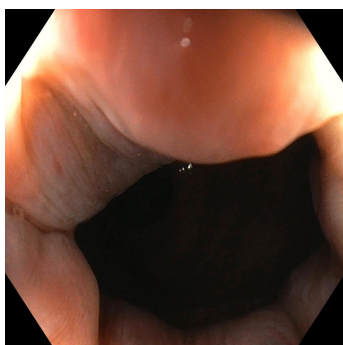

[34] Anal canal



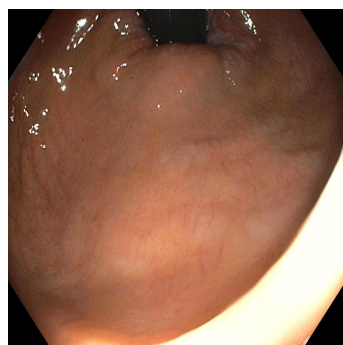

[35] Anal canal