โรงพยาบาลเพชรบูรณ์
203 ถ.สามัคคีชัย หมู่ - ตำบล/แขวง ในเมือง อำเภอ/เขต เมืองเพชรบูรณ์ จังหวัด เพชรบูรณ์ 67000

HN : 0339350
Name : นายสัมฤทธิ์ ผลจันทร์
Gender : ชาย
Age : 54 ปี
Operation Date : 14-06-2568 (16:08:48)

โครงการคัดกรองมะเร็งลำไส้ (Colonoscopy Screening)
Screening Report (Colonoscopy)

ENDOSCOPIST พญ.กันต์สุดา ปัญจชัยพรพล
ASSISTANTS N/A
ATTENDENT

PATIENT IN: 16:08:48
OPERATION TIME : 16:08:48 - 17:09:21 (60 Minutes)
WITHDRAWAL TIME : 16:14:12 - 17:09:21 (55 Minutes)
INSERTION TIME : 16:08:48 - 16:14:12 (5 Minutes)
PLACE :
ENDOSCOPE USED : medica SN 00000 [medica]
BRIEF HISTORY : A 54-year-old man without U/D presented with stool occult blood positive. Colonoscopy was scheduled for evaluation.
INDICATION : Fit Positive
ANESTHESIA : N/A
MEDICATION : N/A
PRE-DIAGNOSTIC : stool occult blood positive
Boston Bowel Prep Score : C (**FAILURE**)
BOWEL PREPARATION : Fair Swiff
TECHNIQUE : None
FINDINGS:

Anal canal:	Unremarkable
Rectum:	Two sessile polyp NICE II size 0.5-1 cm S/p cold snear polypectomy. Two hemoclips was applied to control bleeding
Sigmoid Colon:	One large pedunculated polyp NICE III size 4 cm S/P hot snear polypectomy. Five hemoclips was applied to prophylaxis bleeding. Another two sessile polyp NICE I size 0.5 cm S/p cold snear polypectomy. Multiple outpouching mucosa compatible with diverticulum without active bleeding
Descending Colon:	Two sessile polyp NICE I size 0.5 cm S/p cold snear polypectomy
Splenic flexure:	Unremarkable
Transverse Colon:	Unremarkable
Hepatic flexure:	Unremarkable
Ascending Colon:	Multiple outpouching mucosa compatible with diverticulum without active bleeding
Appendiceal Orifice:	Unremarkable
Cecum:	Unremarkable
Terminal ileum:	Unremarkable

POST-DIAGNOSTIC
K635 Colonic polyp
K573 Diverticulitis/Diverticulosis/Diverticulum
PROCEDURE
4523 Colonoscopy
4542 Polypectomy
Hemoclip 7 pcs.
SPECIMEN : descending, sigmoid, rectum polyp 4 Bottle
COMPLICATION : No Immediate Complication
ESTIMATED BLOOD LOSS : N/A
BLOOD TRANSFUSION : N/A
PLAN : Await for tissue pathology

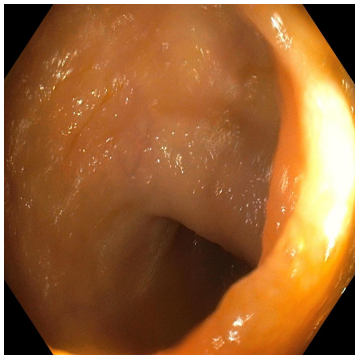
[1]Terminal ileum

[2]Cecum

[3]Ascending Colon

[4]Ascending Colon

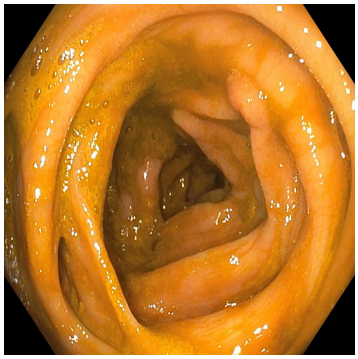
[5]Ascending Colon

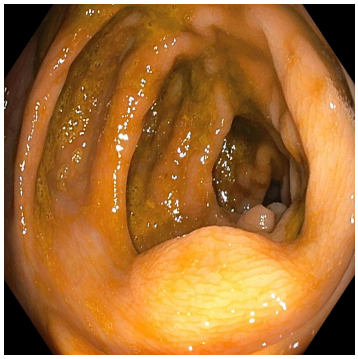
[6]Ascending Colon

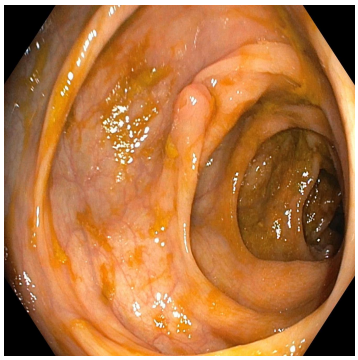
[7]Hepatic flexure

[8]Transverse Colon

Signature พญ.กันต์สุดา ปัญจชัยพรพล **Reported by EndoCAPTURE**

โครงการคัดกรองมะเร็งลำไส้ (Colonoscopy Screening)
Screening Report (Colonoscopy)

[9] Transverse Colon

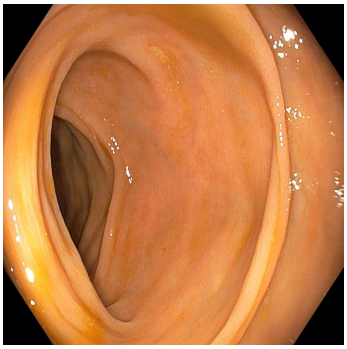
[10] Transverse Colon

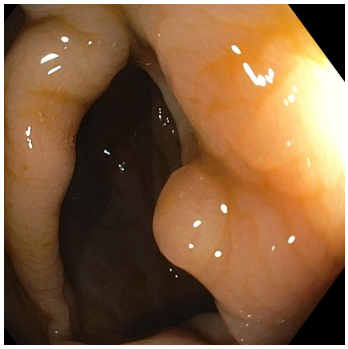
[11] Descending Colon

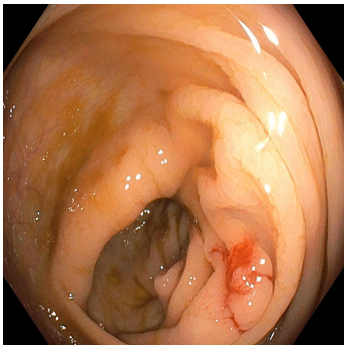
[12] Descending Colon
S/P polypectomy

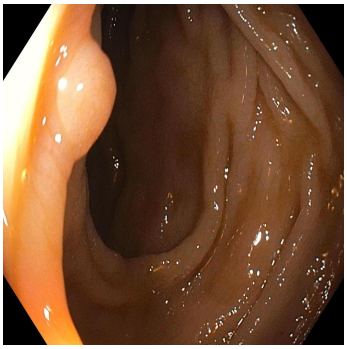
[13] Descending Colon

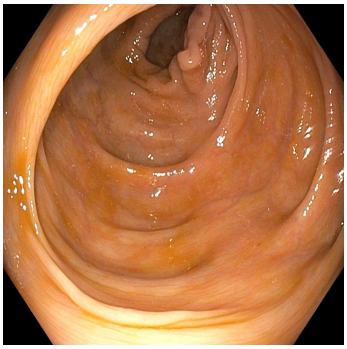
[14] Descending Colon

[15] Descending Colon

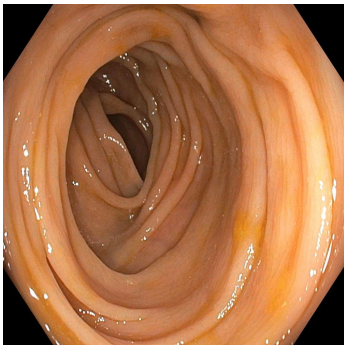
[16] Descending Colon

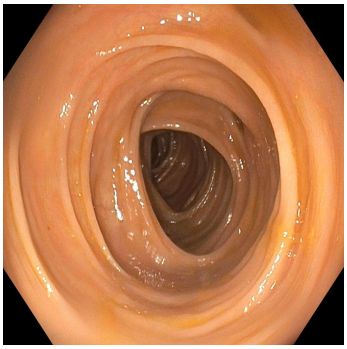
[17] Descending Colon

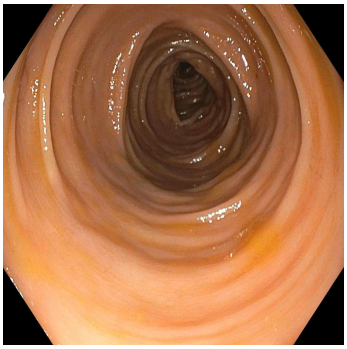
[18] Descending Colon

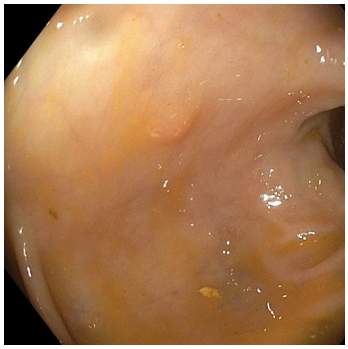
[19] Sigmoid Colon

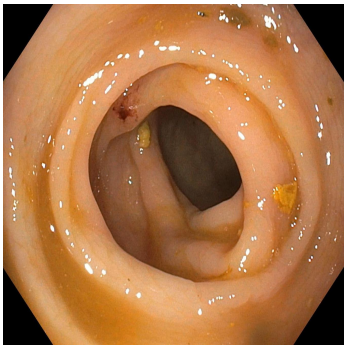
[20] Sigmoid Colon
S/P polypectomy

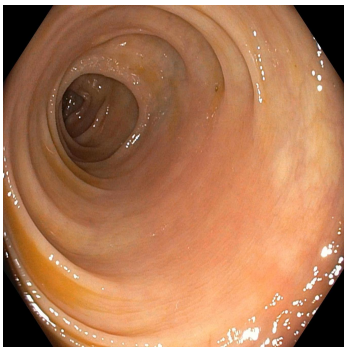
[21] Sigmoid Colon

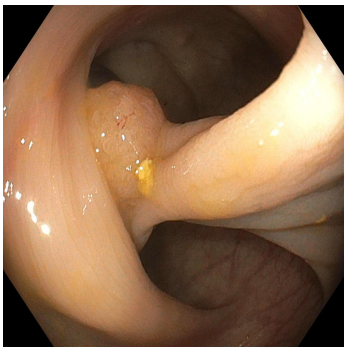
[22] Sigmoid Colon
25 cm from AV

[23] Sigmoid Colon
25 cm from AV

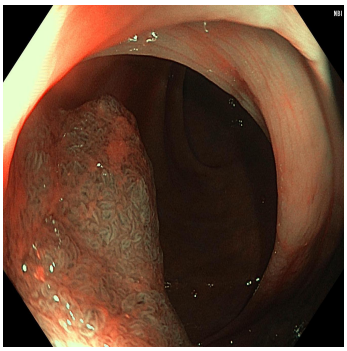
[24] Sigmoid Colon
25 cm from AV

Signature พญ.กันต์สุดา ปัญจชัยพรพล Reported by EndoCAPTURE

โรงพยาบาลเพชรบูรณ์
203 ถ.สามัคคีชัย หมู่ - ตำบล/แขวง ในเมือง อำเภอ/เขต เมืองเพชรบูรณ์ จังหวัด เพชรบูรณ์ 67000

HN : 0339350
Name : นายสัมฤทธิ์ ผลจันทร์
Gender : ชาย
Age : 54 ปี
Operation Date : 14-06-2568 (16:08:48)

โครงการคัดกรองมะเร็งลำไส้ (Colonoscopy Screening)
Screening Report (Colonoscopy)

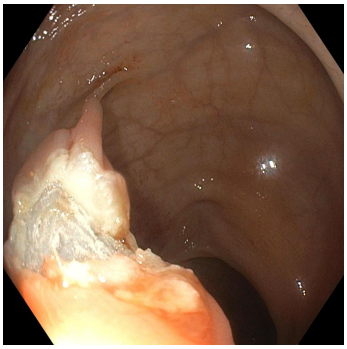
[25] Sigmoid Colon
S/P polypectomy

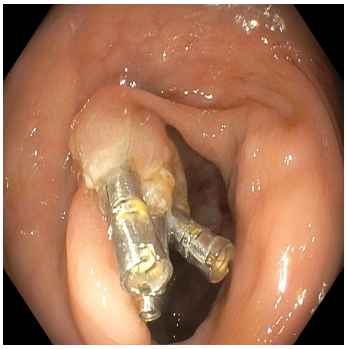
[26] Sigmoid Colon
S/P hemoclip

[27] Sigmoid polyp

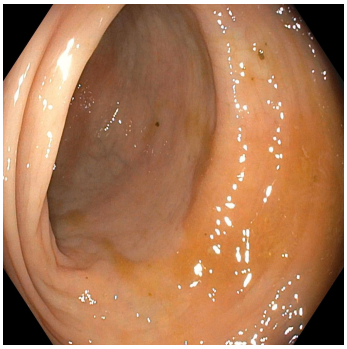
[28] Sigmoid Colon

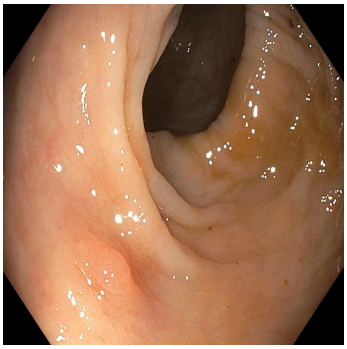
[29] Sigmoid Colon

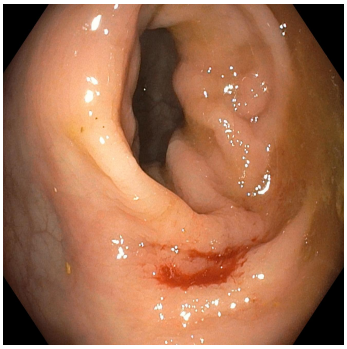
[30] Sigmoid Colon
S/P polypectomy

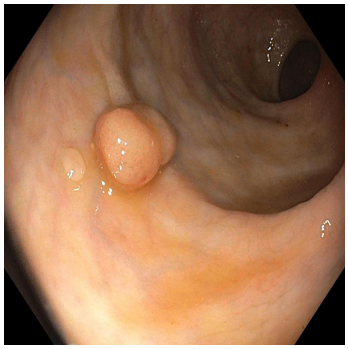
[31] Rectum

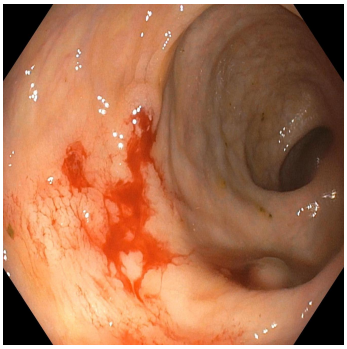
[32] Rectum
S/P polypectomy

[33] Rectum
S/P hemoclips

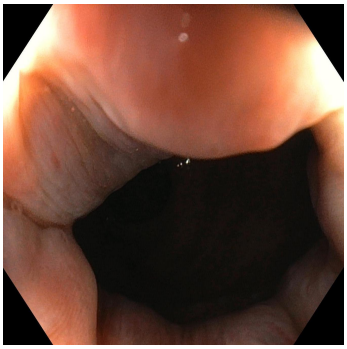
[34] Anal canal

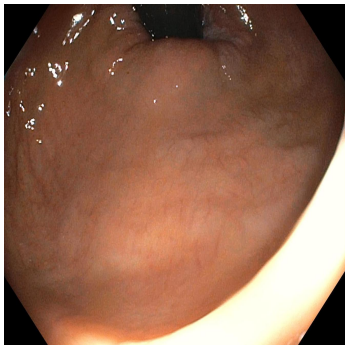
[35] Anal canal

Signature พญ.กันต์สุดา ปัญจชัยพรพล Reported by EndoCAPTURE