



โรงพยาบาลเพชรบูรณ์

203 ถ.สามัคคีชัย หมู่ - ตำบล/แขวง ในเมือง อำเภอ/เขต เมืองเพชรบูรณ์
จังหวัด เพชรบูรณ์ 67000

HN : 0371559

Name : นายรวม บุญทอง

Gender : ชาย

Age : 54 ปี

Operation Date : 15-06-2568 (10:09:43)

โครงการคัดกรองมะเร็งลำไส้ (Colonoscopy Screening)

Screening Report (Colonoscopy)

ENDOSCOPIST

ASSISTANTS

ATTENDENT

พญ.กัณต์สุดา ปัญจชัยพรสา N/A

PATIENT IN: 10:09:43

OPERATION TIME : 10:09:43 - 10:31:56 (22
Minutes)

WITHDRAWAL TIME : 10:17:40 - 10:31:56 (14
Minutes)

INSERTION TIME : 10:09:43 - 10:17:40 (7 Minutes
)

PLACE :

ENDOSCOPE USED : medica SN 00000 [medica]

BRIEF HISTORY : A 54-year-old woman without
U/D presented with stool occult blood positive.
Colonoscopy was scheduled for evaluation.

INDICATION : Fit Positive

ANESTHESIA : IV sedation

MEDICATION : N/A

PRE-DIAGNOSTIC : stool occult blood positive

Boston Bowel Prep Score : C (FAILURE)

BOWEL PREPARATION : Fair Swiff

TECHNIQUE : None

FINDINGS:

Anal canal:

Internal hemorrhoid gr I
without active bleeding

Rectum:

Unremarkable

Sigmoid Colon:

Unremarkable

Descending Colon:

Unremarkable

Splenic flexure:

Unremarkable

Transverse Colon:

Unremarkable

Hepatic flexure:

Unremarkable

Ascending Colon:

One sessile polyp NICE II
size 0.5 cm S/P cold snare
polypectomy

Appendiceal Orifice: Unremarkable

Cecum:

Unremarkable

Terminal ileum:

Unremarkable

POST-DIAGNOSTIC

K635 Colonic polyp

I842 Internal hemorrhoids without
complication

PROCEDURE

4523 Colonoscopy

Polypectomy with Cold snare

SPECIMEN : polyp ascending colon 1 Bottle

COMPLICATION : No Immediate Complication

ESTIMATED BLOOD LOSS : N/A

BLOOD TRANSFUSION : N/A

PLAN : Await for tissue pathology



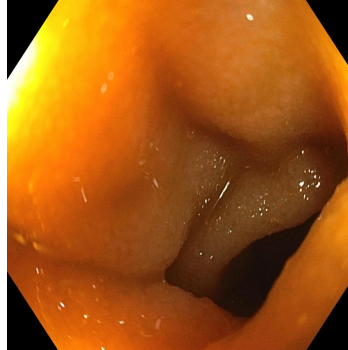

[1]Terminal ileum



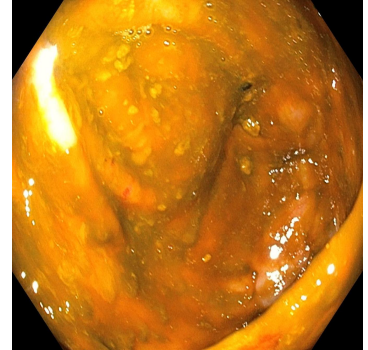

[2]Cecum



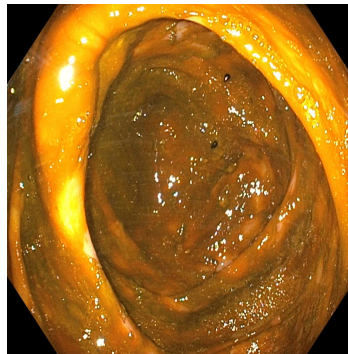

[3]Cecum



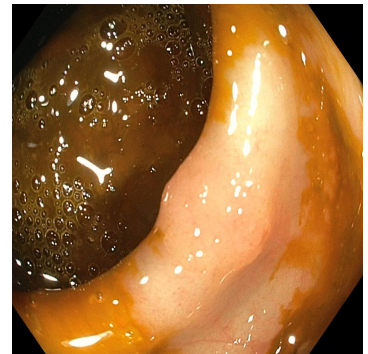

[4]Ascending Colon



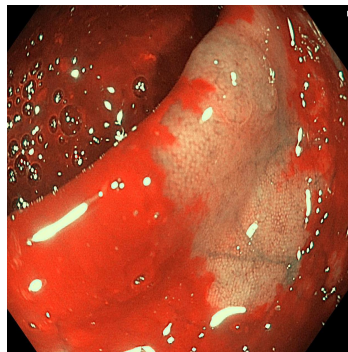

[5]Ascending Colon



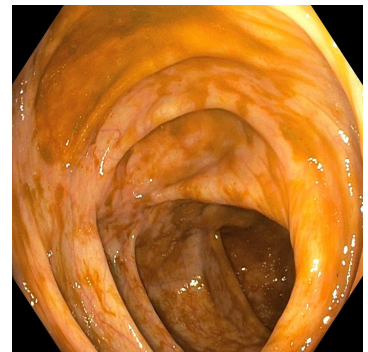

[6]Ascending Colon



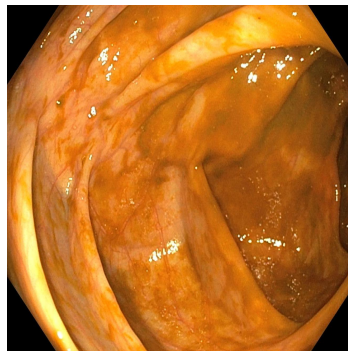

[7]Hepatic flexure



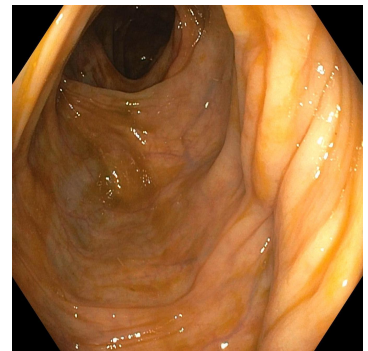

[8]Hepatic flexure

Signature

พญ.กัณต์สุดา ปัญจชัยพรสา

Reported by EndoCAPTURE



โรงพยาบาลเพชรบูรณ์

203 ถ.สามัคคีชัย หมู่ - ตำบล/แขวง ในเมือง อำเภอ/เขต เมืองเพชรบูรณ์
จังหวัด เพชรบูรณ์ 67000

HN : 0371559

Name : นายรวม บุญทอง

Gender : ชาย

Age : 54 ปี

Operation Date : 15-06-2568 (10:09:43)

โครงการคัดกรองมะเร็งลำไส้ (Colonoscopy Screening)
Screening Report (Colonoscopy)



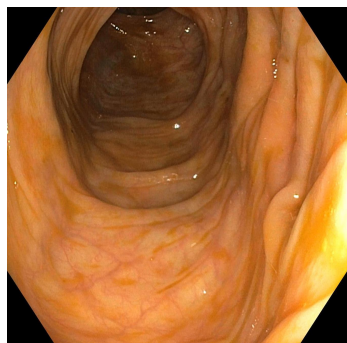

[9] Transverse Colon



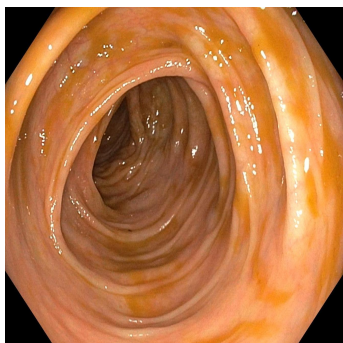

[10] Transverse Colon



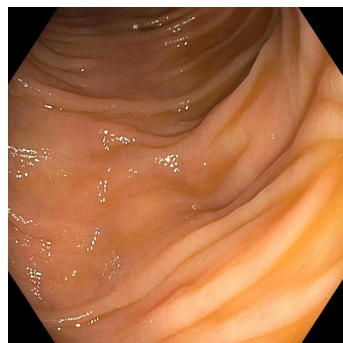

[11] Transverse Colon



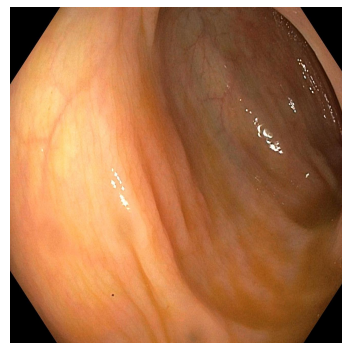

[12] Descending Colon



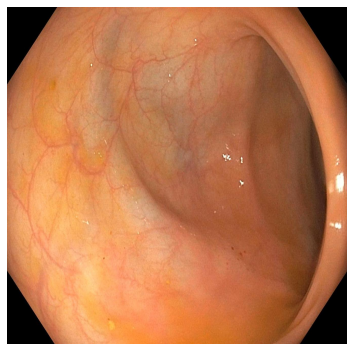

[13] Descending Colon



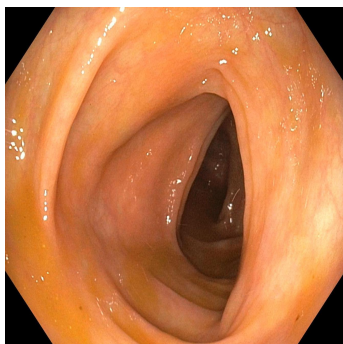

[14] Descending Colon



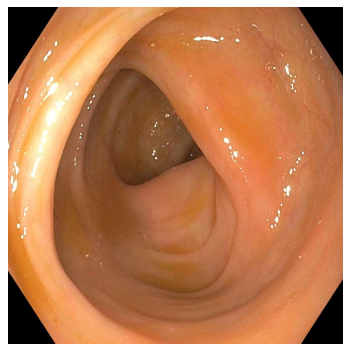

[15] Descending Colon



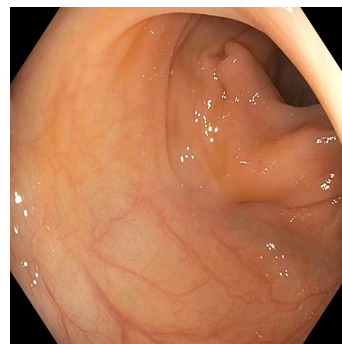

[16] Sigmoid Colon



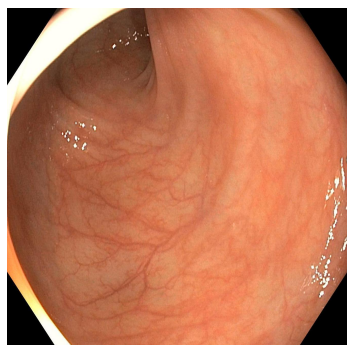

[17] Sigmoid Colon



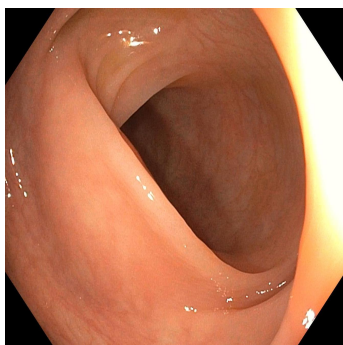

[18] Sigmoid Colon



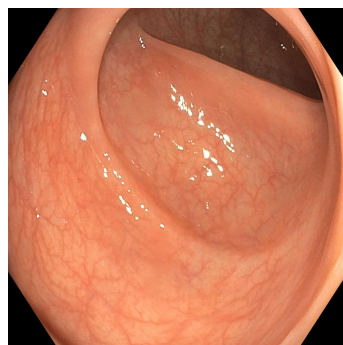

[19] Sigmoid Colon



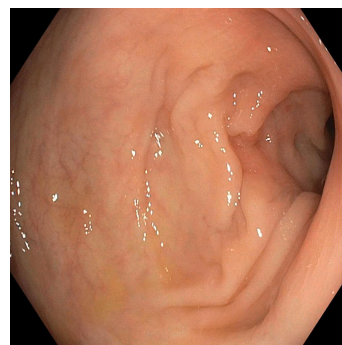

[20] Rectum



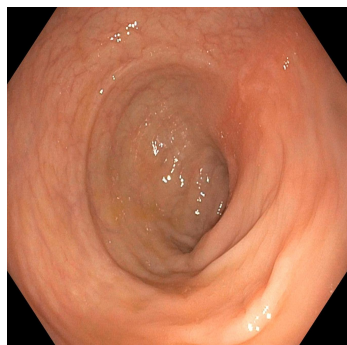

[21] Anal canal



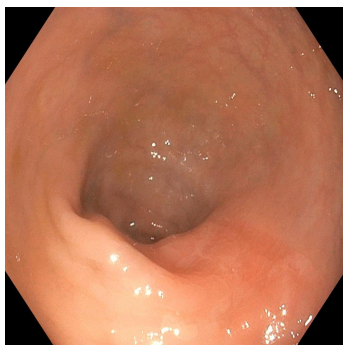

[22] Rectum



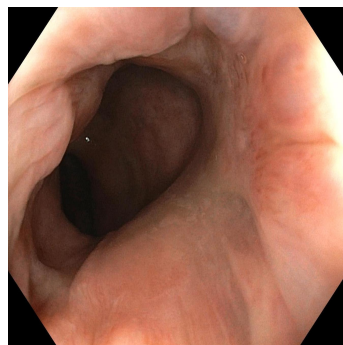

[23] Anal canal



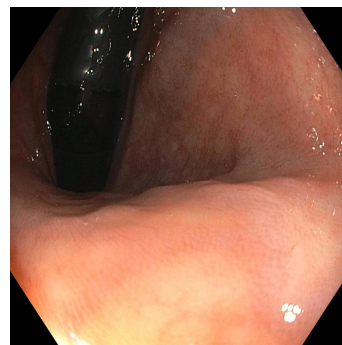

[24] Anal canal

Signature

พญ.กัณต์สุตา ปัญจชัยพสว

Reported by EndoCAPTURE