



โรงพยาบาลเพชรบูรณ์

203 ถ.สามัคคีชัย หมู่ - ตำบล/แขวง ในเมือง อำเภอ/เขต เมืองเพชรบูรณ์
จังหวัด เพชรบูรณ์ 67000

HN : 0494298

Name : นายนพ หาสารจอด

Gender : ชาย

Age : 58 ปี

Operation Date : 15-06-2568 (09:03:32)

โครงการคัดกรองมะเร็งลำไส้ (Colonoscopy Screening)

Screening Report (Colonoscopy)

ENDOSCOPIST

พญ.กัณต์สุดา ปัญจชัยพสว N/A

ASSISTANTS

ATTENDENT

PATIENT IN: 09:03:32

OPERATION TIME : 09:03:32 - 09:40:15 (36 Minutes)

WITHDRAWAL TIME : 09:08:53 - 09:40:15 (31 Minutes)

INSERTION TIME : 09:03:32 - 09:08:53 (5 Minutes)

PLACE :

ENDOSCOPE USED : medica SN 00000 [medica]

BRIEF HISTORY : A 58-year-old man without U/D presented with stool occult blood positive. Colonoscopy was scheduled for evaluation.

INDICATION : Fit Positive

ANESTHESIA : IV sedation

MEDICATION : N/A

PRE-DIAGNOSTIC : Stool occult blood positive

Boston Bowel Prep Score : C (FAILURE)

BOWEL PREPARATION : Fair Swiff

TECHNIQUE : None

FINDINGS:

Anal canal:

Internal hemorrhoid gr II without active bleeding

Rectum:

Unremarkable

Sigmoid Colon:

Two sessile polyp NICE II size 0.5-1.2 cm S/P cold snare polypectomy. Four hemoclips was applied to prophylaxis bleeding

Descending Colon:

Unremarkable

Splenic flexure:

Unremarkable

Transverse Colon:

Unremarkable

Hepatic flexure:

Unremarkable

Ascending Colon:

Five sessile polyp NICE II size 0.3-1 cm S/P cold snare polypectomy. Two hemoclips was applied to prophylaxis bleeding

Appendiceal Orifice:

Unremarkable

Cecum:

Unremarkable

Terminal ileum:

Unremarkable

POST-DIAGNOSTIC

K635 Colonic polyp

I842 Internal hemorrhoids without

complication

PROCEDURE

4523 Colonoscopy

Polypectomy with Cold snare Hemoclip 6 pcs.

SPECIMEN : polyp ascending and sigmoid colon 2 Bottle

COMPLICATION : No Immediate Complication

ESTIMATED BLOOD LOSS : N/A

BLOOD TRANSFUSION : N/A

PLAN : Await for tissue pathology



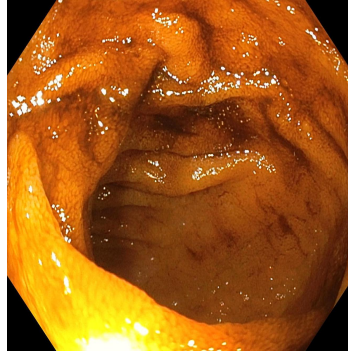

[1]Terminal ileum



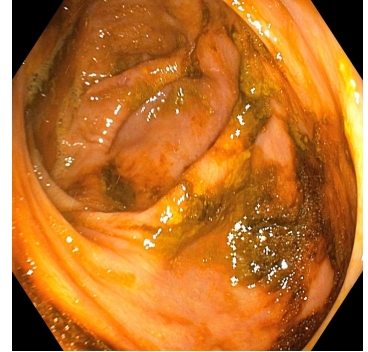

[2]Cecum



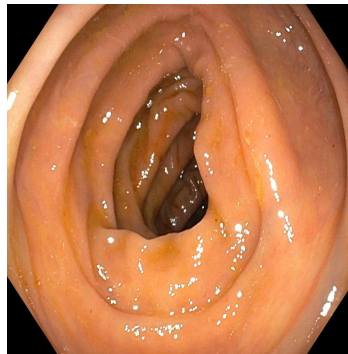

[3]Ascending Colon



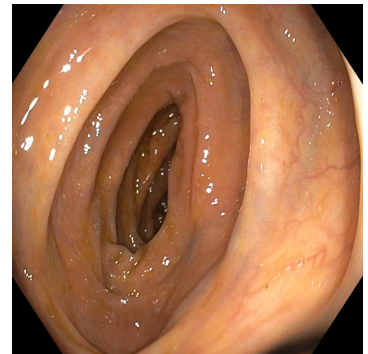

[4]Ascending Colon



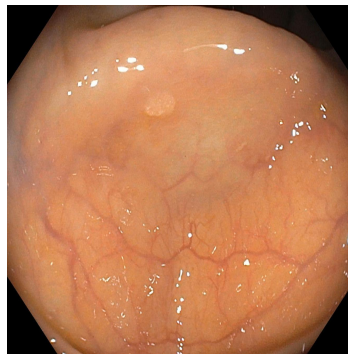

[5]Ascending Colon



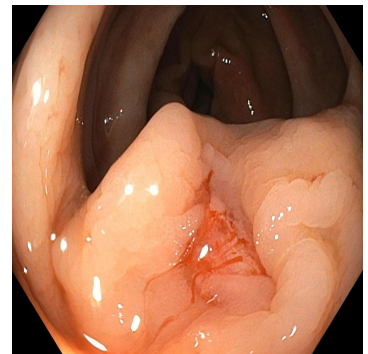

[6]Ascending Colon S/P polypectomy



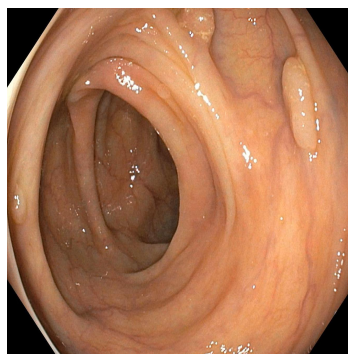

[7]Ascending Colon



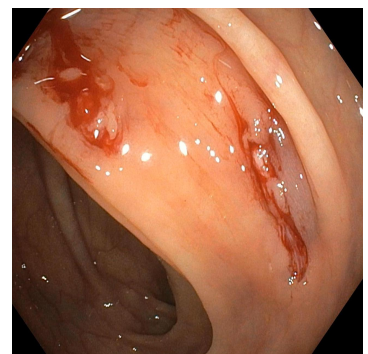

[8]Ascending Colon S/P polypectomy

Signature

พญ.กัณต์สุดา ปัญจชัยพสว

Reported by EndoCAPTURE



โรงพยาบาลเพชรบูรณ์

203 ถ.สามัคคีชัย หมู่ - ตำบล/แขวง ในเมือง อำเภอ/เขต เมืองเพชรบูรณ์
จังหวัด เพชรบูรณ์ 67000

HN : 0494298

Name : นายนพ หารสารจอด

Gender : ชาย

Age : 58 ปี

Operation Date : 15-06-2568 (09:03:32)

โครงการคัดกรองมะเร็งลำไส้ (Colonoscopy Screening)
Screening Report (Colonoscopy)



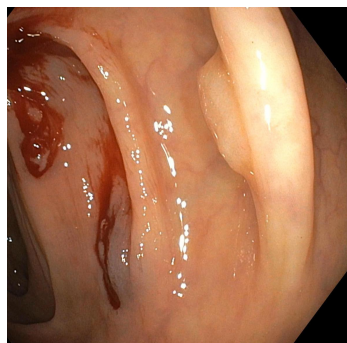

[9] Ascending Colon



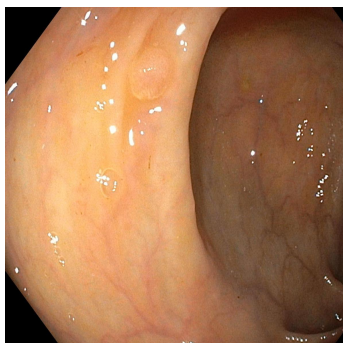

[10] Ascending Colon



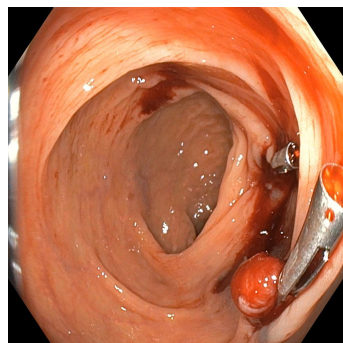

[11] Ascending Colon
S/P polypectomy and
hemoclips



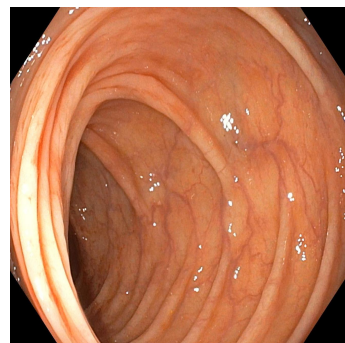

[12] Transverse Colon



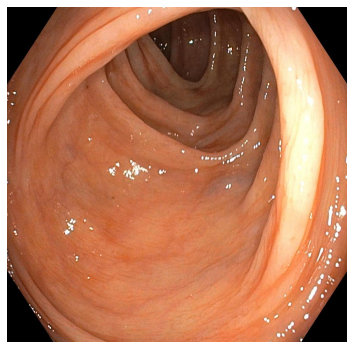

[13] Transverse Colon



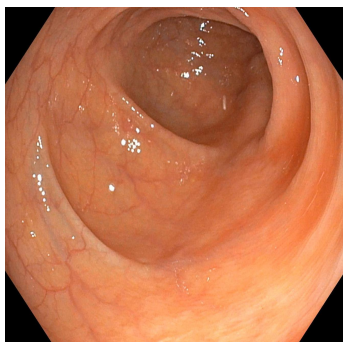

[14] Descending Colon



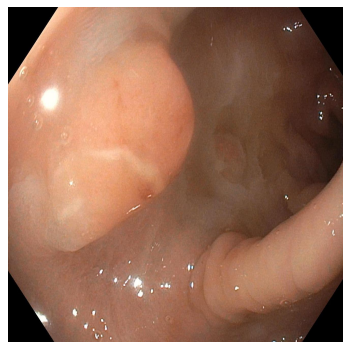

[15] Sigmoid Colon



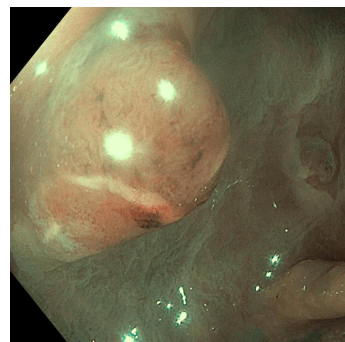

[16] Sigmoid Colon



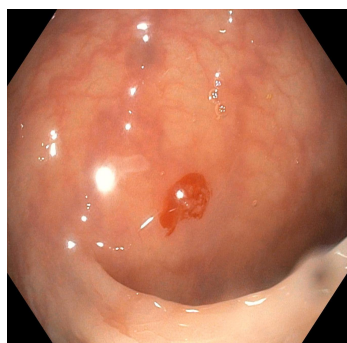

[17] Sigmoid Colon
S/P polypectomy



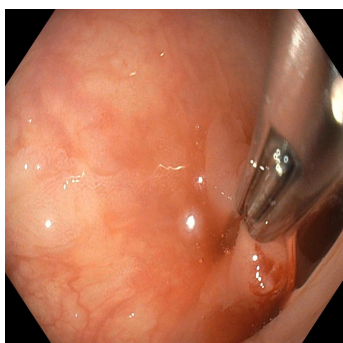

[18] Sigmoid Colon
S/p hemoclip



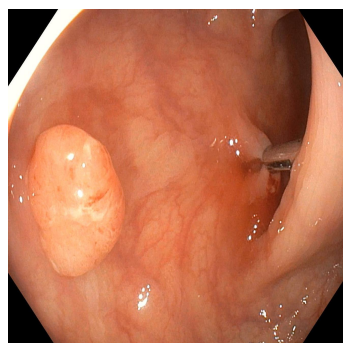

[19] Sigmoid Colon



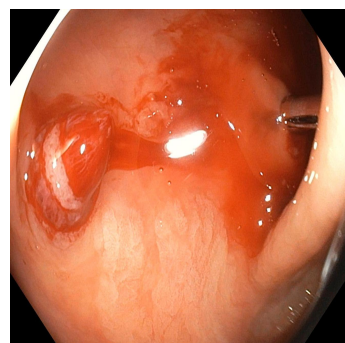

[20] Sigmoid Colon
S/P polypectomy

Signature

พญ.กัณต์สุดา ปัญจชัยพสว

Reported by EndoCAPTURE



โรงพยาบาลเพชรบูรณ์

203 ถ.สามัคคีชัย หมู่ - ตำบล/แขวง ในเมือง อำเภอ/เขต เมืองเพชรบูรณ์
จังหวัด เพชรบูรณ์ 67000

HN : 0494298

Name : นายนพ หารสารจอด

Gender : ชาย

Age : 58 ปี

Operation Date : 15-06-2568 (09:03:32)

โครงการคัดกรองมะเร็งลำไส้ (Colonoscopy Screening)
Screening Report (Colonoscopy)



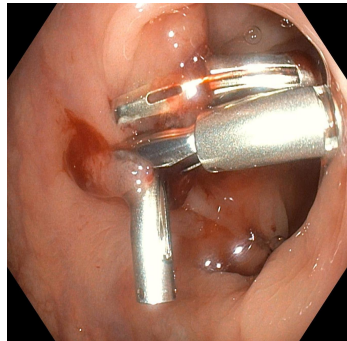

[21] Sigmoid Colon
S/P hemoclips



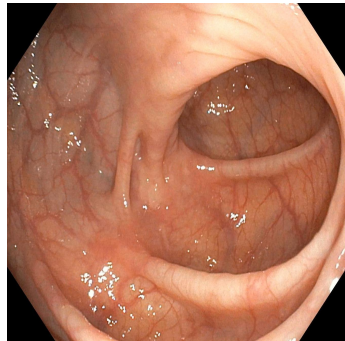

[22] Sigmoid Colon



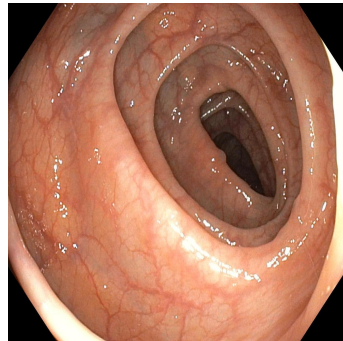

[23] Sigmoid Colon



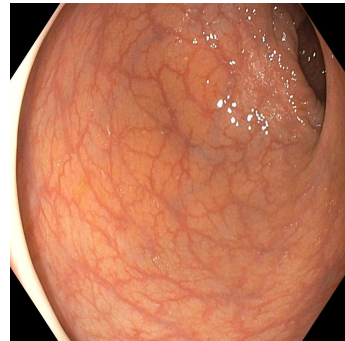

[24] Rectum



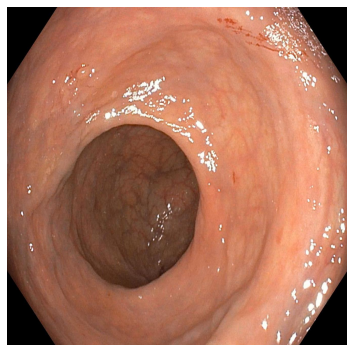

[25] Rectum



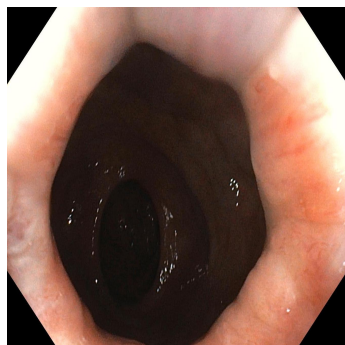

[26] Anal canal



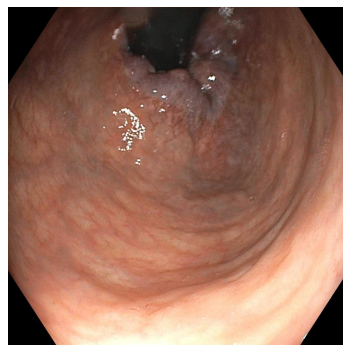

[27] Anal canal

Signature

พญ.กัณต์สุดา ปัญจชัยพสว

Reported by EndoCAPTURE