



โรงพยาบาลเพชรบูรณ์

203 ถ.สามัคคีชัย หมู่ - ตำบล/แขวง ในเมือง อำเภอ/เขต เมืองเพชรบูรณ์
จังหวัด เพชรบูรณ์ 67000

HN : 0511860

Name : นางคำมูล มาขุมเหล็ก

Gender : หญิง

Age : 64 ปี

Operation Date : 15-06-2568 (08:44:05)

โครงการคัดกรองมะเร็งลำไส้ (Colonoscopy Screening)

Screening Report (Colonoscopy)

ENDOSCOPIST

นพ.ทวีชัย สายวงศ์

ASSISTANTS

N/A

ATTENDENT

PATIENT IN: 08:44:05

OPERATION TIME : 08:44:05 - 09:02:56 (18
Minutes)

WITHDRAWAL TIME : 08:51:37 - 09:02:56 (11
Minutes)

INSERTION TIME : 08:44:05 - 08:51:37 (7 Minutes
)

PLACE :

ENDOSCOPE USED : medica SN 00000 [medica]

BRIEF HISTORY : FIT+

INDICATION : Fit Positive

ANESTHESIA : IV sedation

MEDICATION : N/A

PRE-DIAGNOSTIC :

Boston Bowel Prep Score : B (SUCCESS)

BOWEL PREPARATION : Good NIFLEC

TECHNIQUE : None

FINDINGS:

Anal canal:

Normal

Rectum:

Normal

Sigmoid Colon:

Normal

Descending Colon:

Normal

Splenic flexure:

Normal

Transverse Colon:

Normal

Hepatic flexure:

Normal

Ascending Colon:

Sessile polyp at
ascending colon s/p CNP

Appendiceal Orifice: Normal

Cecum:

Normal

Terminal ileum:

Normal

POST-DIAGNOSTIC

K635 Colonic polyp

PROCEDURE

4523 Colonoscopy

Polyectomy with Cold snare

COMPLICATION : No Immediate Complication

ESTIMATED BLOOD LOSS : N/A

BLOOD TRANSFUSION : N/A

PLAN : N/A



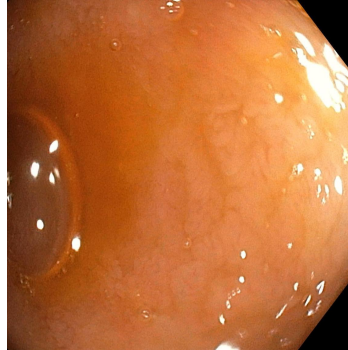

[1]Terminal ileum



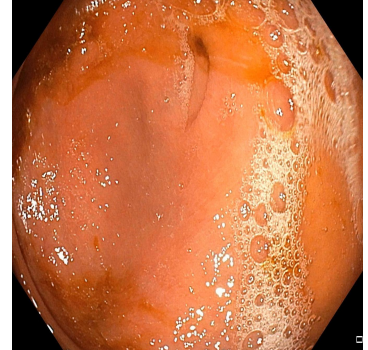

[2]Appendiceal Orifice



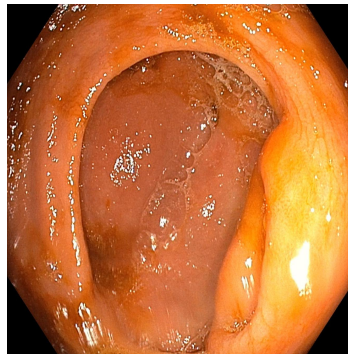

[3]Cecum



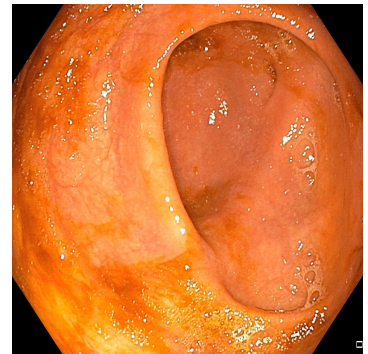

[4]Ascending Colon



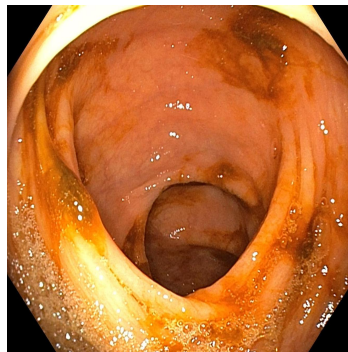

[5]Ascending Colon



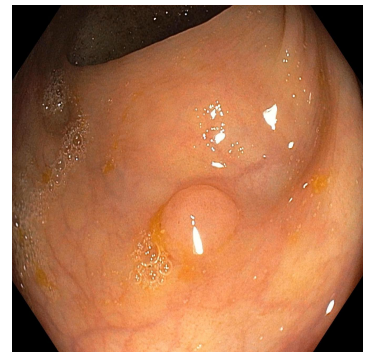

[6]Ascending Colon



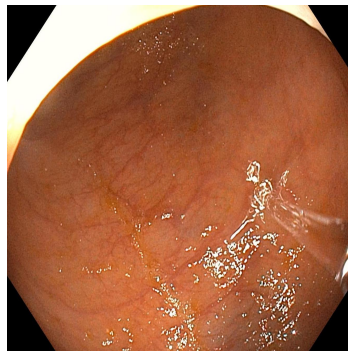

[7]Hepatic flexure



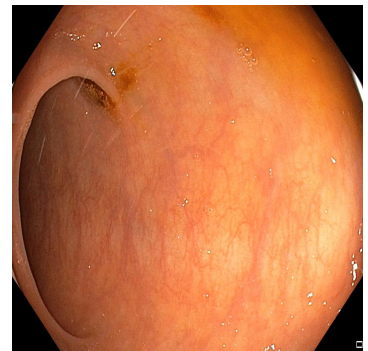

[8]Transverse Colon

Signature

นพ.ทวีชัย สายวงศ์

Reported by EndoCAPTURE



โรงพยาบาลเพชรบูรณ์

203 ถ.สามัคคีชัย หมู่ - ตำบล/แขวง ในเมือง อำเภอ/เขต เมืองเพชรบูรณ์
จังหวัด เพชรบูรณ์ 67000

HN : 0511860

Name : นางคำมูล มาขุมเหล็ก

Gender : หญิง

Age : 64 ปี

Operation Date : 15-06-2568 (08:44:05)

โครงการคัดกรองมะเร็งลำไส้ (Colonoscopy Screening)
Screening Report (Colonoscopy)



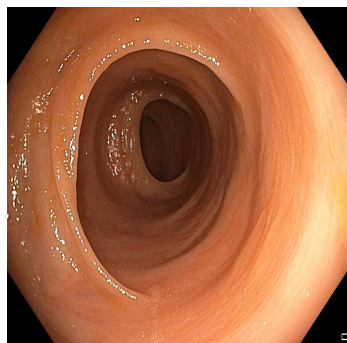

[9] Transverse Colon



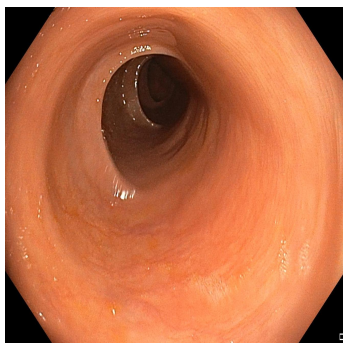

[10] Transverse Colon



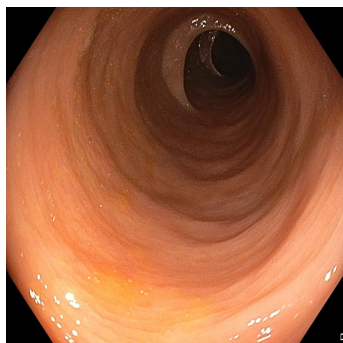

[11] Transverse Colon



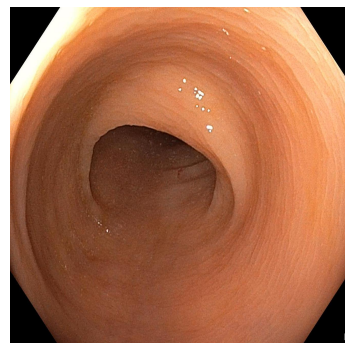

[12] Transverse Colon



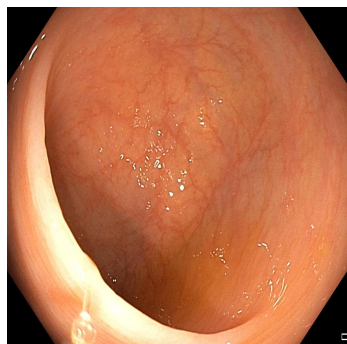

[13] Splenic flexure



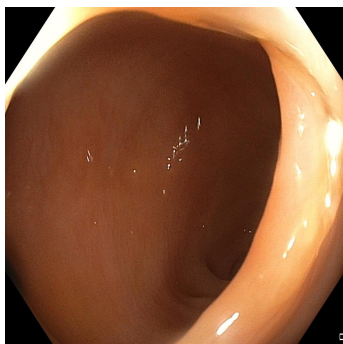

[14] Descending Colon



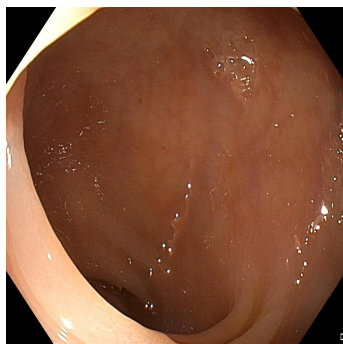

[15] Descending Colon



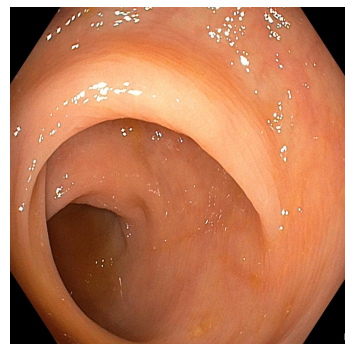

[16] Sigmoid Colon



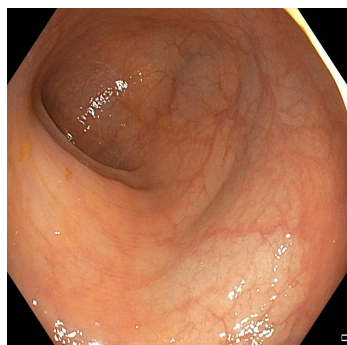

[17] Sigmoid Colon



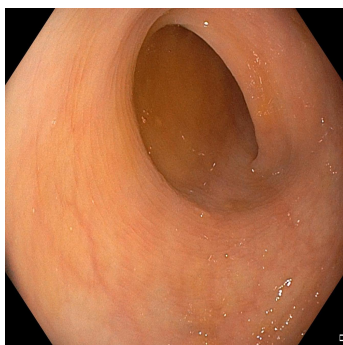

[18] Rectum



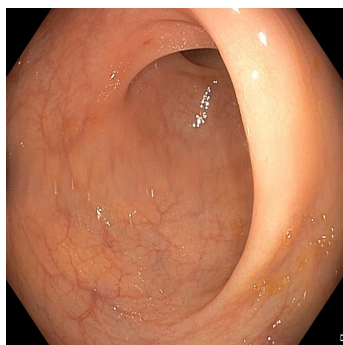

[19] Rectum



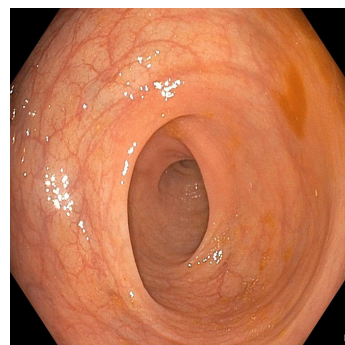

[20] Rectum



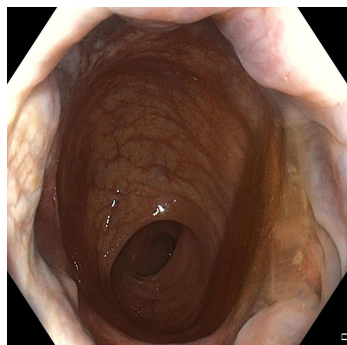

[21] Anal canal

Signature

นพ.กวีชัย สายวงศ์

Reported by EndoCAPTURE