



โรงพยาบาลเพชรบูรณ์

203 ถ.สามัคคีชัย หมู่ - ตำบล/แขวง ในเมือง อำเภอ/เขต เมืองเพชรบูรณ์
จังหวัด เพชรบูรณ์ 67000

HN : 0533058

Name : นางเทียน ดั่งงสา

Gender : หญิง

Age : 65 ปี

Operation Date : 14-06-2568 (11:01:42)

โครงการคัดกรองมะเร็งลำไส้ (Colonoscopy Screening)

Screening Report (Colonoscopy)

ENDOSCOPIST

นพ.สวาท วิวัฒน์พัฒนกุล

ASSISTANTS

N/A

ATTENDENT

PATIENT IN: 11:01:42

OPERATION TIME : 11:01:42 - 11:36:06 (34 Minutes)

WITHDRAWAL TIME : 11:05:15 - 11:36:06 (30 Minutes)

INSERTION TIME : 11:01:42 - 11:05:15 (3 Minutes)

PLACE :

ENDOSCOPE USED : medica SN 00000 [medica]

BRIEF HISTORY : fobt+

INDICATION : CRC screening
Fit Positive

ANESTHESIA : TIVA

MEDICATION : N/A

PRE-DIAGNOSTIC :

Boston Bowel Prep Score : B (SUCCESS)

BOWEL PREPARATION : Good

TECHNIQUE : None

FINDINGS:

Anal canal:

Unremarkable

Rectum:

One rectal erosion 6 mm s/p bx

Sigmoid Colon:

One sessile polyp NICE I 5 mm s/p CSP, One pedunculated polyp head 15 mm stalk 9 mm s/p hemoclip x 2 with HSP

Descending Colon:

Unremarkable

Splenic flexure:

Unremarkable

Transverse Colon:

Unremarkable

Hepatic flexure:

Unremarkable

Ascending Colon:

Unremarkable

Appendiceal Orifice:

Unremarkable

Cecum:

Unremarkable

Terminal ileum:

Unremarkable

POST-DIAGNOSTIC

K635 Colonic polyp

K626 Rectal ulcer

PROCEDURE

4523 Colonoscopy

Polypectomy with Hot snare Polypectomy with Cold snare Hemoclip 2 pcs.

SPECIMEN : rectal ulcer, sigmoid polyp Bottle

COMPLICATION : No Immediate Complication

ESTIMATED BLOOD LOSS : < 1 ml.

BLOOD TRANSFUSION : - ml.

PLAN : N/A



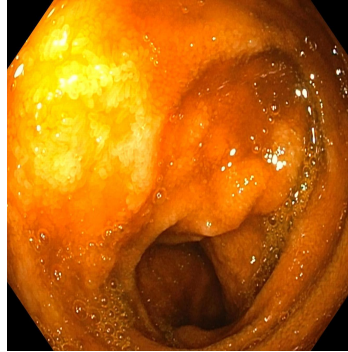

[1]Terminal ileum



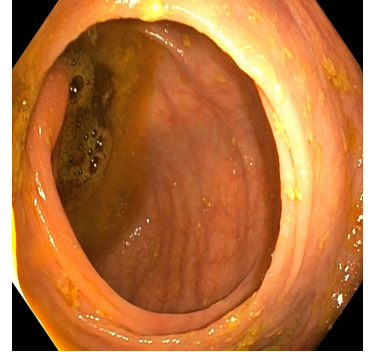

[2]Cecum



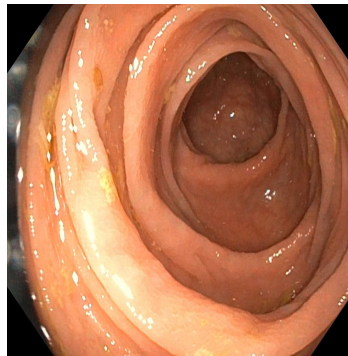

[3]Ascending Colon



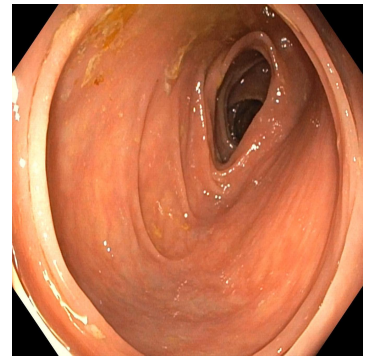

[4]Hepatic flexure



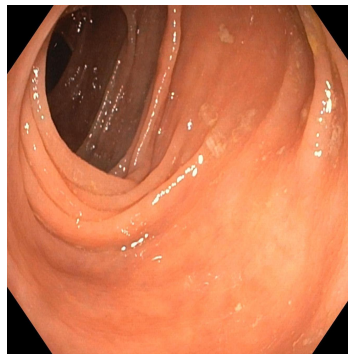

[5]Transverse Colon



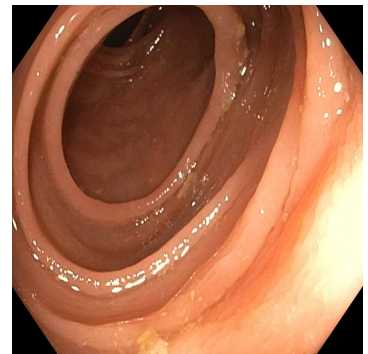

[6]Descending Colon



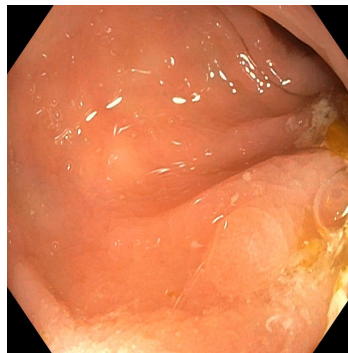

[7]Sigmoid Colon



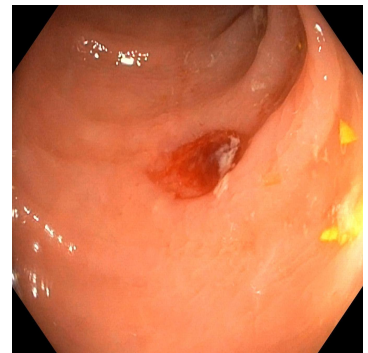

[8]Sigmoid Colon

Signature

นพ.สวาท วิวัฒน์พัฒนกุล

Reported by EndoCAPTURE



โรงพยาบาลเพชรบูรณ์

203 ถ.สามัคคีชัย หมู่ - ตำบล/แขวง ในเมือง อำเภอ/เขต เมืองเพชรบูรณ์
จังหวัด เพชรบูรณ์ 67000

HN : 0533058

Name : นางเทียน ดั่งงสา

Gender : หญิง

Age : 65 ปี

Operation Date : 14-06-2568 (11:01:42)

โครงการคัดกรองมะเร็งลำไส้ (Colonoscopy Screening)
Screening Report (Colonoscopy)



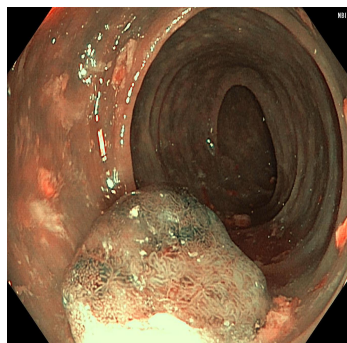

[9] Sigmoid Colon



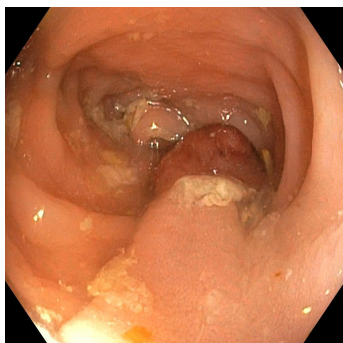

[10] Sigmoid Colon



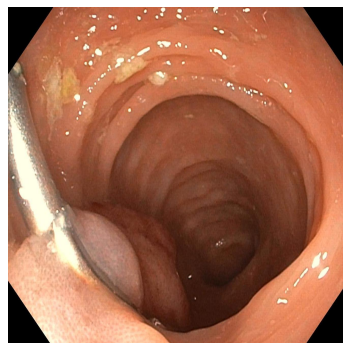

[11] Sigmoid Colon



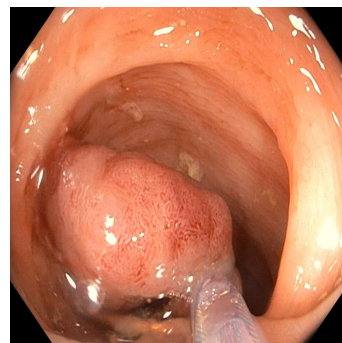

[12] Sigmoid Colon



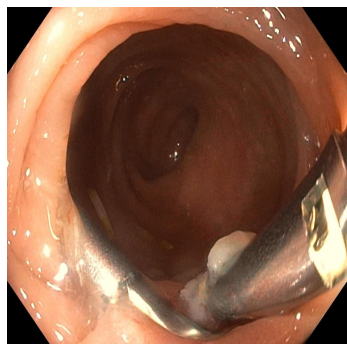

[13] Sigmoid Colon



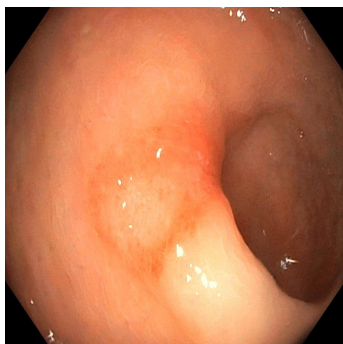

[14] Rectum



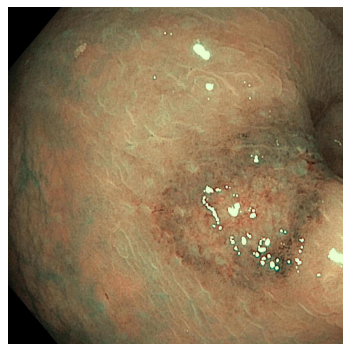

[15] Rectum



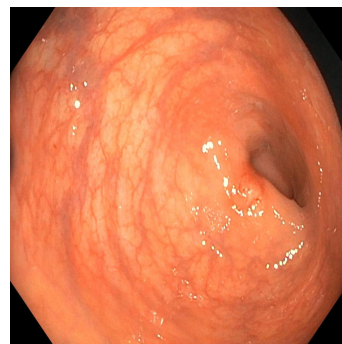

[16] Rectum



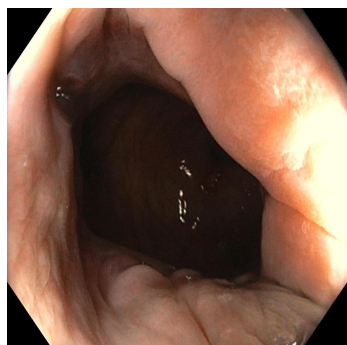

[17] Anal canal

Signature

uw.awa วิวัฒน์พัฒนา

Reported by EndoCAPTURE