



โรงพยาบาลเพชรบูรณ์

203 ถ.สามัคคีชัย หมู่ - ตำบล/แขวง ในเมือง อำเภอ/เขต เมืองเพชรบูรณ์
จังหวัด เพชรบูรณ์ 67000

HN : 0623394

Name : น.ส.กนกวรรณ วงษ์ปามุติ

Gender : หญิง

Age : 63 ปี

Operation Date : 14-06-2568 (16:14:53)

โครงการคัดกรองมะเร็งลำไส้ (Colonoscopy Screening) Screening Report (Colonoscopy)

ENDOSCOPIST

นพ.ทวีชัย สายวงศ์

ASSISTANTS

N/A

ATTENDENT

PATIENT IN: 16:14:53

OPERATION TIME : 16:14:53 - 16:32:33 (17
Minutes)

WITHDRAWAL TIME : 16:24:22 - 16:32:33 (8
Minutes)

INSERTION TIME : 16:14:53 - 16:24:22 (9 Minutes
)

PLACE :

ENDOSCOPE USED : medica SN 00000 [medica]

BRIEF HISTORY : FIT +

INDICATION : Fit Positive

ANESTHESIA : IV sedation

MEDICATION : N/A

PRE-DIAGNOSTIC :

Boston Bowel Prep Score : A (SUCCESS)

BOWEL PREPARATION : Good NIFLEC

TECHNIQUE : None

FINDINGS:

Anal canal:	Normal
Rectum:	Normal
Sigmoid Colon:	Normal
Descending Colon:	Normal
Splenic flexure:	Normal
Transverse Colon:	Normal
Hepatic flexure:	Normal
Ascending Colon:	Normal
Appendiceal Orifice:	Normal
Cecum:	Normal
Terminal ileum:	Normal

POST-DIAGNOSTIC

Normal Colonoscopy

PROCEDURE

4523 Colonoscopy

COMPLICATION : No Immediate Complication

ESTIMATED BLOOD LOSS : N/A

BLOOD TRANSFUSION : N/A

PLAN : N/A



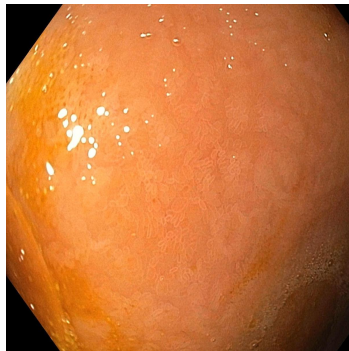

[1]Terminal ileum



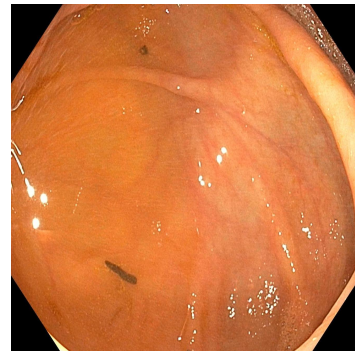

[2]Cecum



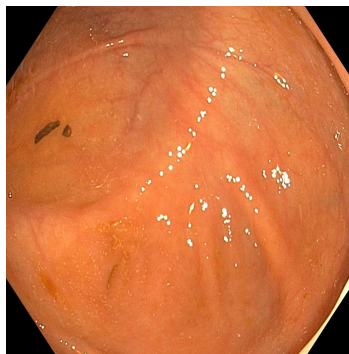

[3]Appendiceal Orifice



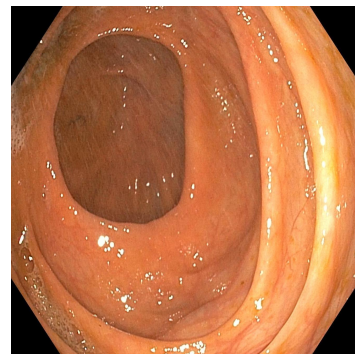

[4]Ascending Colon



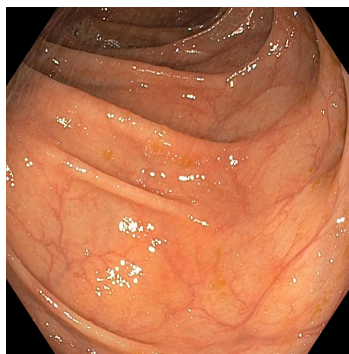

[5]Hepatic flexure



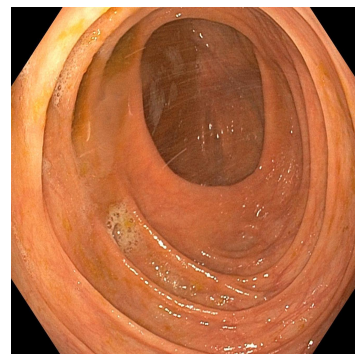

[6]Transverse Colon



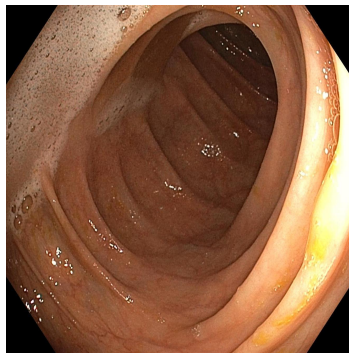

[7]Transverse Colon



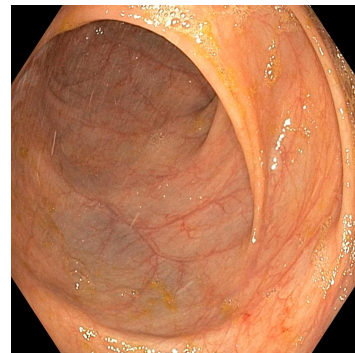

[8]Splenic flexure

Signature

นพ.ทวีชัย สายวงศ์

Reported by EndoCAPTURE



โรงพยาบาลเพชรบูรณ์

203 ถ.สามัคคีชัย หมู่ - ตำบล/แขวง ในเมือง อำเภอ/เขต เมืองเพชรบูรณ์
จังหวัด เพชรบูรณ์ 67000

HN : 0623394

Name : น.ส.กนกวรรณ วงษ์ปามุติ

Gender : หญิง

Age : 63 ปี

Operation Date : 14-06-2568 (16:14:53)

โครงการคัดกรองมะเร็งลำไส้ (Colonoscopy Screening)
Screening Report (Colonoscopy)



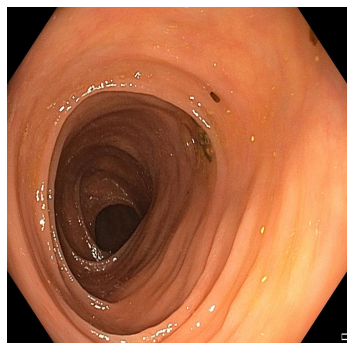

[9] Descending Colon



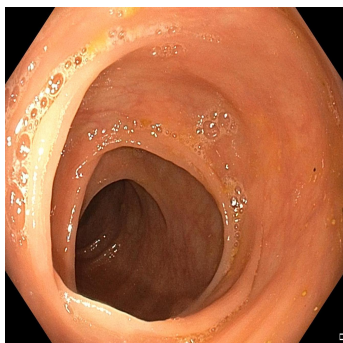

[10] Descending Colon



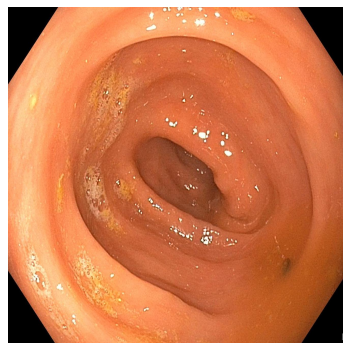

[11] Descending Colon



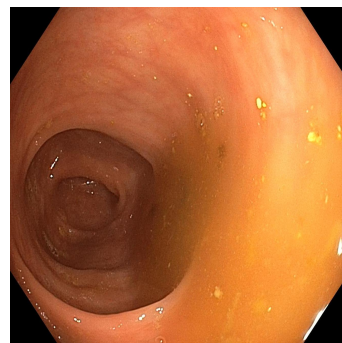

[12] Descending Colon



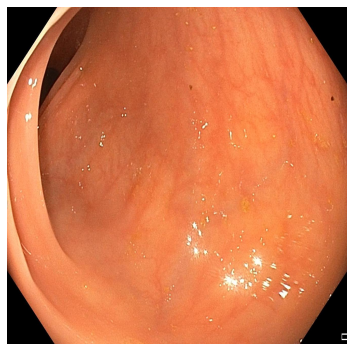

[13] Descending Colon



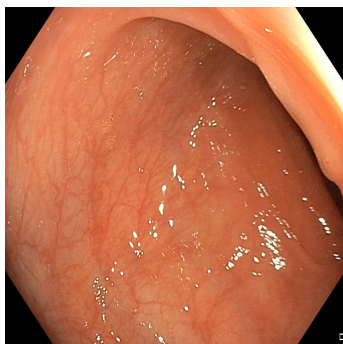

[14] Descending Colon



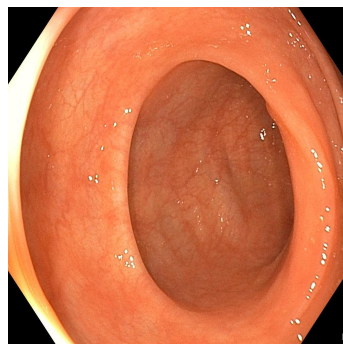

[15] Sigmoid Colon



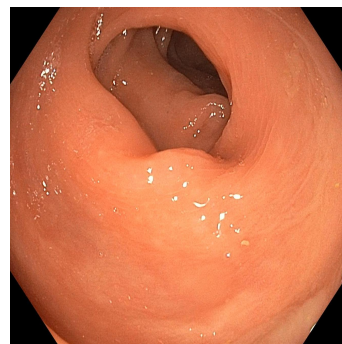

[16] Sigmoid Colon



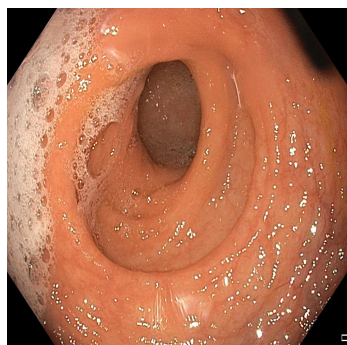

[17] Rectum



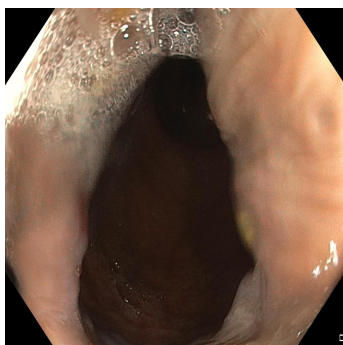

[18] Anal canal

Signature

นพ.กวีชัย สายวงศ์

Reported by EndoCAPTURE