



โรงพยาบาลเพชรบูรณ์

203 ถ.สามัคคีชัย หมู่ - ตำบล/แขวง ในเมือง อำเภอ/เขต เมืองเพชรบูรณ์
จังหวัด เพชรบูรณ์ 67000

HN : 0729765

Name : นายบุญเจียด ดาหาญ

Gender : ชาย

Age : 67 ปี

Operation Date : 14-06-2568 (12:34:50)

โครงการคัดกรองมะเร็งลำไส้ (Colonoscopy Screening)

Screening Report (Colonoscopy)

ENDOSCOPIST

นพ.สว. วิวัฒน์พัฒนกุล

ASSISTANTS

N/A

ATTENDENT

PATIENT IN: 12:34:50

OPERATION TIME : 12:34:50 - 14:01:15 (86 Minutes)

WITHDRAWAL TIME : 12:44:13 - 14:01:15 (77 Minutes)

INSERTION TIME : 12:34:50 - 12:44:13 (9 Minutes)

PLACE :

ENDOSCOPE USED : medica SN 00000 [medica]

BRIEF HISTORY : fobt+

INDICATION : Fit Positive

ANESTHESIA : TIVA

MEDICATION : N/A

PRE-DIAGNOSTIC :

Boston Bowel Prep Score : C (**FAILURE**)

BOWEL PREPARATION : Good

TECHNIQUE : None

FINDINGS:

Anal canal:

Unremarkable

Rectum:

Unremarkable

Sigmoid Colon:

Three sessile polyps NICE II size up 5 mm s/p CSP with hemoclip x1, One sessile polyp NICE II 10 mm s/p EMR CSP with hemoclip x 1, One semi-pedunculated polyp 18 mm NICE II with focal JNET2B s/p EMR HSP hemoclip x3

Descending Colon:

Unremarkable

Splenic flexure:

Unremarkable

Transverse Colon:

Unremarkable

Hepatic flexure:

Unremarkable

Ascending Colon:

Unremarkable

Appendiceal Orifice:

Unremarkable

Cecum:

Unremarkable

Terminal ileum:

Unremarkable

POST-DIAGNOSTIC

K635 Colonic polyp

PROCEDURE

4523 Colonoscopy

4836 EMR

Polypectomy with Cold snare Polypectomy with Hot snare Hemoclip 5 pcs.

COMPLICATION : No Immediate Complication

ESTIMATED BLOOD LOSS : < 1 ml.

BLOOD TRANSFUSION : N/A

PLAN : N/A



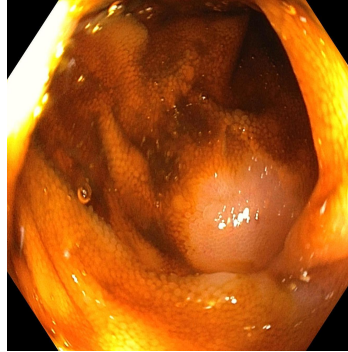

[1]Terminal ileum



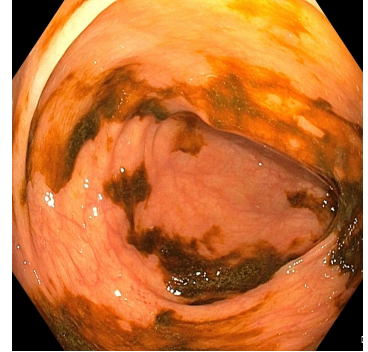

[2]Cecum



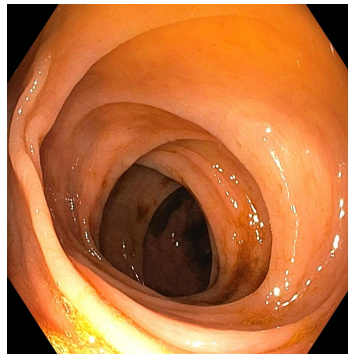

[3]Ascending Colon



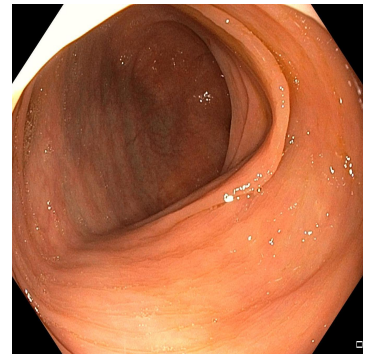

[4]Hepatic flexure



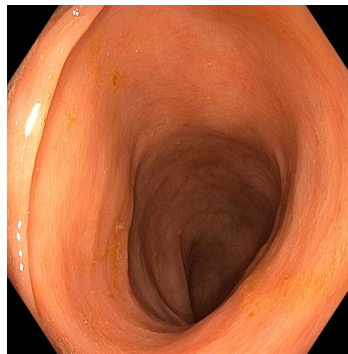

[5]Transverse Colon



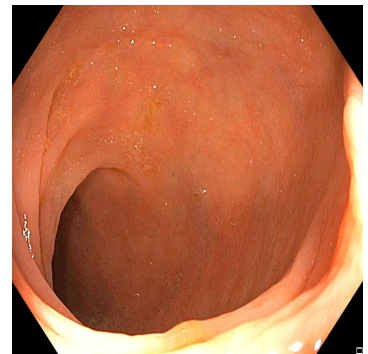

[6]Splenic flexure



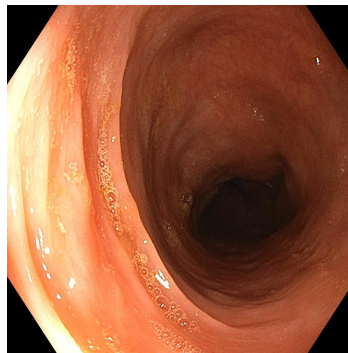

[7]Descending Colon



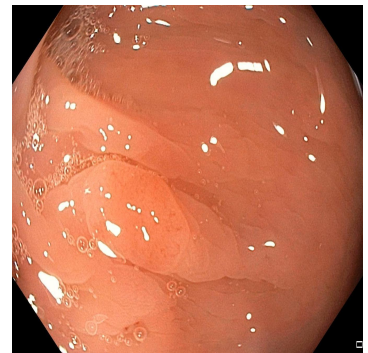

[8]Sigmoid Colon
sigmoid polyp ขนาด 1

Signature

นพ.สว. วิวัฒน์พัฒนกุล

Reported by EndoCAPTURE



โรงพยาบาลเพชรบูรณ์

203 ถ.สามัคคีชัย หมู่ - ตำบล/แขวง ในเมือง อำเภอ/เขต เมืองเพชรบูรณ์
จังหวัด เพชรบูรณ์ 67000

HN : 0729765

Name : นายบุญเจียด ดาหาญ

Gender : ชาย

Age : 67 ปี

Operation Date : 14-06-2568 (12:34:50)

โครงการคัดกรองมะเร็งลำไส้ (Colonoscopy Screening)
Screening Report (Colonoscopy)



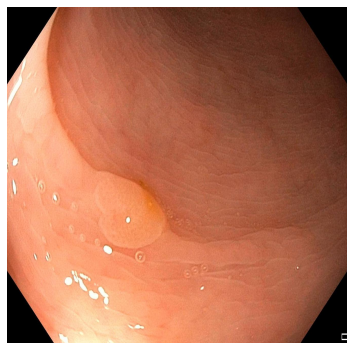

[9] Sigmoid Colon
sigmoid polyp ขวต1



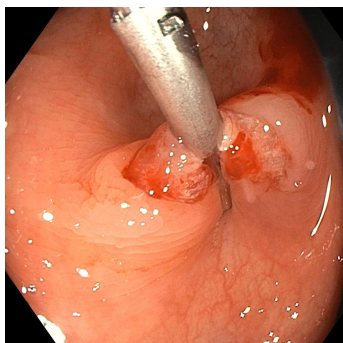

[10] Sigmoid Colon
sigmoid polyp 1 post clip



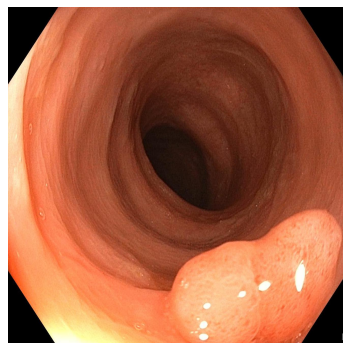

[11] Sigmoid Colon
sigmoid polyp ขวต 2



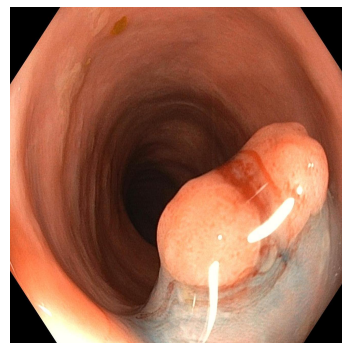

[12] sigmoid polyp ขวต 2



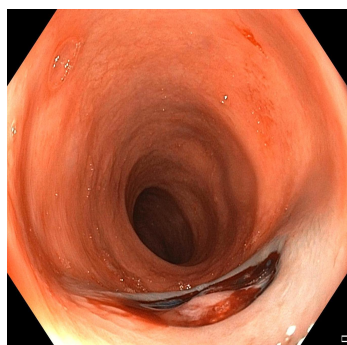

[13] Sigmoid Colon
sigmoid polyp 2 post
polypectomy



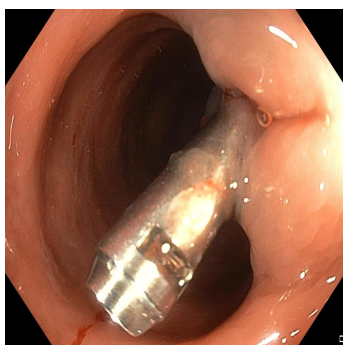

[14] Sigmoid Colon
sigmoid polyp 2 post clip



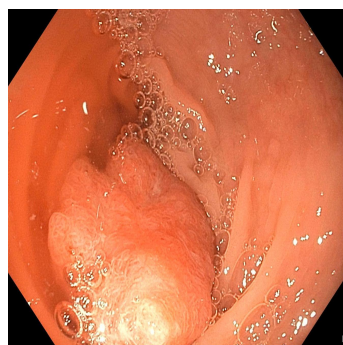

[15] Sigmoid Colon
sigmoid polyp 3



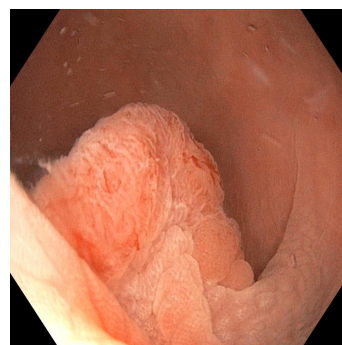

[16] Sigmoid Colon
sigmoid polyp 3



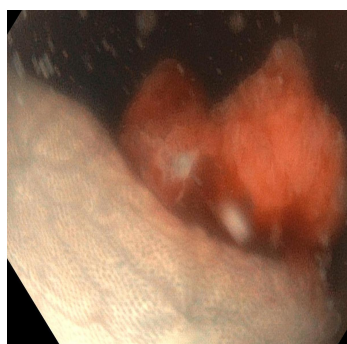

[17] Sigmoid Colon
sigmoid polyp 3 post
submucosal injection



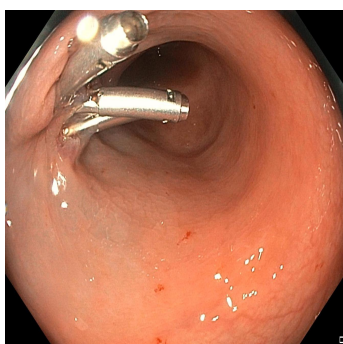

[18] Sigmoid Colon
sigmoid polyp 3 post clip



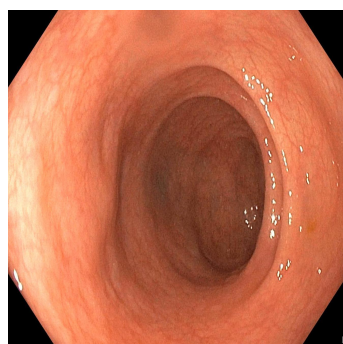

[19] Rectum



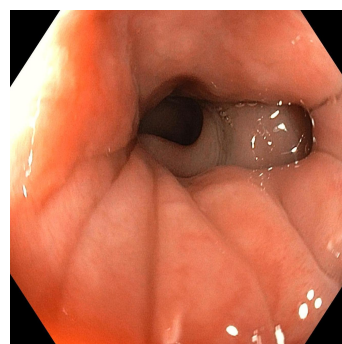

[20] Anal canal

Signature

uw.awa วิวัฒน์พัฒนา

Reported by EndoCAPTURE