โรงพยาบาลเพชรบูรณ์

203 ถ.สามัคคีชัย หมู่ - ตำบล/แขวง ในเมือง อำเภอ/เขต เมืองเพชรบูรณ์ จังหวัด เพชรบูรณ์ 67000

HN : 0986151

Name : น.ส.จันทร์ทิพย์ แก้วเนตร

Gender : หญิง

Age : 51 ปี

Operation Date : 14-06-2568 (14:17:25)

โครงการคัดกรองมะเร็งลำไส้ (Colonoscopy Screening)

Screening Report (Colonoscopy)

ENDOSCOPIST
พญ.วรรณวิสาข์ อินทอง

ASSISTANTS
N/A

ATTENDENT

PATIENT IN: 14:17:25
OPERATION TIME : 14:17:25 - 14:26:30 (9 Minutes)
WITHDRAWAL TIME :
INSERTION TIME :
PLACE :
ENDOSCOPE USED : medica SN 00000 [medica]
BRIEF HISTORY :
INDICATION : Fit Positive
ANESTHESIA : TIVA
MEDICATION : N/A
Boston Bowel Prep Score : A (**SUCCESS**)
BOWEL PREPARATION : None
TECHNIQUE : None
FINDINGS:

Anal canal:	Hemorrhoid
Rectum:	Normal
Sigmoid Colon:	Normal
Descending Colon:	Normal
Splenic flexure:	Normal
Transverse Colon:	Normal
Hepatic flexure:	Normal
Ascending Colon:	Normal
Appendiceal Orifice:	Normal
Cecum:	Normal
Terminal ileum:	Normal

POST-DIAGNOSTIC
I842 Internal hemorrhoids without complication
PROCEDURE
4523 Colonoscopy

COMPLICATION : None Complication
ESTIMATED BLOOD LOSS : N/A
BLOOD TRANSFUSION : N/A
PLAN : N/A

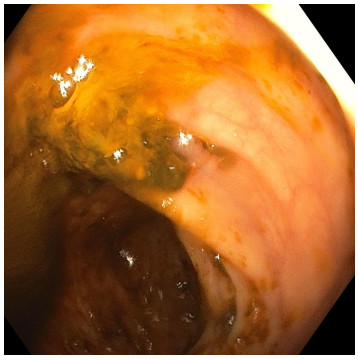
[1]Cecum

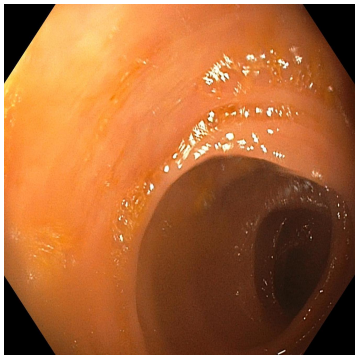
[2]Ascending Colon

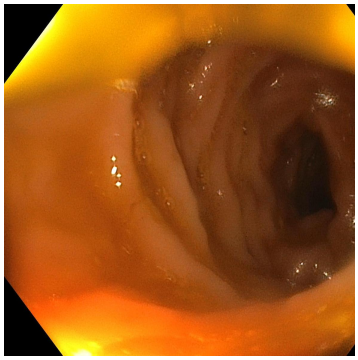
[3]Hepatic flexure

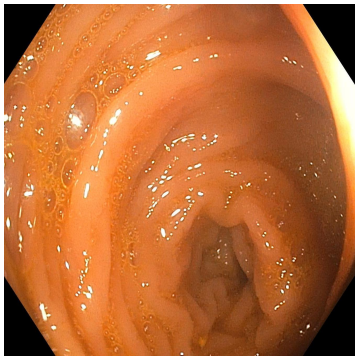
[4]Descending Colon

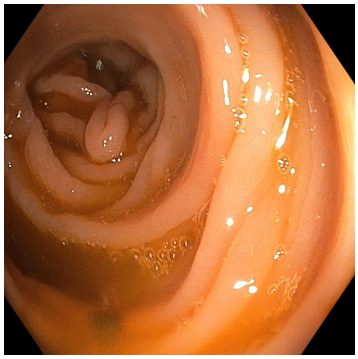
[5]Descending Colon

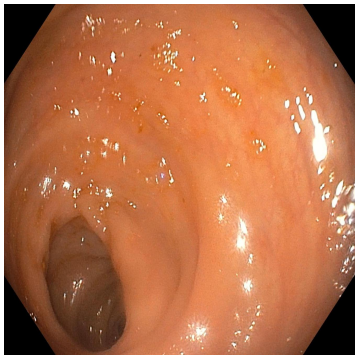
[6]Sigmoid Colon

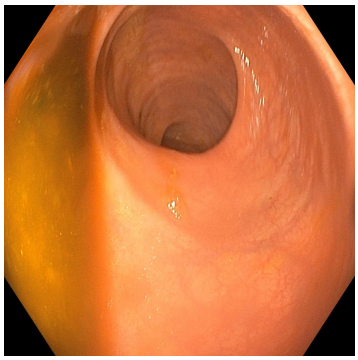
[7]Anal canal

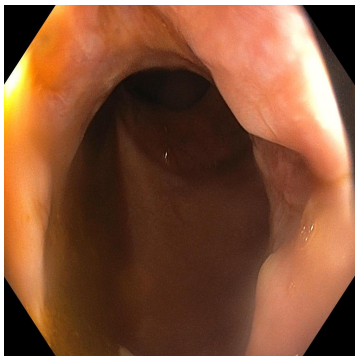
[8]Rectum

Signature พญ.วรรณวิสาข์ อินทอง **Reported by EndoCAPTURE**