



โรงพยาบาลเพชรบูรณ์

203 ถ.สามัคคีชัย หมู่ - ตำบล/แขวง ในเมือง อำเภอ/เขต เมืองเพชรบูรณ์
จังหวัด เพชรบูรณ์ 67000

HN : 0988491

Name : นายอริส วันแต่ง

Gender : ชาย

Age : 52 ปี

Operation Date : 15-06-2568 (09:05:26)

โครงการคัดกรองมะเร็งลำไส้ (Colonoscopy Screening)

Screening Report (Colonoscopy)

ENDOSCOPIST

นพ.สวาท วิวัฒน์พัฒนกุล

ASSISTANTS

N/A

ATTENDENT

PATIENT IN: 09:05:26

OPERATION TIME : 09:05:26 - 10:15:14 (69 Minutes)

WITHDRAWAL TIME : 09:10:31 - 10:15:14 (64 Minutes)

INSERTION TIME : 09:05:26 - 09:10:31 (5 Minutes)

PLACE :

ENDOSCOPE USED : medica SN 00000 [medica]

BRIEF HISTORY : fobt+

INDICATION : Fit Positive

ANESTHESIA : TIVA

MEDICATION : N/A

PRE-DIAGNOSTIC :

Boston Bowel Prep Score : B (SUCCESS)

BOWEL PREPARATION : Good

TECHNIQUE : None

FINDINGS:

Anal canal:

Unremarkable

Rectum:

Unremarkable

Sigmoid Colon:

One sessile polyp NICE II 8 mm s/p CSP with hemoclip x1

Descending Colon:

Unremarkable

Splenic flexure:

Unremarkable

Transverse Colon:

One pedunculated polyp NICE II with foval JNET2B size 40 mm with stalk 10 mm s/p hemoclip x1 with piecemeal HSP, One sessile polyp NICE II size 10 mm s/p EMR HSP, one diminutive polyp 5 mm NICE I s/p CSP

Hepatic flexure:

Unremarkable

Ascending Colon:

Multile sessile polyps size up to 6 mm NICE I, II s/p CSP x 8 lesions

Appendiceal Orifice:

Unremarkable

Cecum:

Multile diminutive polyps size up to 4 mm NICE I s/p CSP x 6 lesions

Terminal ileum:

Unremarkable

POST-DIAGNOSTIC

K635 Colonic polyp

PROCEDURE

4523 Colonoscopy

Polypectomy with Cold snare Polypectomy with

Hot snare Hemoclip 2 pcs. 4836 EMR

SPECIMEN : cecal polyp, ac polyp, tc polyp1, tc polyp2, sigmoid polyp 5 Bottle

COMPLICATION : None Complication

ESTIMATED BLOOD LOSS : < 5 ml.

BLOOD TRANSFUSION : - ml.

PLAN : N/A



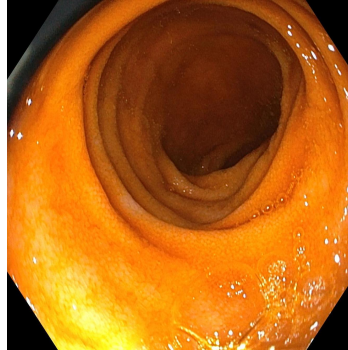

[1]Terminal ileum



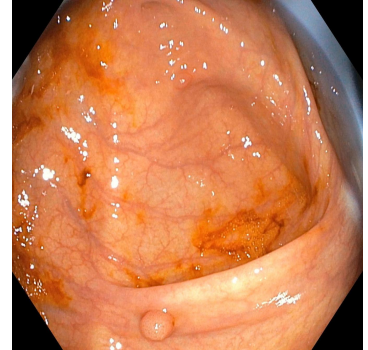

[2]Cecum



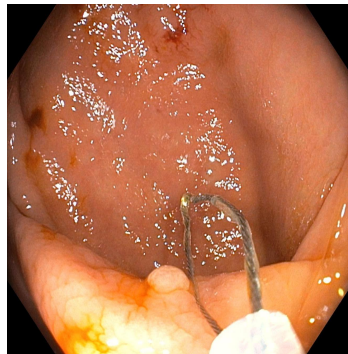

[3]Cecum



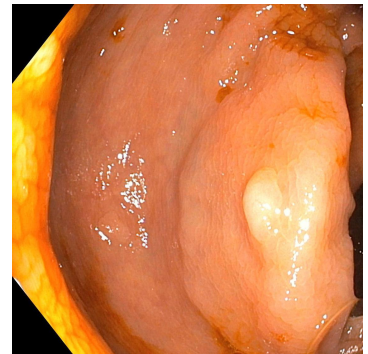

[4]Ascending Colon



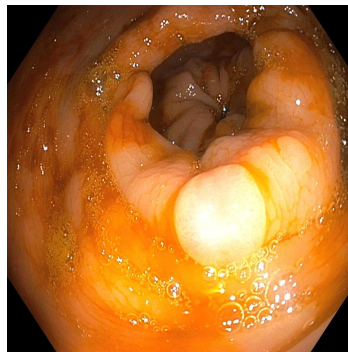

[5]Ascending Colon



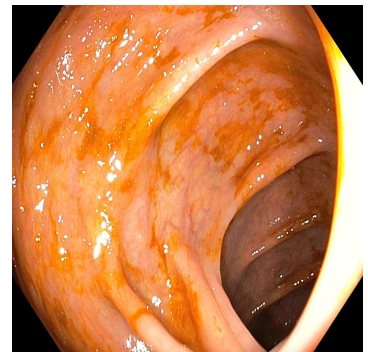

[6]Hepatic flexure



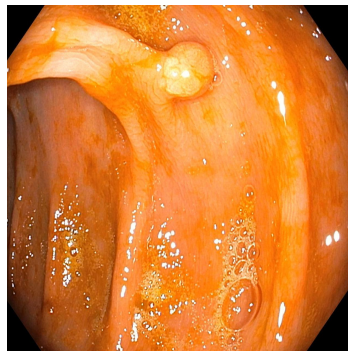

[7]Hepatic flexure



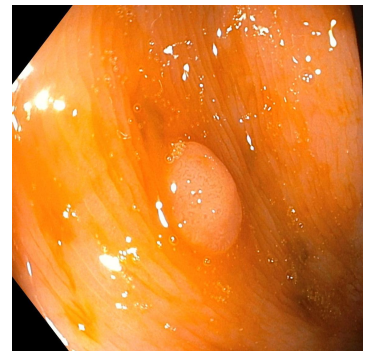

[8]Hepatic flexure

Signature

นพ.สวาท วิวัฒน์พัฒนกุล

Reported by EndoCAPTURE



โรงพยาบาลเพชรบูรณ์

203 ถ.สามัคคีชัย หมู่ - ตำบล/แขวง ในเมือง อำเภอ/เขต เมืองเพชรบูรณ์
จังหวัด เพชรบูรณ์ 67000

HN : 0988491

Name : นายจรัส วันแต่ง

Gender : ชาย

Age : 52 ปี

Operation Date : 15-06-2568 (09:05:26)

โครงการคัดกรองมะเร็งลำไส้ (Colonoscopy Screening)

Screening Report (Colonoscopy)



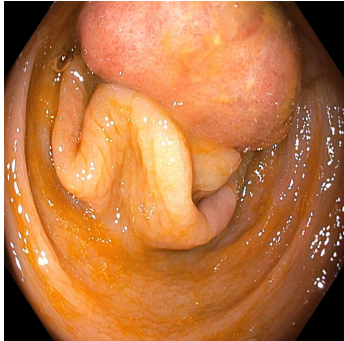

[9] Transverse Colon
polyp 1



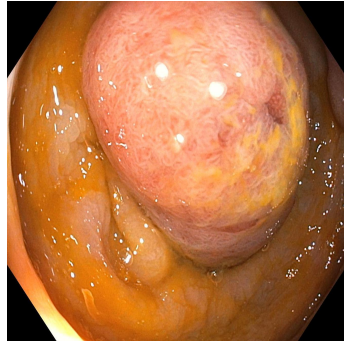

[10] Transverse Colon
polyp 1



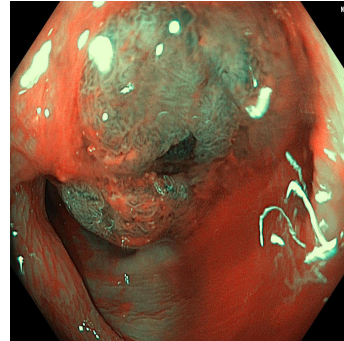

[11] Transverse Colon
polyp 1



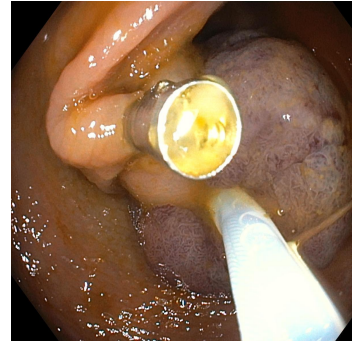

[12] Transverse Colon
polyp 1



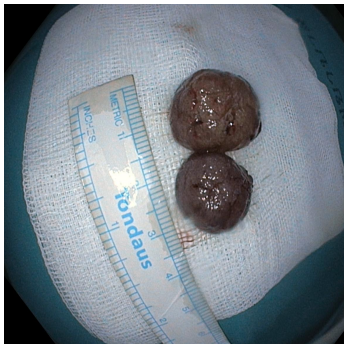

[13] Transverse Colon
polyp 1



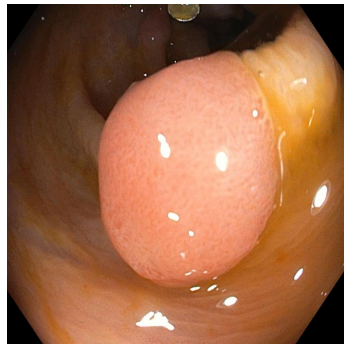

[14] Transverse Colon
polyp 2



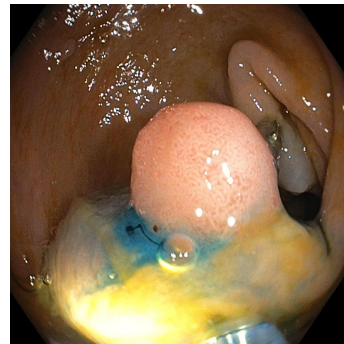

[15] Transverse Colon
polyp 2



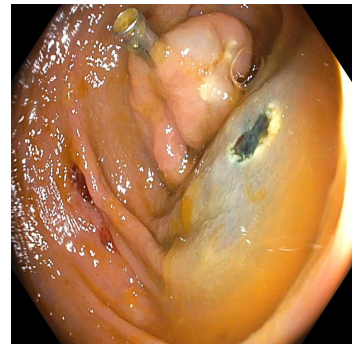

[16] Transverse Colon
post polypectomy



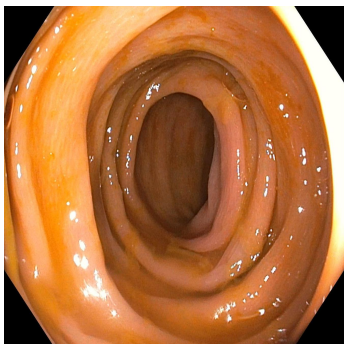

[17] Descending Colon



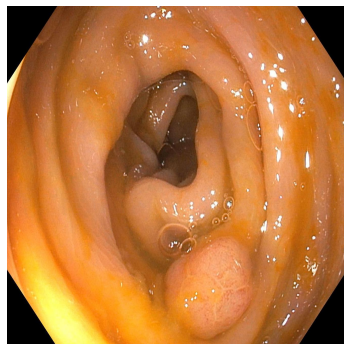

[18] Sigmoid Colon



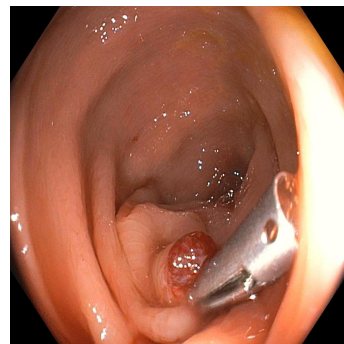

[19] Sigmoid Colon



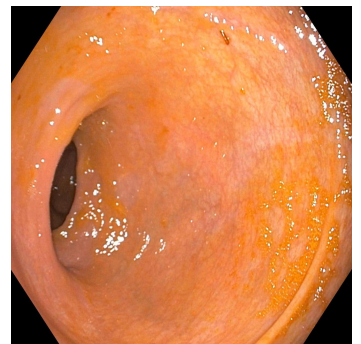

[20] Rectum



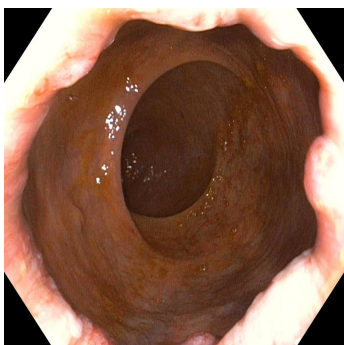

[21] Anal canal

Signature

uw.awa วิวัฒน์พัฒนา

Reported by EndoCAPTURE