โรงพยาบาลเพชรบูรณ์
203 ถ.สามัคคีชัย หมู่ - ตำบล/แขวง ในเมือง อำเภอ/เขต เมืองเพชรบูรณ์ จังหวัด เพชรบูรณ์ 67000

HN : 0989459
Name : นางทวีวรรณ ถนอมผล
Gender : หญิง
Age : 58 ปี
Operation Date : 15-06-2568 (15:16:23)

โครงการคัดกรองมะเร็งลำไส้ (Colonoscopy Screening)
Screening Report (Colonoscopy)

ENDOSCOPIST
นพ.ฟาโรห์ อุตมานันท์

ASSISTANTS
N/A

ATTENDENT

PATIENT IN: 15:16:23
OPERATION TIME : 15:16:23 - 15:35:24 (19 Minutes)
WITHDRAWAL TIME :
INSERTION TIME :
PLACE :
ENDOSCOPE USED : medica SN 00000 [medica]
BRIEF HISTORY : FIT + ve
INDICATION : Fit Positive
ANESTHESIA : IV sedation
MEDICATION : N/A
PRE-DIAGNOSTIC :
Boston Bowel Prep Score : -
BOWEL PREPARATION : None
TECHNIQUE : None
FINDINGS:

Anal canal:	Normal
Rectum:	Normal
Sigmoid Colon:	Colon polyp NICE II at sigmoid colon 50 cm from AV - > polypectomy
Descending Colon:	Normal
Splenic flexure:	Normal
Transverse Colon:	Normal
Hepatic flexure:	Normal
Ascending Colon:	Normal
Appendiceal Orifice:	Normal
Cecum:	Colon polyp NICE II at cecum - > polypectomy

POST-DIAGNOSTIC
C189 CA colon
PROCEDURE
4523 Colonoscopy
4542 Polypectomy

COMPLICATION : None Complication
ESTIMATED BLOOD LOSS : N/A
BLOOD TRANSFUSION : N/A
PLAN : N/A

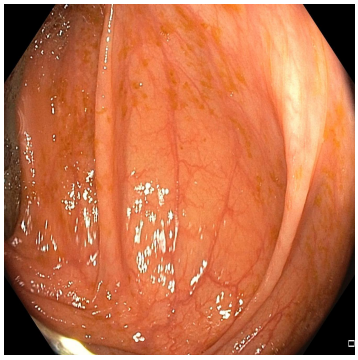
[1]

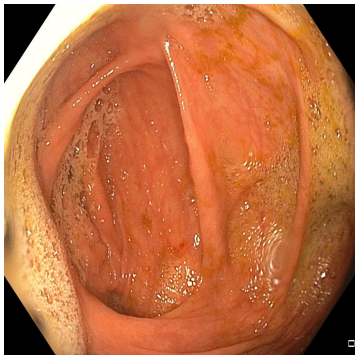
[2]

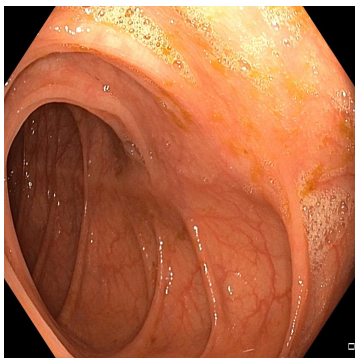
[3]

[4]

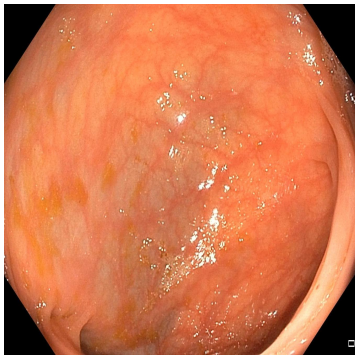
[5]

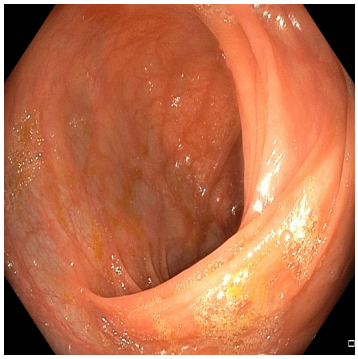
[6]

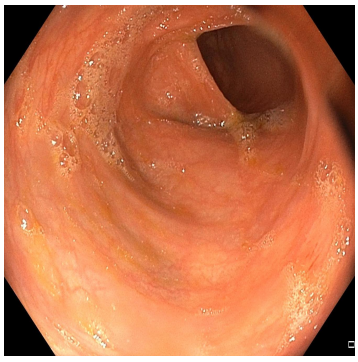
[7]

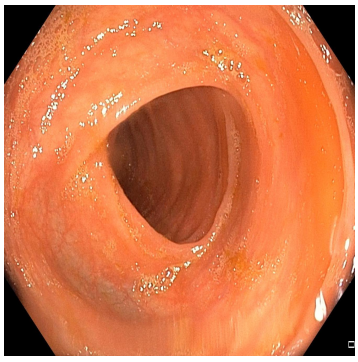
[8]

Signature ฟาโรห์ นพ.ฟาโรห์ อุตมานันท์ Reported by EndoCAPTURE

โรงพยาบาลเพชรบูรณ์

203 ถ.สามัคคีชัย หมู่ - ตำบล/แขวง ในเมือง อำเภอ/เขต เมืองเพชรบูรณ์
จังหวัด เพชรบูรณ์ 67000

HN : 0989459

Name : นางทวีวรรณ ถนอมผล
Gender : หญิง
Age : 58 ปี
Operation Date : 15-06-2568 (15:16:23)

โครงการคัดกรองมะเร็งลำไส้ (Colonoscopy Screening)
Screening Report (Colonoscopy)

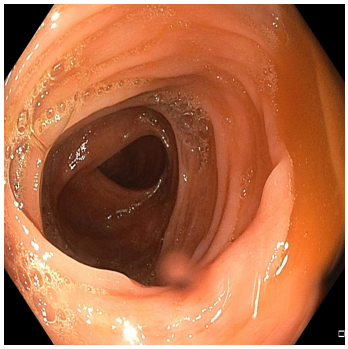
[9]

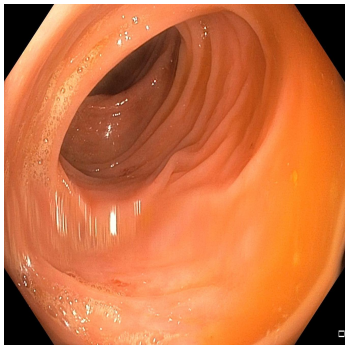
[10]

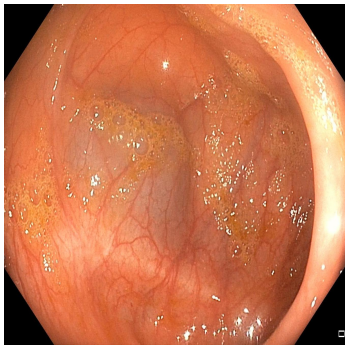
[11]

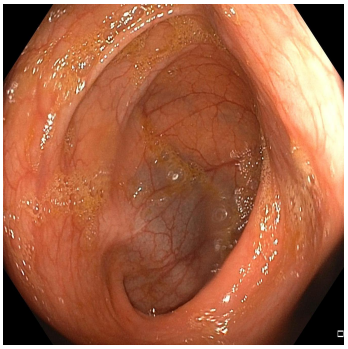
[12]

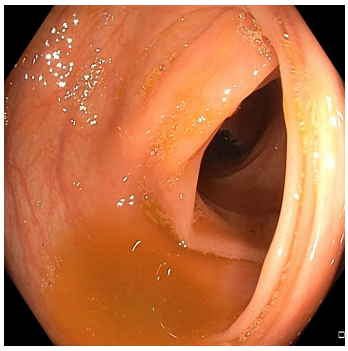
[13]

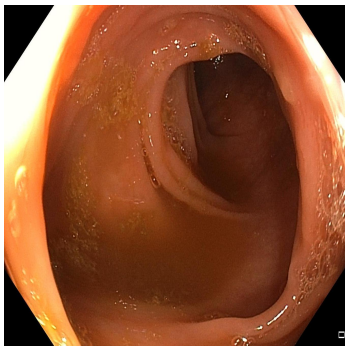
[14]

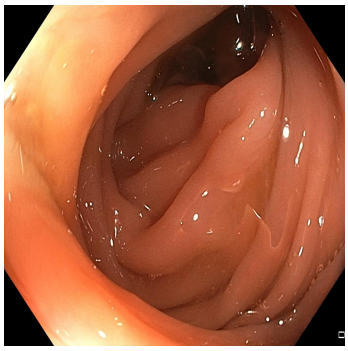
[15]

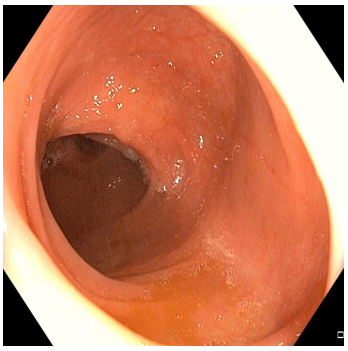
[16]

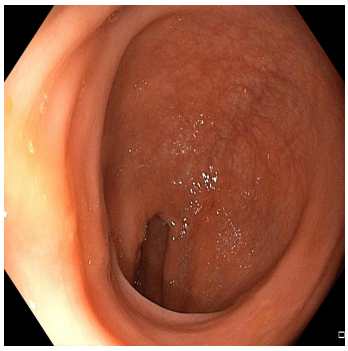
[17]

Signature ฟาโรห์ นพ.ฟาโรห์ อุตมานันท์ Reported by EndoCAPTURE