



โรงพยาบาลเพชรบูรณ์

203 ถ.สามัคคีชัย หมู่ - ตำบล/แขวง ในเมือง อำเภอ/เขต เมืองเพชรบูรณ์
จังหวัด เพชรบูรณ์ 67000

HN : 0989460

Name : นายบัญชา แพร่เป็ย

Gender : ชาย

Age : 65 ปี

Operation Date : 15-06-2568 (09:46:58)

โครงการคัดกรองมะเร็งลำไส้ (Colonoscopy Screening)

Screening Report (Colonoscopy)

ENDOSCOPIST

นพ.ทวีชัย สายวงศ์

ASSISTANTS

N/A

ATTENDENT

PATIENT IN: 09:46:58

OPERATION TIME : 09:46:58 - 10:15:39 (28 Minutes)

WITHDRAWAL TIME : 09:52:59 - 10:15:39 (22 Minutes)

INSERTION TIME : 09:46:58 - 09:52:59 (6 Minutes)

PLACE :

ENDOSCOPE USED : medica SN 00000 [medica]

BRIEF HISTORY : FIT+

INDICATION : Fit Positive

ANESTHESIA : IV sedation

MEDICATION : N/A

PRE-DIAGNOSTIC :

Boston Bowel Prep Score : C (**FAILURE**)

BOWEL PREPARATION : Good

TECHNIQUE : None

FINDINGS:

Anal canal:

Normal

Rectum:

Multiple small sessile polyp NICE I , small sessile polyp S/P biopsy

Sigmoid Colon:

Normal

Descending Colon:

Normal

Splenic flexure:

Normal

Transverse Colon:

Normal

Hepatic flexure:

Normal

Ascending Colon:

Two small sessile polyp s/p CNP x2

Appendiceal Orifice:

Normal

Cecum:

Normal

Terminal ileum:

Normal

POST-DIAGNOSTIC

K621 Rectal polyp

K635 Colonic polyp

PROCEDURE

4523 Colonoscopy

Polypectomy with Cold snare

COMPLICATION : No Immediate Complication

ESTIMATED BLOOD LOSS : N/A

BLOOD TRANSFUSION : N/A

PLAN : N/A



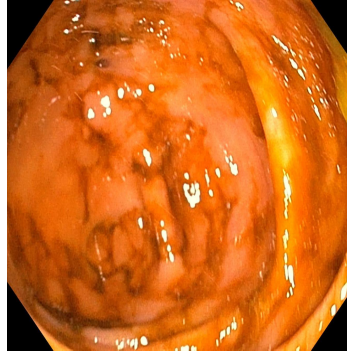

[1]Appendiceal Orifice



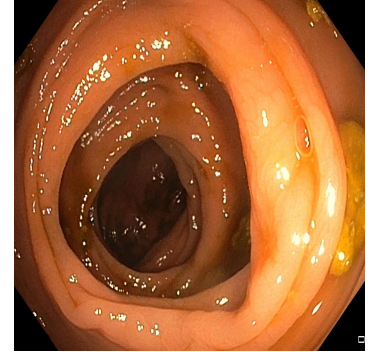

[2]Cecum



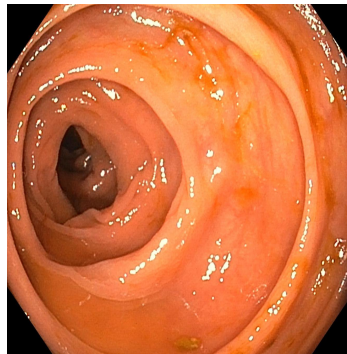

[3]Cecum



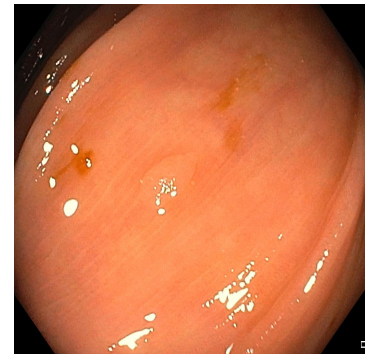

[4]Ascending Colon



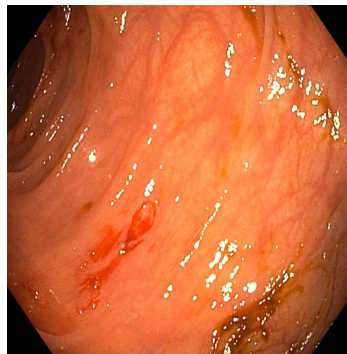

[5]Ascending Colon



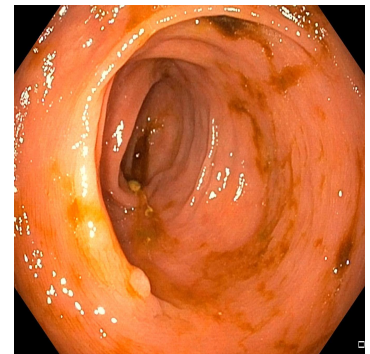

[6]Ascending Colon



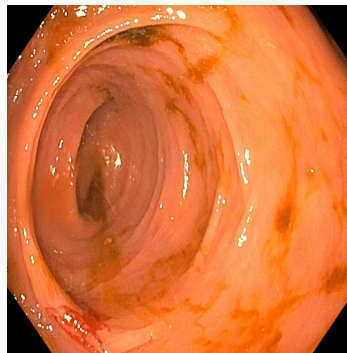

[7]Ascending Colon



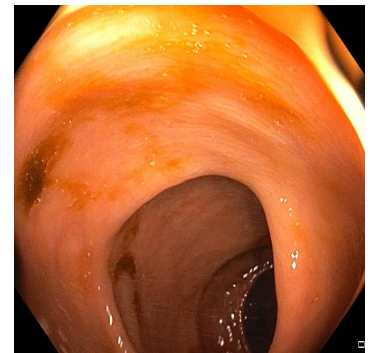

[8]Transverse Colon

Signature

นพ.ทวีชัย สายวงศ์

Reported by EndoCAPTURE



โรงพยาบาลเพชรบูรณ์

203 ถ.สามัคคีชัย หมู่ - ตำบล/แขวง ในเมือง อำเภอ/เขต เมืองเพชรบูรณ์
จังหวัด เพชรบูรณ์ 67000

HN : 0989460

Name : นายปัญญา แพรเปี้ย

Gender : ชาย

Age : 65 ปี

Operation Date : 15-06-2568 (09:46:58)

โครงการคัดกรองมะเร็งลำไส้ (Colonoscopy Screening)
Screening Report (Colonoscopy)



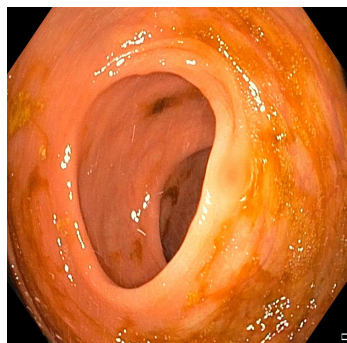

[9] Transverse Colon



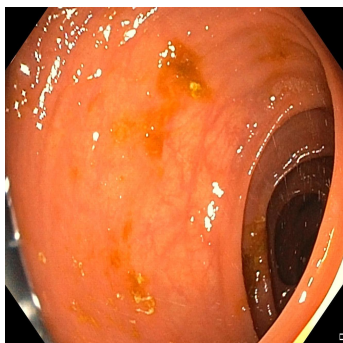

[10] Transverse Colon



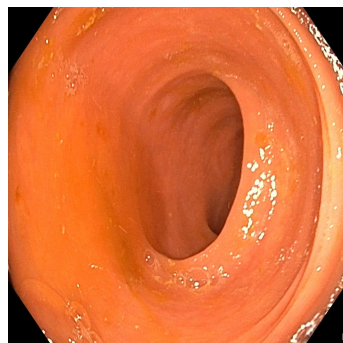

[11] Descending Colon



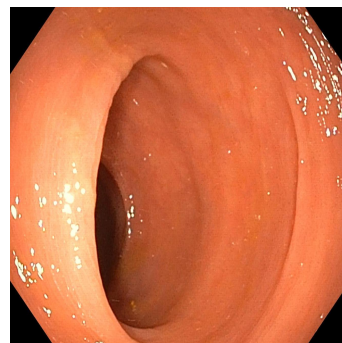

[12] Descending Colon



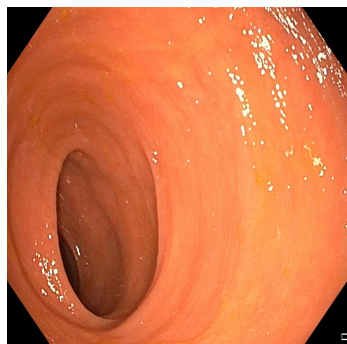

[13] Descending Colon



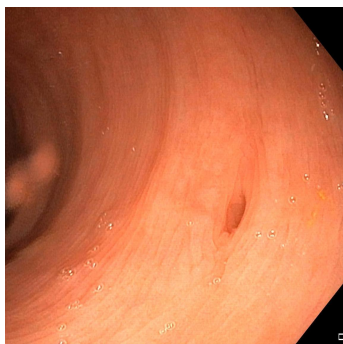

[14] Sigmoid Colon



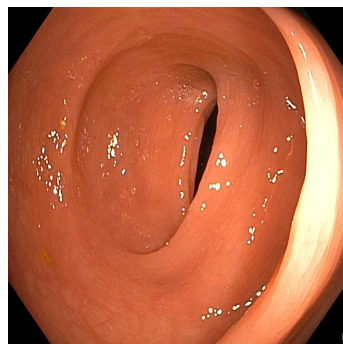

[15] Sigmoid Colon



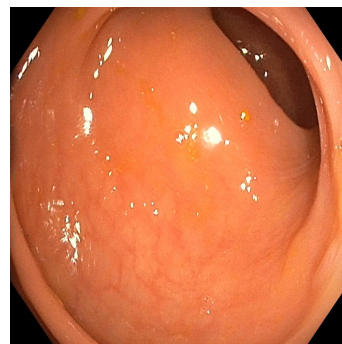

[16] Sigmoid Colon



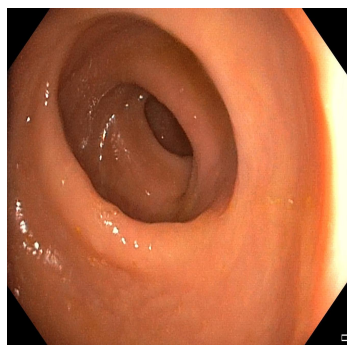

[17] Rectum



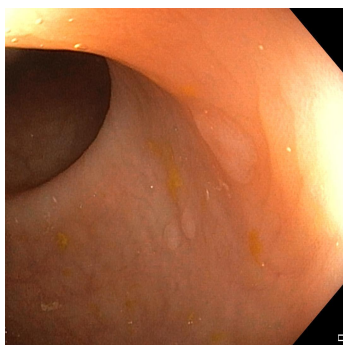

[18] Rectum



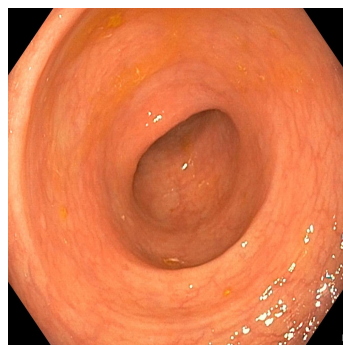

[19] Rectum



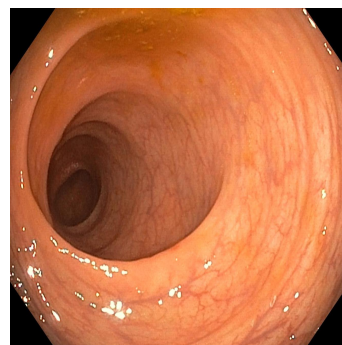

[20] Rectum



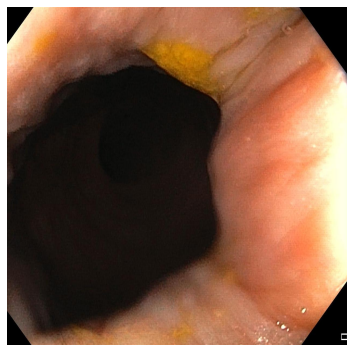

[21] Anal canal

Signature

นพ.ทวีชัย สายวงศ์

Reported by EndoCAPTURE