



โรงพยาบาลเสิงสาง

66 หมู่ 8 ตำบล/แขวง เสิงสาง
อำเภอ/เขต เสิงสาง จังหวัด นครราชสีมา

HN : 00001785

Name : นางสุพัตรา ไทสูงเนิน
Age : 01-01-1972 (53 ปี)

AN :

Gender: Female
Location :

โครงการคัดกรองมะเร็งลำไส้
(Colonoscopy Screening)

Operation Date : 10-03-2568 10:56:31

Treatment Coverage :

Screening Report (Colonoscopy)

ENDOSCOPIST

พ.อรรถพร ปฏิวงศ์ไพศาล

ASSISTANTS

N/A

ATTENDENT

PATIENT IN: 10:56:31

OPERATION TIME : 10:56:31 - 11:05:47 (9 Minutes)

WITHDRAWAL TIME : - 11:05:47 (665 Minutes)

INSERTION TIME : 10:56:31 - 00000000 (656 Minutes)

PLACE : Station02

ENDOSCOPE USED : medica SN 00000 [medica]

BRIEF HISTORY : FIT+

INDICATION : Fit Positive

ANESTHESIA : IV sedation

MEDICATION : N/A

PRE-DIAGNOSTIC : FIT+

BOWEL PREPARATION : Excellent

TECHNIQUE : None

FINDINGS:

Anal canal:	Normal
Rectum:	Normal
Sigmoid Colon:	Normal
Descending Colon:	Normal
Splenic flexure:	Normal
Transverse Colon:	Normal
Hepatic flexure:	Normal
Ascending Colon:	Normal
Appendiceal Orifice:	Normal
Cecum:	Normal
Terminal ileum:	Normal

POST-DIAGNOSTIC

Normal Colonoscopy

PROCEDURE

4523 Colonoscopy

COMPLICATION : None Complication

ESTIMATED BLOOD LOSS : N/A

BLOOD TRANSFUSION : N/A

PLAN : N/A

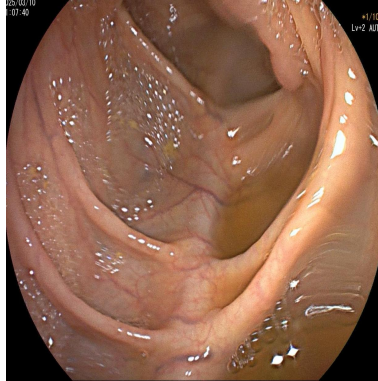

[1]Cecum

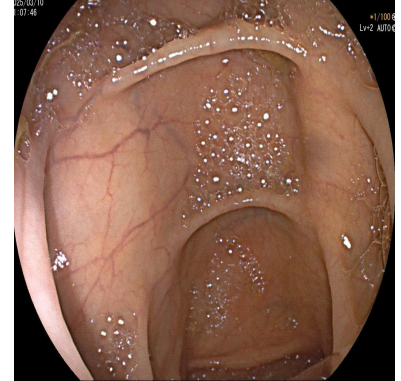

[2]Hepatic flexure

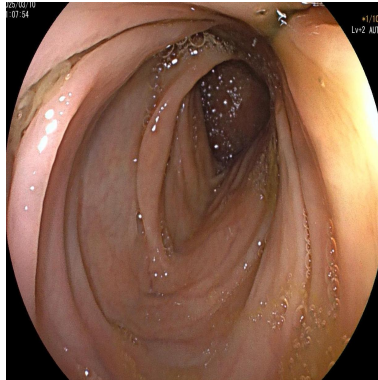

[3]Transverse Colon

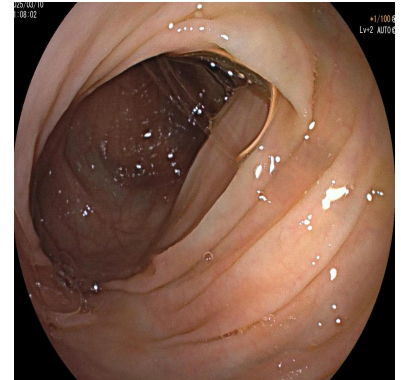

[4]Splenic flexure

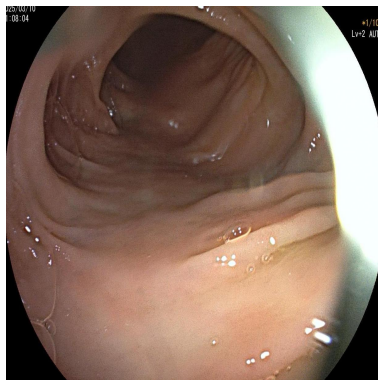

[5]Descending Colon

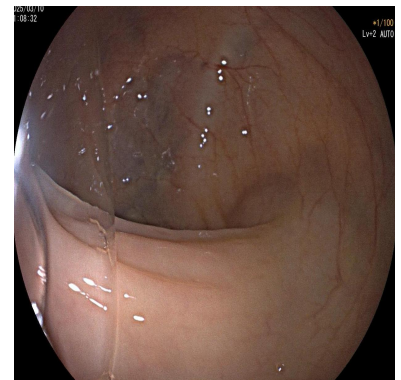

[6]Sigmoid Colon

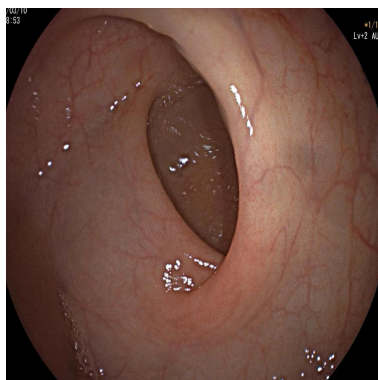

[7]Rectum

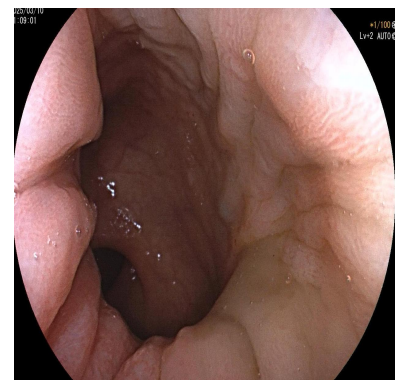

[8]Anal canal

Signature

พ.อรรถพร ปฏิวงศ์ไพศาล

Reported by EndoCAPTURE