



โรงพยาบาลเล็งสา

66 หมู่ 8 ตำบล/แขวง เล็งสา
อำเภอ/เขต เล็งสา จังหวัด นครราชสีมา

HN : 000004249

Name : นายมงคล สายยศ
Age : 01-01-1964 (61 ปี)

AN :

Gender: Male
Location :

โครงการคัดกรองมะเร็งลำไส้
(Colonoscopy Screening)

Screening Report (Colonoscopy)

Operation Date : 10-03-2568 10:17:48
Treatment Coverage :

ENDOSCOPIST

พญสุราณี บุญธรรม

ASSISTANTS

N/A

ATTENDENT

PATIENT IN: 10:17:48

OPERATION TIME : 10:17:48 - 10:18:25 (0 Minutes)

WITHDRAWAL TIME : - 10:18:25 (618 Minutes)

INSERTION TIME : 10:17:48 - 00000000 (617 Minutes)

PLACE :

ENDOSCOPE USED : medica SN 00000 [medica]

BRIEF HISTORY : fit+

INDICATION :

ANESTHESIA : N/A

MEDICATION : N/A

PRE-DIAGNOSTIC :

BOWEL PREPARATION : Good

TECHNIQUE : None

FINDINGS:

Anal canal: Normal

Rectum: Normal

Sigmoid Colon: polyp 30 cm from AV

Descending Colon: Normal

Splenic flexure: Normal

Transverse Colon: Normal

Hepatic flexure: Normal

Ascending Colon: Normal

Appendiceal Orifice: Normal

Cecum: Normal

Terminal ileum: Normal

POST-DIAGNOSTIC

K635 Colonic polyp

PROCEDURE

4542 Polypectomy

SPECIMEN : polyp 1 Bottle

COMPLICATION : None Complication

ESTIMATED BLOOD LOSS : N/A

BLOOD TRANSFUSION : N/A

PLAN : N/A



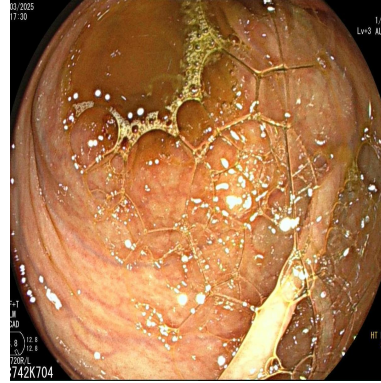

[1]Cecum



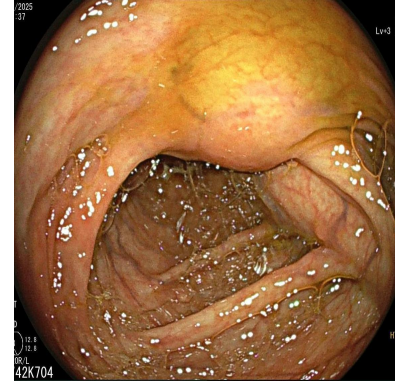

[2]Ascending Colon



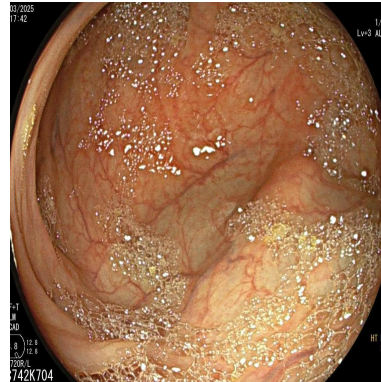

[3]Transverse Colon



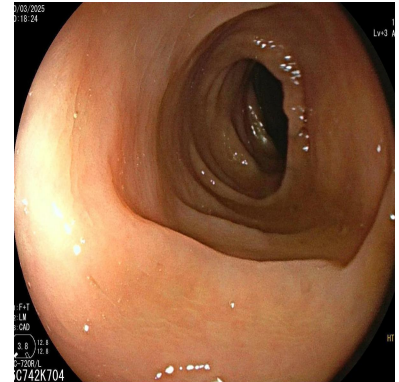

[4]Descending Colon



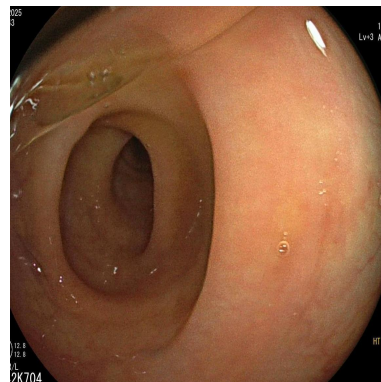

[5]Sigmoid Colon



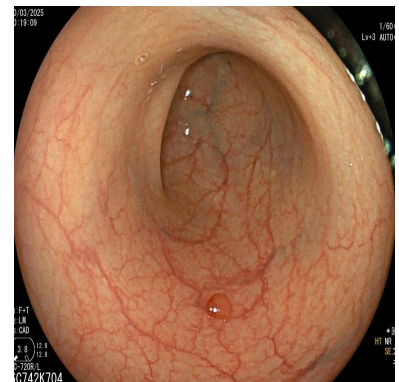

[6]Sigmoid Colon



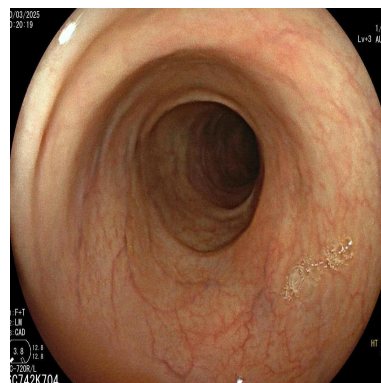

[7]Rectum



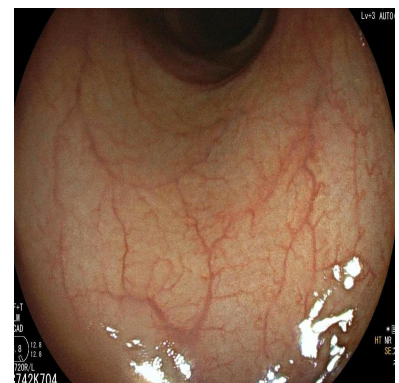

[8]Anal canal

Signature

พญสุราณี บุญธรรม

Reported by EndoCAPTURE