



โรงพยาบาลเล็งสา

66 หมู่ 8 ตำบล/แขวง เล็งสา
อำเภอ/เขต เล็งสา จังหวัด นครราชสีมา

HN : 00006305

Name : นายสุรินทร์ คตะอินทร์

Age : 01-01-1969 (56 ปี)

Operation Date : 10-03-2568 10:23:21

Treatment Coverage :

AN :

Gender: Male

Location :

โครงการคัดกรองมะเร็งลำไส้
(Colonoscopy Screening)

Screening Report (Colonoscopy)

ENDOSCOPIST

พญสุราณี บุญธรรม

ASSISTANTS

N/A

ATTENDENT

PATIENT IN: 10:23:21

OPERATION TIME : 10:23:21 - 10:39:58 (16
Minutes)

WITHDRAWAL TIME : - 10:39:58 (639 Minutes)

INSERTION TIME : 10:23:21 - 00000000 (623
Minutes)

PLACE :

ENDOSCOPE USED : medica SN 00000 [medica]

BRIEF HISTORY : fit+

INDICATION :

ANESTHESIA : N/A

MEDICATION : N/A

PRE-DIAGNOSTIC :

BOWEL PREPARATION : Fair

TECHNIQUE : None

FINDINGS:

Anal canal: internal hemorrhoid

Rectum: Normal

Sigmoid Colon: diverticulosis

Descending Colon: Normal

Splenic flexure: Normal

Transverse Colon: Normal

Hepatic flexure: small sessile polyp 130 cm
from AV

Ascending Colon: Normal

Appendiceal Orifice: Normal

Cecum: Normal

Terminal ileum: Normal

POST-DIAGNOSTIC

K635 Colonic polyp

K573 Diverticulitis/Diverticulosis/Diverticulum

I842 Internal hemorrhoids without
complication

PROCEDURE

4525 Biopsy

SPECIMEN : colonic polyp 1 Bottle

COMPLICATION : None Complication

ESTIMATED BLOOD LOSS : N/A

BLOOD TRANSFUSION : N/A

PLAN : N/A



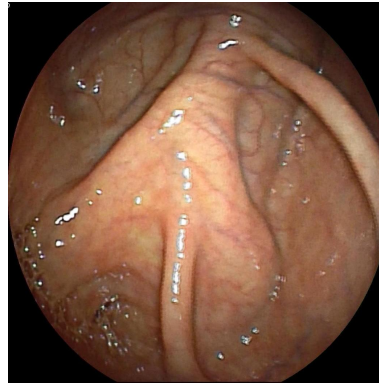

[1]Cecum



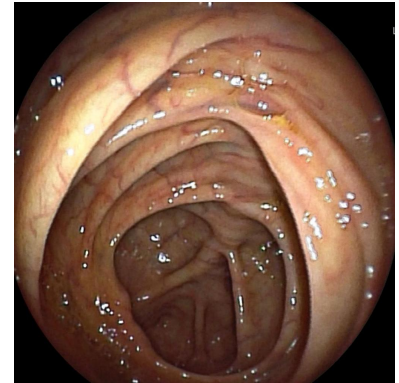

[2]Ascending Colon



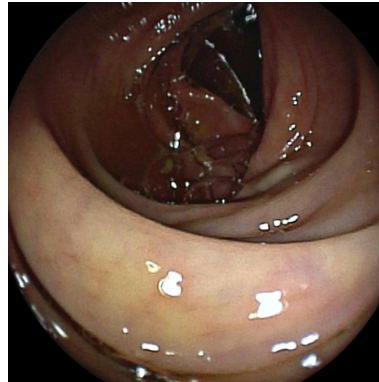

[3]Hepatic flexure



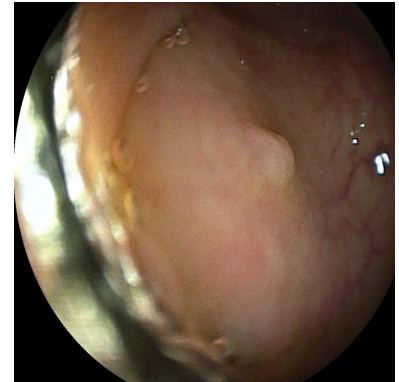

[4]Hepatic flexure



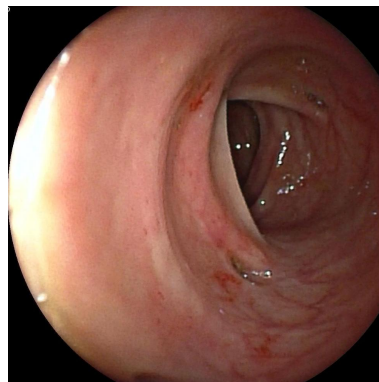

[5]Sigmoid Colon



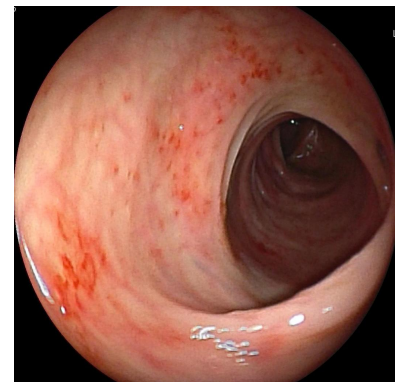

[6]Sigmoid Colon



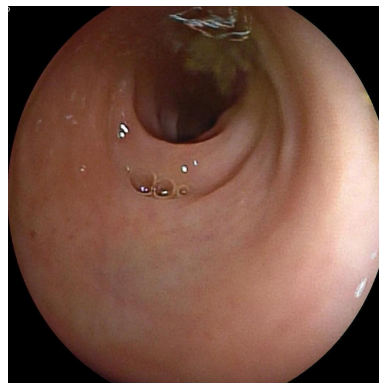

[7]Rectum



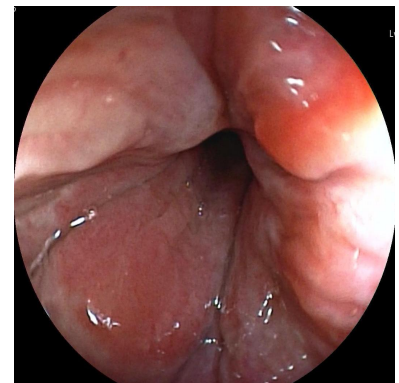

[8]Anal canal

Signature

พญสุราณี บุญธรรม

Reported by EndoCAPTURE