



โรงพยาบาลเลิ่งสา

66 หมู่ 8 ตำบล/แขวง เลิ่งสา
อำเภอ/เขต เลิ่งสา จังหวัด นครราชสีมา

HN : 000008507

Name : น.ส.พวย อ่อนเนน
Age : 01-01-1970 (55 ปี)

AN :

Gender: Female
Location :

โครงการคัดกรองมะเร็งลำไส้
(Colonoscopy Screening)

Screening Report (Colonoscopy)

Operation Date : 10-03-2568 10:47:02
Treatment Coverage :

ENDOSCOPIST

นพ.อรรถพร ปฏิวศ์ไพศาล

ASSISTANTS

N/A

ATTENDENT

PATIENT IN: 10:47:02

OPERATION TIME : 10:47:02 - 10:54:04 (7 Minutes)

WITHDRAWAL TIME : - 10:54:04 (654 Minutes)

INSERTION TIME : 10:47:02 - 00000000 (647 Minutes)

PLACE : Station02

ENDOSCOPE USED : medica SN 00000 [medica]

BRIEF HISTORY : FIT+

INDICATION : Fit Positive

ANESTHESIA : IV sedation

MEDICATION : N/A

PRE-DIAGNOSTIC : FIT+

BOWEL PREPARATION : Excellent

TECHNIQUE : None

FINDINGS:

Anal canal:	Normal
Rectum:	Normal
Sigmoid Colon:	Diverticulosis
Descending Colon:	Diverticulosis
Splenic flexure:	Normal
Transverse Colon:	Normal
Hepatic flexure:	Diverticulosis
Ascending Colon:	Diverticulosis
Appendiceal Orifice:	Normal
Cecum:	Normal
Terminal ileum:	Normal

POST-DIAGNOSTIC

K573 Diverticulitis/Diverticulosis/Diverticulum
PROCEDURE

4523 Colonoscopy

COMPLICATION : None Complication

ESTIMATED BLOOD LOSS : N/A

BLOOD TRANSFUSION : N/A

PLAN : N/A



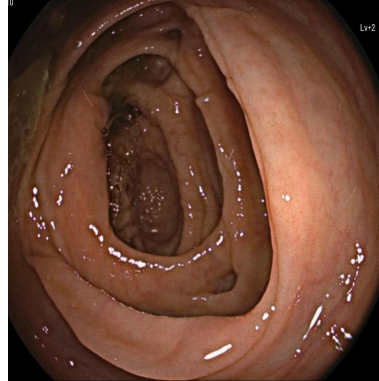

[1]Cecum



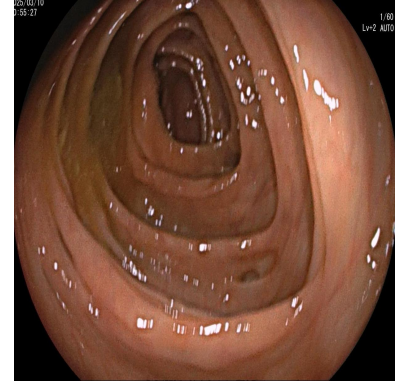

[2]Ascending Colon



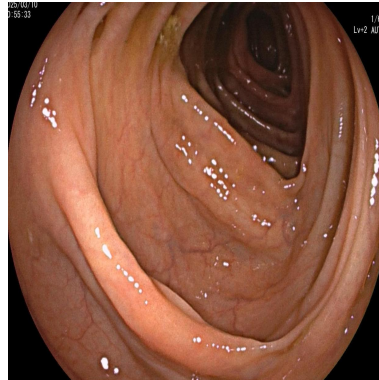

[3]Hepatic flexure



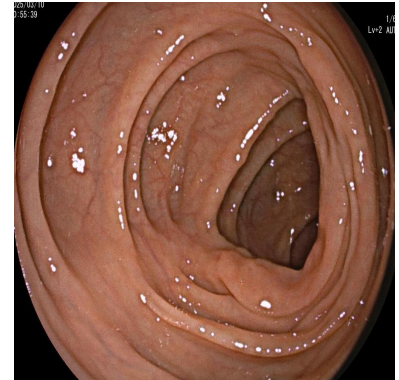

[4]Transverse Colon



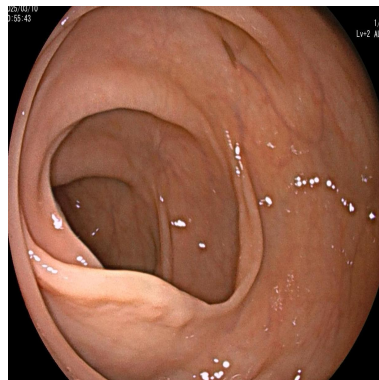

[5]Splenic flexure



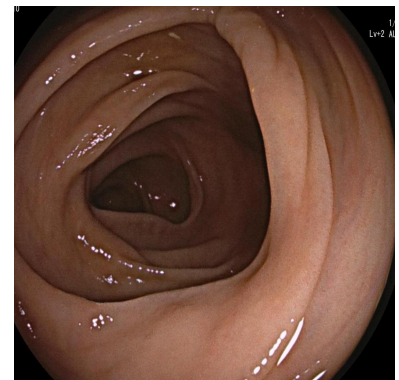

[6]Descending Colon



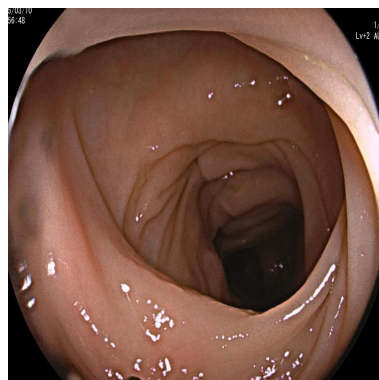

[7]Sigmoid Colon



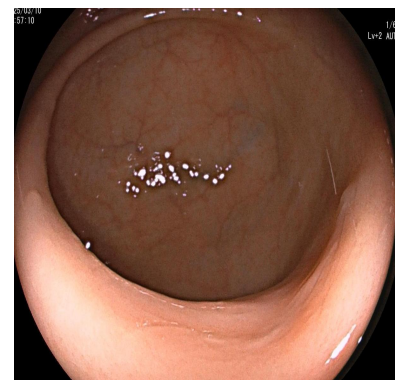

[8]Rectum

Signature

นพ.อรรถพร ปฏิวศ์ไพศาล

Reported by EndoCAPTURE