



โรงพยาบาลเลิ่งสาธ

HN : 000012854

AN :

66 หมู่ 8 ตำบล/แขวง เลิ่งสาธ
อำเภอ/เขต เลิ่งสาธ จังหวัด นครราชสีมา

Name : นายบุญเลิศ จันทอนแก่น

Gender: Male

Age : 01-01-1969 (56 ปี)

Location :

โครงการคัดกรองมะเร็งลำไส้

Operation Date : 11-03-2568 09:43:07

(Colonoscopy Screening)

Treatment Coverage :

Screening Report (Colonoscopy)

ENDOSCOPIST

พญ.สุราณี บุญธรรม

ASSISTANTS

N/A

ATTENDENT

PATIENT IN: 09:43:07

OPERATION TIME : 09:43:07 - 09:50:41 (7 Minutes)

WITHDRAWAL TIME : - 09:50:41 (590 Minutes)

INSERTION TIME : 09:43:07 - 00000000 (583 Minutes)

PLACE :

ENDOSCOPE USED : medica SN 00000 [medica]

BRIEF HISTORY : fit+

INDICATION :

ANESTHESIA : N/A

MEDICATION : N/A

PRE-DIAGNOSTIC :

BOWEL PREPARATION : Good

TECHNIQUE : None

FINDINGS:

Anal canal:	Normal
Rectum:	Normal
Sigmoid Colon:	Normal
Descending Colon:	Normal
Splenic flexure:	Normal
Transverse Colon:	Normal
Hepatic flexure:	Normal
Ascending Colon:	Normal
Appendiceal Orifice:	Normal
Cecum:	Normal
Terminal ileum:	Normal

POST-DIAGNOSTIC

Normal Colonoscopy

PROCEDURE

COMPLICATION : None Complication

ESTIMATED BLOOD LOSS : N/A

BLOOD TRANSFUSION : N/A

PLAN : N/A



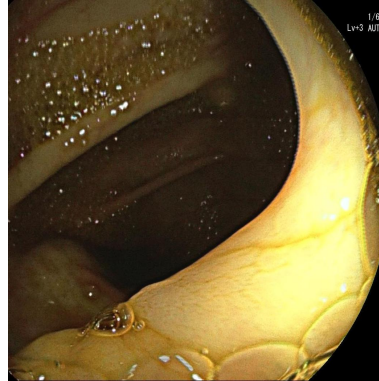

[1]Cecum



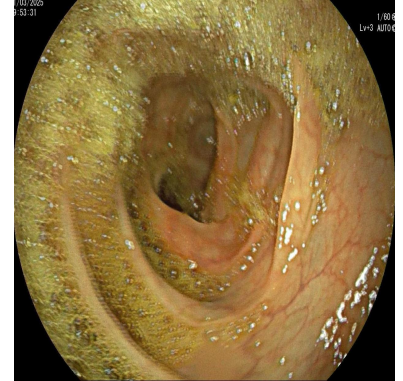

[2]Ascending Colon



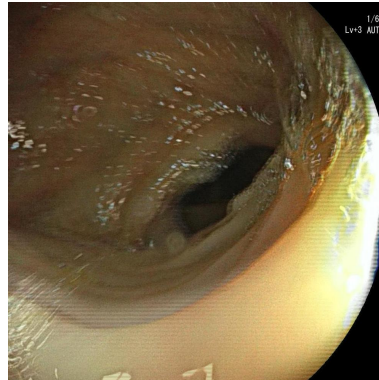

[3]Transverse Colon



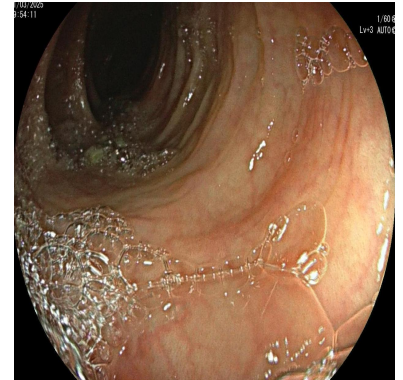

[4]Descending Colon



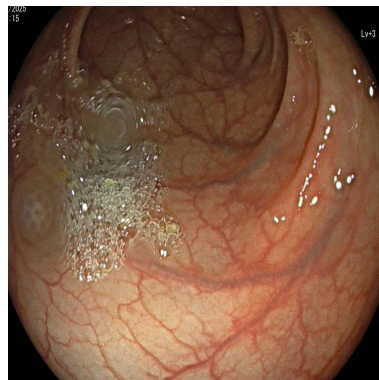

[5]Sigmoid Colon



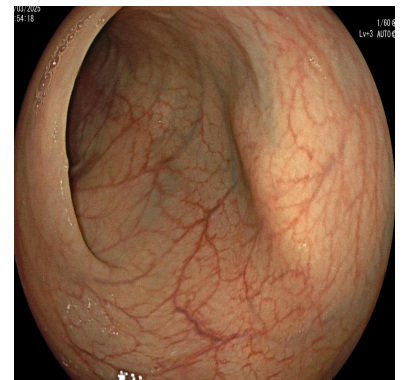

[6]Rectum



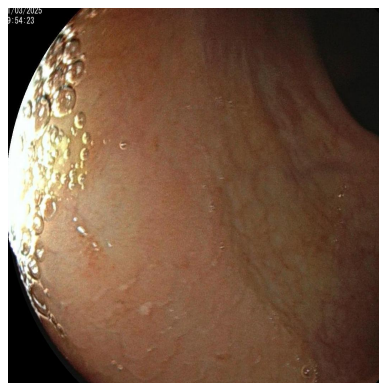

[7]Anal canal

Signature

พญ.สุราณี บุญธรรม

Reported by EndoCAPTURE