



โรงพยาบาลเลิ่งสา

66 หมู่ 8 ตำบล/แขวง เลิ่งสา
อำเภอ/เขต เลิ่งสา จังหวัด นครราชสีมา

HN : 000013056

Name : น.ส.พรทิพา ชันทองคำ
Age : 01-01-1959 (66 ปี)

AN :

Gender: Female
Location :

โครงการคัดกรองมะเร็งลำไส้
(Colonoscopy Screening)

Screening Report (Colonoscopy)

Operation Date : 11-03-2568 09:19:45
Treatment Coverage :

ENDOSCOPIST

พญ.สุราณี บุญธรรม

ASSISTANTS

N/A

ATTENDENT

PATIENT IN: 09:19:45

OPERATION TIME : 09:19:45 - 09:30:31 (10 Minutes)

WITHDRAWAL TIME : - 09:30:31 (570 Minutes)

INSERTION TIME : 09:19:45 - 00000000 (559 Minutes)

PLACE :

ENDOSCOPE USED : medica SN 00000 [medica]

BRIEF HISTORY : fit+

INDICATION : Fit Positive

ANESTHESIA : N/A

MEDICATION : N/A

PRE-DIAGNOSTIC :

BOWEL PREPARATION : Good

TECHNIQUE : None

FINDINGS:

Anal canal:	Normal
Rectum:	Normal
Sigmoid Colon:	Normal
Descending Colon:	Normal
Splenic flexure:	Normal
Transverse Colon:	Normal
Hepatic flexure:	Normal
Ascending Colon:	Normal
Appendiceal Orifice:	Normal
Cecum:	Normal
Terminal ileum:	Normal

POST-DIAGNOSTIC

Normal Colonoscopy

PROCEDURE

COMPLICATION : None Complication

ESTIMATED BLOOD LOSS : N/A

BLOOD TRANSFUSION : N/A

PLAN : N/A



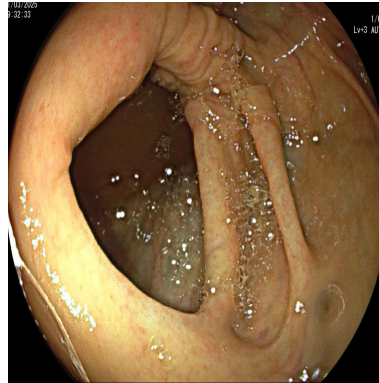

[1]Cecum



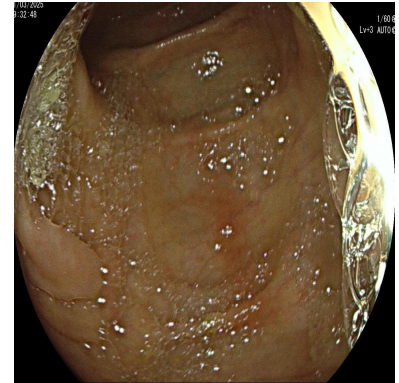

[2]Hepatic flexure



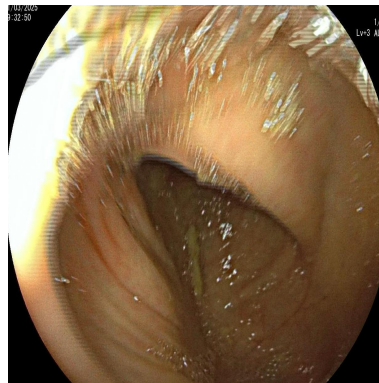

[3]Transverse Colon



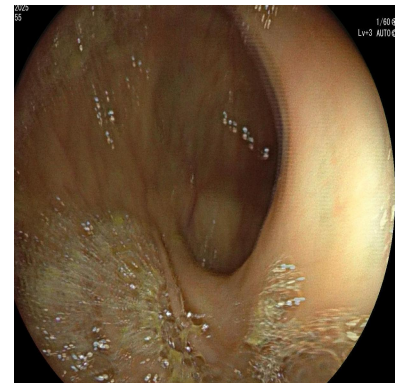

[4]Splenic flexure



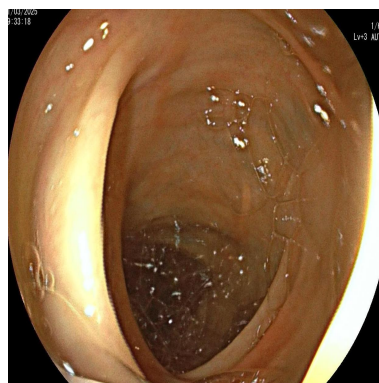

[5]Descending Colon



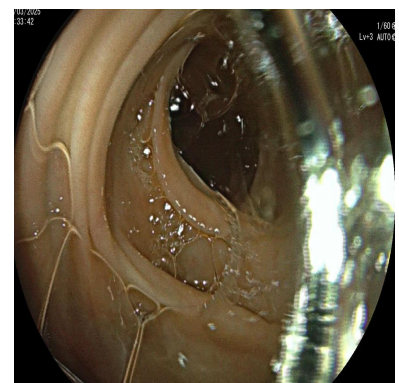

[6]Sigmoid Colon



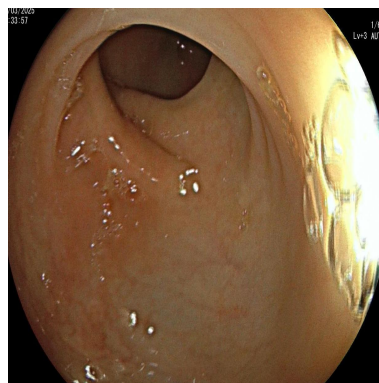

[7]Rectum



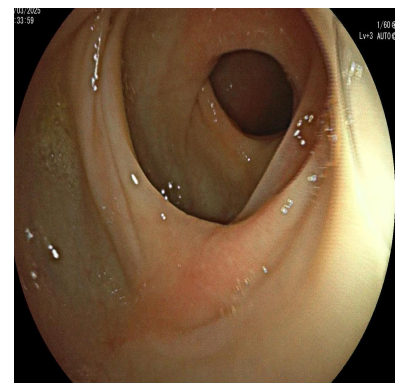

[8]Anal canal

Signature

พญ.สุราณี บุญธรรม

Reported by EndoCAPTURE