



โรงพยาบาลเลิ่งสาข

66 หมู่ 8 ตำบล/แขวง เลิ่งสาข
อำเภอ/เขต เลิ่งสาข จังหวัด นครราชสีมา

HN : 000018167

Name : นางพัช ป้อมกลาง
Age : 01-01-1966 (59 ปี)

AN :

Gender: Female
Location :

โครงการคัดกรองมะเร็งลำไส้
(Colonoscopy Screening)

Operation Date : 10-03-2568 12:54:38
Treatment Coverage :

Screening Report (Colonoscopy)

ENDOSCOPIST

พญ.พินันท์ วรณวงค์

ASSISTANTS

N/A

ATTENDENT

PATIENT IN: 12:54:38

OPERATION TIME : 12:54:38 - 13:14:38 (20 Minutes)

WITHDRAWAL TIME : - 13:14:38 (794 Minutes)

INSERTION TIME : 12:54:38 - 00000000 (774 Minutes)

PLACE :

ENDOSCOPE USED : medica SN 00000 [medica]

BRIEF HISTORY :

INDICATION : CRC screening

ANESTHESIA : N/A

MEDICATION : N/A

BOWEL PREPARATION : Excellent

TECHNIQUE : None

FINDINGS:

Anal canal:	Normal
Rectum:	Normal
Sigmoid Colon:	Normal
Descending Colon:	multiple pedunculated polyps 60 cm from av
Splenic flexure:	Normal
Transverse Colon:	Normal
Hepatic flexure:	diverticulus
Ascending Colon:	Normal
Appendiceal Orifice:	Normal
Cecum:	Normal
Terminal ileum:	Normal

POST-DIAGNOSTIC

K635 Colonic polyp

K573 Diverticulitis/Diverticulosis/Diverticulum

PROCEDURE

4523 Colonoscopy

4542 Polypectomy

F/U colonoscopy 1 yr

COMPLICATION : None Complication

ESTIMATED BLOOD LOSS : N/A

BLOOD TRANSFUSION : N/A

PLAN : N/A



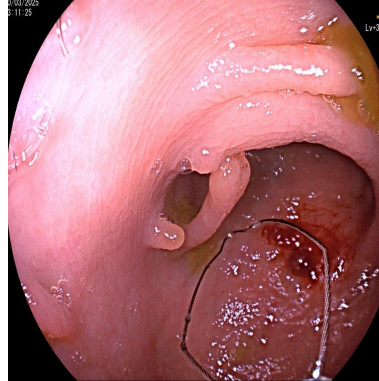

[1]



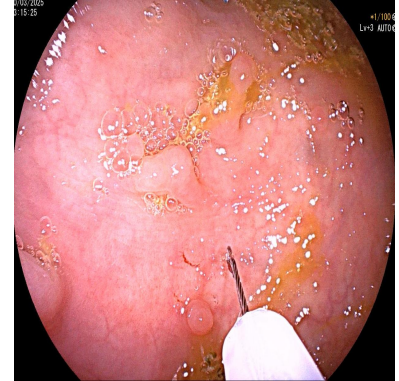

[2]



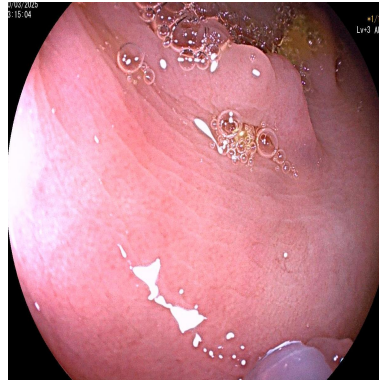

[3]



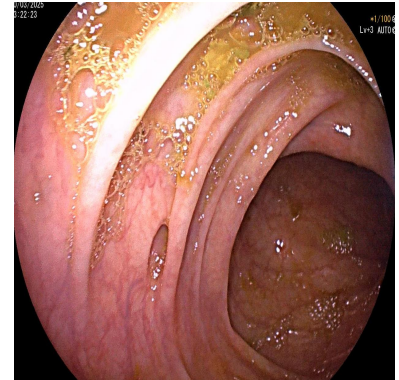

[4]

Signature _____ พญ.พินันท์ วรณวงค์

Reported by EndoCAPTURE