



โรงพยาบาลเลิ่งสา

66 หมู่ 8 ตำบล/แขวง เลิ่งสา
อำเภอ/เขต เลิ่งสา จังหวัด นครราชสีมา

HN : 000018223

Name : นางทองลา มุ่งเกิด
Age : 01-01-1959 (66 ปี)

AN :

Gender: Female
Location :

โครงการคัดกรองมะเร็งลำไส้

(Colonoscopy Screening)

Screening Report (Colonoscopy)

Operation Date : 10-03-2568 11:48:08

Treatment Coverage :

ENDOSCOPIST

พว.อรรถพร ปฏินวงศ์ไพศาล

ASSISTANTS

N/A

ATTENDENT

PATIENT IN: 11:48:08

OPERATION TIME : 11:48:08 - 11:55:20 (7 Minutes)

WITHDRAWAL TIME : - 11:55:20 (715 Minutes)

INSERTION TIME : 11:48:08 - 00000000 (708 Minutes)

PLACE : Station02

ENDSCOPE USED : medica SN 00000 [medica]

BRIEF HISTORY : FIT+

INDICATION : Fit Positive

ANESTHESIA : IV sedation

MEDICATION : N/A

PRE-DIAGNOSTIC : FIT+

BOWEL PREPARATION : Excellent

TECHNIQUE : CO2 Sufflation

FINDINGS:

Anal canal:	Normal
Rectum:	Normal
Sigmoid Colon:	Normal
Descending Colon:	Normal
Splenic flexure:	Normal
Transverse Colon:	Normal
Hepatic flexure:	small sessile polyp 60 cm
Ascending Colon:	Normal
Appendiceal Orifice:	Normal
Cecum:	Normal
Terminal ileum:	Normal

POST-DIAGNOSTIC

K635 Colonic polyp

PROCEDURE

4523 Colonoscopy

4542 Polypectomy

SPECIMEN : polyps 1 Bottle

COMPLICATION : None Complication

ESTIMATED BLOOD LOSS : N/A

BLOOD TRANSFUSION : N/A

PLAN : N/A



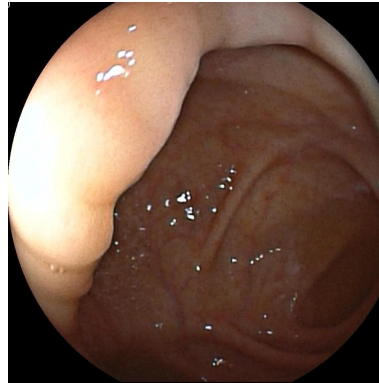

[1]Cecum



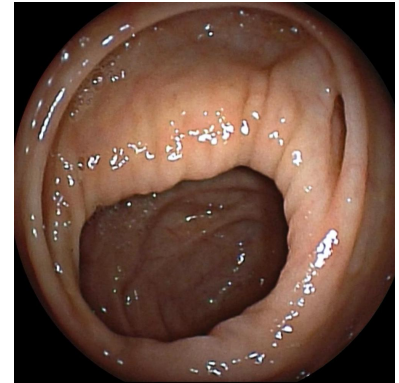

[2]Ascending Colon



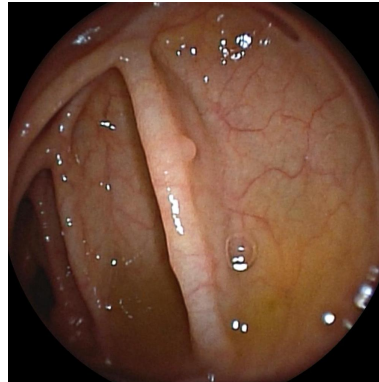

[3]Hepatic flexure
small sessile



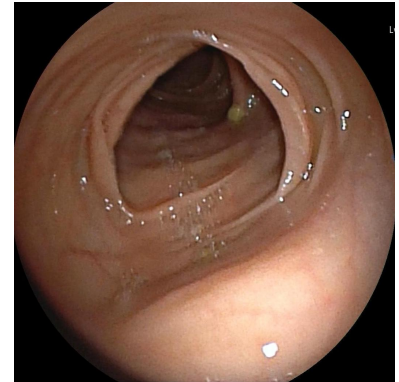

[4]Splenic flexure



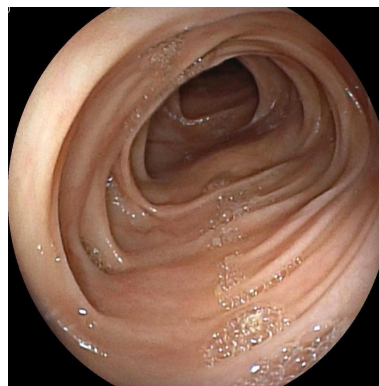

[5]Descending Colon



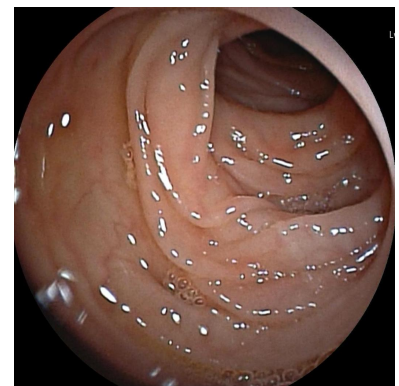

[6]Sigmoid Colon



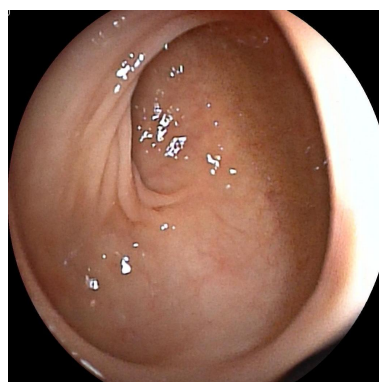

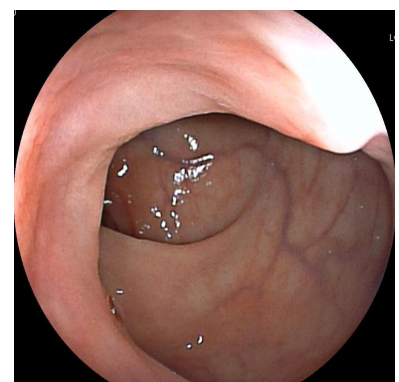

Signature _____ พว.อรรถพร ปฏินวงศ์ไพศาล

um
Reported by EndoCAPTURE