



โรงพยาบาลเลิ่งสาธ

66 หมู่ 8 ตำบล/แขวง เลิ่งสาธ
อำเภอ/เขต เลิ่งสาธ จังหวัด นครราชสีมา

HN : 000018223

Name : นางทองลา มุ่งเกิด
Age : 01-01-1959 (66 ปี)

AN :

Gender: Female
Location :

โครงการคัดกรองมะเร็งลำไส้
(Colonoscopy Screening)

Operation Date : 10-03-2568 12:04:59
Treatment Coverage :

Screening Report (Colonoscopy)

ENDOSCOPIST

ASSISTANTS

ATTENDENT

พ.อ.อรรถพร ปฏิจวงศ์ไพศาล

N/A

PATIENT IN: 12:04:59

OPERATION TIME : 12:04:59 - 12:05:09 (0 Minutes)

WITHDRAWAL TIME : - 12:05:09 (725 Minutes)

INSERTION TIME : 12:04:59 - 00000000 (724 Minutes)

PLACE :

ENDOSCOPE USED : medica SN 00000 [medica]

BRIEF HISTORY : FIT+

INDICATION : Fit Positive

ANESTHESIA : IV sedation

MEDICATION : N/A

PRE-DIAGNOSTIC : FIT+

BOWEL PREPARATION : Excellent

TECHNIQUE : CO2 Sufflation

FINDINGS:

Anal canal: Normal

Rectum: Normal

Sigmoid Colon: Normal

Descending Colon: Normal

Splenic flexure: Normal

Transverse Colon: Normal

Hepatic flexure: small sessile polyp 60 cm

Ascending Colon: Normal

Appendiceal Orifice: Normal

Cecum: Normal

Terminal ileum: Normal

POST-DIAGNOSTIC

K635 Colonic polyp

PROCEDURE

4523 Colonoscopy

4542 Polypectomy

SPECIMEN : polyps 1 Bottle

COMPLICATION : None Complication

ESTIMATED BLOOD LOSS : N/A

BLOOD TRANSFUSION : N/A

PLAN : N/A



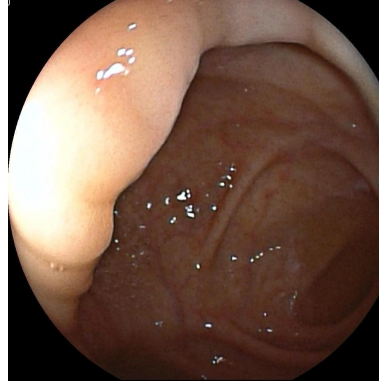

[1]Cecum



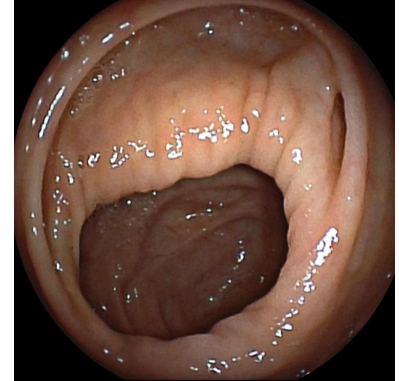

[2]Ascending Colon



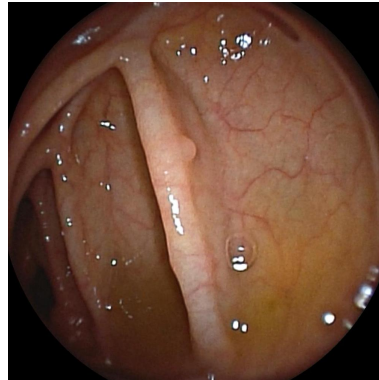

[3]Hepatic flexure
small sessile



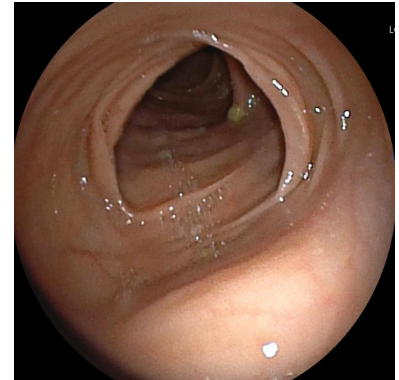

[4]Splenic flexure



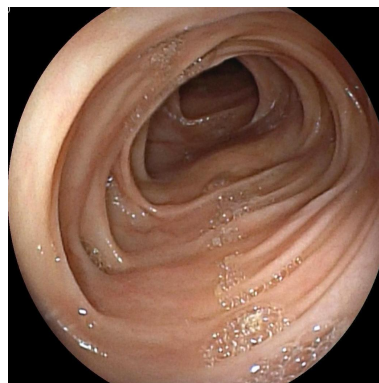

[5]Descending Colon



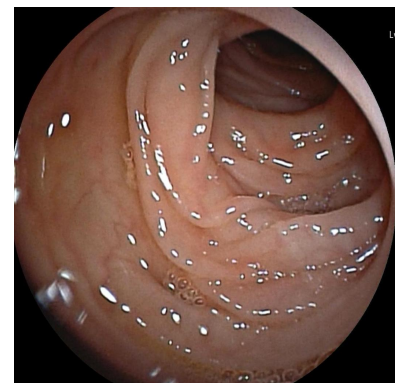

[6]Sigmoid Colon



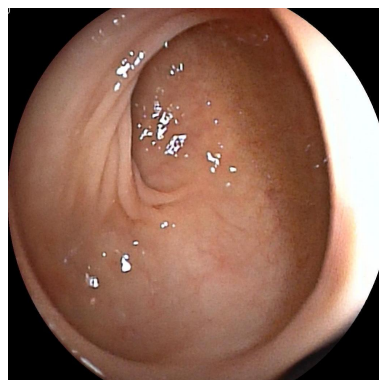

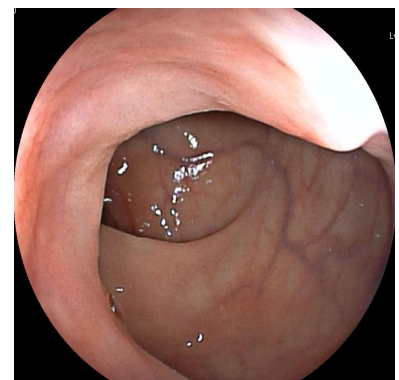

Signature

พ.อ.อรรถพร ปฏิจวงศ์ไพศาล

um
Reported by EndoCAPTURE