



โรงพยาบาลเล็งสาข

HN : 000037092

AN :

66 หมู่ 8 ตำบล/แขวง เล็งสาข
อำเภอ/เขต เล็งสาข จังหวัด นครราชสีมา

Name : นายสุรยุทธ ไร่ไสว
Age : 01-01-1962 (63 ปี)

Gender: Male
Location :

โครงการคัดกรองมะเร็งลำไส้
(Colonoscopy Screening)

Operation Date : 10-03-2568 11:03:06
Treatment Coverage :

Screening Report (Colonoscopy)

ENDOSCOPIST

นพ.กฤษฎา วิระเสถียร

ASSISTANTS

N/A

ATTENDENT

PATIENT IN: 11:03:06

OPERATION TIME : 11:03:06 - 11:27:16 (24 Minutes)

WITHDRAWAL TIME : - 11:27:16 (687 Minutes)

INSERTION TIME : 11:03:06 - 00000000 (663 Minutes)

PLACE :

ENDOSCOPE USED : medica SN 00000 [medica]

BRIEF HISTORY : FOT+

INDICATION : CRC screening

ANESTHESIA : IV sedation

MEDICATION : N/A

PRE-DIAGNOSTIC :

BOWEL PREPARATION : Excellent

TECHNIQUE : None

FINDINGS:

Anal canal:	Normal
Rectum:	Normal
Sigmoid Colon:	Normal
Descending Colon:	Normal
Splenic flexure:	Normal
Transverse Colon:	Normal
Hepatic flexure:	Normal
Ascending Colon:	sessile polyp 2 mm NICE 1
Appendiceal Orifice:	Normal
Cecum:	Normal
Terminal ileum:	Normal

POST-DIAGNOSTIC

K635 Colonic polyp

PROCEDURE

4523 Colonoscopy

4542 Polypectomy

COMPLICATION : None Complication

ESTIMATED BLOOD LOSS : N/A

BLOOD TRANSFUSION : N/A

PLAN : N/A



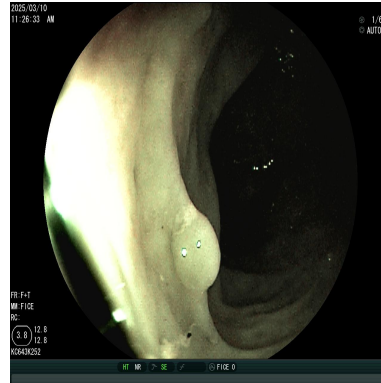

[1]



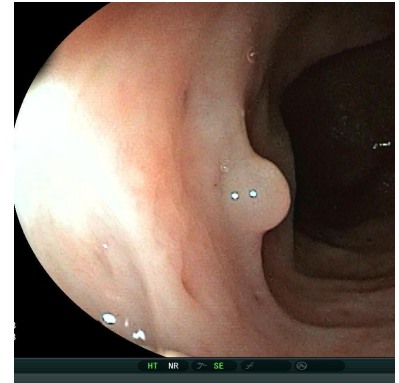

[2]



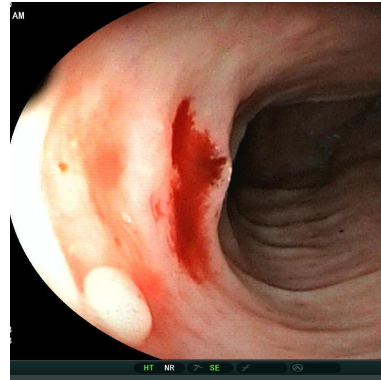

[3]



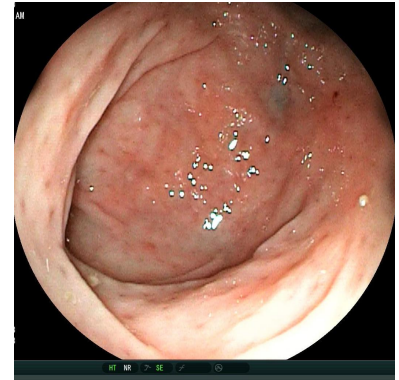

[4]



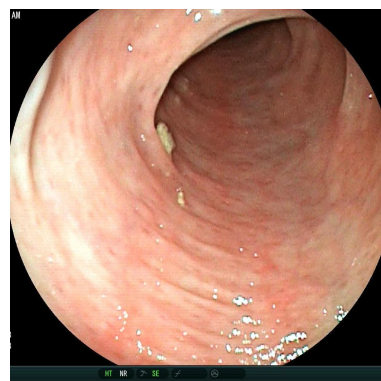

[5]



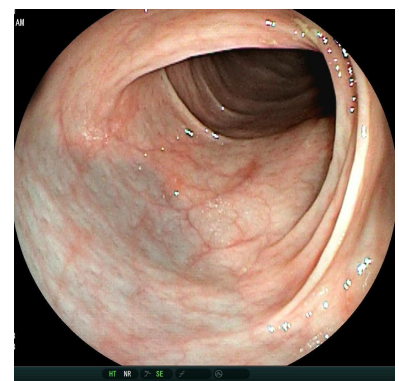

[6]



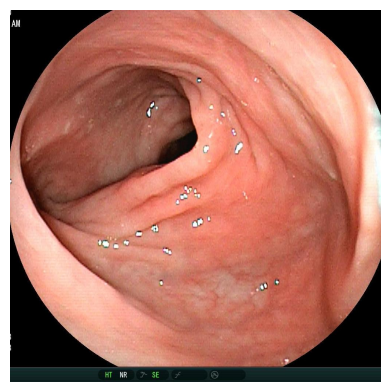

[7]



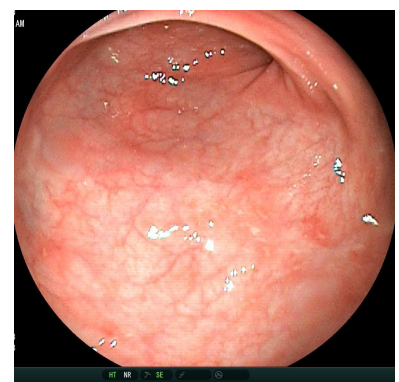

[8]

Signature _____ นพ.กฤษฎา วิระเสถียร

Reported by EndoCAPTURE