



โรงพยาบาลเล็งสาข

HN : 000047055

AN :

66 หมู่ 8 ตำบล/แขวง เล็งสาข
อำเภอ/เขต เล็งสาข จังหวัด นครราชสีมา

Name : นายพิชัย แซ่กั
Age : 01-01-1971 (54 ปี)

Gender: Male
Location :

โครงการคัดกรองมะเร็งลำไส้
(Colonoscopy Screening)

Operation Date : 10-03-2568 11:07:09
Treatment Coverage :

Screening Report (Colonoscopy)

ENDOSCOPIST

พญสุราณี บุญธรรม

ASSISTANTS

N/A

ATTENDENT

PATIENT IN: 11:07:09

OPERATION TIME : 11:07:09 - 11:21:22 (14 Minutes)

WITHDRAWAL TIME : - 11:21:22 (681 Minutes)

INSERTION TIME : 11:07:09 - 00000000 (667 Minutes)

PLACE :

ENDOSCOPE USED : medica SN 00000 [medica]

BRIEF HISTORY : fit+

INDICATION : Fit Positive

ANESTHESIA : N/A

MEDICATION : N/A

PRE-DIAGNOSTIC :

BOWEL PREPARATION : Good

TECHNIQUE : None

FINDINGS:

Anal canal: Normal
Rectum: polyp size 0.5 cm 10 cm from AV
Sigmoid Colon: Normal
Descending Colon: Normal
Splenic flexure: Normal
Transverse Colon: Normal
Hepatic flexure: Normal
Ascending Colon: Normal
Appendiceal Orifice: Normal
Cecum: Normal
Terminal ileum: Normal

POST-DIAGNOSTIC

K635 Colonic polyp

PROCEDURE

4542 Polypectomy

SPECIMEN : polyp 1 Bottle

COMPLICATION : None Complication

ESTIMATED BLOOD LOSS : N/A

BLOOD TRANSFUSION : N/A

PLAN : N/A



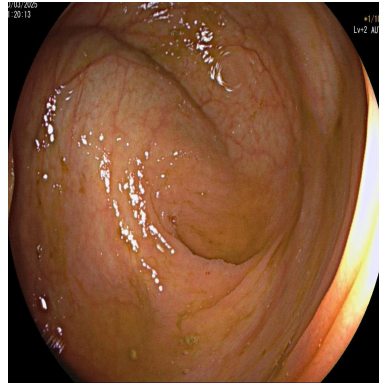

[1]Cecum



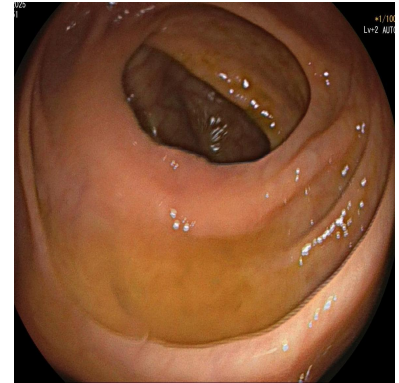

[2]Ascending Colon



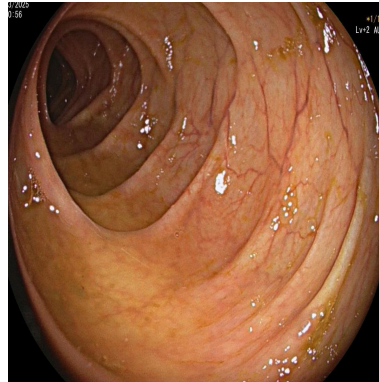

[3]Transverse Colon



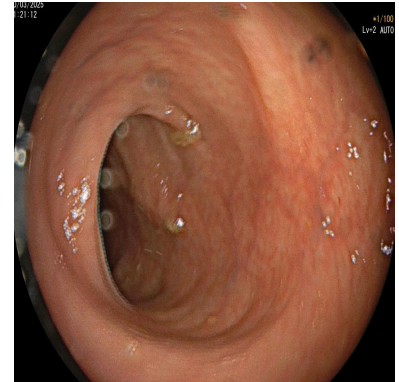

[4]Descending Colon



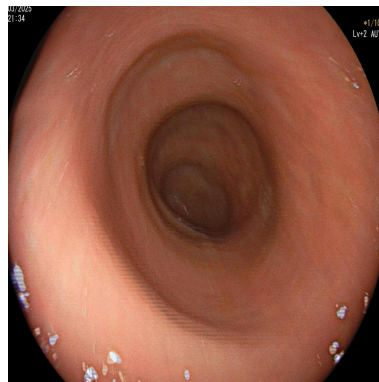

[5]Sigmoid Colon



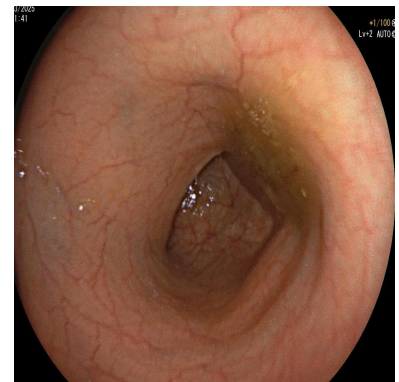

[6]Rectum



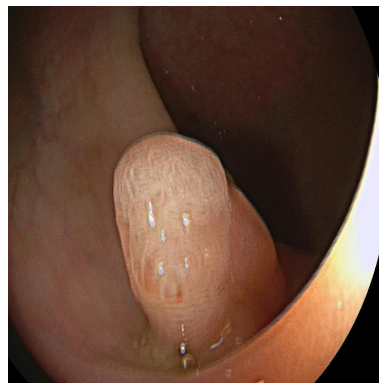

[7]Rectum

Signature

พญสุราณี บุญธรรม

Reported by EndoCAPTURE