



โรงพยาบาลเล็งสาข

66 หมู่ 8 ตำบล/แขวง เล็งสาข
อำเภอ/เขต เล็งสาข จังหวัด นครราชสีมา

HN : 000049066

Name : นายดุสิต หั่วหาญ
Age : 01-01-1972 (53 ปี)

AN :

Gender: Male
Location :

โครงการคัดกรองมะเร็งลำไส้
(Colonoscopy Screening)

Operation Date : 11-03-2568 12:05:38
Treatment Coverage :

Screening Report (Colonoscopy)

ENDOSCOPIST

พญ.สุราสินี บุญธรรม

ASSISTANTS

N/A

ATTENDENT

PATIENT IN: 12:05:38

OPERATION TIME : 12:05:38 - 12:16:54 (11 Minutes)

WITHDRAWAL TIME : - 12:16:54 (736 Minutes)

INSERTION TIME : 12:05:38 - 00000000 (725 Minutes)

PLACE :

ENDOSCOPE USED : medica SN 00000 [medica]

BRIEF HISTORY : fit+

INDICATION : Fit Positive

ANESTHESIA : Topical

MEDICATION : N/A

PRE-DIAGNOSTIC :

BOWEL PREPARATION : Good

TECHNIQUE : None

FINDINGS:

Anal canal:	Normal
Rectum:	Normal
Sigmoid Colon:	Normal
Descending Colon:	Normal
Splenic flexure:	Normal
Transverse Colon:	Normal
Hepatic flexure:	Normal
Ascending Colon:	Normal
Appendiceal Orifice:	Normal
Cecum:	Normal
Terminal ileum:	Normal

POST-DIAGNOSTIC

Normal Colonoscopy

PROCEDURE

COMPLICATION : None Complication

ESTIMATED BLOOD LOSS : N/A

BLOOD TRANSFUSION : N/A

PLAN : N/A



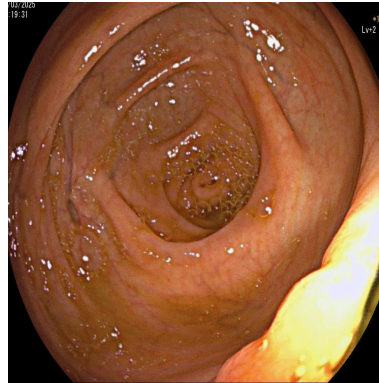

[1]Cecum



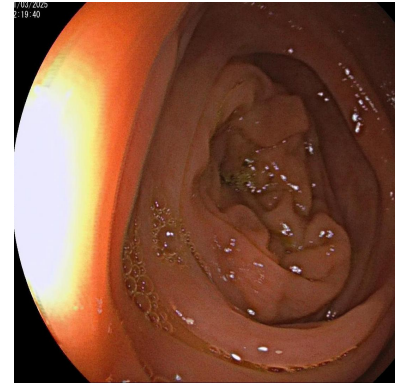

[2]Ascending Colon



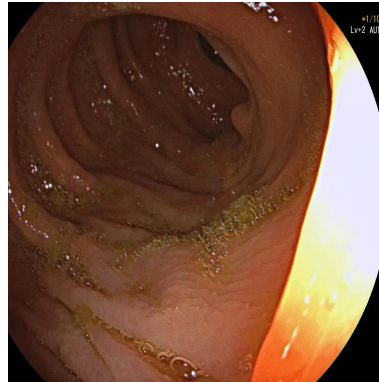

[3]Transverse Colon



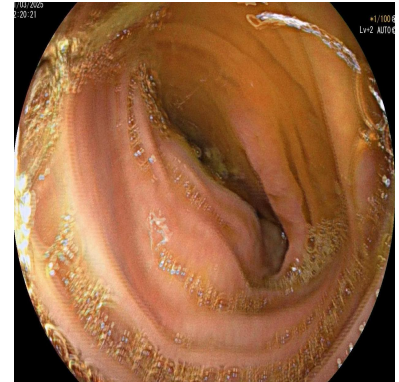

[4]Descending Colon



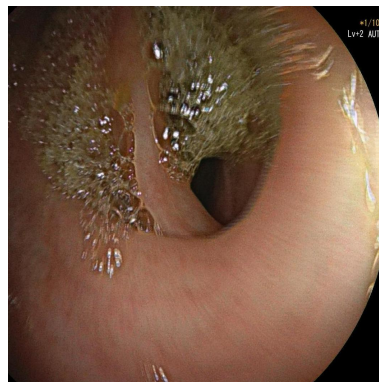

[5]Sigmoid Colon



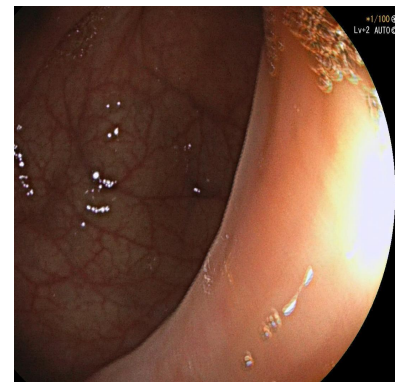

[6]Rectum



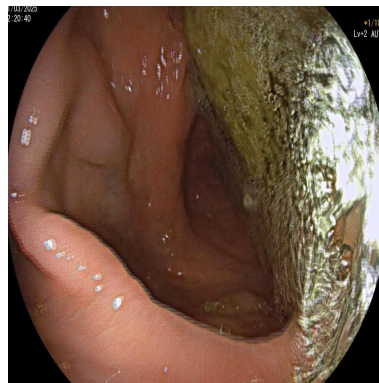

[7]Rectum

Signature _____ พญ.สุราสินี บุญธรรม

Reported by EndoCAPTURE