



โรงพยาบาลเล็งสา

66 หมู่ 8 ตำบล/แขวง เล็งสา
อำเภอ/เขต เล็งสา จังหวัด นครราชสีมา

HN : 000055350

Name : นายฤทธิ์ ธีวระโท

Age : 01-01-1967 (58 ปี)

Operation Date : 11-03-2568 12:28:39

Treatment Coverage :

AN :

Gender: Male

Location :

โครงการคัดกรองมะเร็งลำไส้
(Colonoscopy Screening)

Screening Report (Colonoscopy)

ENDOSCOPIST

พญ.สุรลณี บุญธรรม

ASSISTANTS

N/A

ATTENDENT

PATIENT IN: 12:28:39

OPERATION TIME : 12:28:39 - 12:37:39 (9 Minutes)

WITHDRAWAL TIME : - 12:37:39 (757 Minutes)

INSERTION TIME : 12:28:39 - 00000000 (748 Minutes)

PLACE :

ENDOSCOPE USED : medica SN 00000 [medica]

BRIEF HISTORY : fit +

INDICATION :

ANESTHESIA : N/A

MEDICATION : N/A

PRE-DIAGNOSTIC :

BOWEL PREPARATION : Good

TECHNIQUE : None

FINDINGS:

Anal canal:	Normal
Rectum:	Normal
Sigmoid Colon:	Normal
Descending Colon:	Normal
Splenic flexure:	Normal
Transverse Colon:	Normal
Hepatic flexure:	Normal
Ascending Colon:	Normal
Appendiceal Orifice:	Normal
Cecum:	Normal
Terminal ileum:	Normal

POST-DIAGNOSTIC

Normal Colonoscopy

PROCEDURE

COMPLICATION : None Complication

ESTIMATED BLOOD LOSS : N/A

BLOOD TRANSFUSION : N/A

PLAN : N/A



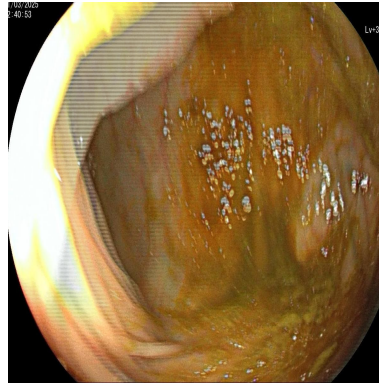

[1]Cecum



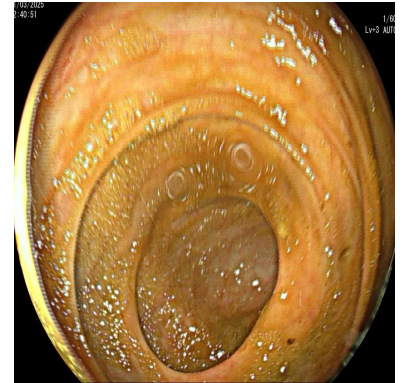

[2]Ascending Colon



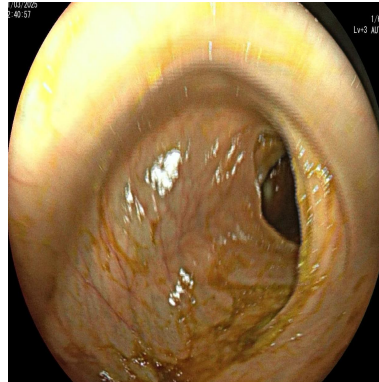

[3]Hepatic flexure



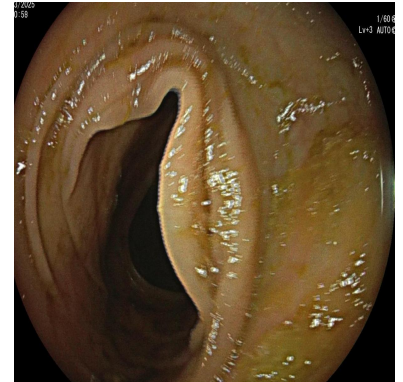

[4]Splenic flexure



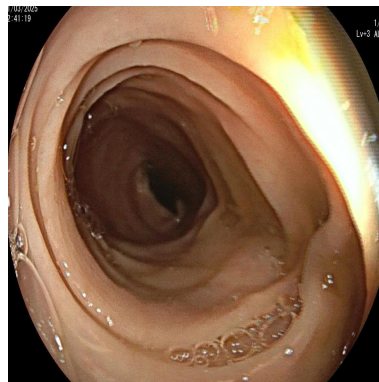

[5]Descending Colon



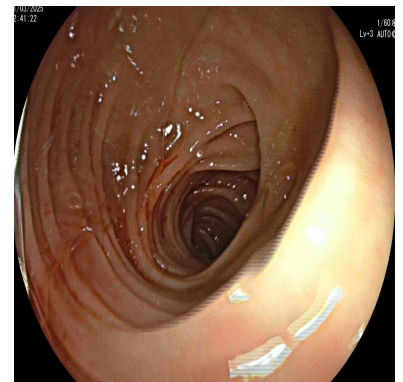

[6]Sigmoid Colon



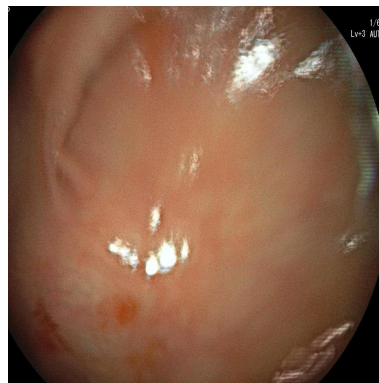

[7]Rectum



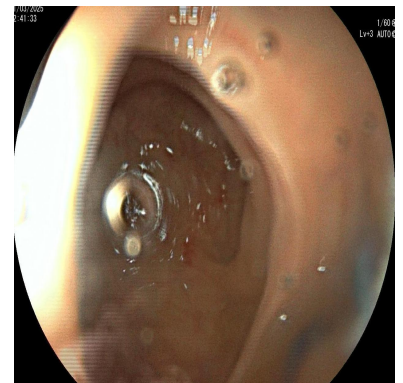

[8]Anal canal

Signature _____ พญ.สุรลณี บุญธรรม

Reported by EndoCAPTURE