



โรงพยาบาลเลิ่งสา

HN : 000059477

AN :

66 หมู่ 8 ตำบล/แขวง เลิ่งสา
อำเภอ/เขต เลิ่งสา จังหวัด นครราชสีมา

Name : นายสมบุญ ระกอนา

Gender: Male

Age : 01-01-1961 (64 ปี)

Location :

โครงการคัดกรองมะเร็งลำไส้

(Colonoscopy Screening)

Operation Date : 10-03-2568 12:49:07

Treatment Coverage :

Screening Report (Colonoscopy)

ENDOSCOPIST

endocapture

ASSISTANTS

N/A

ATTENDENT

PATIENT IN: 12:49:07

OPERATION TIME : 12:49:07 - 12:56:00 (6 Minutes)

WITHDRAWAL TIME : - 12:56:00 (776 Minutes)

INSERTION TIME : 12:49:07 - 00000000 (769 Minutes)

PLACE : Station02

ENDOSCOPE USED : medica SN 00000 [medica]

BRIEF HISTORY : FIT+

INDICATION : Fit Positive

ANESTHESIA : IV sedation

MEDICATION : N/A

PRE-DIAGNOSTIC : FIT+

BOWEL PREPARATION : Excellent

TECHNIQUE : None

FINDINGS:

Anal canal:	Normal
Rectum:	Normal
Sigmoid Colon:	Normal
Descending Colon:	Normal
Splenic flexure:	Normal
Transverse Colon:	Normal
Hepatic flexure:	Normal
Ascending Colon:	Normal
Appendiceal Orifice:	Normal
Cecum:	Normal
Terminal ileum:	Normal

POST-DIAGNOSTIC

Normal Colonoscopy

PROCEDURE

4523 Colonoscopy

COMPLICATION : None Complication

ESTIMATED BLOOD LOSS : N/A

BLOOD TRANSFUSION : N/A

PLAN : N/A



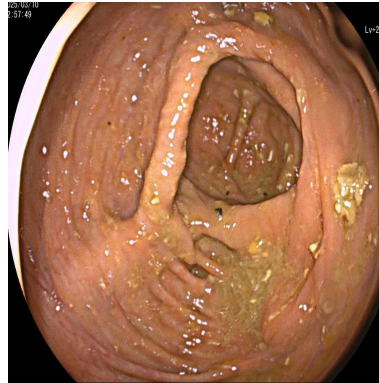

[1]Cecum



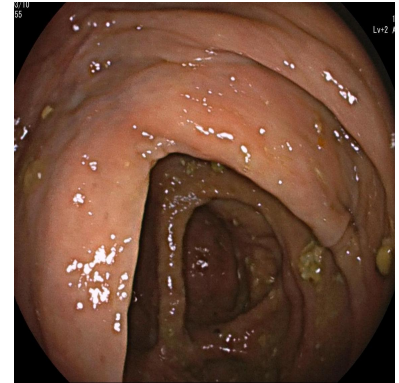

[2]Ascending Colon



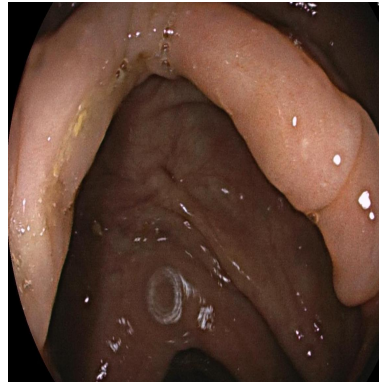

[3]Hepatic flexure



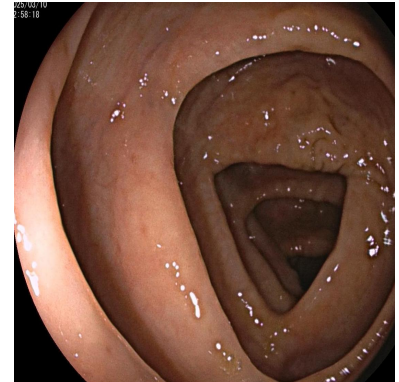

[4]Transverse Colon



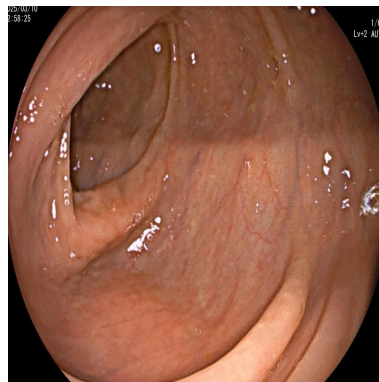

[5]Splenic flexure



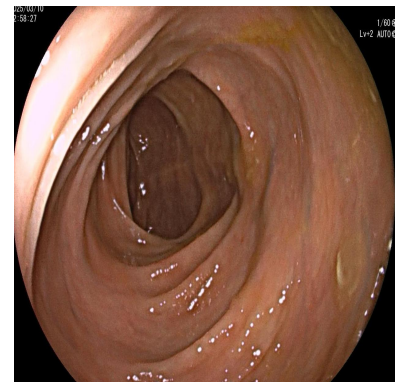

[6]Descending Colon



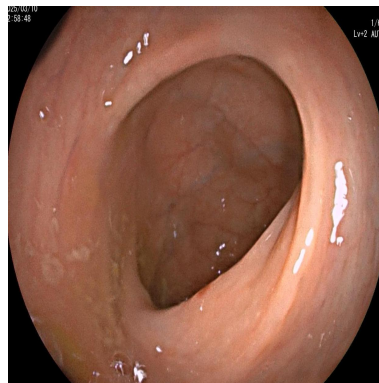

[7]Sigmoid Colon



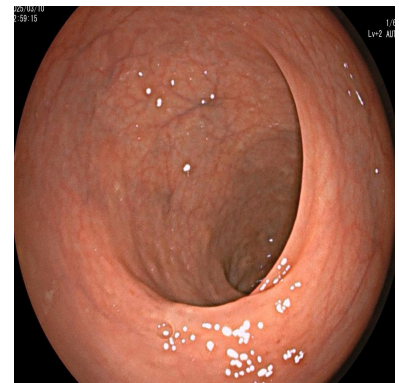

[8]Rectum

Signature_____endocapture

Reported by EndoCAPTURE