



โรงพยาบาลเลิ่งสาธ

66 หมู่ 8 ตำบล/แขวง เลิ่งสาธ
อำเภอ/เขต เลิ่งสาธ จังหวัด นครราชสีมา

HN : 000201103

Name : นางมาลี สังสุวรรณ

Age : 01-01-1956 (69 ปี)

AN :

Gender: Female

Location :

โครงการคัดกรองมะเร็งลำไส้

(Colonoscopy Screening)

Screening Report (Colonoscopy)

Operation Date : 10-03-2568 11:29:26

Treatment Coverage :

ENDOSCOPIST

นพ.กฤษฎา วิระเสถียร

ASSISTANTS

N/A

ATTENDENT

PATIENT IN: 11:29:26

OPERATION TIME : 11:29:26 - 11:48:27 (19 Minutes)

WITHDRAWAL TIME : - 11:48:27 (708 Minutes)

INSERTION TIME : 11:29:26 - 00000000 (689 Minutes)

PLACE :

ENDOSCOPE USED : medica SN 00000 [medica]

BRIEF HISTORY : FOT+

INDICATION : CRC screening

ANESTHESIA : IV sedation

MEDICATION : N/A

PRE-DIAGNOSTIC :

BOWEL PREPARATION : Excellent

TECHNIQUE : None

FINDINGS:

Anal canal: Normal

Rectum: Normal

Sigmoid Colon: Normal

Descending Colon: Normal

Splenic flexure: Normal

Transverse Colon: Normal

Hepatic flexure: Normal

Ascending Colon: melanosis coli along colon

Appendiceal Orifice: Normal

Cecum: Normal

Terminal ileum: Normal

POST-DIAGNOSTIC

K529 Colitis

Normal Colonoscopy

PROCEDURE

4523 Colonoscopy

COMPLICATION : None Complication

ESTIMATED BLOOD LOSS : N/A

BLOOD TRANSFUSION : N/A

PLAN : N/A



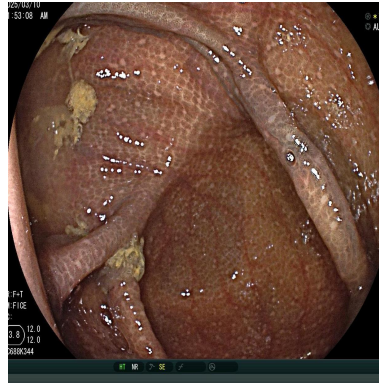

[1]



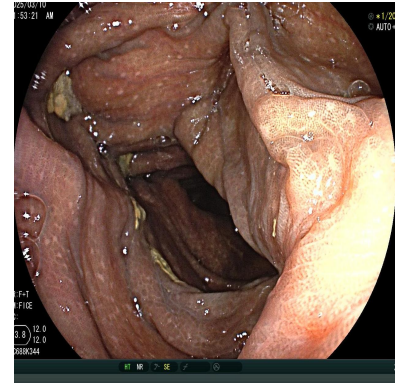

[2]



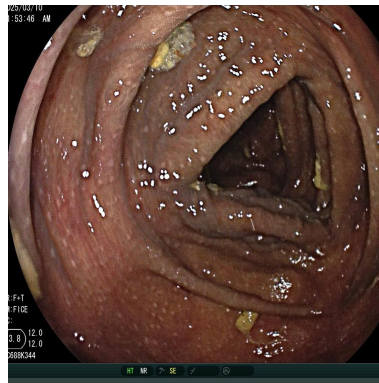

[3]



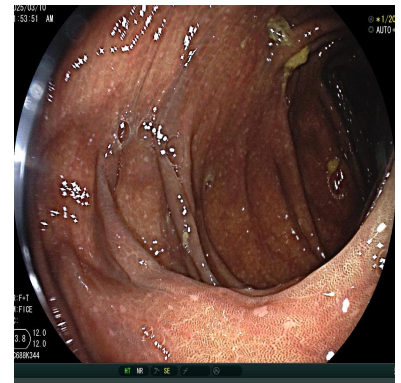

[4]



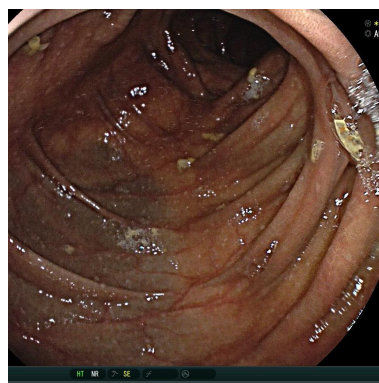

[5]



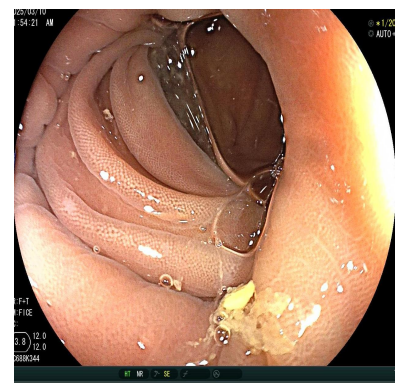

[6]



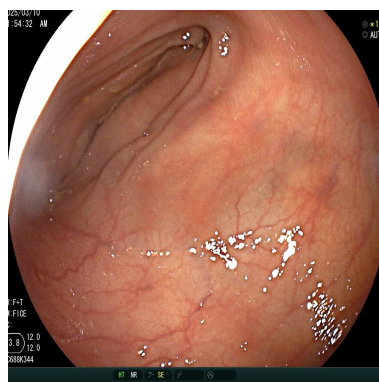

[7]



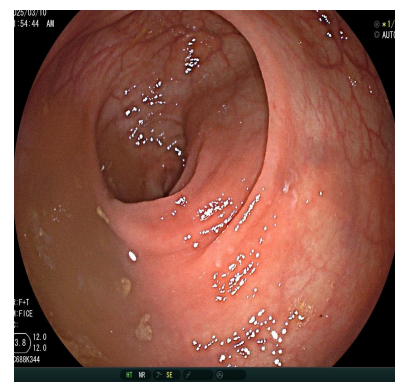

[8]

Signature _____ นพ.กฤษฎา วิระเสถียร

Reported by EndoCAPTURE