



โรงพยาบาลเลิ่งสาข

66 หมู่ 8 ตำบล/แขวง เลิ่งสาข
อำเภอ/เขต เลิ่งสาข จังหวัด นครราชสีมา

HN : 000203963

Name : นางประยูร มาตุราช

Age : 01-01-1975 (50 ปี)

AN :

Gender: Female

Location :

โครงการคัดกรองมะเร็งลำไส้

(Colonoscopy Screening)

Screening Report (Colonoscopy)

Operation Date : 11-03-2568 12:22:33

Treatment Coverage :

ENDOSCOPIST

นพ.กิตราวุฒ วิระเสถียร

ASSISTANTS

N/A

ATTENDENT

PATIENT IN: 12:22:33

OPERATION TIME : 12:22:33 - 12:33:50 (11
Minutes)

WITHDRAWAL TIME : - 12:33:50 (753 Minutes)

INSERTION TIME : 12:22:33 - 00000000 (742
Minutes)

PLACE :

ENDOSCOPE USED : medica SN 00000 [medica]

BRIEF HISTORY : FOT+

INDICATION : CRC screening

ANESTHESIA : IV sedation

MEDICATION : N/A

PRE-DIAGNOSTIC :

BOWEL PREPARATION : Excellent

TECHNIQUE : None

FINDINGS:

Transverse Colon: pedunculate polyp 5 mm
NICE 2 A

POST-DIAGNOSTIC

K635 Colonic polyp

PROCEDURE

4523 Colonoscopy

4542 Polypectomy

basket removal

COMPLICATION : None Complication

ESTIMATED BLOOD LOSS : N/A

BLOOD TRANSFUSION : N/A

PLAN : N/A



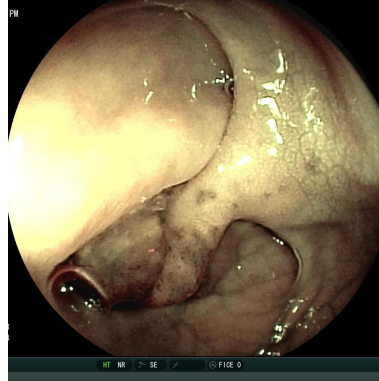

[1]



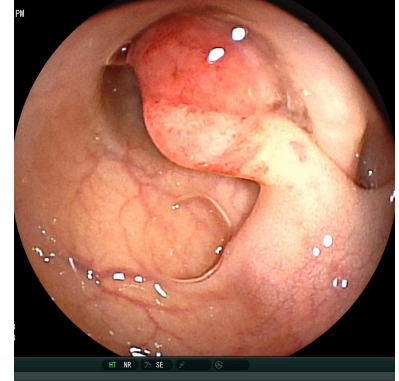

[2]



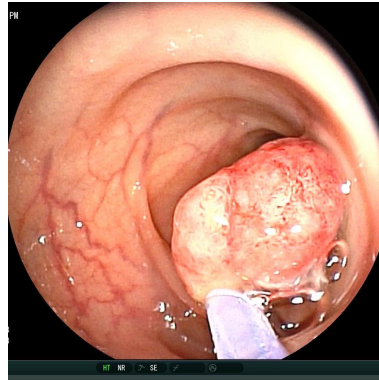

[3]



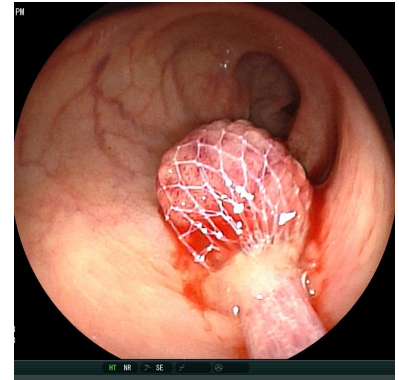

[4]



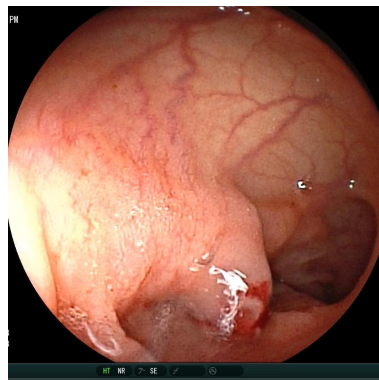

[5]



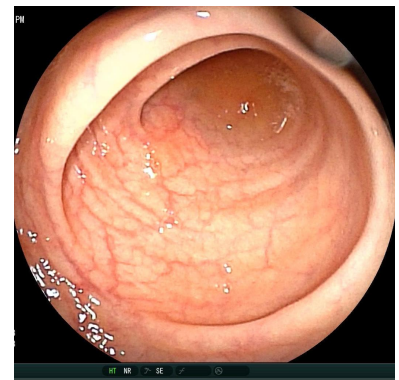

[6]



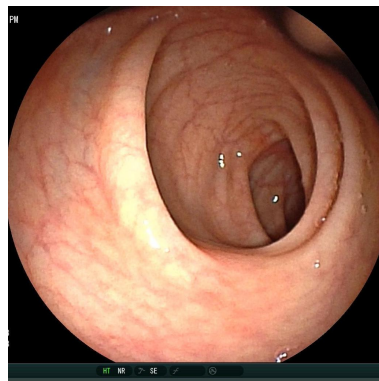

[7]



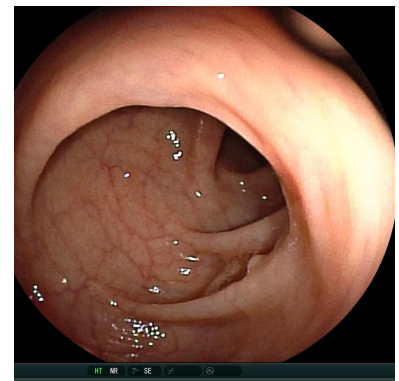

[8]

Signature

นพ.กิตราวุฒ วิระเสถียร

Reported by EndoCAPTURE