



โรงพยาบาลเลิ่งสาาง

66 หมู่ 8 ตำบล/แขวง เลิ่งสาาง
อำเภอ/เขต เลิ่งสาาง จังหวัด นครราชสีมา

HN : 000301626

Name : นางศินดา เรืองศิริ
Age : 01-01-1966 (59 ปี)

AN :

Gender: Female
Location :

โครงการคัดกรองมะเร็งลำไส้
(Colonoscopy Screening)

Screening Report (Colonoscopy)

Operation Date : 10-03-2568 09:52:59
Treatment Coverage :

ENDOSCOPIST

endocapture

ASSISTANTS

N/A

ATTENDENT

PATIENT IN: 09:52:59

OPERATION TIME : 09:52:59 - 10:00:44 (7 Minutes)

WITHDRAWAL TIME : - 10:00:44 (600 Minutes)

INSERTION TIME : 09:52:59 - 00000000 (592 Minutes)

PLACE :

ENDOSCOPE USED : medica SN 00000 [medica]

BRIEF HISTORY : FOT+

INDICATION : CRC screening

ANESTHESIA : N/A

MEDICATION : N/A

PRE-DIAGNOSTIC :

BOWEL PREPARATION : Excellent

TECHNIQUE : None

FINDINGS:

Anal canal:	Normal
Rectum:	Normal
Sigmoid Colon:	Normal
Descending Colon:	Normal
Splenic flexure:	Normal
Transverse Colon:	Normal
Hepatic flexure:	Normal
Ascending Colon:	Normal
Appendiceal Orifice:	Normal
Cecum:	Normal
Terminal ileum:	Normal

incomplete colonoscopy due to hypotension

POST-DIAGNOSTIC

Normal Colonoscopy

PROCEDURE

4523 Colonoscopy

COMPLICATION : None Complication

ESTIMATED BLOOD LOSS : N/A

BLOOD TRANSFUSION : N/A

PLAN : N/A



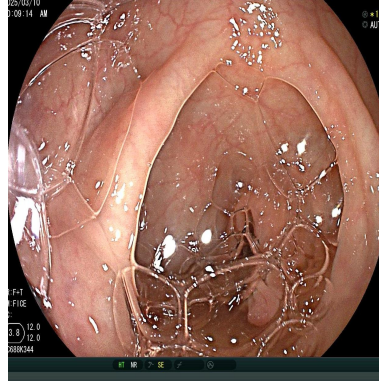

[1]



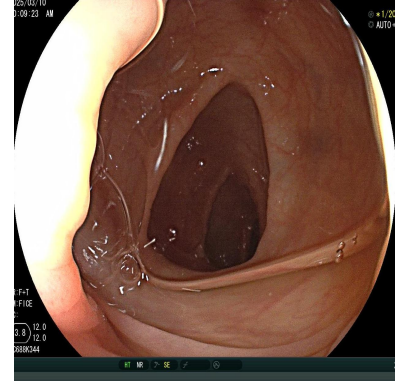

[2]



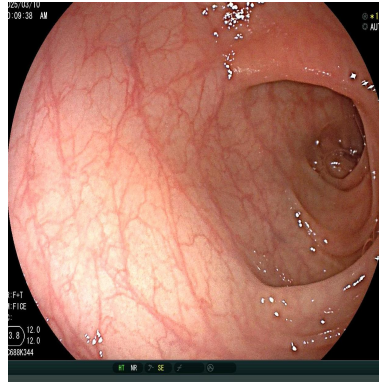

[3]



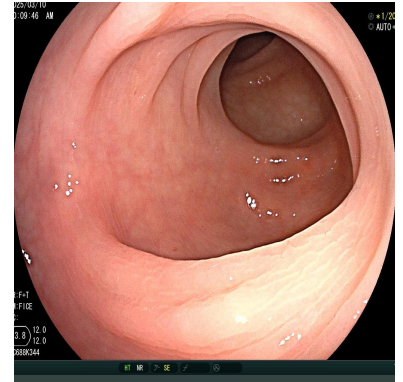

[4]



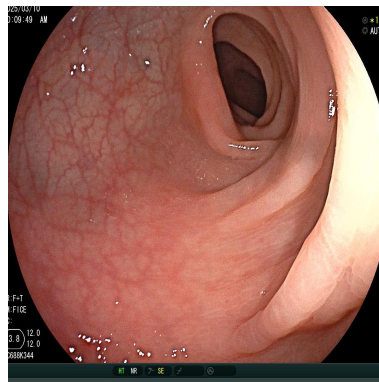

[5]



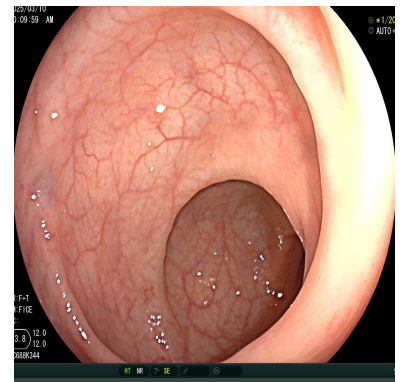

[6]



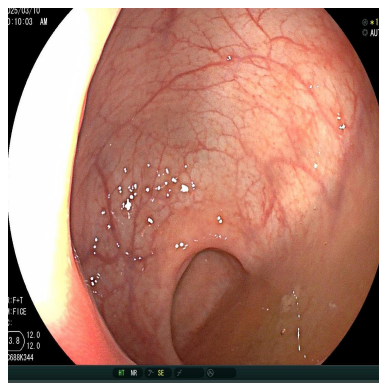

[7]

Signature_____endocapture

Reported by EndoCAPTURE