โรงพยาบาลเสิงสาง

66 หมู่ 8 ตำบล/แขวง เสิงสาง
อำเภอ/เขต เสิงสาง จังหวัด นครราชสีมา

HN : 000304027

Name : นางหนูกาน จักรคำ
Age : 01-01-1966 ( 59 ปี )

AN :

Gender: Female
Location :

โครงการคัดกรองมะเร็งลำไส้
(Colonoscopy Screening)
Screening Report (Colonoscopy)

Operation Date : 11-03-2568 10:28:03
Treatment Coverage :

**ENDOSCOPIST**
พญ.สุธาสินี บุญธรรม

**ASSISTANTS**
N/A

**ATTENDENT**

**PATIENT IN:** 10:28:03
**OPERATION TIME :** 10:28:03 - 10:40:31 ( 12 Minutes )
**WITHDRAWAL TIME :** - 10:40:31 (640 Minutes)
**INSERTION TIME :** 10:28:03 - 00000000 ( 628 Minutes )
**PLACE :**
**ENDOSCOPE USED :** medica SN 00000 [medica]
**BRIEF HISTORY :** fit+
**INDICATION :**
**ANESTHESIA :** Topical
**MEDICATION :** N/A
**PRE-DIAGNOSTIC :**
**BOWEL PREPARATION :** Good
**TECHNIQUE :** None
**FINDINGS:**

| | |
|---|---|
| Anal canal: | Normal |
| Rectum: | Normal |
| Sigmoid Colon: | Normal |
| Descending Colon: | Normal |
| Splenic flexure: | Normal |
| Transverse Colon: | Normal |
| Hepatic flexure: | Normal |
| Ascending Colon: | Normal |
| Appendiceal Orifice: | Normal |
| Cecum: | Normal |
| Terminal ileum: | Normal |

**POST-DIAGNOSTIC**
Normal Colonoscopy
**PROCEDURE**

**COMPLICATION :** None Complication
**ESTIMATED BLOOD LOSS :** N/A
**BLOOD TRANSFUSION :** N/A
**PLAN :** N/A

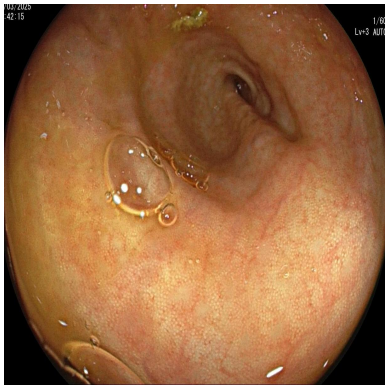
[1]Cecum

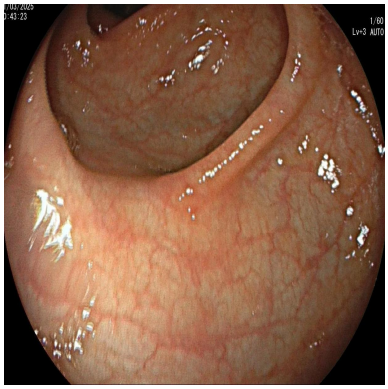
[2]Ascending Colon

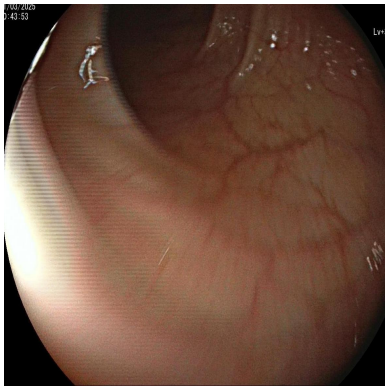
[3]Transverse Colon

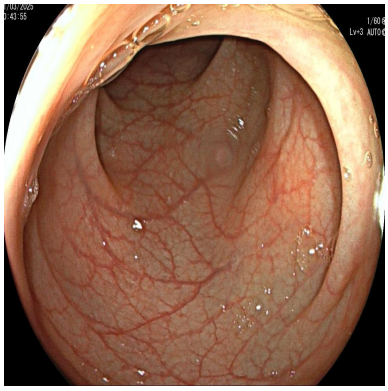
[4]Descending Colon

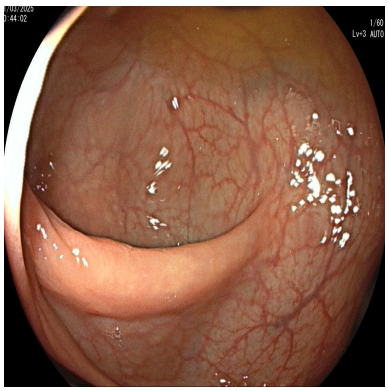
[5]Rectum

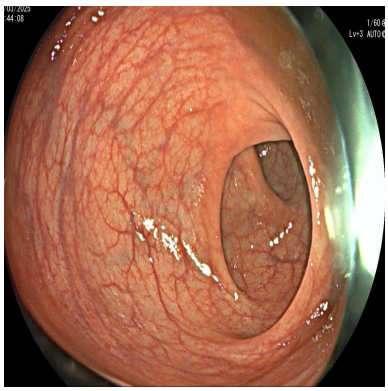
[6]Anal canal

**Signature** พญ.สุธาสินี บุญธรรม **Reported by EndoCAPTURE**