



โรงพยาบาลเลิ่งสาธ

66 หมู่ 8 ตำบล/แขวง เลิ่งสาธ
อำเภอ/เขต เลิ่งสาธ จังหวัด นครราชสีมา

HN : 000402115

Name : นางบุญนาถ ดาเดช
Age : 01-01-1969 (56 ปี)

AN :

Gender: Female
Location :

โครงการคัดกรองมะเร็งลำไส้
(Colonoscopy Screening)

Screening Report (Colonoscopy)

Operation Date : 11-03-2568 11:04:35
Treatment Coverage :

ENDOSCOPIST

พญ.สุราณี บุญธรรม

ASSISTANTS

N/A

ATTENDENT

PATIENT IN: 11:04:35

OPERATION TIME : 11:04:35 - 11:20:12 (15 Minutes)

WITHDRAWAL TIME : - 11:20:12 (680 Minutes)

INSERTION TIME : 11:04:35 - 00000000 (664 Minutes)

PLACE :

ENDOSCOPE USED : medica SN 00000 [medica]

BRIEF HISTORY : fit+

INDICATION : Fit Positive

ANESTHESIA : N/A

MEDICATION : N/A

PRE-DIAGNOSTIC :

BOWEL PREPARATION : Good

TECHNIQUE : None

FINDINGS:

Anal canal: Normal

Rectum: Normal

Sigmoid Colon: Normal

Descending Colon: Normal

Splenic flexure: Normal

Transverse Colon: Normal

Hepatic flexure: Normal

Ascending Colon: polyp 0.3 cm

Appendiceal Orifice: Normal

Cecum: Normal

Terminal ileum: Normal

POST-DIAGNOSTIC

K635 Colonic polyp

PROCEDURE

4542 Polypectomy

SPECIMEN : colonic polyp 1 Bottle

COMPLICATION : None Complication

ESTIMATED BLOOD LOSS : N/A

BLOOD TRANSFUSION : N/A

PLAN : N/A



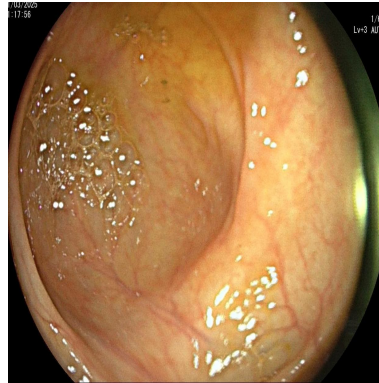

[1]Cecum



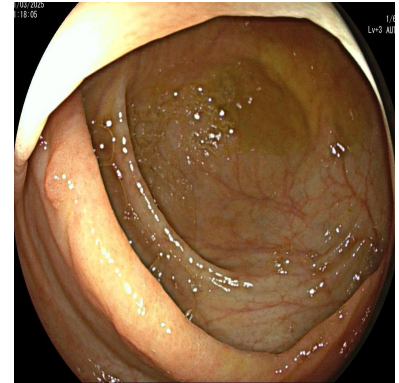

[2]Ascending Colon



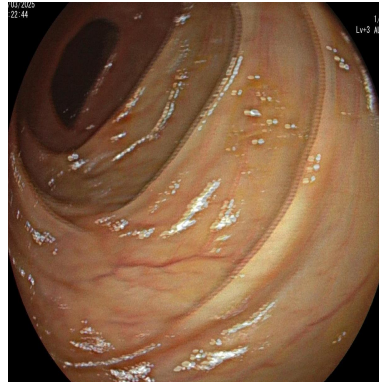

[3]Transverse Colon



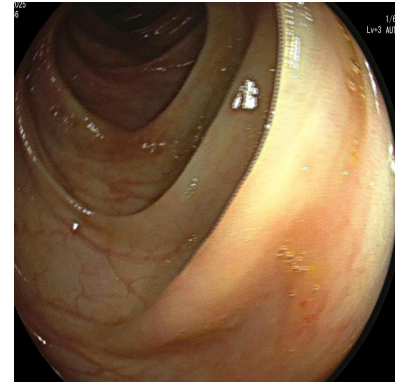

[4]Descending Colon



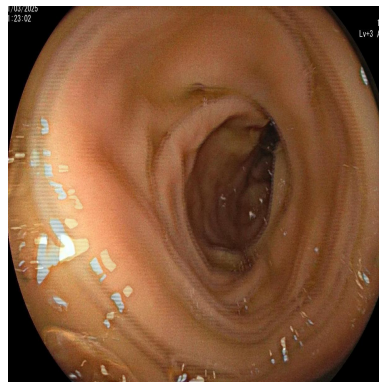

[5]Sigmoid Colon



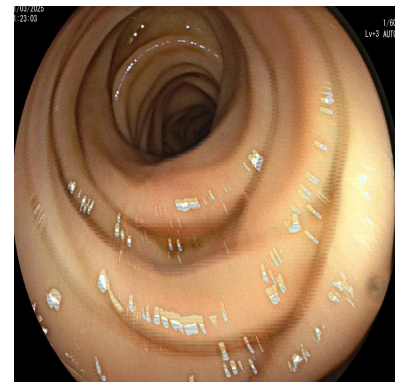

[6]Sigmoid Colon



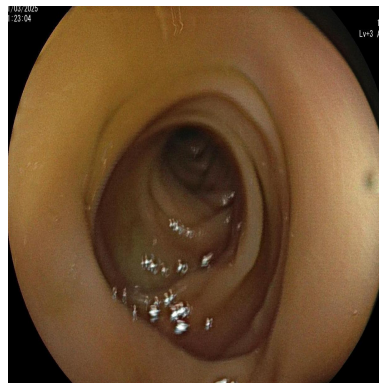

[7]Rectum



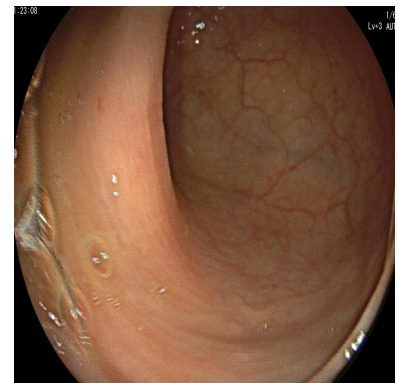

[8]Anal canal

Signature _____ พญ.สุราณี บุญธรรม

Reported by EndoCAPTURE