



โรงพยาบาลเลิ่งสาธ

66 หมู่ 8 ตำบล/แขวง เลิ่งสาธ  
อำเภอ/เขต เลิ่งสาธ จังหวัด นครราชสีมา

HN : 000402985

Name : นายพญญ แหวดกระโทก

Age : 01-01-1975 ( 50 ปี )

Operation Date : 11-03-2568 11:58:32

Treatment Coverage :

AN :

Gender: Male

Location :

โครงการคัดกรองมะเร็งลำไส้

(Colonoscopy Screening)

Screening Report (Colonoscopy)

#### ENDOSCOPIST

นพ.กฤษฎาญ วิระเสถียร

#### ASSISTANTS

N/A

#### ATTENDENT

PATIENT IN: 11:58:32

OPERATION TIME : 11:58:32 - 00000000 ( 718  
Minutes )

WITHDRAWAL TIME : - ( 0 Minutes)

INSERTION TIME : 11:58:32 - 00000000 ( 718  
Minutes )

PLACE :

ENDOSCOPE USED : medica SN 00000 [medica]

BRIEF HISTORY : FOT+

INDICATION : CRC screening

ANESTHESIA : IV sedation

MEDICATION : N/A

PRE-DIAGNOSTIC :

BOWEL PREPARATION : Excellent

TECHNIQUE : None

FINDINGS:

|                      |                                |
|----------------------|--------------------------------|
| Anal canal:          | Normal                         |
| Rectum:              | Normal                         |
| Sigmoid Colon:       | sigmoid polyp 1.5 mm<br>NICE 1 |
| Descending Colon:    | Normal                         |
| Splenic flexure:     | Normal                         |
| Transverse Colon:    | Normal                         |
| Hepatic flexure:     | Normal                         |
| Ascending Colon:     | Normal                         |
| Appendiceal Orifice: | Normal                         |
| Cecum:               | Normal                         |
| Terminal ileum:      | Normal                         |

POST-DIAGNOSTIC

K635 Colonic polyp

PROCEDURE

4523 Colonoscopy

4542 Polypectomy

loss specimen

COMPLICATION : None Complication

ESTIMATED BLOOD LOSS : N/A

BLOOD TRANSFUSION : N/A

PLAN : N/A



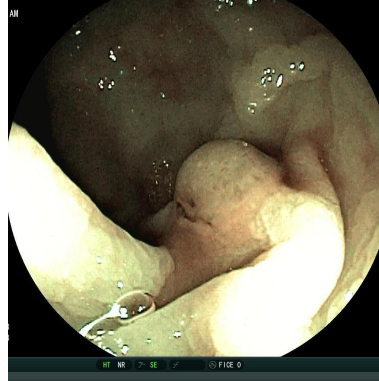

[1]



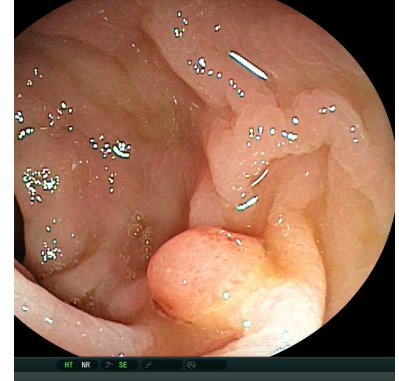

[2]



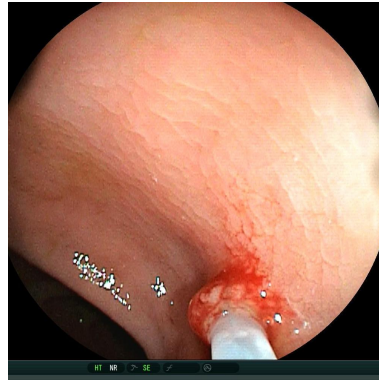

[3]



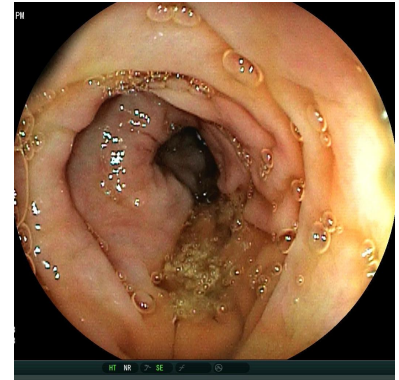

[4]



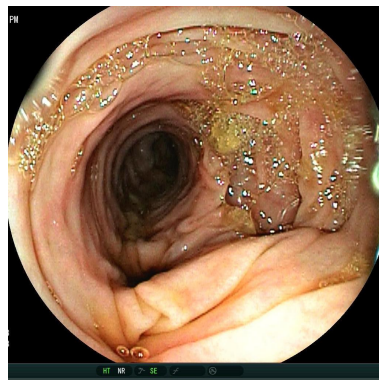

[5]



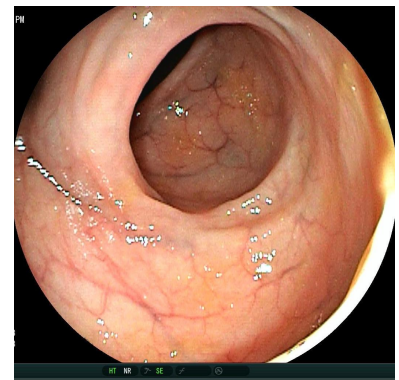

[6]



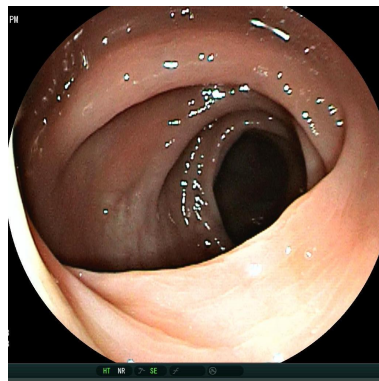

[7]



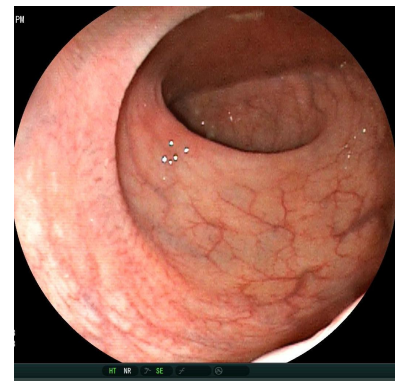

[8]

Signature

นพ.กฤษฎาญ วิระเสถียร

Reported by EndoCAPTURE