



โรงพยาบาลเลิ่งสาข

66 หมู่ 8 ตำบล/แขวง เลิ่งสาข
อำเภอ/เขต เลิ่งสาข จังหวัด นครราชสีมา

HN : 000506467

Name : นางไพวรรณ หุนติราช

Age : 01-01-1965 (60 ปี)

AN :

Gender: Female

Location :

โครงการคัดกรองมะเร็งลำไส้

(Colonoscopy Screening)

Screening Report (Colonoscopy)

Operation Date : 11-03-2568 11:00:28

Treatment Coverage :

ENDOSCOPIST

นพ.กฤษฎาญ์ วีระเสถียร

ASSISTANTS

N/A

ATTENDENT

PATIENT IN: 11:00:28

OPERATION TIME : 11:00:28 - 11:14:19 (13 Minutes)

WITHDRAWAL TIME : - 11:14:19 (674 Minutes)

INSERTION TIME : 11:00:28 - 00000000 (660 Minutes)

PLACE :

ENDOSCOPE USED : medica SN 00000 [medica]

BRIEF HISTORY : FOT+

INDICATION : CRC screening

ANESTHESIA : IV sedation

MEDICATION : N/A

PRE-DIAGNOSTIC :

BOWEL PREPARATION : Excellent

TECHNIQUE : None

FINDINGS:

Anal canal:	Normal
Rectum:	Normal
Sigmoid Colon:	Normal
Descending Colon:	Normal
Splenic flexure:	Normal
Transverse Colon:	pedunculate polyp 2 mm NICE 1
Hepatic flexure:	Normal
Ascending Colon:	Normal
Appendiceal Orifice:	Normal
Cecum:	Normal
Terminal ileum:	Normal

POST-DIAGNOSTIC

K635 Colonic polyp

PROCEDURE

4523 Colonoscopy

4542 Polypectomy

COMPLICATION : None Complication

ESTIMATED BLOOD LOSS : N/A

BLOOD TRANSFUSION : N/A

PLAN : N/A



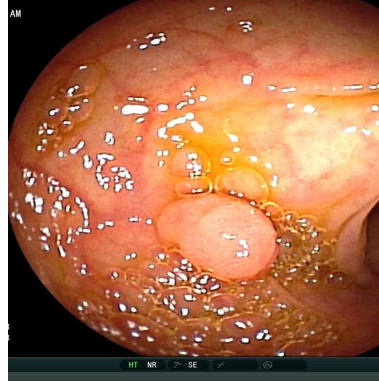

[1]



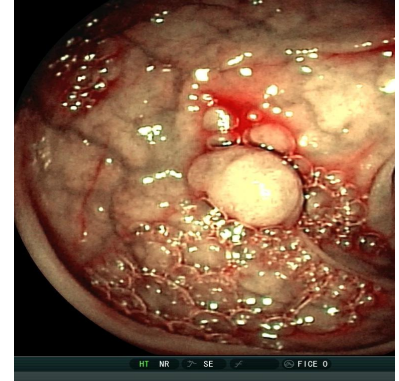

[2]



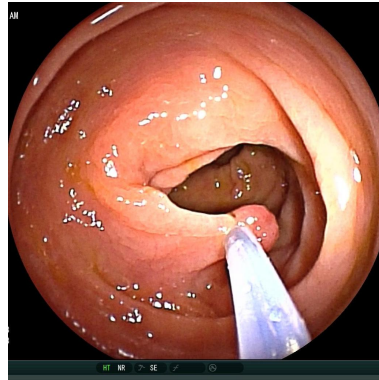

[3]



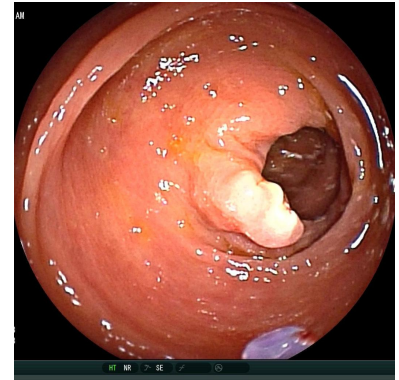

[4]



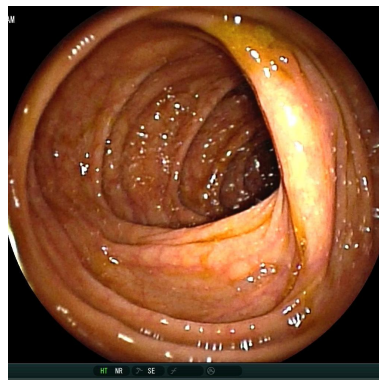

[5]



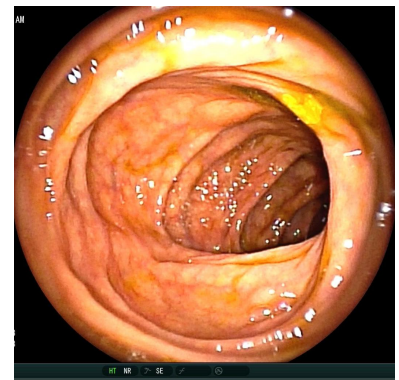

[6]



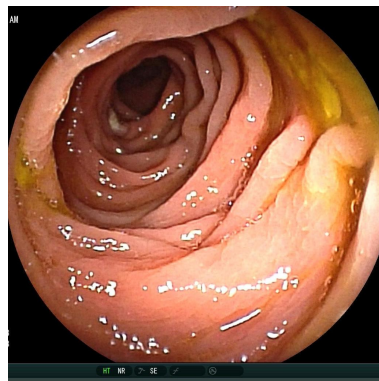

[7]



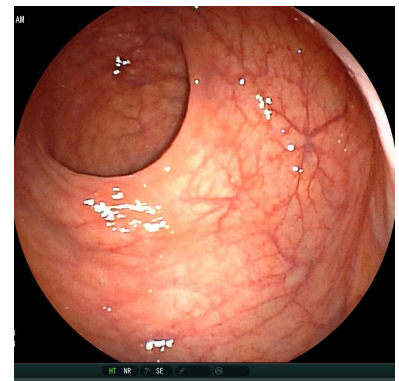

[8]

Signature

นพ.กฤษฎาญ์ วีระเสถียร

Reported by EndoCAPTURE