



โรงพยาบาลเลิ่งสาธ

66 หมู่ 8 ตำบล/แขวง เลิ่งสาธ
อำเภอ/เขต เลิ่งสาธ จังหวัด นครราชสีมา

HN : 000602213

Name : นางสมนึก บุญภักดี
Age : 01-01-1966 (59 ปี)

AN :

Gender: Female
Location :

โครงการคัดกรองมะเร็งลำไส้
(Colonoscopy Screening)

Operation Date : 11-03-2568 09:22:53
Treatment Coverage :

Screening Report (Colonoscopy)

ENDOSCOPIST

พญ.วรัณพร สุภักธิกิจ

ASSISTANTS

N/A

ATTENDENT

PATIENT IN: 09:22:53

OPERATION TIME : 09:22:53 - 09:40:24 (17 Minutes)

WITHDRAWAL TIME : - 09:40:24 (580 Minutes)

INSERTION TIME : 09:22:53 - 00000000 (562 Minutes)

PLACE : Station02

ENDOSCOPE USED : medica SN 00000 [medica]

BRIEF HISTORY : Screening colonoscopy

INDICATION : Screening colonoscopy

ANESTHESIA : Topical
IV sedation

MEDICATION : N/A

PRE-DIAGNOSTIC : Screening colonoscopy

BOWEL PREPARATION : Fair

TECHNIQUE : None

FINDINGS:

Anal canal:	Normal
Rectum:	Normal
Sigmoid Colon:	Normal
Descending Colon:	Normal
Splenic flexure:	Normal
Transverse Colon:	Normal
Hepatic flexure:	Normal
Ascending Colon:	Normal
Appendiceal Orifice:	Normal
Cecum:	Normal
Terminal ileum:	N/A

POST-DIAGNOSTIC

Normal Colonoscopy

PROCEDURE

4523 Colonoscopy

COMPLICATION : No Immediate Complication

ESTIMATED BLOOD LOSS : 0 ml.

BLOOD TRANSFUSION : N/A

PLAN : N/A



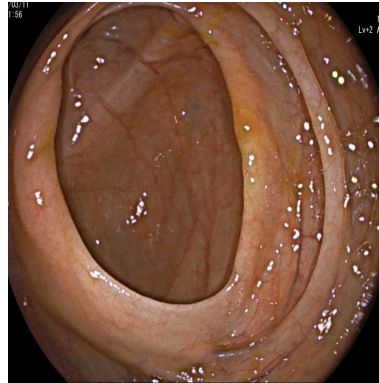

[1]Cecum



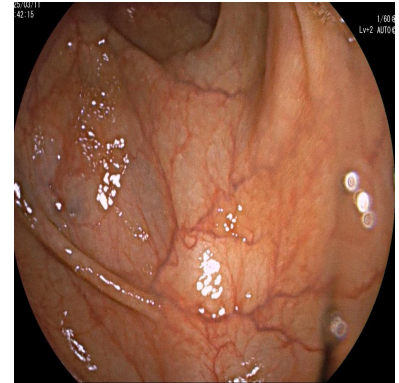

[2]Ascending Colon



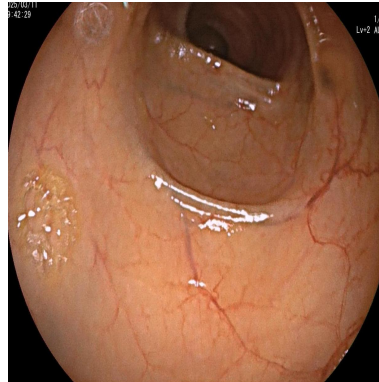

[3]Transverse Colon



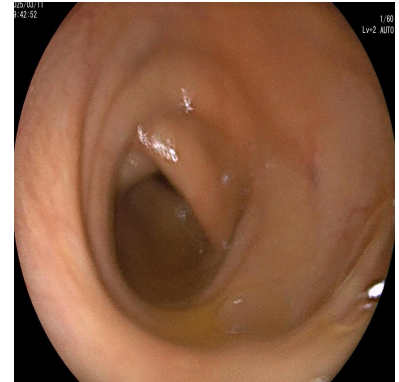

[4]Descending Colon



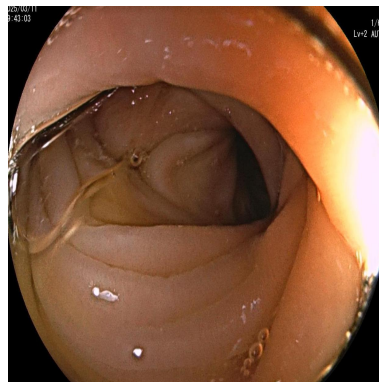

[5]Rectum

Signature _____ พญ.วรัณพร สุภักธิกิจ

Reported by EndoCAPTURE