



โรงพยาบาลเล็งสาข

66 หมู่ 8 ตำบล/แขวง เล็งสาข
อำเภอ/เขต เล็งสาข จังหวัด นครราชสีมา

HN : 000602829

Name : นายรี ฝักกลาง
Age : 01-01-1963 (62 ปี)

AN :

Gender: Male
Location :

โครงการคัดกรองมะเร็งลำไส้

(Colonoscopy Screening)

Screening Report (Colonoscopy)

Operation Date : 11-03-2568 10:22:52

Treatment Coverage :

ENDOSCOPIST

นพ.กฤษฎาญ วิระเสถียร

ASSISTANTS

N/A

ATTENDENT

PATIENT IN: 10:22:52

OPERATION TIME : 10:22:52 - 10:36:22 (13 Minutes)

WITHDRAWAL TIME : - 10:36:22 (636 Minutes)

INSERTION TIME : 10:22:52 - 00000000 (622 Minutes)

PLACE :

ENDOSCOPE USED : medica SN 00000 [medica]

BRIEF HISTORY : FOT+

INDICATION : CRC screening

ANESTHESIA : IV sedation

MEDICATION : N/A

PRE-DIAGNOSTIC :

BOWEL PREPARATION : Excellent

TECHNIQUE : None

FINDINGS:

Rectum: sessile polyp 2 mm at upper rectum
NICE 1

POST-DIAGNOSTIC

K635 Colonic polyp

PROCEDURE

4523 Colonoscopy

4542 Polypectomy

COMPLICATION : None Complication

ESTIMATED BLOOD LOSS : N/A

BLOOD TRANSFUSION : N/A

PLAN : N/A



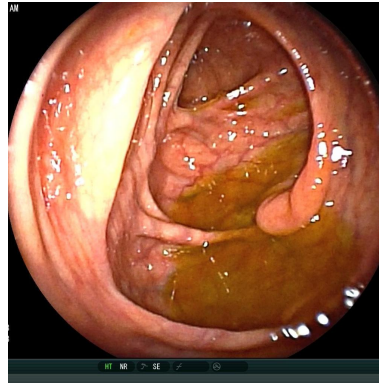

[1]



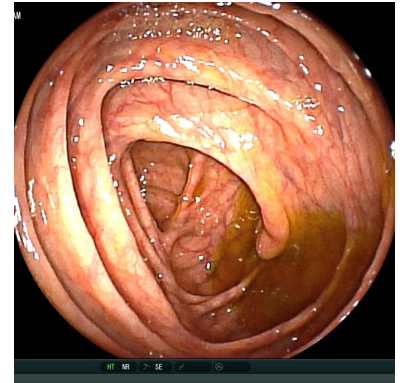

[2]



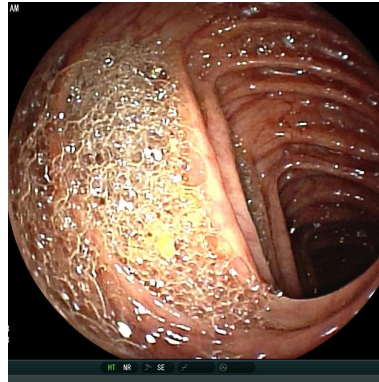

[3]



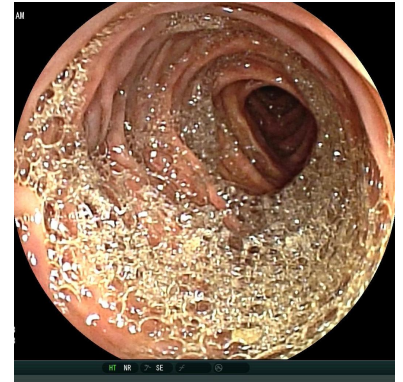

[4]



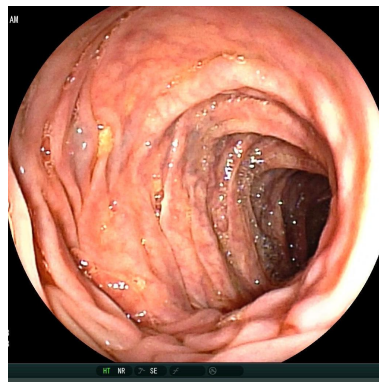

[5]



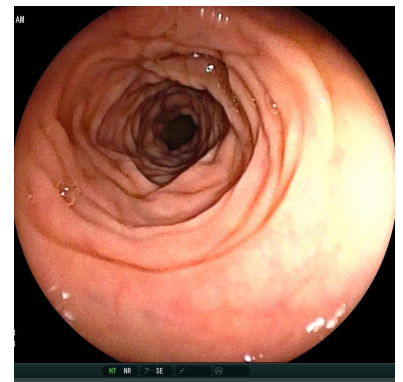

[6]



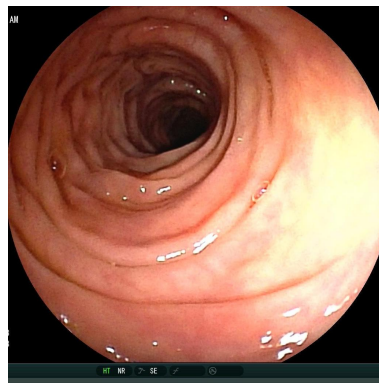

[7]



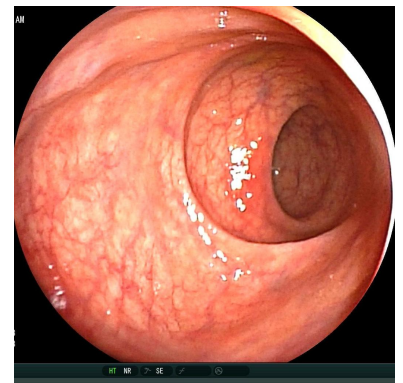

[8]

Signature

นพ.กฤษฎาญ วิระเสถียร

Reported by EndoCAPTURE