โรงพยาบาลเสิงสาง
66 หมู่ 8 ตำบล/แขวง เสิงสาง
อำเภอ/เขต เสิงสาง จังหวัด นครราชสีมา

HN : 000604881
Name : นายทองใส นามศรี
Age : 01-01-1960 ( 65 ปี )

AN :
Gender: Male
Location :

โครงการคัดกรองมะเร็งลำไส้
(Colonoscopy Screening)
Screening Report (Colonoscopy)

Operation Date : 11-03-2568 11:31:30
Treatment Coverage :

**ENDOSCOPIST**
นพ.ถิรายุสณ์ วีระเสถียร

**ASSISTANTS**
N/A

**ATTENDENT**

**PATIENT IN:** 11:31:30
**OPERATION TIME :** 11:31:30 - 11:40:27 ( 8 Minutes )
**WITHDRAWAL TIME :** - 11:40:27 (700 Minutes)
**INSERTION TIME :** 11:31:30 - 00000000 ( 691 Minutes )
**PLACE :**
**ENDOSCOPE USED :** medica SN 00000 [medica]
**BRIEF HISTORY :** FOT+
**INDICATION :** CRC screening
**ANESTHESIA :** IV sedation
**MEDICATION :** N/A
**PRE-DIAGNOSTIC :**
**BOWEL PREPARATION :** Excellent
**TECHNIQUE :** None
**FINDINGS:**

| | |
|---|---|
| Anal canal: | Normal |
| Rectum: | Normal |
| Sigmoid Colon: | Normal |
| Descending Colon: | Normal |
| Splenic flexure: | Normal |
| Transverse Colon: | Normal |
| Hepatic flexure: | Normal |
| Ascending Colon: | peduculate polyp 3 mm NICE2 A |
| Appendiceal Orifice: | Normal |
| Cecum: | Normal |
| Terminal ileum: | Normal |

**POST-DIAGNOSTIC**
K635 Colonic polyp
**PROCEDURE**
4523 Colonoscopy
4542 Polypectomy

**COMPLICATION :** None Complication
**ESTIMATED BLOOD LOSS :** N/A
**BLOOD TRANSFUSION :** N/A
**PLAN :** N/A

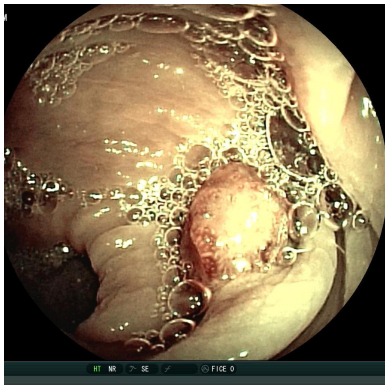
[1]

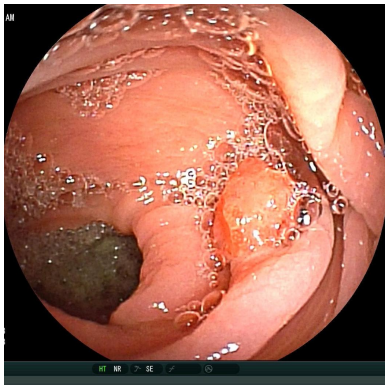
[2]

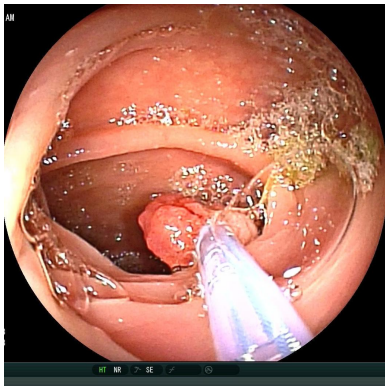
[3]

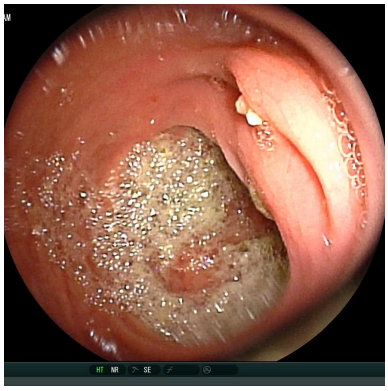
[4]

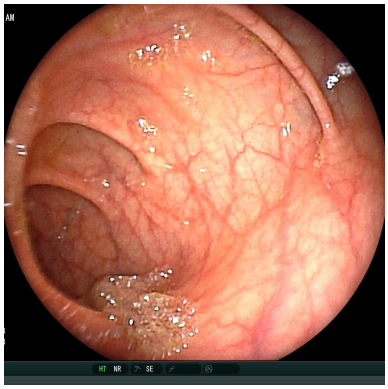
[5]

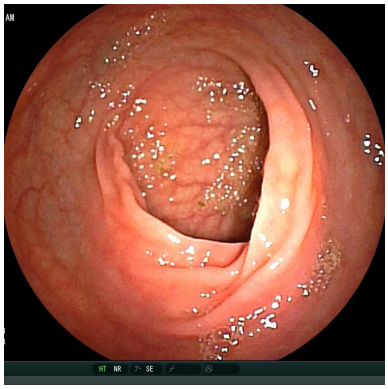
[6]

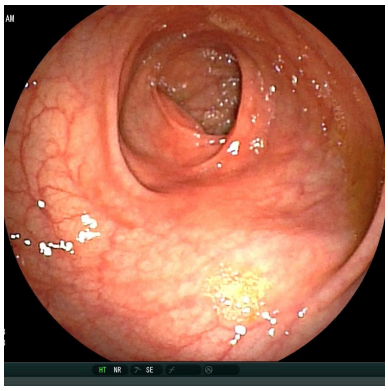
[7]

**Signature** นพ.ถิรายุสณ์ วีระเสถียร **Reported by EndoCAPTURE**