



โรงพยาบาลเลิ่งสาธ

66 หมู่ 8 ตำบล/แขวง เลิ่งสาธ
อำเภอ/เขต เลิ่งสาธ จังหวัด นครราชสีมา

HN : 000613576

Name : นางบัวบาน สาโคตร

Age : 01-01-1972 (53 ปี)

AN :

Gender: Female

Location :

โครงการคัดกรองมะเร็งลำไส้
(Colonoscopy Screening)
Screening Report (Colonoscopy)

Operation Date : 10-03-2568 13:19:12
Treatment Coverage :

ENDOSCOPIST

endocapture

ASSISTANTS

N/A

ATTENDENT

PATIENT IN: 13:19:12

OPERATION TIME : 13:19:12 - 13:33:26 (14 Minutes)

WITHDRAWAL TIME : - 13:33:26 (813 Minutes)

INSERTION TIME : 13:19:12 - 00000000 (799 Minutes)

PLACE :

ENDOSCOPE USED : medica SN 00000 [medica]

BRIEF HISTORY : fit+

INDICATION : Fit Positive

ANESTHESIA : N/A

MEDICATION : N/A

PRE-DIAGNOSTIC :

BOWEL PREPARATION : Good

TECHNIQUE : None

FINDINGS:

Anal canal:	Normal
Rectum:	Normal
Sigmoid Colon:	Normal
Descending Colon:	Normal
Splenic flexure:	Normal
Transverse Colon:	Normal
Hepatic flexure:	Normal
Ascending Colon:	Normal
Appendiceal Orifice:	Normal
Cecum:	Normal
Terminal ileum:	Normal

POST-DIAGNOSTIC

Normal Colonoscopy

PROCEDURE

COMPLICATION : None Complication

ESTIMATED BLOOD LOSS : N/A

BLOOD TRANSFUSION : N/A

PLAN : N/A



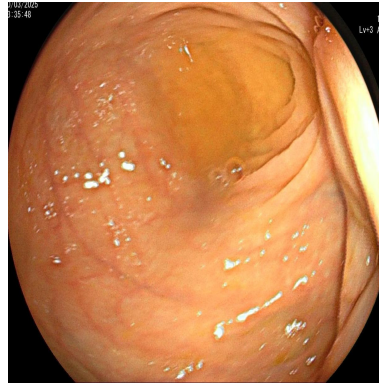

[1]Cecum



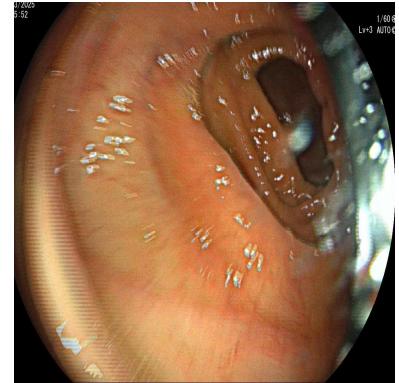

[2]Ascending Colon



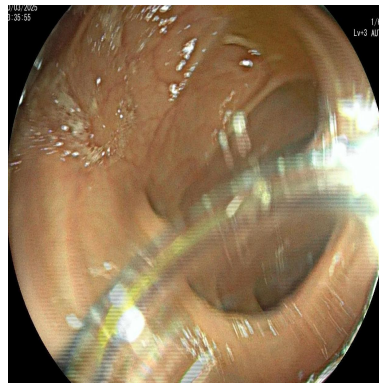

[3]Transverse Colon



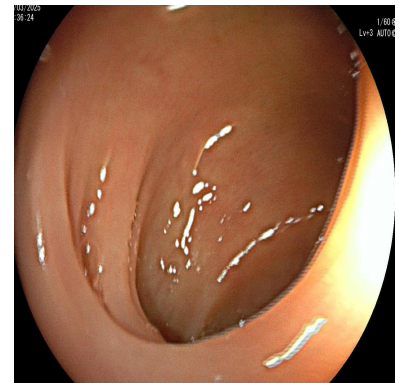

[4]Descending Colon



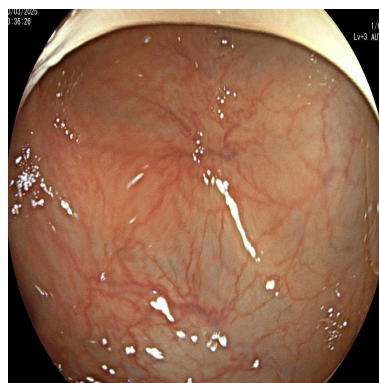

[5]Sigmoid Colon



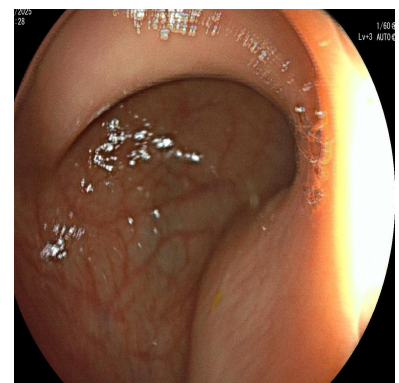

[6]Rectum



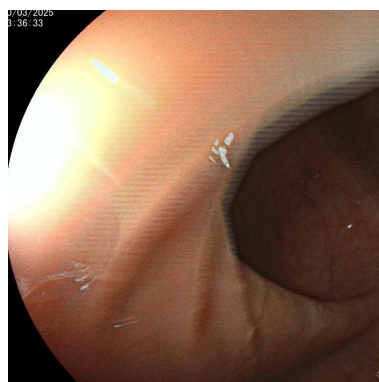

[7]Anal canal

Signature_____endocapture

Reported by EndoCAPTURE