



โรงพยาบาลเล็งสาข

HN : 000618935

AN :

66 หมู่ 8 ตำบล/แขวง เล็งสาข  
อำเภอ/เขต เล็งสาข จังหวัด นครราชสีมา

Name : น.ส.จารุณี ฉลาดท้อย  
Age : 01-01-1971 ( 54 ปี )

Gender: Female  
Location :

โครงการคัดกรองมะเร็งลำไส้  
(Colonoscopy Screening)

Operation Date : 11-03-2568 10:31:57

Treatment Coverage :

Screening Report (Colonoscopy)

ENDOSCOPIST

ASSISTANTS

ATTENDENT

พญ.วรัณพร ศุภกรกิจ

N/A

PATIENT IN: 10:31:57

OPERATION TIME : 10:31:57 - 10:46:28 ( 14 Minutes )

WITHDRAWAL TIME : - 10:46:28 (646 Minutes)

INSERTION TIME : 10:31:57 - 00000000 ( 631 Minutes )

PLACE : Station02

ENDOSCOPE USED : medica SN 00000 [medica]

BRIEF HISTORY : Screening colonoscope

INDICATION : Surveillance colonoscopy

ANESTHESIA : IV sedation

None Anesthesia

MEDICATION : N/A

PRE-DIAGNOSTIC : Screening colonoscope

BOWEL PREPARATION : Excellent

TECHNIQUE : None

FINDINGS:

|                      |        |
|----------------------|--------|
| Anal canal:          | Normal |
| Rectum:              | Normal |
| Sigmoid Colon:       | Normal |
| Descending Colon:    | Normal |
| Splenic flexure:     | Normal |
| Transverse Colon:    | Normal |
| Hepatic flexure:     | Normal |
| Ascending Colon:     | Normal |
| Appendiceal Orifice: | Normal |
| Cecum:               | Normal |
| Terminal ileum:      | N/A    |

POST-DIAGNOSTIC

Normal Colonoscopy

PROCEDURE

4523 Colonoscopy

COMPLICATION : No Immediate Complication

ESTIMATED BLOOD LOSS : 0 ml.

BLOOD TRANSFUSION : N/A

PLAN : N/A

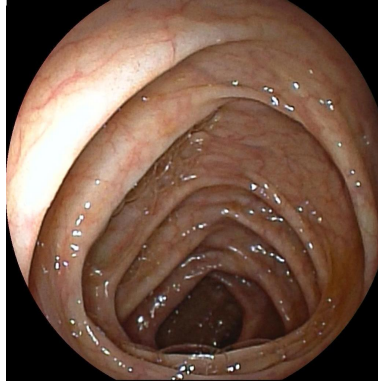

[1]

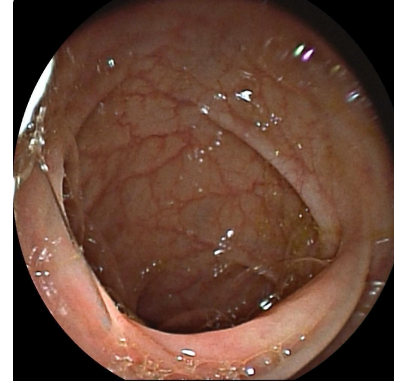

[2]

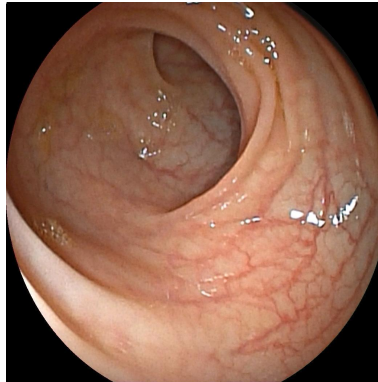

[3]

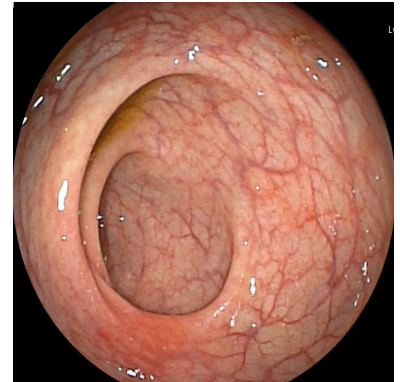

[4]

Signature

พญ.วรัณพร ศุภกรกิจ

Reported by EndoCAPTURE