



โรงพยาบาลเลิ่งสาธ

66 หมู่ 8 ตำบล/แขวง เลิ่งสาธ
อำเภอ/เขต เลิ่งสาธ จังหวัด นครราชสีมา

HN : 000637872

Name : นางนงคเยาวั ไสภ
Age : 01-01-1963 (62 ปี)

AN :

Gender: Female
Location :

โครงการคัดกรองมะเร็งลำไส้
(Colonoscopy Screening)

Operation Date : 11-03-2568 11:16:13
Treatment Coverage :

Screening Report (Colonoscopy)

ENDOSCOPIST

นพ.กฤษฎาญ วิระเสถียร

ASSISTANTS

N/A

ATTENDENT

PATIENT IN: 11:16:13

OPERATION TIME : 11:16:13 - 11:27:01 (10 Minutes)

WITHDRAWAL TIME : - 11:27:01 (687 Minutes)

INSERTION TIME : 11:16:13 - 00000000 (676 Minutes)

PLACE :

ENDOSCOPE USED : medica SN 00000 [medica]

BRIEF HISTORY : FOT+

INDICATION : CRC screening

ANESTHESIA : IV sedation

MEDICATION : N/A

PRE-DIAGNOSTIC :

BOWEL PREPARATION : Excellent

TECHNIQUE : None

FINDINGS:

Anal canal:	Normal
Rectum:	Normal
Sigmoid Colon:	Normal
Descending Colon:	Normal
Splenic flexure:	Normal
Transverse Colon:	Normal
Hepatic flexure:	Normal
Ascending Colon:	Normal
Appendiceal Orifice:	Normal
Cecum:	Normal
Terminal ileum:	Normal

POST-DIAGNOSTIC

Normal Colonoscopy

PROCEDURE

4523 Colonoscopy

COMPLICATION : None Complication

ESTIMATED BLOOD LOSS : N/A

BLOOD TRANSFUSION : N/A

PLAN : N/A



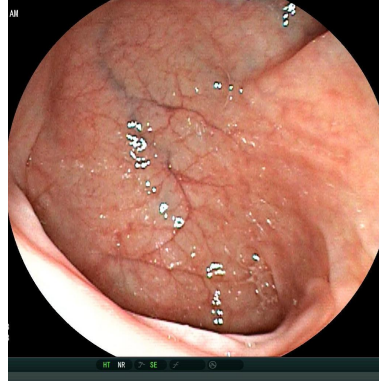

[1]



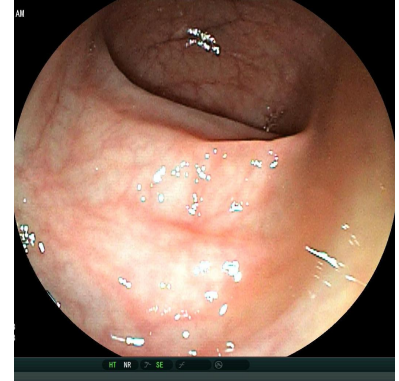

[2]



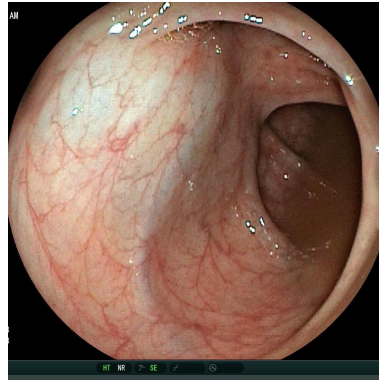

[3]



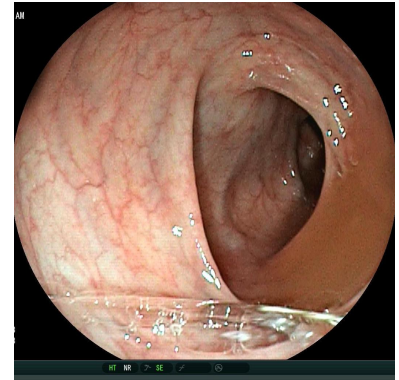

[4]



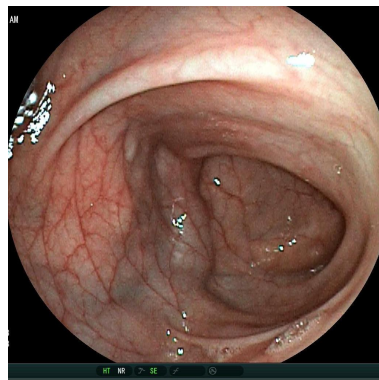

[5]



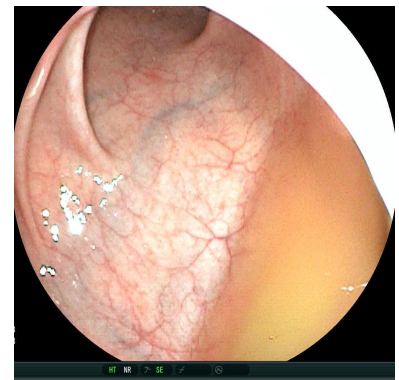

[6]



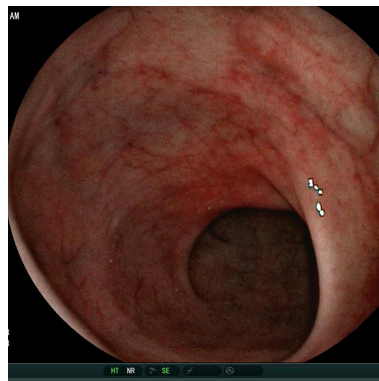

[7]

Signature _____ นพ.กฤษฎาญ วิระเสถียร

Reported by EndoCAPTURE