



โรงพยาบาลเลิ่งสาธ

66 หมู่ 8 ตำบล/แขวง เลิ่งสาธ  
อำเภอ/เขต เลิ่งสาธ จังหวัด นครราชสีมา

HN : 000637872

Name : นางนงคเยาวั ไสภ  
Age : 01-01-1963 ( 62 ปี )

AN :

Gender: Female  
Location :

โครงการคัดกรองมะเร็งลำไส้  
(Colonoscopy Screening)

Operation Date : 11-03-2568 11:16:13  
Treatment Coverage :

Screening Report (Colonoscopy)

ENDOSCOPIST

นพ.กฤษฎาญ วิระเสถียร

ASSISTANTS

N/A

ATTENDENT

PATIENT IN: 11:16:13

OPERATION TIME : 11:16:13 - 11:27:01 ( 10 Minutes )

WITHDRAWAL TIME : - 11:27:01 (687 Minutes)

INSERTION TIME : 11:16:13 - 00000000 ( 676 Minutes )

PLACE :

ENDOSCOPE USED : medica SN 00000 [medica]

BRIEF HISTORY : FOT+

INDICATION : CRC screening

ANESTHESIA : IV sedation

MEDICATION : N/A

PRE-DIAGNOSTIC :

BOWEL PREPARATION : Excellent

TECHNIQUE : None

FINDINGS:

|                      |        |
|----------------------|--------|
| Anal canal:          | Normal |
| Rectum:              | Normal |
| Sigmoid Colon:       | Normal |
| Descending Colon:    | Normal |
| Splenic flexure:     | Normal |
| Transverse Colon:    | Normal |
| Hepatic flexure:     | Normal |
| Ascending Colon:     | Normal |
| Appendiceal Orifice: | Normal |
| Cecum:               | Normal |
| Terminal ileum:      | Normal |

POST-DIAGNOSTIC

Normal Colonoscopy

PROCEDURE

4523 Colonoscopy

COMPLICATION : None Complication

ESTIMATED BLOOD LOSS : N/A

BLOOD TRANSFUSION : N/A

PLAN : N/A



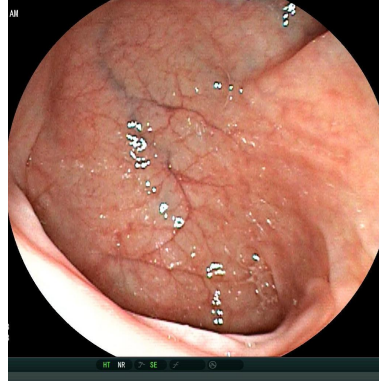

[1]



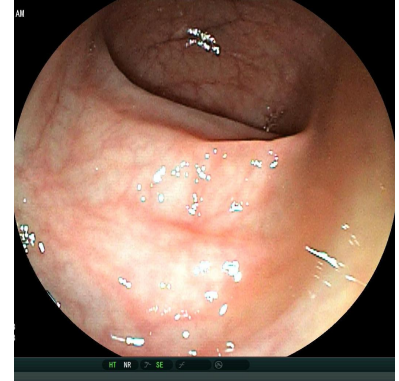

[2]



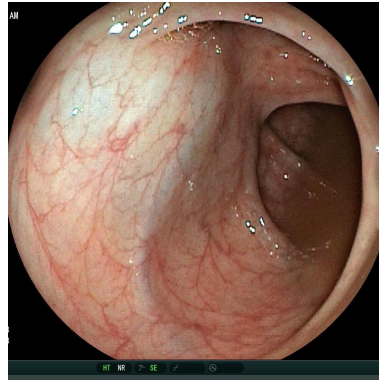

[3]



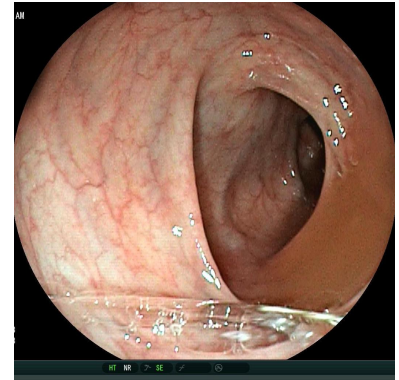

[4]



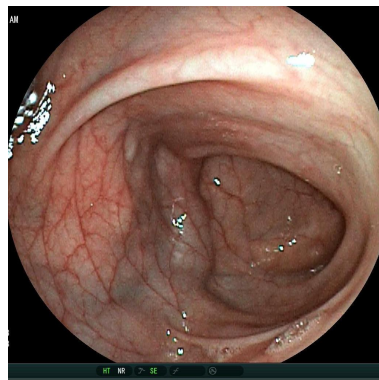

[5]



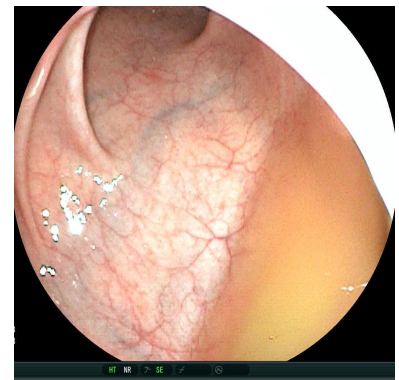

[6]



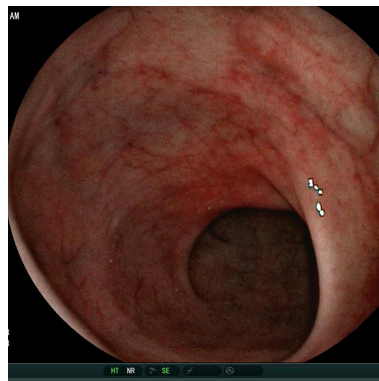

[7]

Signature

นพ.กฤษฎาญ วิระเสถียร

Reported by EndoCAPTURE